

Cardiovascular magnetic resonance to differentiate veteran athlete's heart with cavity dilatation and mild dilated cardiomyopathy

Wasim Javed  ¹, Raluca Tomoaia  ², Maryum Farooq¹, Bradley Chambers¹, Ioannis Botis¹, Ze M. Goh¹, Benjamin Brown¹, Louise A.E. Brown¹, Jonathan Farley¹, Hui Xue³, Eylem Levelt⁴, Erica Dall'Armellina¹, John P. Greenwood  ⁴, Peter Kellman  ³, Sven Plein  ¹, and Peter P. Swoboda^{1*}

¹Department of Biomedical Imaging Science, Leeds Institute of Cardiovascular and Metabolic Medicine, University of Leeds, Leeds LS2 9JT, UK; ²Cardiology Department, Iuliu Hațieganu, University of Medicine and Pharmacy, Cluj-Napoca, Romania; ³Cardiovascular Branch, National Institutes for Health, National Heart, Lung, and Blood Institute, Bethesda, USA; and ⁴Cardiometabolic Imaging Department, Baker Heart and Diabetes Institute & University of Melbourne, Melbourne, Australia

Received 7 April 2025; revised 2 July 2025; accepted 4 August 2025; online publish-ahead-of-print 9 August 2025

Aims

This study aimed to investigate the distribution of myocardial fibrosis and patterns of tissue characteristics on cardiovascular magnetic resonance (CMR) between athletes with left ventricular (LV) dilatation and mild dilated cardiomyopathy (DCM) patients.

Methods and results

We prospectively recruited male cyclists/triathletes aged ≥ 50 years who undertook ≥ 10 h/week of exercise for ≥ 15 years along with age-/sex-matched patients with non-ischaemic heart failure (HF). Participants underwent clinical assessment, 12-lead ECG, stress-perfusion CMR with fibrosis assessment, and parametric tissue mapping.

Following CMR, included participants in both groups had left ventricular ejection fraction (LVEF) $> 40\%$ and left ventricular end-diastolic volume indexed to body surface area (LVEDVi) ≥ 110 mL/m² without ischaemic heart disease or significant cardiac pathology on CMR likely to cause HF. Of 113 participants (64 athletes and 49 mild DCM patients), athletes with fibrosis demonstrated a greater prevalence of inferolateral fibrosis (87.5% vs. 50.0%, $P = 0.002$), whereas inferoseptal fibrosis was more common in mild DCM patients (45.8% vs. 9.4%, $P = 0.002$). Native T1 (1249.0 ± 38.1 vs. 1308.3 ± 47.1 ms, $P < 0.001$) and extracellular volume (ECV) (22.0 ± 2.1 vs. $25.9 \pm 3.5\%$, $P < 0.001$) were lower in athletes. Athletes had greater right ventricular end-diastolic volume indexed to body surface area (RVEDVi) (121.0 ± 14.3 vs. $97.6 \pm 25.2\%$, $P < 0.001$), myocardial perfusion reserve (MPR) (3.65 ± 1.30 vs. 2.76 ± 0.92 , $P < 0.001$), and stress myocardial blood flow (MBF) (2.09 ± 0.70 vs. 1.62 ± 0.66 , $P < 0.001$) than mild DCM patients. On receiver-operator curve analysis, native T1 [area under the curve (AUC) 0.89, $P < 0.001$], ECV (AUC 0.85, $P < 0.001$), RVEDVi (AUC 0.81, $P < 0.001$), and stress MBF (AUC 0.68, $P = 0.002$) were able to differentiate between groups.

Conclusion

Septal fibrosis is rare amongst veteran athletes with LV dilation in contrast to mild DCM patients. Native T1, ECV, and RVEDVi can also discriminate between these overlapping phenotypes, which may be clinically useful.

* Corresponding author. E-mail: p.swoboda@leeds.ac.uk.

© The Author(s) 2025. Published by Oxford University Press on behalf of the European Society of Cardiology.

This is an Open Access article distributed under the terms of the Creative Commons Attribution License (<https://creativecommons.org/licenses/by/4.0/>), which permits unrestricted reuse, distribution, and reproduction in any medium, provided the original work is properly cited.

Veteran Athlete's Heart or Mild DCM?



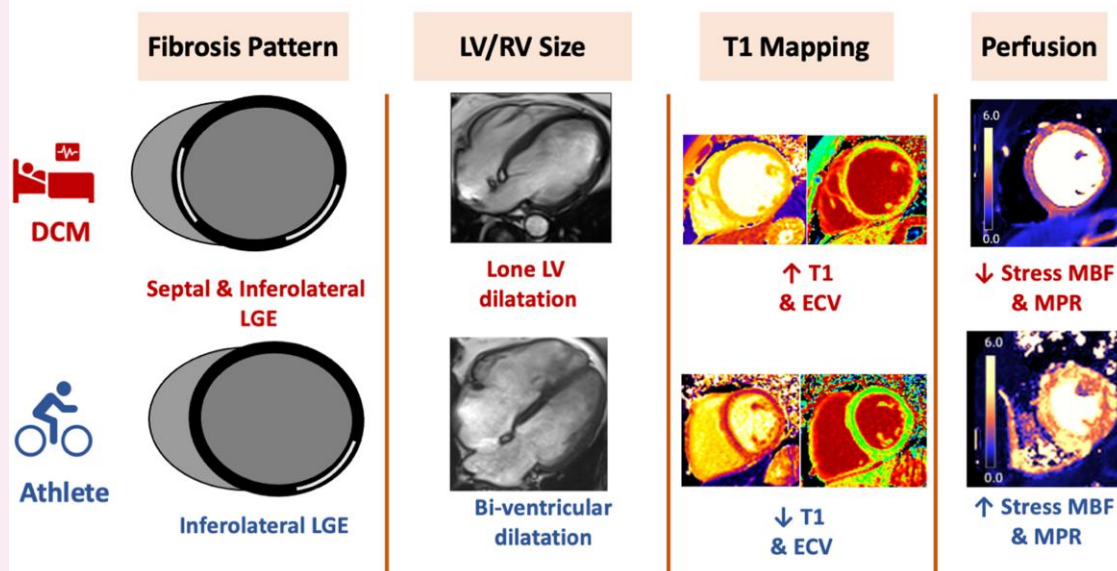

Keywords myocardial fibrosis • athlete's heart • dilated cardiomyopathy • parametric tissue characterization

Endurance athletes often undergo cardiovascular adaptations that lead to an 'athlete's heart' phenotype, which includes left ventricular (LV) dilatation and mildly reduced left ventricular ejection fraction (LVEF) at rest. In elite athletes, the degree of LV dilatation may be marked as demonstrated by a study involving 286 former Tour De France cyclists, where half of the cohort exhibited LV diastolic diameters >60 mm on echocardiography.¹ Furthermore, one-third of the cyclists with significant LV enlargement concurrently had reduced LVEF at rest. Such LV adaptation is thought to occur due to the exponential increase in LV stroke volume during high-intensity aerobic exercise. Male endurance athletes who simultaneously undertake a high degree of isometric exercise such as cyclists, rowers, and swimmers are believed to experience the greatest extent of LV remodelling.^{2,3}

with mild DCM and athlete's heart when using exercise testing to differentiate these groups.⁹ Furthermore, athletes may be hesitant to de-train, and access to exercise assessment facilities is not ubiquitous, calling for other methods to reliably distinguish between mild DCM and athlete's heart. It is important to distinguish these two entities to avoid athletes being erroneously labelled with a pathological cardiac disorder with sporting implications whilst also enabling those with mild DCM to be correctly identified and receive early treatment.

In DCM, the presence of septal non-ischaemic myocardial fibrosis on cardiovascular magnetic resonance (CMR) has been shown to be independently associated with adverse prognosis, which is potentiated when combined with myocardial fibrosis of the LV lateral wall.^{10,11} Myocardial fibrosis has also been increasingly detected in lifelong endurance athletes, particularly those who are older males, the significance of which is debated.¹² The specific patterns of myocardial fibrosis and parametric tissue characteristics between those with mild DCM and veteran endurance athletes with cavity dilatation have not been directly compared to determine if they can improve the differentiation of these two populations.

We aimed to compare the myocardial fibrosis distribution and tissue characteristics between athletic LV dilatation and mild DCM using advanced CMR-late gadolinium enhancement (LGE) imaging and parametric tissue characterization techniques.

This study was undertaken in accordance with the Declaration of Helsinki and was granted ethical approval by the South Yorkshire & Humber NHS

Research Ethics Committee and Health Research Authority (21/YH/0231 and 17/YH/0300). Each participant provided written informed consent prior to taking part in the research. All study investigations and participant visits were undertaken at the University of Leeds Advanced Imaging Centre, Leeds General Infirmary, Leeds, UK.

Recruitment

One hundred eighty-one male endurance athletes who were aged ≥ 50 years old were prospectively recruited from sporting clubs/organizations within the UK via email invitation to their respective club/organization. Athletes undertook ≥ 10 h per week of formal exercise for ≥ 15 years and competed regularly either at the local, national, or international level.

Patients with mild DCM were selected from a larger cohort of 733 patients with a clinical diagnosis of heart failure (HF) and impaired LV function (LVEF < 50%) on echocardiography, recruited in the preceding 12 months. From this cohort, 375 males were included in this study to match the sex of the athletes.

From these two cohorts, participants with LVEF $\geq 40\%$ and left ventricular end-diastolic volume indexed to body surface area (LVEDVi) ≥ 110 mL/m² were selected for this study based on European Society of Cardiology guidelines defining a mildly reduced EF as LVEF 41–49% and the CMR reference for LV dilatation.^{13,14} Exclusion criteria for both cohorts included known ischaemic heart disease (IHD), symptoms of chest pain, severe valvular heart disease, myocarditis, and hypertrophic cardiomyopathy. Participants were also excluded if they had cardiac amyloid, inducible ischaemia, or myocardial infarction (MI) on CMR.

Study procedures

All participants underwent baseline assessment consisting of physical examination along with documentation of their medical and lifestyle history.

Physical examination involved measurement of height, weight, resting blood pressure (BP), and heart rate (HR). Blood sampling for full blood count, renal profile, lipid profile, and glycated haemoglobin was undertaken for haematocrit measurement and to identify the presence of hyperlipidaemia, diabetes mellitus, or kidney disease. All participants underwent resting 12-lead ECG (MAC500, GE Medical Systems, Milwaukee, WI, USA) to identify pre-existing cardiac disease and rhythm abnormalities.

CMR protocol

All participants underwent CMR imaging with an identical protocol (Siemens Prisma 3.0 T CMR scanner, Siemens Healthineers, Erlangen, Germany). Participants were advised to avoid caffeine for 24 h before the study. The CMR scan protocol consisted of the following:

- Cine imaging in short axis (SAX) and multiple long axis (LAX) planes for volumetric analysis
- Adenosine stress and rest quantitative myocardial perfusion to identify myocardial ischaemia and microvascular function
- Pre- and post-contrast T1 mapping to allow estimation of the myocardial extracellular volume (ECV) fraction
- T2 mapping to identify inflammation and oedema
- Motion-corrected (MOCO) bright and dark-blood LGE in SAX and multiple LAX planes to identify and quantify LV fibrosis

For perfusion imaging, a free-breathing MOCO dual sequence single bolus perfusion sequence was used to provide pixel wise mapping of myocardial blood flow (MBF).¹⁵ A 140 µg/kg/min of adenosine was administered through a peripheral intravenous cannula for 3 min or increased to 210 µg/kg/min if there was a lack of haemodynamic response. BP was recorded every 2 min, and continuous ECG monitoring was utilized throughout. When the HR increased by >10% compared with baseline accompanied with symptoms of adenosine-induced hyperaemia, a bolus of 0.05 mmol/kg non-ionic gadolinium-based contrast (Gadovist®, Bayer, Leverkusen, Germany) was given followed by a 20 mL saline flush using

an automated injection pump (Medrad MRXperion Injection System, Bayer, Leverkusen, Germany) for both stress and rest imaging.¹⁶ Perfusion maps were acquired at three LV SAX 8 mm slices at the basal, mid, and apical levels with slice spacing varying on a per-patient basis to cover the LV.

Pre-contrast native T1 maps were acquired in three 8 mm LV SAX slices (basal, mid, and apical) with planning identical to perfusion slices using a breath-held 5s3s Modified Look-Locker inversion recovery (MOLLI) acquisition. T2 maps were acquired at the exact same LV SAX slice locations using a breath-held T2-prepared spoiled gradient echo (GE) pulse sequence resulting in single-shot T2-prepared images.

LGE images were acquired in a SAX stack covering the entire LV along with four-, three-, and two-chamber views using a free-breathing MOCO T1-weighted, inversion-recovery sequence. A top-up of 0.1 mmol/kg gadolinium-based contrast agent (Gadovist®, Bayer, Leverkusen, Germany) was given immediately following rest perfusion imaging. Post-contrast T1 mapping was performed exactly 15 min after contrast administration using 4s(3s)3s(3s)2s MOLLI with identical positioning and planning to the native T1 mapping. A single slice of dark-blood LGE was performed at the SAX mid-LV to image both papillary muscles.

CMR analysis

All CMR studies were analysed using commercially available software (cvi42, Circle Cardiovascular Imaging Inc. Calgary, Canada). Volumetric data were calculated by tracing the LV (endocardial and epicardial borders excluding papillary muscles), right ventricle (RV) (endocardial borders), and left atrium (LA). LV/RV volumes, LV mass, and LA volumes were indexed to body surface area (BSA). LA volumes were produced by semi-automated tracing of the LA endocardial border in the four- and two-chamber cine views using the biplane area-length method. LV global longitudinal strain (GLS) was performed by manually tracing the LV endocardial and epicardial borders in end-diastole using the four-, three-, and two-chamber cine LAX images before using semi-automated feature tracking software to track the contours throughout the cardiac cycle.

Visual assessment of regional ischaemia in a coronary distribution was performed from stress and rest perfusion images. Automated quantitative assessment of MBF at stress and rest was performed using a previously validated method.¹⁷ This provided automated calculation of global and segmental MBF, myocardial perfusion reserve (MPR), and endo-epicardial MBF gradient.

T1 and T2 maps were analysed by manually contouring the LV mid-slice endocardial and epicardial borders with a 15% offset applied. T1 measurements were performed on the same mid-LV slice for native T1 pre- and post-contrast along with corresponding blood pool. ECV was calculated using the formula:

$$ECV = (1 - \text{haematocrit}) \frac{(\Delta R1_{\text{myocardium}})}{(\Delta R1_{\text{blood}})}$$

The presence of focal LV fibrosis was confirmed only when an area of LGE was visualized on an LV SAX stack image along with corresponding orthogonal LV LAX plane and/or matching ECV map images. Segmental quantification was performed on LGE LV SAX stack images by contouring LV endocardial and epicardial borders on those slices containing LGE using the five-standard deviation method to provide numerical quantitative LV fibrosis in grams. The five-standard deviation method was chosen to avoid overestimating the presence of fibrosis, particularly where fibrosis was subtle.¹⁸ Segmental quantitative fibrosis assessment was performed by subdividing each myocardial segment of the conventional 16 myocardial segment model into three further segments; subepicardial, mid-myocardial, and subendocardial, leading to 48 myocardial sub-segments. The LV fibrosis percentage of the total myocardium was calculated by dividing the total LV fibrosis by the LV mass. RV insertion point (RVIP) LGE was noted but not classified as fibrosis. The presence of papillary muscle fibrosis was confirmed using a single slice of dark-blood LGE at the mid-LV level.

Table 1 Baseline assessment and demographic data according to athletes vs. mild DCM patients

	Athletes (n = 64)	Mild DCM (n = 49)	P value
Age (years)	58.8 ± 6.0	56.8 ± 13.4	0.31
BMI (kg/m ²)	24.4 ± 2.2	30.5 ± 16.5	0.004*
Resting HR (BPM)	51.6 ± 8.0	62.5 ± 13.0	<0.001*
Systolic BP (mmHg)	117.7 ± 18.8	131.1 ± 23.0	0.001*
Diastolic BP (mmHg)	72.7 ± 8.2	76.9 ± 11.1	0.03*
Diabetes (n)	0	3 (6.1%)	0.05
Hypertension (n)	1 (1.6%)	21 (42.9%)	<0.001*
Stroke/TIA (n)	0	6 (12.2%)	0.004*
AF (n)	8 (12.5%)	10 (20.4%)	0.24
Hyperlipidaemia (n)	2 (3.1%)	10 (20.4%)	0.003*
Current smoker (n)	1 (1.6%)	8 (16.3%)	0.02*
Ex-smoker (n)	6 (9.4%)	14 (28.6%)	0.05
NYHA I	N/A	34 (69.4%)	
Antiplatelet (n)	0	7	0.002*
Beta-blocker (n)	2	37	<0.001*
ACE-i/ARB (n)	0	38	<0.001*
MRA (n)	0	13	<0.001*
Diuretic (n)	0	15	<0.001*
Statin (n)	3	21	<0.001*
Oral anticoagulant (n)	3	9	0.02*
SGLT2 inhibitor (n)	0	7	0.002*
Oral hypoglycaemic (n)	0	7	0.002*

Values are mean ± standard deviation or frequency (%). * Bold values denote $P < 0.05$. AF, atrial fibrillation; BMI, body mass index; BP, blood pressure; BPM, beats per minute; DCM, dilated cardiomyopathy; NYHA, New York Heart Association; TIA, transient ischaemic attack.

Fibrosis distribution

Despite no difference in the overall prevalence of myocardial fibrosis between athletes with ventricular dilatation and mild DCM patients, the distribution of myocardial fibrosis varied significantly. Athletes predominantly exhibited myocardial fibrosis affecting the basal lateral segments, whilst septal involvement was rare but common in mild DCM patients. Our findings therefore suggest that fibrosis involving the septum is a specific finding in patients with DCM and when found in an athlete with cavity dilatation may raise the suspicion of underlying cardiomyopathy. This is also in keeping with previous literature, which has demonstrated that myocardial fibrosis occurring in otherwise healthy athletes predominantly affects the basal lateral myocardial segments.^{20,21}

Fibrosis involving the basal inferolateral segment was a common finding amongst both groups. The postulated mechanisms for the development of basal inferolateral myocardial fibrosis include LV pressure and/or volume overload causing an area of the myocardium, which is potentially more susceptible to high shear wall stress forces, to develop fibrosis.¹² It is therefore plausible that the fibrogenic mechanisms in both athletes with physiological remodelling and those with DCM overlap.

Kübler et al.²² compared 40 top-level German athletes with 48 DCM patients. They found that the prevalence of myocardial fibrosis was significantly greater in DCM patients (44%) than athletes (5%) but did not

Table 2 CMR volumetric parameters according to athletes vs. mild DCM patients

	Athletes (n = 64)	Mild DCM (n = 49)	P value
LVEDV (ml)	241.7 ± 32.4	270.2 ± 49.6	<0.001*
LVEDVi (mL/m ²)	123.3 ± 12.6	129.8 ± 23.1	0.06
LVEF (%)	55.4 ± 4.3	47.6 ± 5.2	<0.001*
LVM (g)	152.7 ± 22.5	164.3 ± 36.6	0.04*
LVMi (g/m ²)	78.0 ± 10.6	78.9 ± 17.9	0.73
LVM/LVEDV	0.63 ± 0.07	0.61 ± 0.12	0.13
LV GLS (%)	-14.9 ± 2.4	-11.8 ± 3.4	<0.001*
RVEDV (ml)	237.1 ± 33.1	202.9 ± 53.1	<0.001*
RVEDVi (mL/m ²)	121.0 ± 14.3	97.6 ± 25.2	<0.001*
RVEDV/LVEDV	0.98 ± 0.09	0.75 ± 0.16	<0.001*
RVEF (%)	52.4 ± 5.3	54.7 ± 10.3	0.12
Interventricular septum MWT (mm)	9.7 ± 1.4	10.0 ± 2.2	0.32
Basal inferolateral MWT (mm)	7.2 ± 1.3	6.7 ± 1.9	0.10
LAV (mL)	110.4 ± 31.6	102.5 ± 46.8	0.29
LAVi (mL/m ²)	56.4 ± 15.6	53.2 ± 25.5	0.41

Values are mean ± standard deviation. * Bold values denote $P < 0.05$.

LAV, left atrial volume; LAVi, left atrial volume indexed to body surface area; LVEDV, left ventricular end-diastolic volume; LVEDVi, left ventricular end-diastolic volume indexed to body surface area; LVEF, left ventricular ejection fraction; LVM, left ventricular mass; LVMi, left ventricular mass indexed to body surface area; MWT, maximum wall thickness; RVEDV, right ventricular end-diastolic volume; RVEDVi, right ventricular end-diastolic volume indexed; RVEF, right ventricular ejection fraction.

Table 3 CMR fibrosis, parametric tissue mapping, and quantitative perfusion data according to athletes vs. mild DCM patients

	Athletes (n = 64)	Mild DCM (n = 49)	P value
Stress MBF (mL/g/min)	2.09 ± 0.70	1.62 ± 0.66	<0.001*
Rest MBF (mL/g/min)	0.61 ± 0.27	0.61 ± 0.17	0.93
MPR	3.65 ± 1.30	2.76 ± 0.92	<0.001*
Native T1 (ms)	1249.0 ± 38.1	1308.3 ± 47.1	<0.001*
ECV (%)	22.0 ± 2.1	25.9 ± 3.5	<0.001*
T2 (ms)	40.8 ± 2.0	41.8 ± 3.0	0.03*
Non-ischaemic fibrosis (n)	32 (50%)	24 (49.0%)	0.92
Fibrosis mass (g)	3.5 ± 2.9	7.4 ± 12.0	0.09
Fibrosis mass/LV mass (%)	3.5 ± 2.9	7.4 ± 12.0	0.09
RVIP LGE (n)	43 (67.2%)	3 (6.1%)	<0.001*
Papillary fibrosis (n)	20 (31.3%)	11 (22.4%)	0.30

Values are mean ± standard deviation. * Bold values denote $P < 0.05$.

ECV, extracellular volume; LGE, late gadolinium enhancement; LV, left ventricular; MBF, myocardial blood flow; MPR, myocardial perfusion reserve.

compare the location of fibrosis. However, the groups were not matched for LV dilatation nor age, and DCM patients had significantly greater LV cavity volumes compared with athletes (132 ± 41 mL/m²





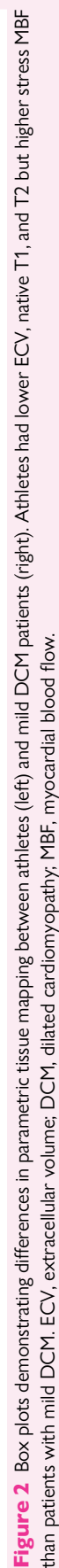

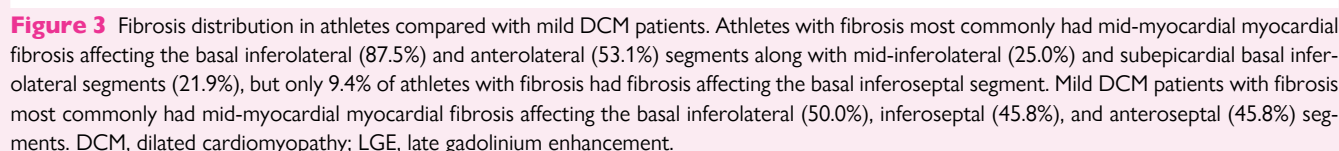

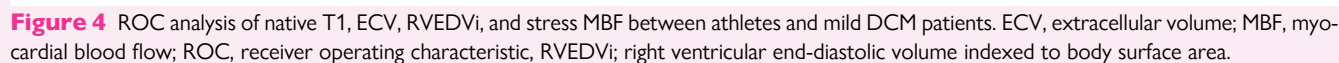

DCM patients compared with athletes [17 (50%) vs. 0, $P < 0.0001$] but did not perform parametric tissue mapping nor report the distribution of fibrosis. The absence of fibrosis in athletes in this previous study may have been due to the inclusion of younger athletes (mean age 32.3 ± 10.4 years; range 18–58 years) compared with our study (mean age 58.8 ± 6.0 years), and the athletes they studied were predominantly

runners (42%), which may have also affected fibrosis prevalence. This is pertinent as older male cyclists and triathletes are believed to be the group who exhibit the highest prevalence of myocardial fibrosis, and therefore this likely reflects the reason for the reported prevalence of fibrosis in our athlete cohort.¹²

Native T1 and ECV

Athletes with cavity dilatation had significantly lower native T1 and ECV than mild DCM patients. Raised native T1 times and ECV in those with DCM have also been demonstrated in other studies suggesting evidence of diffuse fibrosis.^{23–25} These results are consistent with previous findings that athletic remodelling is associated with myocyte hypertrophy and thus lowered ECV as opposed to an increase in ECV, indicative of interstitial fibrosis, which occurs in cardiomyopathy.²⁶

Native T1, ECV, and RVEDVi were superior to stress MBF as discriminators of athlete's heart from mild DCM with high specificity and sensitivity. This is in keeping with a study by Mordi *et al.*²⁷ who compared middle-aged males with early DCM and male athletes with mildly or borderline depressed LV systolic function using T1 and T2 mapping on CMR. They also found native T1 to be the best differentiator of these groups (AUC 0.91, $P < 0.001$). Therefore, native T1 may have a potential important diagnostic role for distinguishing athlete's heart from DCM. However, in both our and the previous study by Mordi *et al.*, there was a considerable overlap of individual values between the groups, which may limit clinical utility.

RV dilatation

Athletes had evidence of balanced ventricular dilatation involving both the RV and LV as opposed to mild DCM patients where lone LV ventricular dilatation was mainly present. These findings are in keeping with physiological athletic adaptation as the more compliant RV tends to preferentially dilate with chronic athletic training.²⁸ RV dilatation is a well-established feature of athlete's heart and is directly proportional to training intensity.²⁹ In DCM, RV involvement may occur in ~30% of DCM cases and is possibly related to the extent of LV systolic dysfunction.^{30,31} As our DCM cohort consisted of an early or mild form, this may explain why RV dilatation was not prevalent amongst those with mild DCM.

Stress MBF and MPR

Stress MBF and MPR were lower in those with mild DCM than athletes with LV dilatation. A study by Gulati *et al.*³² displayed a similar reduction in stress MBF and MPR in DCM patients compared with controls, and these findings were believed to represent microvascular dysfunction. In their study, resting MBF was also raised in DCM patients, which was not replicated in our study. However, they included those with a more severe form of DCM as the mean LVEF of their DCM cohort was 35%. Therefore, increased resting MBF may be a feature of more advanced disease or decompensation where there is increased cardiac workload at rest. In contrast, exercise training in athletes has been shown to enhance peripheral microvascular function, and this may also extend to cardiovascular microvascular function.³³

Stress MBF had the lowest AUC out of the parameters that were used to differentiate athletes with LV dilatation and mild DCM. Given that it requires specialized sequences and dedicated post-processing software along with the use of a stressor to induce hyperaemia, it may be argued that native T1, ECV, and RVEDVi are more time- and cost-efficient differentiators of athletic remodelling from mild DCM.

Limitations

This study was limited by a relatively small number of participants within both groups of whom were imperfectly matched for baseline characteristics and LVEF. Our study also exclusively included veteran male

participants, which limits clinical translation to other groups. However, older male athletes are believed to be the athletic group who are at most at risk of developing myocardial fibrosis and therefore justified our study selection.¹²

Neither group was genetically tested for cardiomyopathy, and it is not clear what proportion of seemingly healthy athletes actually expressed an underlying genetic DCM variant. Certain athletes with a mild DCM phenotype have been shown to possess cardiomyopathic genetic polymorphisms, and this has also been discovered in those with idiopathic fibrosis on post-mortem in those who have suffered sudden cardiac death.^{34,35} Therefore, an important area for future research involves combining advanced CMR and genetic testing in athletes who exhibit cardiac features consistent with a mild cardiomyopathy phenotype.

Conclusion

Veteran male athletes with LV dilatation exhibited a pattern of myocardial fibrosis and CMR parametric tissue mapping characteristics, which were distinctive from patients with mild DCM. Whilst both groups exhibited a similar prevalence of non-ischaemic fibrosis, septal fibrosis was rare amongst athletes. Furthermore, RV dilatation was common in athletes but not seen in those with mild DCM. Native T1, ECV, and stress MBF were all able to differentiate between these cohorts, albeit with overlap between the groups.

Recognition of this pattern may be clinically useful to differentiate these two overlapping phenotypes. In particular, older athletes with septal fibrosis and LV dilatation without co-existing RV dilatation should prompt further investigation to exclude cardiomyopathy. Larger studies, particularly with longitudinal data and those combining advanced CMR techniques with genetic testing, are required to further investigate these findings.

Acknowledgements

The authors thank Melanie Spurr (research nurse) CMR radiographers at the Advanced Imaging Centre, in particular Lizette Cash and David Shelley, for their contribution to the study.

Funding

This research is supported by the National Institute for Health Research Leeds Biomedical Research Centre (NIHR203331). Dr Swoboda is funded by a BHF award FS/CRA22/23034.

Conflict of interest: None declared.

Data availability

The data underlying this article will be shared on reasonable request to the corresponding author.

References

1. Abergel E, Chatellier G, Hagege AA, Oblak A, Linhart A, Ducardonnet A *et al.* Serial left ventricular adaptations in world-class professional cyclists: implications for disease screening and follow-up. *J Am Coll Cardiol* 2004;**44**:144–9.
2. Spirito P, Pelliccia A, Proschan MA, Granata M, Spataro A, Bellone P *et al.* Morphology of the "athlete's heart" assessed by echocardiography in 947 elite athletes representing 27 sports. *Am J Cardiol* 1994;**74**:802–6.
3. Lampert R, Chung EH, Ackerman MJ, Arroyo AR, Darden D, Deo R *et al.* 2024 HRS expert consensus statement on arrhythmias in the athlete: evaluation, treatment, and return to play. *Heart Rhythm* 2024;**21**:e151–252.
4. Schultheiss H-P, Fairweather D, Caforio ALP, Escher F, Hershberger RE, Lipshultz SE *et al.* Dilated cardiomyopathy. *Nat Rev Dis Primers* 2019;**5**:32.
5. Pinto YM, Elliott PM, Arbustini E, Adler Y, Anastakis A, Böhm M *et al.* Proposal for a revised definition of dilated cardiomyopathy, hypokinetic non-dilated cardiomyopathy, and its implications for clinical practice: a position statement of the ESC working group on myocardial and pericardial diseases. *Eur Heart J* 2016;**37**:1850–8.

6. Swoboda PP, Garg P, Levelt E, Broadbent DA, Zolfaghari-Nia A, Foley AJR et al. Regression of left ventricular mass in athletes undergoing complete detraining is mediated by decrease in intracellular but not extracellular compartments. *Circ Cardiovasc Imaging* 2019;**12**:e009417.
7. Millar LM, Fanton Z, Finocchiaro G, Sanchez-Fernandez G, Dhutia H, Malhotra A et al. Differentiation between athlete's heart and dilated cardiomyopathy in athletic individuals. *Heart* 2020;**106**:1059–65.
8. Seo YG, Jang MJ, Lee GY, Jeon ES, Park WH, Sung JD. What is the optimal exercise prescription for patients with dilated cardiomyopathy in cardiac rehabilitation? A SYSTEMATIC REVIEW. *J Cardiopulm Rehabil Prev* 2019;**39**:235–40.
9. Holloway CJ, Dass S, Suttie JJ, Rider OJ, Cox P, Cochlin LE et al. Exercise training in dilated cardiomyopathy improves rest and stress cardiac function without changes in cardiac high energy phosphate metabolism. *Heart* 2012;**98**:1083–90.
10. Gulati A, Jabbour A, Ismail TF, Guha K, Khwaja J, Raza S et al. Association of fibrosis with mortality and sudden cardiac death in patients with nonischemic dilated cardiomyopathy. *JAMA* 2013;**309**:896–908.
11. Halliday BP, Baksi AJ, Gulati A, Ali A, Newsome S, Izgi C et al. Outcome in dilated cardiomyopathy related to the extent, location, and pattern of late gadolinium enhancement. *JACC Cardiovasc Imaging* 2019;**12**:1645–55.
12. Javed W, Malhotra A, Swoboda P. Cardiac magnetic resonance assessment of athletic myocardial fibrosis; benign bystander or malignant marker? *Int J Cardiol* 2024;**394**:131382.
13. McDonagh TA, Metra M, Adamo M, Gardner RS, Baumbach A, Böhm M et al. 2023 focused update of the 2021 ESC guidelines for the diagnosis and treatment of acute and chronic heart failure: developed by the task force for the diagnosis and treatment of acute and chronic heart failure of the European Society of Cardiology (ESC) with the special contribution of the Heart Failure Association (HFA) of the ESC. *Eur Heart J* 2023;**44**:3627–39.
14. Petersen SE, Aung N, Sanghvi MM, Zemrak F, Fung K, Paiva JM et al. Reference ranges for cardiac structure and function using cardiovascular magnetic resonance (CMR) in Caucasians from the UK Biobank population cohort. *J Cardiovasc Magn Reson* 2017;**19**:18.
15. Kellman P, Hansen MS, Nielles-Vallespin S, Nickander J, Themudo R, Ugander M et al. Myocardial perfusion cardiovascular magnetic resonance: optimized dual sequence and reconstruction for quantification. *J Cardiovasc Magn Reson* 2017;**19**:43.
16. Brown LAE, Saunderson CED, Das A, Craven T, Levelt E, Knott KD et al. A comparison of standard and high dose adenosine protocols in routine vasodilator stress cardiovascular magnetic resonance: dosage affects hyperaemic myocardial blood flow in patients with severe left ventricular systolic impairment. *J Cardiovasc Magn Reson* 2021;**23**:37.
17. Xue H, Brown LAE, Nielles-Vallespin S, Plein S, Kellman P. Automatic in-line quantitative myocardial perfusion mapping: processing algorithm and implementation. *Magn Reson Med* 2020;**83**:712–30.
18. Flett AS, Hasleton J, Cook C, Hausenloy D, Quarta G, Ariti C et al. Evaluation of techniques for the quantification of myocardial scar of differing etiology using cardiac magnetic resonance. *JACC Cardiovasc Imaging* 2011;**4**:150–6.
19. Kawel-Boehm N, Hetzel SJ, Ambale-Venkatesh B, Captur G, Francois CJ, Jerosch-Herold M et al. Reference ranges ("normal values") for cardiovascular magnetic resonance (CMR) in adults and children: 2020 update. *J Cardiovasc Magn Reson* 2020;**22**:87.
20. Tahir E, Scherz B, Starekova J, Muellerleile K, Fischer R, Schoennagel B et al. Acute impact of an endurance race on cardiac function and biomarkers of myocardial injury in triathletes with and without myocardial fibrosis. *Eur J Prev Cardiol* 2020;**27**:94–104.
21. Javed W, Botis I, Goh ZM, Shabi M, Brown B, Tomoaia R et al. Ventricular arrhythmia and cardiac fibrosis in endurance experienced athletes (VENTOUX). *Circ Cardiovasc Imaging* 2025;**18**. doi:10.1161/CIRCIMAGING.125.018470
22. Kübler J, Burgstahler C, Brendel JM, Gassenmaier S, Hagen F, Klingel K et al. Cardiac MRI findings to differentiate athlete's heart from hypertrophic (HCM), arrhythmogenic right ventricular (ARVC) and dilated (DCM) cardiomyopathy. *Int J Cardiovasc Imaging* 2021;**37**:2501–15.
23. Dass S, Suttie JJ, Piechnik SK, Ferreira VM, Holloway CJ, Banerjee R et al. Myocardial tissue characterization using magnetic resonance noncontrast T1 mapping in hypertrophic and dilated cardiomyopathy. *Circ Cardiovasc Imaging* 2012;**5**:726–33.
24. Puntmann VO, Voigt T, Chen Z, Mayr M, Karim R, Rhode K et al. Native T1 mapping in differentiation of normal myocardium from diffuse disease in hypertrophic and dilated cardiomyopathy. *JACC Cardiovasc Imaging* 2013;**6**:475–84.
25. aus dem Siepen F, Buss SJ, Messroghli D, Andre F, Lossnitzer D, Seitz S et al. T1 mapping in dilated cardiomyopathy with cardiac magnetic resonance: quantification of diffuse myocardial fibrosis and comparison with endomyocardial biopsy. *Eur Heart J Cardiovasc Imaging* 2015;**16**:210–6.
26. McDiarmid AK, Swoboda PP, Erhayim B, Lancaster RE, Lyall GK, Broadbent DA et al. Athletic cardiac adaptation in males is a consequence of elevated myocyte mass. *Circ Cardiovasc Imaging* 2016;**9**:e003579.
27. Mordi I, Carrick D, Bezerra H, Tzemos N. T1 and T2 mapping for early diagnosis of dilated non-ischaemic cardiomyopathy in middle-aged patients and differentiation from normal physiological adaptation. *Eur Heart J Cardiovasc Imaging* 2015;**17**:797–803.
28. D'Andrea A, Riegler L, Morra S, Scarafile R, Salerno G, Cocchia R et al. Right ventricular morphology and function in top-level athletes: a three-dimensional echocardiographic study. *J Am Soc Echocardiogr* 2012;**25**:1268–76.
29. Conti V, Migliorini F, Pilone M, Barriopedro MI, Ramos-Álvarez JJ, Montero FJC et al. Right heart exercise-training-adaptation and remodelling in endurance athletes. *Sci Rep* 2021;**11**:22532.
30. Manca P, Nuzzi V, Cannatà A, Castrichini M, Bromage DI, De Luca A et al. The right ventricular involvement in dilated cardiomyopathy: prevalence and prognostic implications of the often-neglected child. *Heart Fail Rev* 2022;**27**:1795–805.
31. Schalla S, Jaarsma C, Bekkers SC, Waltenberger J, Dennert R, Crijns HJ et al. Right ventricular function in dilated cardiomyopathy and ischemic heart disease: assessment with non-invasive imaging. *Neth Heart J* 2015;**23**:232–40.
32. Gulati A, Ismail TF, Ali A, Hsu LY, Gonçalves C, Ismail NA et al. Microvascular dysfunction in dilated cardiomyopathy: a quantitative stress perfusion cardiovascular magnetic resonance study. *JACC Cardiovasc Imaging* 2019;**12**:1699–708.
33. Montero D, Walther G, Diaz-Cañestro C, Pyke KE, Padilla J. Microvascular dilator function in athletes: a systematic review and meta-analysis. *Med Sci Sports Exerc* 2015;**47**:1485–94.
34. Claessen G, De Bosscher R, Janssens K, Young P, Dausin C, Claeys M et al. Reduced ejection fraction in elite endurance athletes: clinical and genetic overlap with dilated cardiomyopathy. *Circulation* 2024;**149**:1405–15.
35. Junttila MJ, Holmström L, Pykäs K, Mantere T, Kaikkonen K, Porvari K et al. Primary myocardial fibrosis as an alternative phenotype pathway of inherited cardiac structural disorders. *Circulation* 2018;**137**:2716–26.