

This is a repository copy of *Probing diffusion and perfusion in idiopathic pulmonary fibrosis* with hyperpolarised xenon and dynamic contrast-enhanced magnetic resonance imaging.

White Rose Research Online URL for this paper: http://eprints.whiterose.ac.uk/149632/

Version: Accepted Version

Proceedings Paper:

Weatherley, N.D. orcid.org/0000-0001-5589-2219, Stewart, N.J., Chan, H.F. orcid.org/0000-0002-5382-2097 et al. (10 more authors) (2018) Probing diffusion and perfusion in idiopathic pulmonary fibrosis with hyperpolarised xenon and dynamic contrast-enhanced magnetic resonance imaging. In: Thorax. British Thoracic Society Winter Meeting 2018, 05-07 Dec 2018, London, UK. BMJ Publishing , A44-A45.

https://doi.org/10.1136/thorax-2018-212555.79

© 2018 BMJ Publishing. This is an author-produced version of an abstract subsequently published in Thorax. Uploaded in accordance with the publisher's self-archiving policy. See: http://group.bmj.com/group/rights-licensing/permissions

Reuse

Items deposited in White Rose Research Online are protected by copyright, with all rights reserved unless indicated otherwise. They may be downloaded and/or printed for private study, or other acts as permitted by national copyright laws. The publisher or other rights holders may allow further reproduction and re-use of the full text version. This is indicated by the licence information on the White Rose Research Online record for the item.

Takedown

If you consider content in White Rose Research Online to be in breach of UK law, please notify us by emailing eprints@whiterose.ac.uk including the URL of the record and the reason for the withdrawal request.



Winter BTS 2018 Abstract 350 words (350) 1 table or figure (black and white)

Probing Diffusion and Perfusion in IPF with Hyperpolarised Xenon and Dynamic Contrast Enhanced MRI

Weatherley ND¹; NJ Stewart¹; HF Chan¹, PJC Hughes¹; H Marshall¹; M Austin^{1,2}; L Smith^{1,3}; G Collier¹, M Rao¹, G Norquay¹, SA Renshaw PhD⁴; SM Bianchi PhD²; JM Wild PhD¹

1. POLARIS, Academic Unit of Radiology, University of Sheffield, Sheffield, UK

2. Academic Directorate of Respiratory Medicine, Sheffield Teaching Hospitals NHS Foundation Trust, Sheffield, UK

3. Sheffield Children's Hospital NHS Foundation Trust, Sheffield, UK

4. Department of Infection, Immunity and Cardiovascular Disease, University of Sheffield, UK

Introduction

In spite of recent advances in our understanding of the pathophysiology and treatment of idiopathic pulmonary fibrosis (IPF), clinical assessment remains challenging due to a paucity of clinically sensitive biomarkers. We present a longitudinal pilot study to assess the potential role of magnetic resonance imaging (MRI) techniques in assessing gas diffusion and perfusion in IPF.

<u>Methods</u>

Nineteen patients with IPF, but without echocardiographic evidence of pulmonary hypertension were recruited from a tertiary centre (mean age 71.4 years). All underwent magnetic resonance spectroscopy with inhaled hyperpolarised xenon (129 Xe) MRI. During breath-hold maneuvers, a high-resolution MR spectroscopy sequence acquired MR spectra of 129 Xe dissolved in the pulmonary tissue and plasma (TP) and red blood cell (RBC) compartments. Integrals of RBC and TP spectral peaks were expressed as the ratio RBC:TP. Fifteen participants returned at six months, and twelve returned at 12-months. Five participants died before completing follow-up. In addition, twelve participants agreed to undergo Dynamic Contrast-Enhanced MRI (DCE-MRI) with gadolinium at baseline. Eight returned at 12-months. Parametric maps of bolus transit time across the lungs were produced and a mean transit time across all pixels is reported (MTT). Pulmonary function tests were performed at each visit, including forced vital capacity (FVC) and diffusing capacity of the lungs for carbon monoxide (D_{LCO}).

<u>Results</u>

 129 Xe RBC:TP correlated with both D_{LCO} (r=0.65; p=0.003) and MTT (r=-0.70; 0.008). This relationship with D_{LCO} was preserved at six (r=0.77; p=0.001) and twelve months (r=0.67; p=0.018). However, while D_{LCO} did not significantly change over 12-months (-0.5% median

change; p=0.791) both RBC:TP (-0.08 change; p=0.002) and MTT (1.69s change; p=0.031) demonstrated whole-lung changes. RBC:TP and MTT changes were not significantly correlated (p=0.091) On parametric maps, transit time was increased in basal and peripheral regions of lung tissue (Figure) and progressed in these areas over time.

Conclusion

Hyperpolarised ¹²⁹Xe spectroscopy and DCE-MRI have potential to probe diffusion and perfusion pathophysiology in IPF and are potentially more sensitive to change than existing whole-lung markers of gas exchange. Regional lung mapping is likely to yield highly sensitive metrics, possibly for patient enrichment or detection of treatment response in early intervention studies.

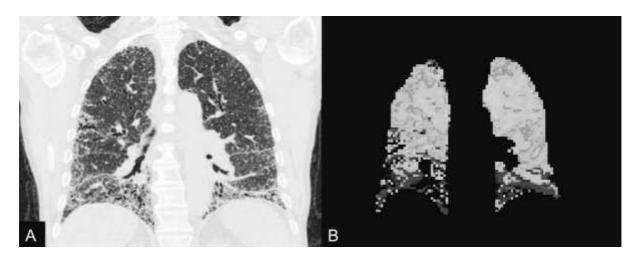

Figure Legend:

Coronal computed tomography slice (A) and parametric pulmonary transit time map derived from dynamic contrast-enhanced magnetic resonance imaging (B). Flow of contrast is slower among regions of reticulation and honeycombing.