



This is a repository copy of *Imaging collateral ventilation in patients with advanced chronic obstructive pulmonary disease: relative sensitivity of 3 He and 129Xe MRI.*

White Rose Research Online URL for this paper:

<https://eprints.whiterose.ac.uk/136445/>

Version: Published Version

Article:

Marshall, H., Collier, G.J., Johns, C.S. et al. (4 more authors) (2019) Imaging collateral ventilation in patients with advanced chronic obstructive pulmonary disease: relative sensitivity of 3 He and 129Xe MRI. *Journal of Magnetic Resonance Imaging*, 49 (4). pp. 1195-1197. ISSN 1053-1807

<https://doi.org/10.1002/jmri.26273>

This is the peer reviewed version of the following article: Marshall et al (2018) Imaging Collateral Ventilation in Patients With Advanced Chronic Obstructive Pulmonary Disease: Relative Sensitivity of 3He and 129Xe MRI, *Journal of Magnetic Resonance Imaging*, which has been published in final form at <https://doi.org/10.1002/jmri.26273>. This article may be used for non-commercial purposes in accordance with Wiley Terms and Conditions for Self-Archiving.

Reuse

This article is distributed under the terms of the Creative Commons Attribution (CC BY) licence. This licence allows you to distribute, remix, tweak, and build upon the work, even commercially, as long as you credit the authors for the original work. More information and the full terms of the licence here:

<https://creativecommons.org/licenses/>

Takedown

If you consider content in White Rose Research Online to be in breach of UK law, please notify us by emailing eprints@whiterose.ac.uk including the URL of the record and the reason for the withdrawal request.



eprints@whiterose.ac.uk
<https://eprints.whiterose.ac.uk/>

Imaging Collateral Ventilation in Patients With Advanced Chronic Obstructive Pulmonary Disease: Relative Sensitivity of ^3He and ^{129}Xe MRI

Helen Marshall,¹ Guilhem J. Collier,¹
Christopher S. Johns,¹ Ho-Fung Chan,¹
Graham Norquay,¹ Rod A Lawson,² and Jim M. Wild¹

To the editor:

Endoscopic lung volume reduction (ELVR) can improve lung function, exercise capacity, and quality of life of patients with severe chronic obstructive pulmonary disease (COPD). The assessment of collateral ventilation is key to the success of ELVR, as collateral ventilation from adjacent lung regions prevents collapse of the target lung segment.¹

The gold standard assessment of collateral ventilation is gas catheter bronchoscopy, but this is an invasive procedure requiring sedation.¹ Assessment of lobar fissure integrity with anatomical computed tomography (CT) can assist in patient selection,^{1,2} but functional measurements of gas movement within the lungs have direct relevance.

Long-range diffusion measurements using hyperpolarized ^3He magnetic resonance imaging (MRI) are sensitive to the effects of collateral ventilation.³ Direct imaging of collateral and delayed ventilation has been demonstrated with time-resolved hyperpolarized ^3He MRI during breath-hold.⁴ However, ^3He has become increasingly scarce and expensive,⁵ motivating a shift towards ^{129}Xe MRI for most applications in the lungs.⁶ The aim of this work was to com-

pare ^3He and ^{129}Xe time-resolved imaging for the detection of delayed and collateral ventilation in patients with severe COPD.

Materials and Methods

Three patients with advanced COPD under consideration for ELVR were scanned using a 1.5T whole-body MRI system (GE HDx, Milwaukee, WI) equipped for hyperpolarized gas imaging. This retrospective analysis was conducted with approval of the research governance and ethics board with a waiver of informed consent. Patients 1 and 2 were 64-year-old females, patient 3 was a 52-year-old male. Patients were positioned supine in a transmit-receive quadrature vest coil (Clinical MR Solutions, Brookfield, WI) tuned to the appropriate resonance frequency of ^3He or ^{129}Xe . Dynamic time-series ventilation images were acquired during breath-hold using a 3D coronal balanced steady-state free-precession sequence with full lung coverage (field of view [FOV] = 40–48 cm, slice number = 22–24), in-plane matrix 64×32 , 10mm slice thickness, and Cartesian centric phase encoding.

100 mL hyperpolarized ^3He (~25% polarization; GE Healthcare, Amersham, UK) and 900 ml N_2 was inhaled from functional residual capacity (FRC). MR sequence parameters: $\theta = 8.5^\circ$, echo time (TE) = 0.5 msec, repetition time (TR) = 1.6 msec, bandwidth (BW) = 167 kHz, scan duration = 21 seconds, and six dynamic volumes acquired at 0, 4, 7, 11, 15, and 19 seconds.

350 mL hyperpolarized ^{129}Xe (129-enriched [86%], ~30% polarization) and 650 ml N_2 was inhaled from FRC. MR sequence parameters: $\theta = 6.5^\circ$, TE = 1.4 msec, TR = 4.5 msec, BW = 16 kHz, scan duration = 23 seconds, and six dynamic volumes acquired at 0, 4, 8, 12, 16, and 20 seconds.

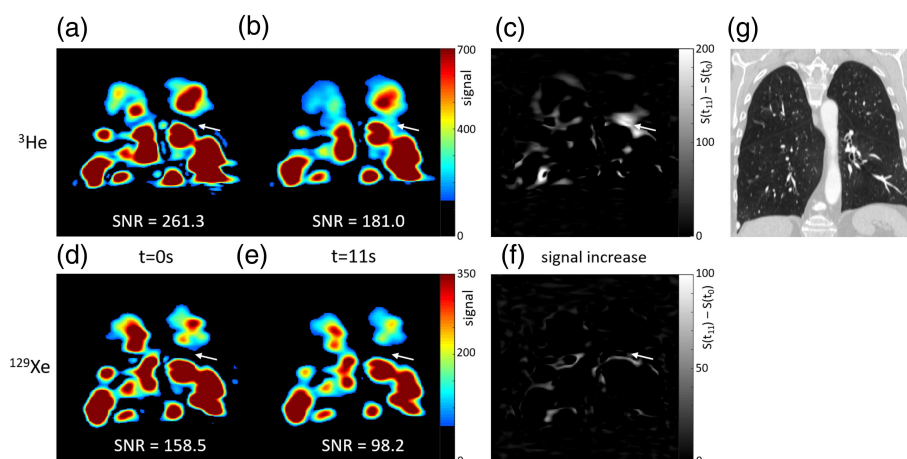

FIGURE 1: ^3He images (top) and ^{129}Xe images (bottom) acquired from patient 1 during breath-hold; (a,d) at the start of the imaging sequence, $t = 0$ sec, and (b,e) after 11 seconds, both shown with the same signal range. (c,f) Maps of signal increase from $t = 0$ sec to $t = 11$ sec. White arrows highlight a region of lung where ^3He signal increased over time, but ^{129}Xe signal did not. The coronal unenhanced thoracic CT (g) showed moderate centrilobular emphysema and hyperinflation, and an intact left oblique fissure. Mean signal-to-noise ratio (SNR) over the whole lung ventilated volume for that timepoint is displayed for a, b, d, and e.

This is an open access article under the terms of the Creative Commons Attribution License, which permits use, distribution and reproduction in any medium, provided the original work is properly cited.

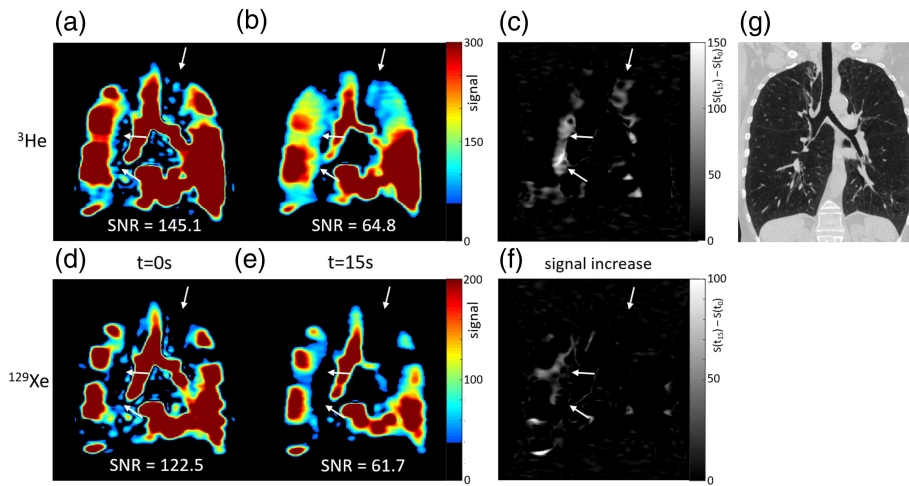

FIGURE 2: ^3He images (top) and ^{129}Xe images (bottom) acquired from patient 2 during breath-hold; (a,d) at the start of the imaging sequence, $t = 0$ sec, and (b,e) after 15 seconds, both shown with the same signal range. (c,f) Maps of signal increase from $t = 0$ sec to $t = 15$ sec. White arrows highlight regions of lung where ^3He signal increased over time, but ^{129}Xe signal did not. (g) CT showed severe centrilobular emphysema and severe hyperinflation, and all fissures appeared intact. Mean SNR over the whole lung ventilated volume for that timepoint is displayed for a, b, d, and e.

To quantify dynamic changes in global lung ventilation, whole lung ventilated volume (VV) was calculated for each timepoint using automated spatial fuzzy C-means segmentation, a methodology which is robust to noise.⁷

The free diffusion coefficient (D) and 1D mean free diffusion path length ($z_{\text{rms}} = \sqrt{2D\Delta t}$) after time Δt ⁸ were estimated for ^3He and ^{129}Xe within the lungs. A volume of 6.6 L of air, corresponding to the average FRC of the three patients, was used to estimate the experimental in situ gas mixture required for the calculation of D.

Volumetric unenhanced thoracic CT images and pulmonary function test results were also reviewed.

Results

Centrilobular emphysema and hyperinflation were evident on the CT images of all patients. Patients 1, 2, and 3 had forced expiratory volume in 1 second of 28.5, 24.7, and 27.4 percent predicted, and

residual volume of 272.1, 291.5, and 223.3 percent predicted, respectively. Patient 1 lost breath-hold after 13 seconds of ^3He data acquisition and after 20 seconds of ^{129}Xe data acquisition; patients 2 and 3 performed both breath-holds successfully.

The figures show ^3He and ^{129}Xe images of gas distribution within the lungs at the first timepoint and a later timepoint during breath-hold. Arrows highlight initially nonventilated lung regions where signal increased over time in the ^3He images, but not in the ^{129}Xe images. Some evidence of delayed ventilation was observed with ^{129}Xe but only within lung regions that were ventilated at $t = 0$ sec with ^3He (Figs. 1–3).

Whole lung ventilated volume increased over time for both gases, but the ratio $\text{VV}_{^3\text{He}}/\text{VV}_{^{129}\text{Xe}}$ was greater at the end of the breath-holds than at $t = 0$ sec. $\text{VV}_{^3\text{He}}/\text{VV}_{^{129}\text{Xe}}$ increased from 1.10 to 1.19 for patient 1, from 1.37 to 1.54 for patient 2, and from 1.25 to 1.31 for patient 3.

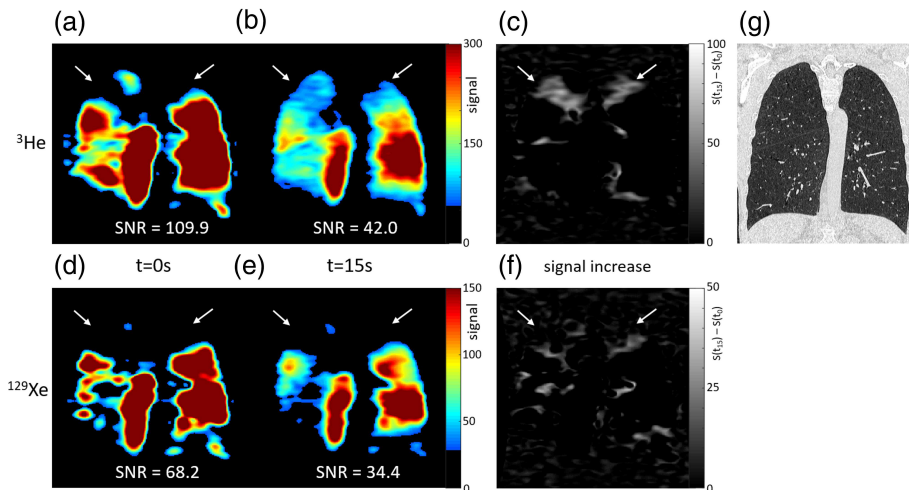

FIGURE 3: ^3He images (top) and ^{129}Xe images (bottom) acquired from patient 3 during breath-hold; (a,d) at the start of the imaging sequence, $t = 0$ sec, and (b,e) after 15 seconds, both shown with the same signal range. (c,f) Maps of signal increase from $t = 0$ sec to $t = 15$ sec. White arrows highlight regions of lung where ^3He signal increased over time, but ^{129}Xe signal did not. (g) CT showed severe centrilobular emphysema and hyperinflation, and all fissures appeared intact. Mean SNR over the whole lung ventilated volume for that timepoint is displayed for a, b, d, and e.

The ratio of ^{129}Xe diffusivity to ^3He diffusivity within the hyperinflated lungs of a patient with an FRC of 6.6 L was 0.15 for the estimated experimental gas mixtures ($D_{(^{129}\text{Xe-air, lungs})} = 0.13 \text{ cm}^2 \text{ s}^{-1}$, $D_{(^3\text{He-air, lungs})} = 0.87 \text{ cm}^2 \text{ s}^{-1}$). This was associated with a mean free diffusion path length of 2.0 cm for ^{129}Xe and 5.1 cm for ^3He on the time-course of the time-resolved experiment ($\Delta t = 15 \text{ sec}$).

Discussion

The visualization of delayed and collateral ventilation with ^3He but not with ^{129}Xe , and the increased $VV_{^3\text{He}}/VV_{^{129}\text{Xe}}$ ratio at the end of the breath-holds compared to $t = 0 \text{ sec}$, are likely due to the large difference in diffusivity between the gas mixtures used. The observation of reduced ventilated volume in ^{129}Xe images when compared to ^3He images acquired from the same patients with COPD has been reported before for single timepoint ventilation imaging.⁹ The diffusion coefficient of ^{129}Xe diluted in air ($0.14 \text{ cm}^2 \text{ s}^{-1}$)⁸ is closer to that of air alone ($0.22 \text{ cm}^2 \text{ s}^{-1}$)¹⁰ than ^3He diluted in air ($0.86 \text{ cm}^2 \text{ s}^{-1}$).⁸ However, the higher diffusivity of ^3He highlights delayed ventilation which would take place on a longer time-scale for pure air rather than the ^3He -air mixture used for imaging; for example, it would take 60 seconds for pure air to travel the same mean free diffusion path length as the ^3He -air mixture within the lungs would travel in 15 seconds. Even if it were feasible to image ^3He and ^{129}Xe at the same mean free diffusion path length, other inherent differences between the two gases, such as increased density and viscosity of ^{129}Xe compared to ^3He , may affect the relative sensitivity of ^3He and ^{129}Xe MRI.

In conclusion, although the number of patients studied was small, all showed instances where delayed and collateral ventilation were detected with ^3He MRI but not observed using ^{129}Xe MRI, indicating a limitation of time-resolved ^{129}Xe MRI for this emergent application.

Acknowledgments

We thank David Capener and Jody Bray for patient scanning, Jenny Rodgers and Leanne Armstrong for patient scheduling, and Oliver Rodgers for polarizer operation.

Grant Support

This work was funded by the Medical Research Council (MR/M008894/1) and the National Institute of Health Research (NIHR-RP-R3-12-027). The views expressed in this publication are

those of the authors and not necessarily those of the National Health Service, the National Institute for Health Research or the Department of Health.

¹Academic Unit of Radiology, University of Sheffield, Sheffield, UK,
²Department of Respiratory Medicine, Sheffield Teaching Hospitals NHS Trust, Sheffield, UK

References

1. Slebos DJ, Shah PL, Herth FJ, Valipour A. Endobronchial valves for endoscopic lung volume reduction: best practice recommendations from expert panel on endoscopic lung volume reduction. *Respiration* 2017;93: 138–150.
2. Koster TD, van Rikxoort EM, Huebner RH, et al. Predicting lung volume reduction after endobronchial valve therapy is maximized using a combination of diagnostic tools. *Respiration* 2016;92:150–157.
3. Woods JC, Yablonskiy DA, Choong CK, et al. Long-range diffusion of hyperpolarized ^3He in explanted normal and emphysematous human lungs via magnetization tagging. *J Appl Physiol* (1985) 2005;99: 1992–1997.
4. Marshall H, Deppe MH, Parra-Robles J, et al. Direct visualisation of collateral ventilation in COPD with hyperpolarised gas MRI. *Thorax* 2012;67: 613–617.
5. Shea DA, Morgan D. The helium-3 shortage: supply, demand, and options for congress. Congressional Research Service, Library of Congress, Technical Report: R41419:7–5700; 2010.
6. Stewart NJ, Chan HF, Hughes PJC, et al. Comparison of (^3He) and (^{129}Xe) MRI for evaluation of lung microstructure and ventilation at 1.5T. *J Magn Reson Imaging* 2018 [Epub ahead of print].
7. Hughes PJC, Horn FC, Collier GJ, Biancardi A, Marshall H, Wild JM. Spatial fuzzy c-means thresholding for semiautomated calculation of percentage lung ventilated volume from hyperpolarized gas and (^1H) MRI. *J Magn Reson Imaging* 2018;47:640–646.
8. Chen XJ, Moller HE, Chawla MS, et al. Spatially resolved measurements of hyperpolarized gas properties in the lung in vivo. Part I: diffusion coefficient. *Magn Reson Med* 1999;42:721–728.
9. Kirby M, Svenningsen S, Owrangi A, et al. Hyperpolarized ^3He and ^{129}Xe MR imaging in healthy volunteers and patients with chronic obstructive pulmonary disease. *Radiology* 2012;265:600–610.
10. E.L. C. *Diffusion: Mass transfer in fluid systems*. New York: Cambridge University Press; 1997.

DOI: 10.1002/jmri.26273

Level of Evidence: 3

Technical Efficacy Stage: 2