

This is a repository copy of A surface-based approach to determine key spatial parameters of the acetabulum in a standardized pelvic coordinate system.

White Rose Research Online URL for this paper: http://eprints.whiterose.ac.uk/129037/

Version: Accepted Version

Article:

Chen, X., Jia, P., Wang, Y. et al. (4 more authors) (2018) A surface-based approach to determine key spatial parameters of the acetabulum in a standardized pelvic coordinate system. Medical Engineering and Physics, 52. pp. 22-30. ISSN 1350-4533

https://doi.org/10.1016/j.medengphy.2017.11.009

Reuse

This article is distributed under the terms of the Creative Commons Attribution-NonCommercial-NoDerivs (CC BY-NC-ND) licence. This licence only allows you to download this work and share it with others as long as you credit the authors, but you can't change the article in any way or use it commercially. More information and the full terms of the licence here: https://creativecommons.org/licenses/

Takedown

If you consider content in White Rose Research Online to be in breach of UK law, please notify us by emailing eprints@whiterose.ac.uk including the URL of the record and the reason for the withdrawal request.



A surface-based approach to determine key spatial parameters of the acetabulum in a standardized pelvic coordinate system

```
Xiaojun Chen ^{a,*}, Pengfei Jia ^a, Yiping Wang ^a, Henghui Zhang ^b, Liao Wang ^b,^*, Zeike A. Taylor ^c, and Alejandro F. Frangi ^c
```

^a Institute of Biomedical Manufacturing and Life Quality Engineering, School of Mechanical Engineering, Shanghai Jiaotong University, Shanghai, China

^b Shanghai Key Laboratory of Orthopaedic Implants, Department of Orthopaedics, Shanghai Nine People's Hospital Affiliated to Shanghai Jiao Tong University School of Medicine, Shanghai, China ^c Center for Computational Imaging and Simulation Technologies in Biomedicine, The University of Sheffield, S1 3JD, Sheffield, UK

- 1 *Address correspondence to:
- 3 1. Xiaojun Chen, PhD
- 4 Room 805, School of Mechanical Engineering, Shanghai Jiao Tong University, Dongchuan Road 800,
- 5 Minhang District, Shanghai, China
- 6 Post Code: 200240

2

10

17

18

19

- 7 E-mail: xiaojunchen@163.com
- 8 Tel: (+86) -13472889728, (+86) 21-62816517
- 9 Fax: (+86)21-34206847
- 11 2. Liao Wang, MD
- Department of Orthopaedics, Shanghai Nine People's Hospital Affiliated to Shanghai Jiao Tong University
- 13 School of Medicine, Zhizaoju Road 639, Huangpu District, Shanghai, China
- 14 Post Code: 200011
- 15 E-mail: wang821127@163.com
- 16 Tel: (+86)13564737682

Abstract

Accurately determining the spatial relationship between the pelvis and acetabulum is challenging due to their inherently complex three-dimensional (3D) anatomy. A standardized 3D pelvic coordinate system (PCS) and the precise assessment of acetabular orientation would enable the relationship to be determined. We present a surface-based method to establish a reliable PCS and develop software for semi-automatic measurement of acetabular spatial parameters. Vertices on the acetabular rim were manually extracted as an eigenpoint set after 3D models were imported into the software. A reliable PCS consisting of the anterior pelvic plane, midsagittal pelvic plane, and transverse pelvic plane was then computed by iteration on mesh data. A spatial circle was fitted as a succinct description of the acetabular rim. Finally, a series of mutual spatial parameters between the pelvis and acetabulum were determined semi-automatically, including the center of rotation, radius, and acetabular orientation. Pelvic models were reconstructed based on high-resolution computed tomography images. Inter- and intra-rater correlations for measurements of mutual spatial parameters were almost perfect, showing our method affords very reproducible measurements. The approach will thus be useful for analyzing anatomic data and has potential applications for preoperative planning in individuals receiving total hip arthroplasty.

Key words: surface-based, acetabulum, pelvic coordinate system, total hip arthroplasty, computer assisted surgery

1. Introduction

Total hip arthroplasty (THA) is considered to be a successful treatment for patients with end-stage hip osteoarthritis [1]. Diseases and surgical procedures of the hip are inherently three-dimensional (3D), occurring in and around the proximal femur and the acetabulum. With the advent of cementless implants, the orientation of the femoral component must be consistent with the geometry of the femoral medullary cavity. Correct implantation of the acetabular component in THA is critical with respect to long-term survival as well as short-term complications [2].

Lewinnek et al. [3] proposed a safe zone for the placement of the acetabular component based on radiological analysis of the dislocation rates among 300 THAs. They recommended two related two-dimensional (2D) parameters for defining the safe zone, including an inclination of 40° (standard deviation [SD] 10°) and an anteversion of 15° (SD 10°)

> REPLACE THIS LINE WITH YOUR PAPER IDENTIFICATION NUMBER (DOUBLE-CLICK HERE TO EDIT)

relative to the anterior pelvic plane (APP). This so-called safe zone is widely applied to guide the placement of the acetabular component, although the ranges for the inclination and anteversion remain unknown. The native orientation of the acetabulum or the transverse acetabular ligament [4] have also been used as guides, with satisfactory outcomes. However, the complex 3D geometry of the anatomic landmarks makes the determination and description of their orientations difficult [5, 6], especially when the mutual relationship of the acetabulum and pelvis is considered. These complex anatomic structures do not allow for accurate measurement of their 3D orientations based on the 2D images provided by radiography or traditional axial tomography [7-13]. In addition to the orientation [14, 15] of the acetabulum, other mutual spatial parameters, such as the center of rotation, remain unknown, despite their importance for successful hip joint reconstruction and the restoration of hip biomechanics [16]. Knowledge of these parameters will also benefit further biomechanical and anatomical research.

To further clarify the spatial relationship between the acetabulum and pelvis, and especially the acetabular orientation, a reliable pelvic coordinate system (PCS) is required [15, 17-21]. A reliable PCS consisting of the APP, midsagittal pelvic plane (MSP), and transverse pelvic plane (TPP) is very important for the successful alignment of the acetabular component. The APP, a plane defined by the bilateral anterior superior iliac spines (ASIS) and the midpoint between the bilateral pubic tubercles, has the potential to be used to establish a reliable PCS. However, manual selection of these anatomic landmarks does not reliably define the APP. A surface-based approach has been proposed in [22, 23] to overcome this drawback. By manually selecting both ASISs and pubic tubercles on partly homologous surface patches, the APP can be reliably computed by an iterative algorithm. The MSP and TPP can also be computed as the mirror plane associated with both ASIS regions by using an iterative closest point (ICP) algorithm. We hypothesize that a reliable PCS can be established from the APP, MSP, and TPP. Semi-automatically selected points on the osseous ridge of the acetabulum have been used to generate a best-fit circle for describing acetabular orientation [24]. Here we describe a novel method to measure the 3D acetabular orientation and center of rotation relative to the new PCS. The proposed method was recently used to study acetabular orientation statistics within a cohort of Chinese subjects [25]. In the present contribution, we describe in detail the technical aspects of the method, and investigate the intra- and inter-observer consistency of its results.

> REPLACE THIS LINE WITH YOUR PAPER IDENTIFICATION NUMBER (DOUBLE-CLICK HERE TO EDIT)

2. Methods

In this study, we present a unique algorithm to analyze various parameters related to the acetabulum, and a 3D software implementation of the same. The processing and image rendering tools of the software are based on the open-source libraries Insight Toolkit (ITK) and Visualization Toolkit (VTK). Surface models are reconstructed from computed tomography (CT) data volumes through the threshold and region-growing segmentation method using 3D Slicer 4.2 (Surgical Planning Laboratory, Brigham and Women's Hospital, Harvard Medical School, United States, http://www.slicer.org/). After reconstruction, 3D models of the acetabulum are imported into our software. By manually selecting some anatomic landmarks on the model, the software can automatically calculate acetabular spatial parameters. The entire acetabular rim, less the notch, is required to determine the actual 3D orientation of the acetabulum's aperture. To achieve this, a 3D PCS needs to be established before acetabular measurements.

2.1 Standardized pelvic coordinate system

Four initial markers are manually located on the anatomical landmarks to begin the analysis (Fig. 1). Spheres with centers at each initial marker are used to clip points on the surface model. The spherical implicit function F for clipping is

$$F = \overline{OP}^2 - R^2, \tag{1}$$

where $P \in U_{pelvis}$ is a point on the surface model U_{pelvis} ; R is the radius of the sphere, which should be large enough to cover the landmark; and \overline{OP} is the distance between P and the sphere center O. Thus, four clipped point sets are used in the APP and MSP computations.

> REPLACE THIS LINE WITH YOUR PAPER IDENTIFICATION NUMBER (DOUBLE-CLICK HERE TO EDIT)

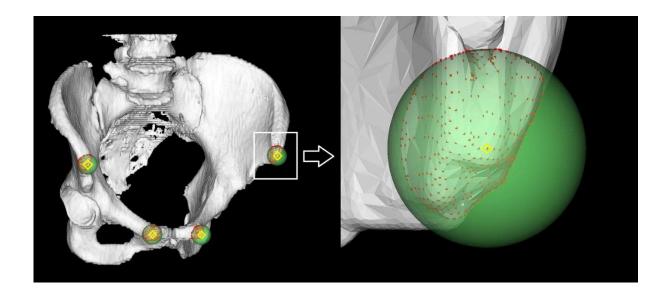

Fig. 1. Clipping landmark point sets on the pelvic surface. Four initial markers (yellow) are manually defined at positions near the landmarks.

Point sets (red) are clipped using a spherical implicit function (green region; see equation (1)).

2.1.1 Anterior pelvic plane

The APP can be considered as a tangent plane containing the ASISs and the pubic tubercles. The initial APP consists of the initial ASIS marker bilaterally and the midpoint between the markers on the left and right pubic tubercles. At each step of the iteration, points in the clipped point set are sorted by their displacement relative to the APP determined by the current markers. The most anterior point becomes the next marker, and the APP is recomputed (Fig. 2). The algorithm will converge on a solution after several iterations. The general computation process can be described by the following steps:

99

100

101

102

103

104

105

106

107

108

109

- Fig. 2. Schematic diagram of the APP iteration. Automatically searching the most anterior point on the landmarks (red), markers are modified from M^0 to M^2 (yellow \rightarrow blue \rightarrow green) within a few steps. The corresponding normal vector of the APP changes from \mathbf{n}_0 to \mathbf{n}_2 .
 - 1. Manually locate initial markers M_i^0 (i is left ASIS, right ASIS, left pubic tubercle, or right pubic tubercle).
 - 2. For markers M_i^k , compute the midpoint M_{mid}^k between pubic tubercles and create a plane APP^k with normal vector \mathbf{n}^k defined by bilateral M_{ASIS}^k and M_{mid}^k .
 - 3. Select vertices near the markers using the spherical function in (1) (points outside of the sphere are removed). Traverse every point and compute their distance to the plane APP^k (\mathbf{n}^k is the positive direction).
 - 4. If the points with maximal distance to APP^k are not the same as markers M_i^k , go to step 2; else go to step 5.
 - 5. Output the last plane APP^k and normal vector \mathbf{n}^k to be the optimal APP solution.

2.1.2 Midsagittal plane

The MSP is computed as the mirror plane associated with approximately symmetrical structures in the pelvis. An initial estimate of the MSP passing through the midpoint between ASISs with a normal vector (1,0,0) in the world coordinate system is used to mirror the original shape (Fig. 3).



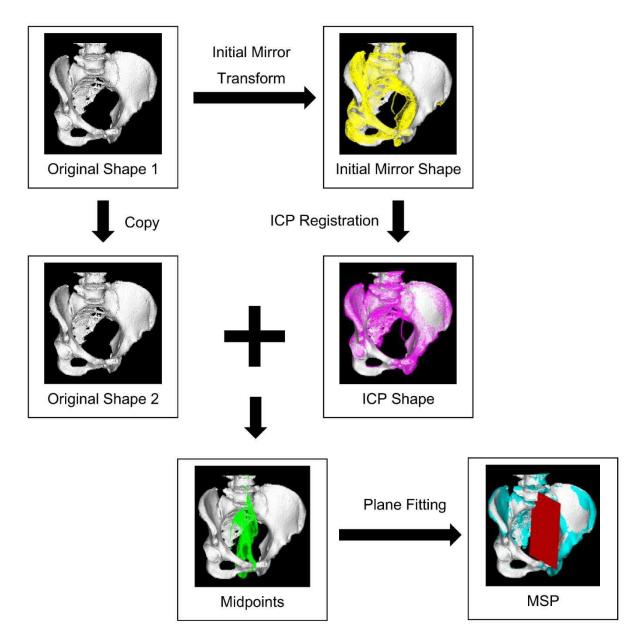

Fig. 3. MSP computation pipeline.

Then, the initial mirror shape is registered with the original shape using the ICP algorithm. After iterative computation, the optimal registration transform is

$$T_{opt} = T_{ICP}T_{IM}, (2)$$

where T_{IM} is the initial mirror transform and T_{ICP} is the rigid ICP transform. However, T_{opt} is actually an affine transform rather than the optimal mirror transform of the pelvis. Based on the order of surface points listed in the data, each midpoint between the original position and the position after transform T_{opt} is calculated to form a midpoint set.

Because these points are all considered to be on the optimal mirror plane, a fitted least-squares plane (Fig. 4) should be the MSP solution at the end of the computation.

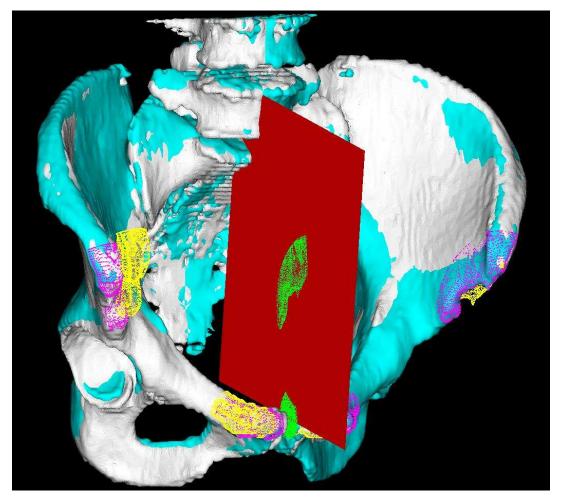

Fig. 4. MSP computation process. The initial mirrored shape (yellow) is transformed to maximally fit the original shape (white) after ICP registration. The midpoints (green) between corresponding points in the original shape and registered shape (purple) are used to fit a least-squares MSP (red). Visualization of the optimal mirrored pelvis (indigo) after MSP modification indicates a good result.

From the clinical perspective, the ASISs and pubic tubercles could provide a reliable reference because they are easily accessible when the patient is in the lateral position. However, from the graphical perspective, taking the entire pelvis into account would provide a benefit, such as a more accurate estimate.

2.1.3 The origin of the PCS and transverse plane

Because the APP and MSP are computed without a perpendicularity constraint, it is necessary to modify one of them to guarantee perpendicularity. We recommend modifying the MSP rather than the APP because the MSP has a higher clinical significance. The normal vectors associated with the MSP and the APP provide the orientation of two coordinate axes, and the orientation of the third coordinate axis is determined by a cross-product computation as

 $n_{TPP} = n_{MSP} \times n_{APP}, \tag{3}$

- where n_{APP} , n_{MSP} , and n_{TPP} are the normal vectors of the APP, MSP, and TPP, respectively. A guaranteed
- perpendicular MSP normal n'_{MSP} is then computed from

$$\mathbf{n}'_{MSP} = \mathbf{n}_{APP} \times \mathbf{n}_{TPP}. \tag{4}$$

- To compute the pelvic origin O_{PCS} , one of the markers on the APP is projected onto the MSP and then projected onto the
- 137 TPP.

138

139

2.2 Acetabular anatomy

2.2.1 Acetabular opening circle

- A recently published method introduced the use of a three-point circle as an initial estimate of the acetabular rim [24].
- However, the rim is usually not precisely circular. Our proposed method takes this into account. First, a series of nodes are
- manually located along the curved osseous ridge, and a cubic interpolation is used to build a B-spline path (Fig. 5). Then,
- surface points near the rim path are selected using a Boolean combination of spherical implicit functions. The clipping
- 144 function that takes the minimum value of all implicit functions is

145
$$F = \min(F_1, F_2, ..., F_n)$$
 (5)

- where F_i is a single spherical implicit function, as shown in (1), with its center at a point on the rim path and n is the
- number of rim points.

> REPLACE THIS LINE WITH YOUR PAPER IDENTIFICATION NUMBER (DOUBLE-CLICK HERE TO EDIT)

Fig. 5. Acetabular opening circle and axis determination. With about 20 nodes (black dots) manually located on the osseous ridge, a B-spline path (green) is built as the rim path using cubic interpolation. Points (red) on the surface model and near the rim path are collected to fit a least-squares spatial circle (blue grid). The center of rotation (purple sphere) and the normal axis of the opening plane (purple line) are computed.

These points on the rim represent many important anatomic parameters of the acetabulum, such as orientation, shape, and size. Spatial circle fitting is a convenient approach used to analyze the rim points. Here, we use a least-squares spatial circle, which is actually the intersection between a sphere and a plane that are separately fitted. Finally, the anatomic parameters of the acetabulum, such as those listed above (orientation, shape and size) can be easily computed from the acetabular opening circle in the PCS.

2.2.2 Acetabular orientation in PCS

Standard measures of anteversion and inclination of the acetabular axis have been introduced elsewhere [6]. The axis vector \mathbf{n}_a representing the acetabular orientation calculated by the plane fitting is in the image data coordinate system and the acetabular parameter calculation must be based on the standardized PCS, describing the orientation of the acetabulum in 3D space. For the illustration of the PCS, please refer to Fig. 3. in [25].

To determine these measures in the PCS, the acetabular axis should be transformed in advance as

$$M_{r} = \begin{bmatrix} \boldsymbol{n}_{MSP} & \boldsymbol{n}_{APP} & \boldsymbol{n}_{TPP} \\ 1 & 1 \end{bmatrix}_{4\times4}$$

$$M_{t} = \begin{bmatrix} I & O_{PCS} \\ 1 \end{bmatrix}_{4\times4}$$

$$\boldsymbol{n}'_{a} = M_{t} M_{r} M_{t}^{-1} \boldsymbol{n}_{a}$$

$$(6)$$

where M_r and M_t are the rotation and translation matrices about the PCS, respectively; n'_a is the transformed direction

> REPLACE THIS LINE WITH YOUR PAPER IDENTIFICATION NUMBER (DOUBLE-CLICK HERE TO EDIT) <

vector of the acetabular axis; and I is an identity matrix. With the normalized vector $\mathbf{n}'_a(x, y, z)$, the acetabular orientation parameters are computed as

$$\begin{cases} \tan(OA) = y/z \\ \tan(OI) = |x|/\sqrt{y^2 + z^2} \\ \tan(RA) = -y/\sqrt{z^2 + x^2} \\ \tan(RI) = -|x|/z \end{cases}$$

$$\begin{cases} \tan(AA) = -y/|x| \\ \tan(AI) = -\sqrt{x^2 + y^2}/z \end{cases}$$
(7)

where OA is operative anteversion; OI is operative inclination; RA is radiographic anteversion; RI is radiographic inclination; AA is anatomical anteversion; AI is anatomical inclination. (As shown in Fig 6., red represents anterversion and blue is inclination. The green arrow represents the acetabular axis.)

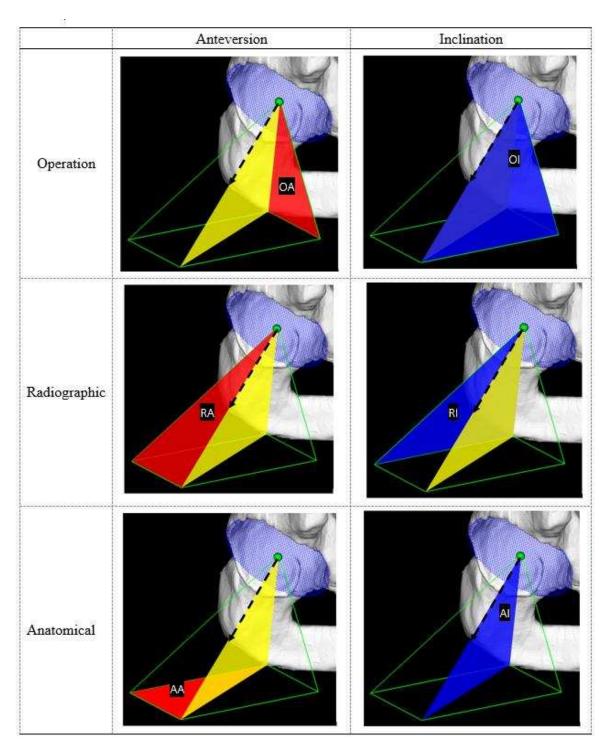

Fig. 6. Definition of the acetabular version

3. Experiment and evaluation

172

173

174

175

A 3D software package called "Acetabulometer", was developed to execute the algorithm described above, and to

> REPLACE THIS LINE WITH YOUR PAPER IDENTIFICATION NUMBER (DOUBLE-CLICK HERE TO EDIT)

render the results of acetabular orientation. After importing the model, our proposed semi-automatic system can quickly calculate the orientation.

For evaluation experiments, the right acetabulum was chosen. High-resolution CT data with a slice thickness of 1 mm and an average in-plane (x-y) resolution of 0.977 mm of 88 normal people (mean age of 43 ± 27 years, 51 male and 37 female) receiving pelvic scans for reasons not related to orthopedic conditions were selected from Shanghai Nine People's Hospital institution's database.

It is important to evaluate the accuracy of the APP and MSP computations. Theoretically, the APP is a unique solution, and practically it can be obtained after at most four iterations. Rapid convergence required only one iteration in 60 cases (68.5%), two iterations in 21 cases (23.9%), three iterations in 5 cases (5.7%), and four iterations in 2 cases (2.3%). The average number of iterations was 1.42 ± 0.33 , and the maximum was 4. Due to the complex 3D morphology of the pelvis, evaluation of the MSP computation should also be surface-based. The point-to-surface distances between the mirror pelvis and the original pelvis for every vertex of the model (Fig. 7) averaged over all 88 subjects was 1.34 ± 0.49 mm. As illustrated in Fig. 3, the ICP shape is the optimal mirror shape.

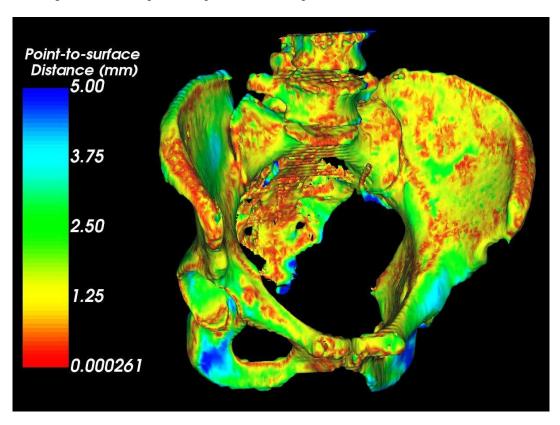

Fig. 7. Color-coded point-to-surface distances between the mirror pelvis and the original pelvis for every vertex.

This method performed well in the determination for all of the 88 subjects. The major error source from observers was the randomness of the placement of the initial markers, especially for the two endpoints of the rim path. Different observers placed the endpoints at different positions on the osseous ridge or in the notch. To evaluate the differences among raters and surface models, we produced three surface models of a random patient using different threshold values in segmentation, mesh smoothing, and decimation in reconstruction. Taking the parameter of the radiographic anteversion of acetabulum as an example, the experiment for the patient showed that values were similar across models and raters (Table 1).

Table 1. Radiographic anteversion of acetabulum with different raters and surface models

Rater Model	Yiping Wang	Henghui Zhang	Liao Wang	SD
Surface Model 1	21.09°	21.52°	20.99°	0.23°
Surface Model 2	21.06°	21.04°	20.84°	0.099°
Surface Model 3	21.21°	20.69°	21.5°	0.33°
SD	0.065°	0.34°	0.28°	

Henghui Zhang and Liao Wang are clinical raters, while Yiping Wang is a technical rater.

The intra-class correlation coefficient (ICC) evaluation is a two-way analysis of variance model that accounts for random effects of both different users and subjects and it has been widely adopted to assess the reliability for a group of typical users [26]. In this study, ICC scores on anteversion and inclination in the standard angular definitions (operative, radiographic, and anatomic) and the radius of the acetabular rim were used to evaluate the reliability. Three trials were independently performed by three raters (Yiping Wang, Henghui Zhang, and Liao Wang) on all subjects. Raters started with raw DICOM (Digital Imaging and Communications in Medicine) images and performed all operations such as thresholding, segmentation, reconstruction, and initial marker placement using the 3D software. Both intra- (Table 2) and inter-rater (Table 3) ICC scores on these measures are high, indicating that the algorithms are very reliable and capable of accomplishing repetitive measurements for mass patient data.

Table 2. Single measure intra-rater reliability

Rater Parameter	Yiping Wang	Henghui Zhang	Liao Wang
Radius	0.9990 (0.9976 to 0.9996)	0.9893 (0.9755 to 0.9959)	0.9984 (0.9964 to 0.9994)
OA (operative anteversion)	0.9998 (0.9995 to 0.9999)	0.9986 (0.9968 to 0.9995)	0.9998 (0.9996 to 0.9999)
OI (operative inclination)	0.9989 (0.9975 to 0.9996)	0.9924 (0.9826 to 0.9971)	0.9988 (0.9972 to 0.9995)
RA (radiographic anteversion)	0.9998 (0.9996 to 0.9999)	0.9990 (0.9977 to 0.9996)	0.9998 (0.9996 to 0.9999)

RI (radiographic inclination)	0.9981 (0.9957 to 0.9993)	0.9893 (0.9756 to 0.9959)	0.9987 (0.9970 to 0.9995)
AA (anatomical anteversion)	0.9998 (0.9996 to 0.9999)	0.9989 (0.9976 to 0.9996)	0.9998 (0.9995 to 0.9999)
AI (anatomical inclination)	0.9985 (0.9966 to 0.9994)	0.9910 (0.9794 to 0.9966)	0.9990 (0.9976 to 0.9996)

The values are given as the intra-rater ICC scores, with the 95% confidence interval in parentheses, for single measures in terms of absolute agreement (an ICC of approximately 0.90 to 1.00 for Cronbach alpha can be considered almost perfect).

Table 3. Single measure inter-rater reliability

Parameter Trial	Trial 1	Trial 2	Trial 3
Radius	0.9981 (0.9956 to 0.9993)	0.9988 (0.9757 to 0.9994)	0.9985 (0.9965 to 0.9994)
OA (operative anteversion)	0.9997 (0.9992 to 0.9999)	0.9998 (0.9990 to 0.9999)	0.9997 (0.9996 to 0.9999)
OI (operative inclination)	0.9979 (0.9952 to 0.9992)	0.9974 (0.9969 to 0.9991)	0.9982 (0.9978 to 0.9995)
RA (radiographic anteversion)	0.9998 (0.9995 to 0.9999)	0.9998 (0.9997 to 0.9999)	0.9998 (0.9996 to 0.9999)
RI (radiographic inclination)	0.9966 (0.9921 to 0.9987)	0.9963 (0.9956 to 0.9973)	0.9977 (0.9970 to 0.9987)
AA (anatomical anteversion)	0.9997 (0.9994 to 0.9999)	0.9999 (0.9998 to 0.9999)	0.9998 (0.9996 to 0.9999)
AI (anatomical inclination)	0.9973 (0.9938 to 0.9990)	0.9980 (0.9977 to 0.9985)	0.9978 (0.9956 to 0.9986)

The values are given as the inter-rater ICC scores, with the 95% confidence interval in parentheses, for single measures in terms of absolute agreement (an ICC of approximately 0.90 to 1.00 for Cronbach alpha can be considered almost perfect).

4. Discussion and conclusion

We have presented a novel surface-based approach to determine key spatial parameters of the acetabulum. A new PCS consisting of the APP, MSP, and TPP was derived from a 3D pelvic surface model. Based on the PCS, critical acetabular parameters can be determined semi-automatically. High efficiency was achieved for the entire algorithm procedure while enabling highly reproducible measurements of acetabular spatial parameters, with almost perfect interand intra-rater ICC scores.

Compared with the MSP determination using simple landmark points, the surface-based approach maximally reduces manual error of acetabular angle measurements and greatly improves the reliability. The computation time depends on the number of points on the surface model and the number of iterations in the ICP algorithm. In this study, we chose at most 50 iterations as adequate and 0.001 mm as the maximum mean distance. The number of vertices on each pelvis model was about 300,000. The time consumption was less than 2 seconds after selection of the four initial points for each case using a standard PC, which is comparable with the study reported by Fieten et al. [22].

> REPLACE THIS LINE WITH YOUR PAPER IDENTIFICATION NUMBER (DOUBLE-CLICK HERE TO EDIT)

A better description of the acetabulum should be a spatial circle. Different investigators have taken different approaches to modeling acetabular orientation. Higgins et al. [24] presented a best-fit plane for describing the acetabular orientation. Jóźwiak et al. [27] presented a set of section planes parallel to the acetabular opening plane to search for an average trend line that joins the centers of the circles fitted by the intersection curve. We took the point set on the acetabular rim as a feature extraction and found that an acetabular circle could provide a succinct description, which helps to determine the center of rotation. A circle with its radius, perimeter, and normal vector can be computed by combining sphere-fitting and plane-fitting algorithms. An average point-to-circle error of 3.03 millimeters was obtained in the circle fitting experiments. However, the main error source is not computational, but rather the complex morphology of the native acetabulum. A better description of every native acetabulum may be an equation of a best-fit curve in a cylindrical coordinate system. Related work is in progress, and we believe that it is meaningful not only for pre-planning and image-guidance of THA interventions, but also for patient-specific design of acetabular prostheses in the future.

Optimal placement of the acetabular prosthesis is critical for the success of THA. However, the target placement for the prosthetic component is still unknown. The current measurement of the native acetabulum as well as the acetabular component is not accurate or reliable without taking the pelvis into account. Our "Acetabulometer" establishes a reliable 3D PCS and measures the critical acetabular parameters based on the reported PCS. Overall, the semi-automated segmentation and measurement system is sufficiently fast, accurate, and reliable to be applied to the analysis of a large sample. Our approach may have the potential to determine the optimal target for the placement of the acetabular component in THA.

Conflict of interests

None declared.

Funding

This study was supported by the Foundation of Science and Technology Commission of Shanghai Municipality

- 253 (15510722200, 16441908400), Shanghai Jiao Tong University Foundation on Medical and Technological Joint Science
- 254 Research (YG2016ZD01, YG2015MS26), The Royal Society International Exchanges scheme (IE140967, IE141258), and
- 255 the EPSRC UK Image-Guided Therapies Network+ (EP/N027078/1) and EPSRC-NIHR HTC Partnership Award 'Plus':
- 256 Medical Image Analysis Network (EP/N026993/1).

Ethical approval

258 Not required.

257

262

263

264 265

266 267

268 269

270

271

References

- 259 260 [1] Kurtz S, Ong K, Lau E, Mowat F, Halpern M. Projections of primary and revision hip and knee arthroplasty in the United States from. Journal of Bone & Joint Surgery. 2007;89:780-5. 261
 - [2] Beckmann J, Lüring C, Tingart M, Anders S, Grifka J, Köck FX. Cup positioning in THA: Current status and pitfalls. A systematic evaluation of the literature. Archives of Orthopaedic & Trauma Surgery. 2009;129:863-72.
 - [3] Lewinnek GE, Lewis JL, Tarr R, Compere CL, Zimmerman JR. Dislocations after total hip-replacement arthroplasties. Journal of Bone & Joint Surgery American Volume. 1978;60:217-20.
 - [4] Archbold HA, Mockford B, Molloy D, Mcconway J, Ogonda L, Beverland D. The transverse acetabular ligament: an aid to orientation of the acetabular component during primary total hip replacement: a preliminary study of 1000 cases investigating postoperative stability. Journal of Bone & Joint Surgery British Volume. 2006;88:883-6.
 - [5] Murray DW. The definition and measurement of acetabular orientation. Journal of Bone & Joint Surgery British Volume. 1993;75:228-32.
 - [6] Maruyama M, Feinberg JR, Capello WN, D'Antonio JA. Morphologic features of the acetabulum and femur: anteversion angle and implant positioning. Clinical Orthopaedics & Related Research. 2001;393:52-65.
 - [7] Chu C, Bai J, Wu X, Zheng G. MASCG: Multi-Atlas Segmentation Constrained Graph method for accurate segmentation of hip CT images. Medical image analysis. 2015;26:173-84.
 - [8] Yokota F, Okada T, Takao M, Sugano N, Tada Y, Tomiyama N, et al. Automated CT segmentation of diseased hip using hierarchical and conditional statistical shape models. Medical Image Computing & Computer-assisted Intervention: Miccai International Conference on Medical Image Computing & Computer-assisted Intervention2013. p. 190-7.
 - [9] Ellingsen LM, Chintalapani G. Robust deformable image registration using prior shape information for atlas to patient registration. Computerized Medical Imaging & Graphics the Official Journal of the Computerized Medical Imaging Society, 2009;34:79-90.
 - [10] Lubovsky O, Peleg E, Joskowicz L, Liebergall M, Khoury A. Acetabular orientation variability and symmetry based on CT scans of adults. International Journal of Computer Assisted Radiology & Surgery. 2010;5:449-54.
 - [11] Stem ES, O'Connor MI, Kransdorf MJ, Crook J. Computed tomography analysis of acetabular anteversion and abduction. Skeletal Radiology. 2006;35:385-9.
 - [12] Ghelman B, Kepler CK, Lyman S, Valle AGD. CT outperforms radiography for determination of acetabular cup version after THA. Clinical Orthopaedics & Related Research. 2009;467:2362-70.
 - [13] Klaue K, Wallin A, Ganz R. CT evaluation of coverage and congruency of the hip prior to osteotomy. Clinical Orthopaedics & Related Research.
 - [14] Rittmeister M, Callitsis C. Factors influencing cup orientation in 500 consecutive total hip replacements. Clinical Orthopaedics & Related Research.
 - [15] Murtha PE, Hafez MA, Jaramaz B. Variations in acetabular anatomy with reference to total hip replacement. Bone & Joint Journal. 2008;90:308-13.
- 275 276 277 278 279 280 281 282 283 284 285 286 287 288 289 290 [16] Dandachli W, Islam SU, Tippett R, Hall-Craggs MA, Witt JD. Analysis of acetabular version in the native hip: comparison between 2D axial CT and 3D CT measurements. Skeletal Radiology. 2011;40:877-83.
- 291 292 [17] Puls M, Ecker TM, Steppacher SD, Tannast M, Siebenrock KA, Kowal JH. Automated detection of the osseous acetabular rim using three-dimensional models of the pelvis. Computers in Biology & Medicine. 2011;41:285-91.
- [18] Foroughi P, Song D, Chintalapani G, Taylor RH, Fichtinger G. Localization of Pelvic Anatomical Coordinate System Using US/Atlas Registration for Total 294 Hip Replacement. Medical Image Computing & Computer-assisted Intervention: Miccai International Conference on Medical Image Computing & Computer-assisted Intervention 2008. p. 871-9.
- [19] Cerveri P, Marchente M, Chemello C, Confalonieri N, Manzotti A, Baroni G. Advanced computational framework for the automatic analysis of the acetabular morphology from the pelvic bone surface for hip arthroplasty applications. Annals of biomedical engineering. 2011;39:2791-806.
- 298 [20] Nikou C, Jaramaz B, Digioia AM, Levison TJ, Description of Anatomic Coordinate Systems and Rationale for Use in an Image-Guided Total Hip 299 Replacement System. International Conference on Medical Image Computing and Computer-Assisted Intervention 2000. p. 1188-94.
- 300 [21] Wu G, Siegler S, Allard P, Kirtley C, Leardini A, Rosenbaum D, et al. ISB recommendation on definitions of joint coordinate system of various joints for 301 the reporting of human joint motion—part I: ankle, hip, and spine. Journal of biomechanics. 2002;35:543-8.
- [22] Fieten L. Surface-based determination of the pelvic coordinate system. Proceedings of SPIE The International Society for Optical Engineering. 303 2009;7261:726138---10.
- 304 [23] Fieten L, Eschweiler J, Fuente MDL, Gravius S, Radermacher K. Automatic extraction of the mid-sagittal plane using an ICP variant. Medical 305 Imaging2008. p. 69180L-L-11.

<

- [24] Higgins SW, Spratley EM, Boe RA, Hayes CW, Jiranek WA, Wayne JS. A novel approach for determining three-dimensional acetabular orientation: results from two hundred subjects. Journal of Bone & Joint Surgery. 2014;96:1776-84.
- [25] Zhang H, Wang Y, Ai S, Chen X, Wang L, Dai K. Three-dimensional acetabular orientation measurement in a reliable coordinate system among one hundred Chinese. Plos One. 2017;12:e0172297.
- [26] Bonett DG. Sample size requirements for estimating intraclass correlations with desired precision. Statistics in Medicine. 2002;21:1331-5.
- 306 307 308 309 310 311 312 [27] Jozwiak M, Rychlik M, Musielak B, Chen BP, Idzior M, Grzegorzewski A. An accurate method of radiological assessment of acetabular volume and orientation in computed tomography spatial reconstruction. BMC Musculoskelet Disord. 2015;16:42.