



UNIVERSITY OF LEEDS

This is a repository copy of *Internal anal sphincter nerves – a macroanatomical and microscopic description of the extrinsic autonomic nerve supply of the internal anal sphincter*.

White Rose Research Online URL for this paper:
<http://eprints.whiterose.ac.uk/123491/>

Version: Supplemental Material

Article:

Stelzner, S, Bottner, M, Kupsch, J et al. (5 more authors) (2018) Internal anal sphincter nerves – a macroanatomical and microscopic description of the extrinsic autonomic nerve supply of the internal anal sphincter. *Colorectal Disease*, 20 (1). O7-O16. ISSN 1462-8910

<https://doi.org/10.1111/codi.13942>

(c) 2017 The Association of Coloproctology of Great Britain and Ireland. This is the peer reviewed version of the following article: Stelzner, S., Böttner, M., Kupsch, J et al, Internal anal sphincter nerves – a macroanatomical and microscopic description of the extrinsic autonomic nerve supply of the internal anal sphincter. *Colorectal Dis*. Accepted Author Manuscript. <https://doi.org/10.1111/codi.13942>. This article may be used for non-commercial purposes in accordance with the Wiley Terms and Conditions for Self-Archiving.

Reuse

Items deposited in White Rose Research Online are protected by copyright, with all rights reserved unless indicated otherwise. They may be downloaded and/or printed for private study, or other acts as permitted by national copyright laws. The publisher or other rights holders may allow further reproduction and re-use of the full text version. This is indicated by the licence information on the White Rose Research Online record for the item.

Takedown

If you consider content in White Rose Research Online to be in breach of UK law, please notify us by emailing eprints@whiterose.ac.uk including the URL of the record and the reason for the withdrawal request.



eprints@whiterose.ac.uk
<https://eprints.whiterose.ac.uk/>

Figures für Paper "Nervi sphincter ani internus" (NSAI)

Stand: 10.05.2017

Figure 1

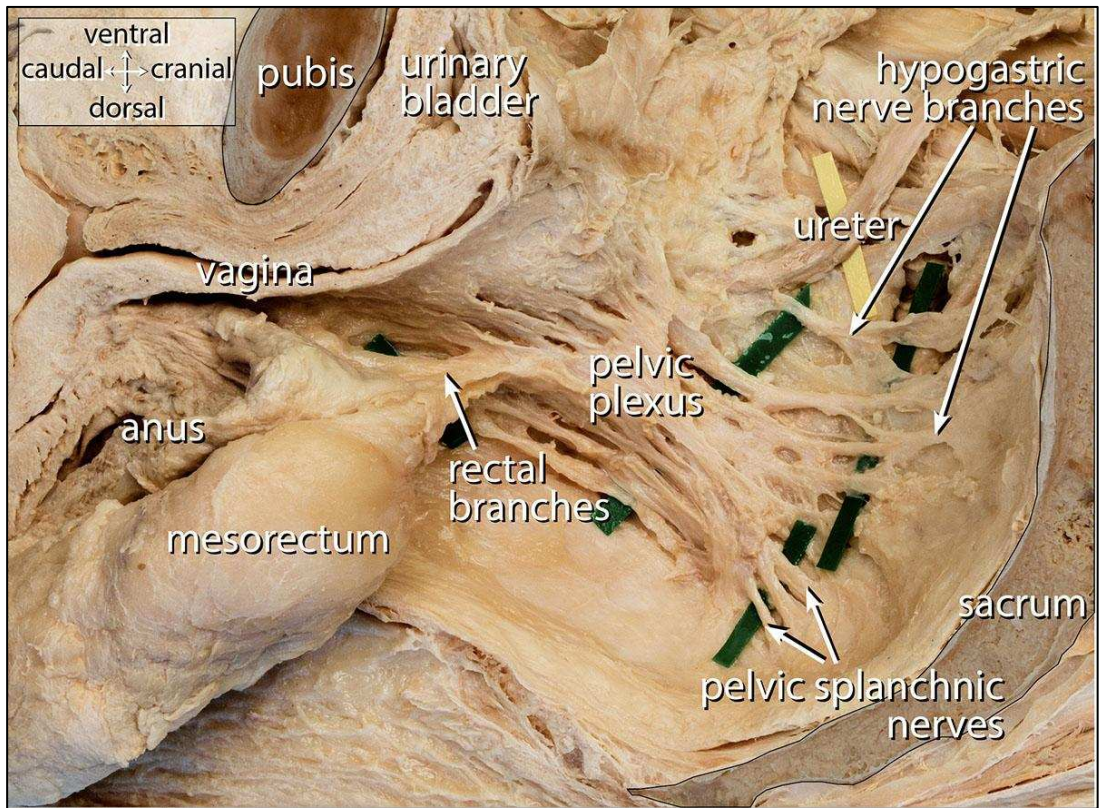

Figure 2

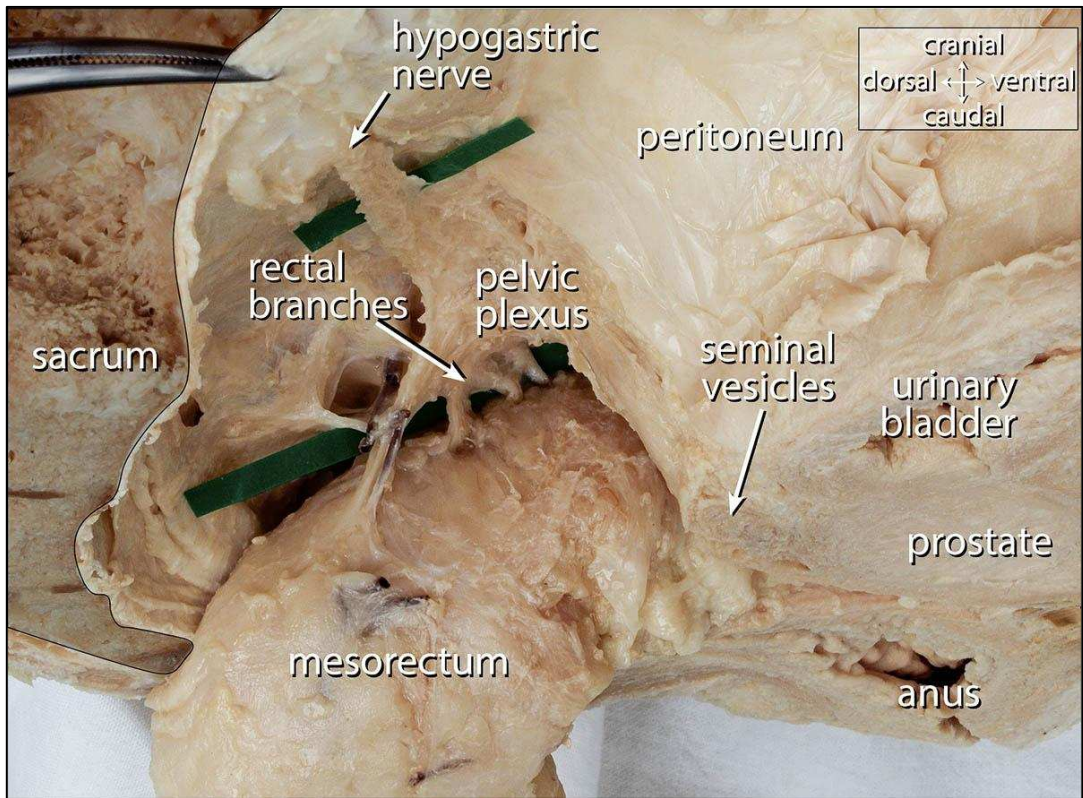

Figure 3

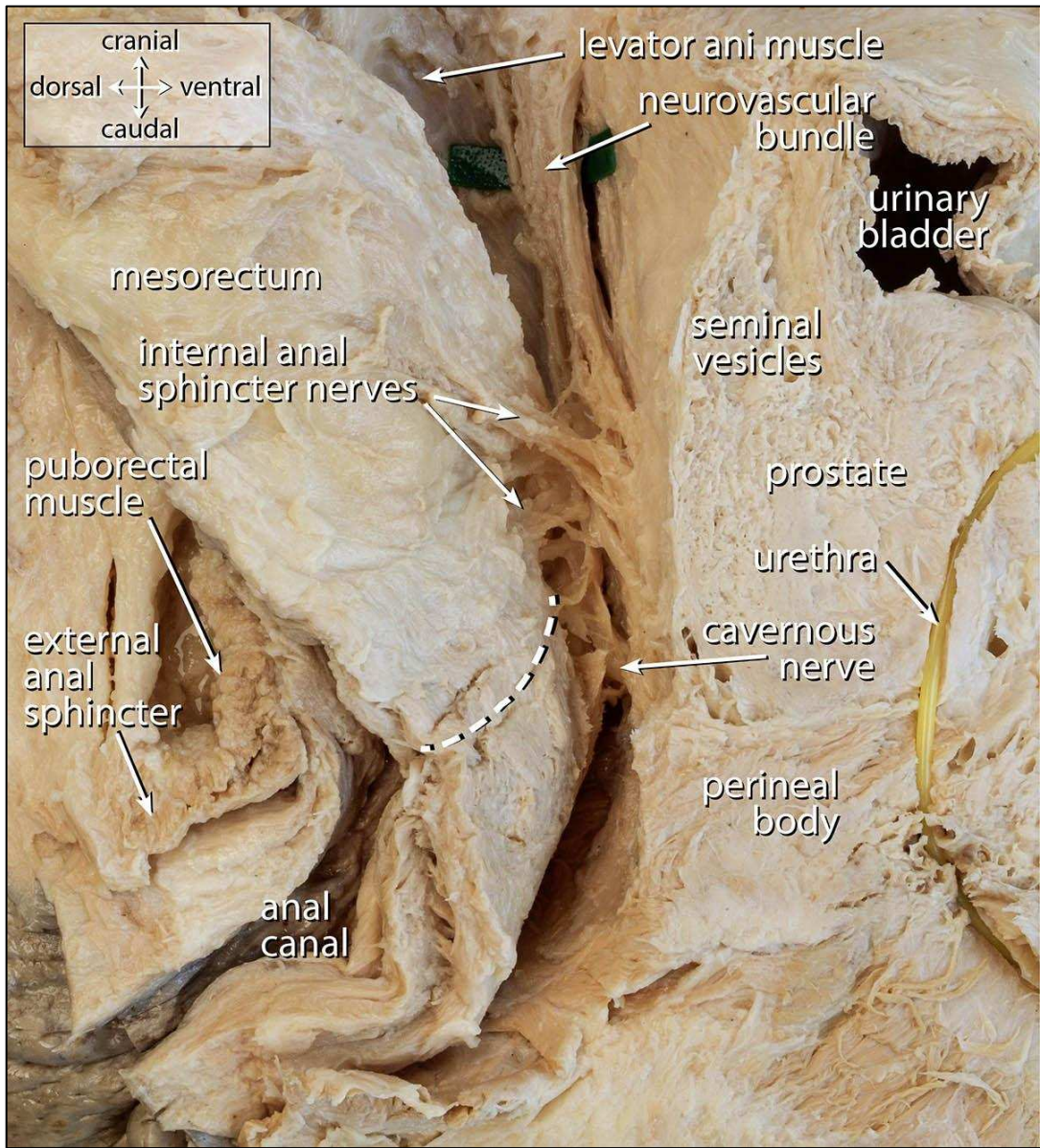

Figure 4

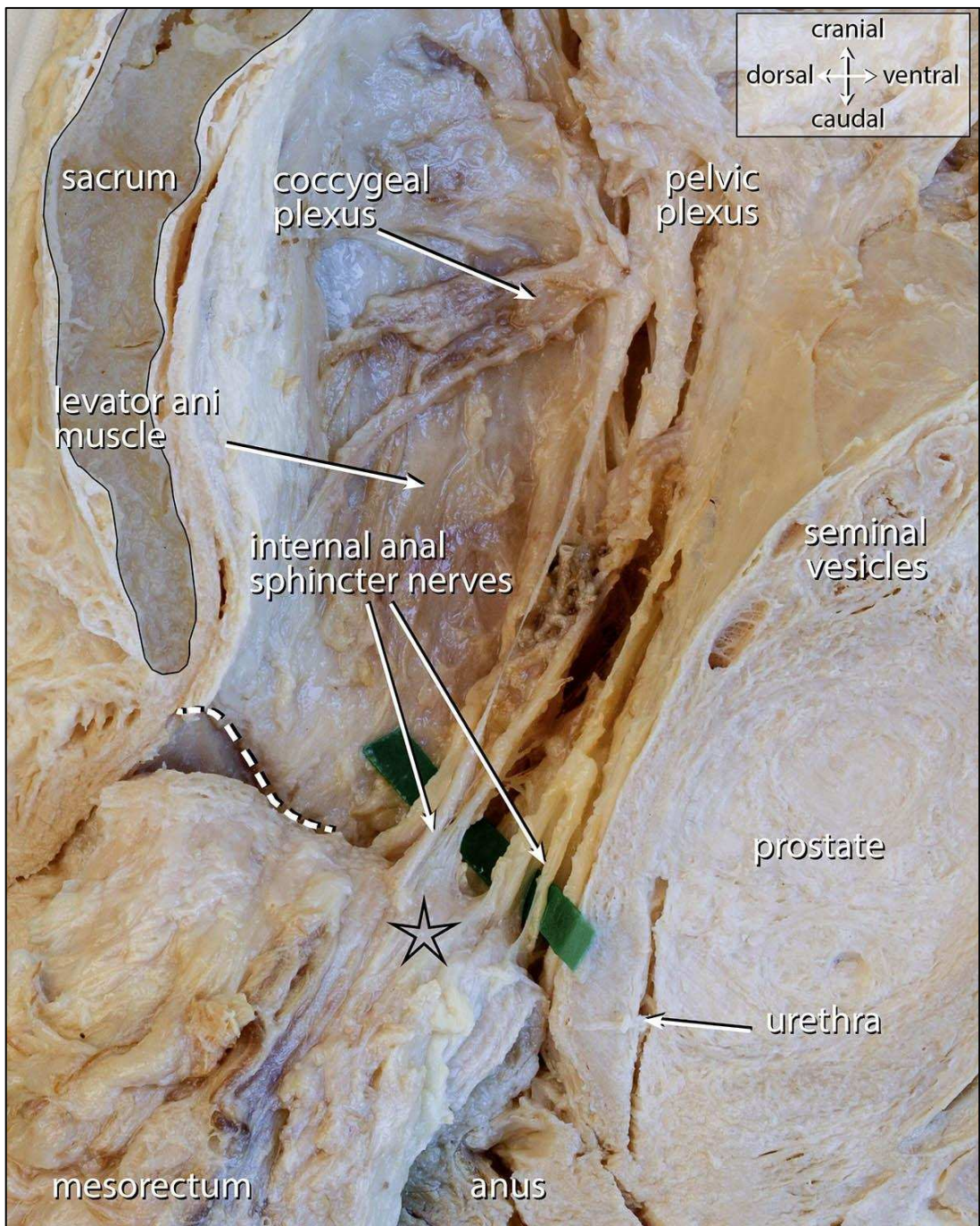

Figure 5

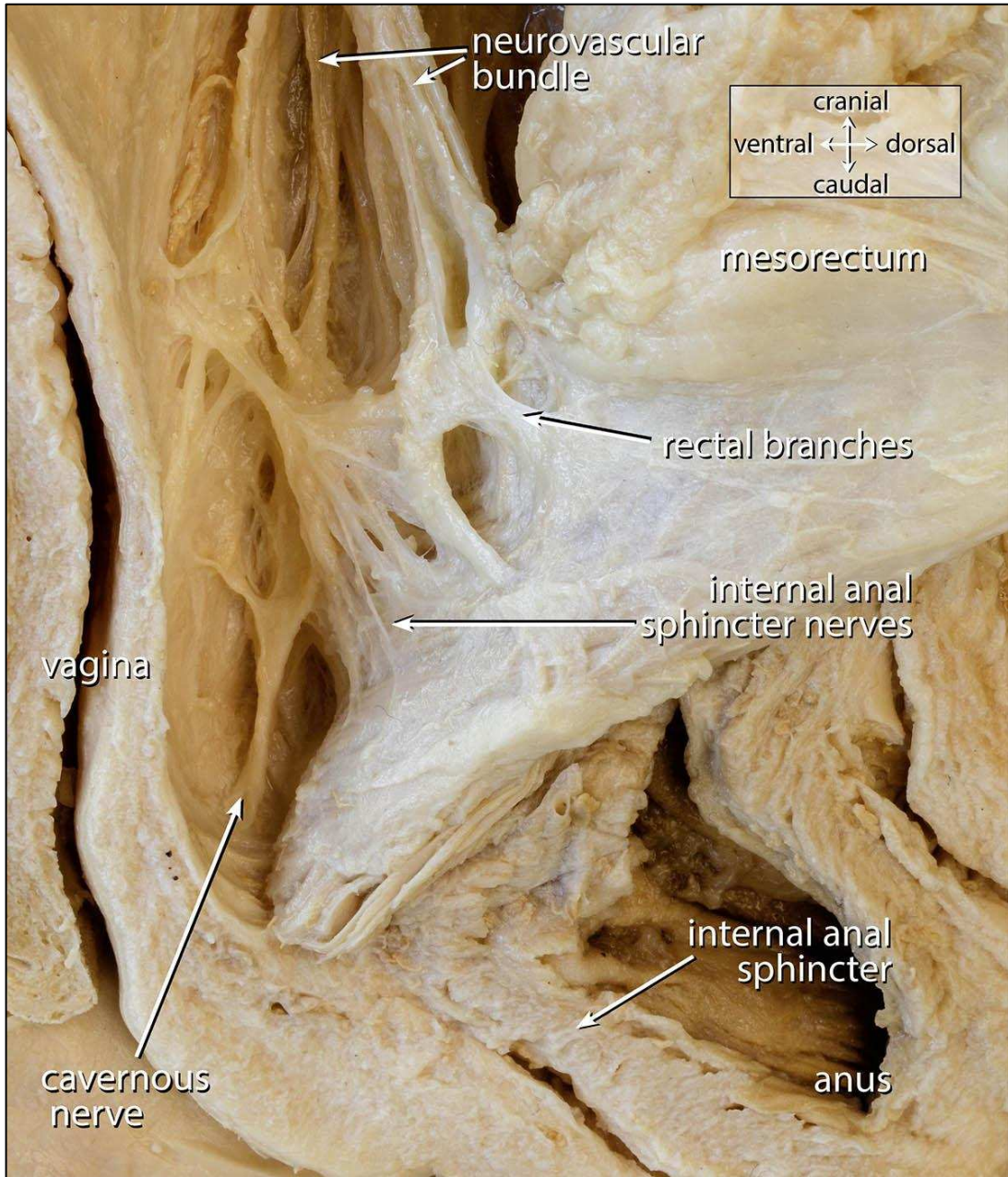

Figure 6

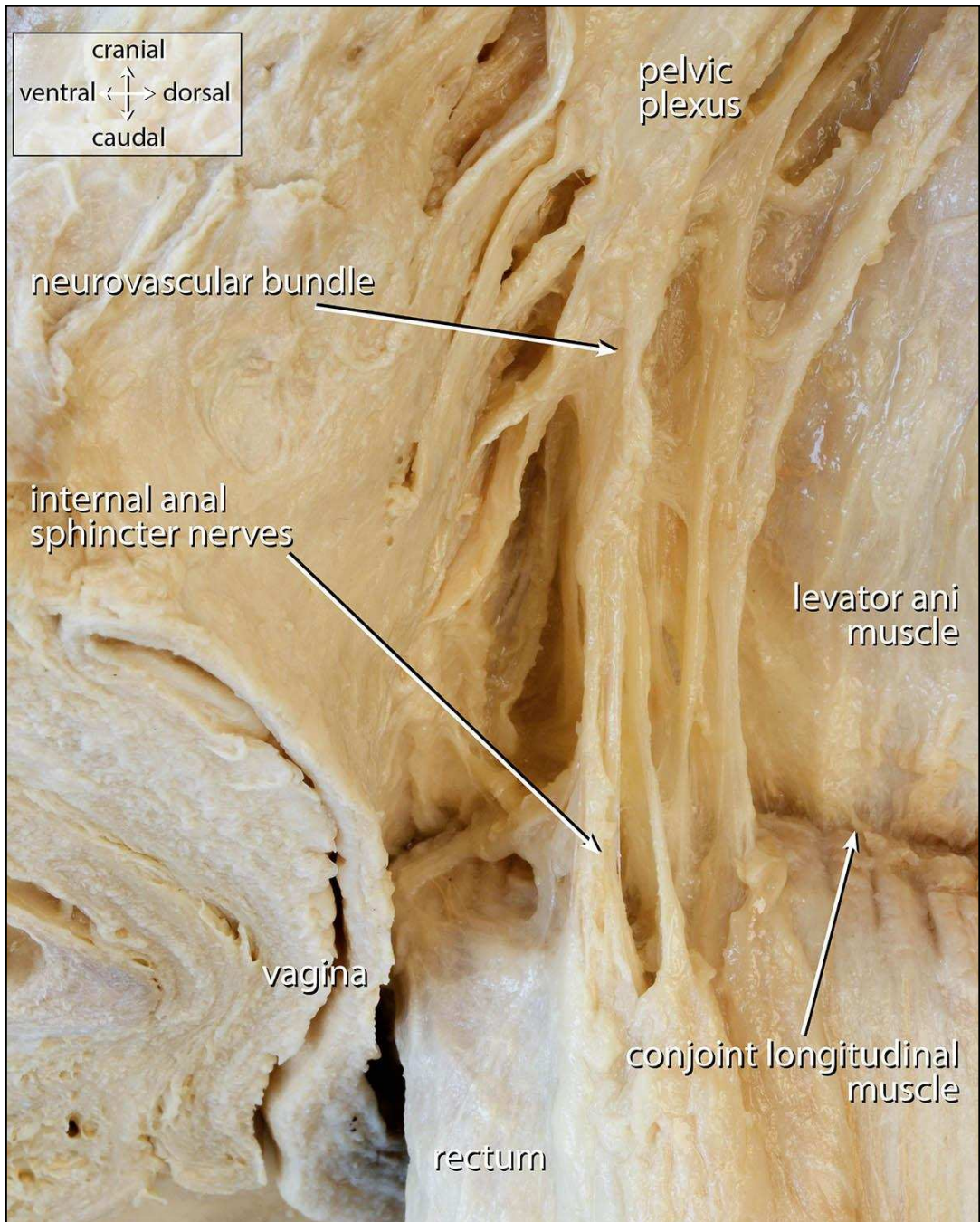

Figure 7

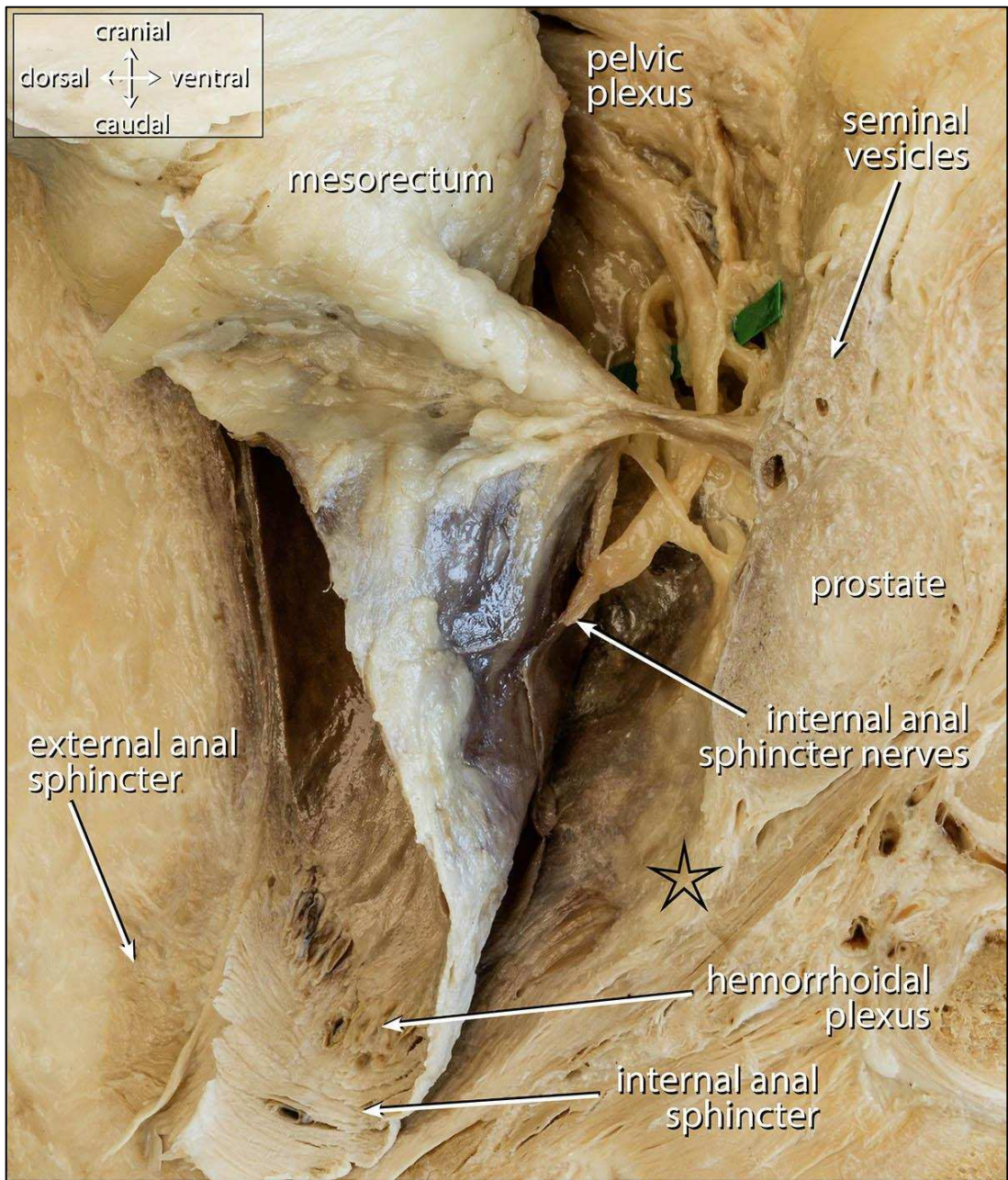

Figure 8

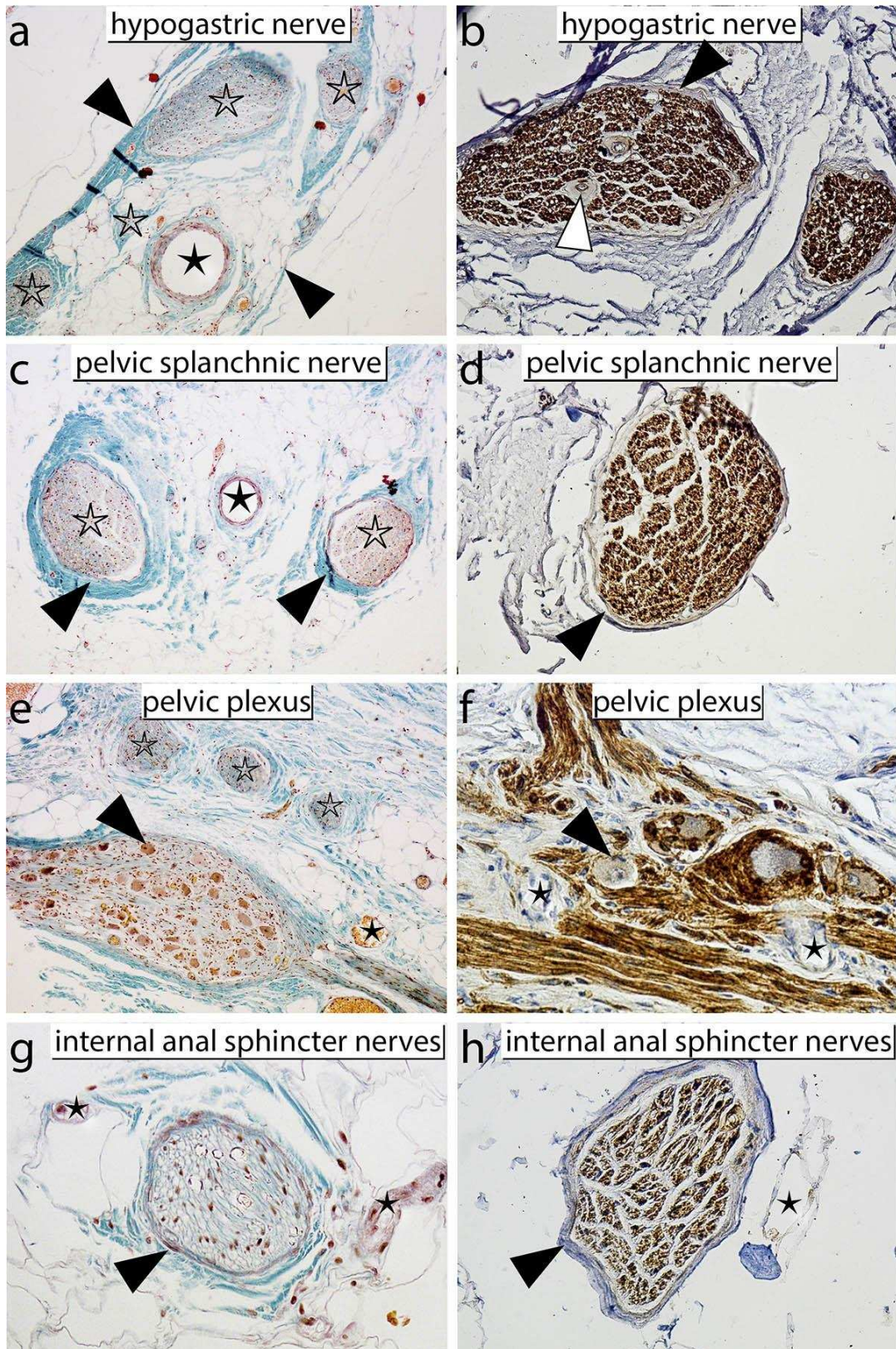

Figure 9

