



UNIVERSITY OF LEEDS

This is a repository copy of *Assessing Myocardial Extracellular Volume by T1 Mapping to Distinguish Hypertrophic Cardiomyopathy From Athlete's Heart*.

White Rose Research Online URL for this paper:
<http://eprints.whiterose.ac.uk/99326/>

Version: Accepted Version

Article:

Swoboda, PPL, McDiarmid, AK, Erhayiem, B et al. (7 more authors) (2016) Assessing Myocardial Extracellular Volume by T1 Mapping to Distinguish Hypertrophic Cardiomyopathy From Athlete's Heart. *Journal of the American College of Cardiology*, 67 (18). pp. 2189-2190. ISSN 0735-1097

<https://doi.org/10.1016/j.jacc.2016.02.054>

© 2016, Elsevier. Licensed under the Creative Commons Attribution-NonCommercial-NoDerivatives 4.0 International
<http://creativecommons.org/licenses/by-nc-nd/4.0/>

Reuse

Unless indicated otherwise, fulltext items are protected by copyright with all rights reserved. The copyright exception in section 29 of the Copyright, Designs and Patents Act 1988 allows the making of a single copy solely for the purpose of non-commercial research or private study within the limits of fair dealing. The publisher or other rights-holder may allow further reproduction and re-use of this version - refer to the White Rose Research Online record for this item. Where records identify the publisher as the copyright holder, users can verify any specific terms of use on the publisher's website.

Takedown

If you consider content in White Rose Research Online to be in breach of UK law, please notify us by emailing eprints@whiterose.ac.uk including the URL of the record and the reason for the withdrawal request.



eprints@whiterose.ac.uk
<https://eprints.whiterose.ac.uk/>

Cardiovascular magnetic resonance measurement of myocardial extracellular volume by T1 mapping to differentiate athlete's heart from hypertrophic cardiomyopathy

T1 mapping to distinguish HCM from athlete's heart

Peter P Swoboda MBBS^{1*}, Adam K McDiarmid MBBS^{1*}, Bara Erhayiem BMBS¹, David A Broadbent MSc¹, Laura E Dobson MBChB¹, Pankaj Garg MD¹, Carrie Ferguson PhD², Stephen P Page MD³, John P Greenwood PhD¹ and Sven Plein PhD¹

Author Affiliations:

¹Multidisciplinary Cardiovascular Research Centre (MCRC) & Leeds Institute of Cardiovascular and Metabolic Medicine, University of Leeds, Clarendon Way, Leeds, LS2 9JT, UK

²Multidisciplinary Cardiovascular Research Centre (MCRC) & School of Biomedical Sciences, University of Leeds, Clarendon Way, Leeds, LS2 9JT, UK

³Inherited Cardiovascular Conditions Service, Leeds General Infirmary, Leeds, LS1 3EX, UK

*Both authors have contributed equally to this manuscript

Address for correspondence:

Professor Sven Plein

Multidisciplinary Cardiovascular Research Centre (MCRC) & Leeds Institute of Cardiovascular and Metabolic Medicine, University of Leeds, Clarendon Way, Leeds, LS2 9JT, UK

E-mail: s.plein@leeds.ac.uk Phone: 0113 3437720

Word count: 799

Author Contributions

Guarantors of integrity of entire study PPS, AKM, SP; study concepts/study design or data acquisition or data analysis/interpretation, all authors; manuscript drafting or manuscript revision for important intellectual content, all authors; approval of final version of submitted manuscript, all authors; literature research, PPS, AKM, SP; statistical analysis, PPS, AKM; and manuscript editing, all authors

Funding

PS (FS/12/88/29901) & SP (FS/1062/28409) are funded by British Heart Foundation fellowships. This study was supported by the National Institute for Health Research Leeds Clinical Research Facility. The views expressed are those of the author(s) and not necessarily those of the NHS, NIHR or the Department of Health.

Disclosures

None

Athletes who train regularly can develop left ventricular (LV) hypertrophy, which can be difficult to differentiate from hypertrophic cardiomyopathy (HCM), the leading cause of sudden cardiac death in young athletes. Current guidelines advise that patients with HCM should avoid competitive sport and it is therefore imperative that HCM and physiological remodelling are correctly identified. Cardiovascular magnetic resonance (CMR) T1 and extracellular volume (ECV) mapping provide quantitative assessment of myocardial composition. We hypothesized that ECV could differentiate athletic from pathological hypertrophy, in particular in subjects with indeterminate maximum wall thickness, defined as 12-15mm (1).

Methods

50 HCM patients, 40 athletes and 35 sedentary volunteers underwent 3.0T CMR including 5b(3s)3b Modified Look-Locker Inversion (MOLLI) T1 maps before and 15 minutes after administration of 0.15mmol/kg intravenous gadobutrol. The diagnosis of HCM was made independently according to current guidelines (1). The 40 competitive athletes (11 runners, 13 triathletes and 16 cyclists) trained >6 hours per week, had mean VO_2 max of 58.3 ± 9.0 ml/min/kg and were age <45. Sedentary volunteers exercised <3 hours per week. The study was approved by the local ethics committee (14/YH/0126).

Analysis was carried out using cvi42 (Circle CVI, Canada). Maximum wall thickness was measured from diastolic short axis cine images and native T1 and ECV measured in the thickest segment. ECV was calculated from haematocrit, native and post contrast T1 times of myocardium and blood pool (2). A Mann Whitney U test was used to compare athletes and HCMs. Receiver operating characteristic analysis was used to determine the diagnostic accuracies (SPSS® Statistics 20.0 (IBM Corp., Armonk, NY)).

Results

Native T1 and ECV of the thickest segment were both lower in athletes than HCMs (1182.7 ± 42.4 ms vs 1261.0 ± 66.0 ms and $22.7 \pm 3.3\%$ vs $32.3 \pm 7.9\%$, $P < 0.001$ for both). Two (5%) athletes had subepicardial lateral late gadolinium enhancement (LGE) in a myocarditis pattern, no controls had LGE and 35 (70%) HCMs had LGE.

ECV of the thickest segment was significantly lower in athletes than controls ($22.7 \pm 3.3\%$ vs $24.3 \pm 2.6\%$, $P = 0.006$). The difference in native T1 between athletes and controls did not reach statistical significance ($P = 0.18$).

In athletes there were significant negative correlations between ECV and maximum segment thickness ($R = -0.40$, $P = 0.01$) and LV mass ($R = -0.37$, $P = 0.02$), see Figure. In controls there were also significant negative correlations between ECV and maximum segment thickness ($R = -0.45$, $P < 0.01$), and LV mass ($R = -0.42$, $P = 0.01$). In HCMs there was a significant positive correlation between ECV and maximum segment thickness ($R_s = 0.43$, $P = 0.002$) but not LV mass ($P = 0.33$). For athletes, controls and HCMs there were no significant correlations between native T1 and maximum segment thickness or LV mass.

Diagnostic performance

To detect the 50 HCMs from the 40 athletes the diagnostic accuracy (AUC) of maximal segment thickness, native T1 and ECV were 0.986 [0.935-0.999], 0.847 [0.756-0.914] and 0.936 [0.864-0.977] respectively, $P < 0.001$ for all. There was no significant difference between AUCs. The AUC of LGE to diagnose HCM correctly was 0.825 [0.731-0.897] $P < 0.001$ (sensitivity 70%, specificity 83%). The AUC of ECV was superior to LGE ($P = 0.004$) although the difference between native T1 and LGE was non-significant ($P = 0.66$).

In 26 subjects (10 athlete and 16 HCMs) the maximum segment thickness fell in the intermediate range of 12-15mm. In these subjects, native T1 in the thickest segment was 1170.6 ± 34.8 ms vs

1251.9±47.2ms, $P<0.001$ and ECV 21.1±3.2% vs 28.5±2.3%, $P<0.001$ in athletes and HCMs, respectively. The AUCs to correctly detect HCM for native T1 and ECV were 0.938 [0.769-0.995] and 0.963 [0.805-0.999], $P<0.001$ for both. There was no significant difference between AUCs. The optimal cut-offs to diagnose HCM were $ECV>22.5\%$ (sensitivity 100%, specificity 90%) and native $T1>1217.6\text{ms}$ (sensitivity 81%, specificity 100%).

Conclusions

As LV hypertrophy increases there is a reduction in ECV in athletes, but an increase in ECV in patients with HCM. Based on this divergent finding ECV can be used distinguish HCM and athletic remodelling with high diagnostic accuracy, in particular in subjects with indeterminate maximal wall thickness. The negative correlation between ECV and wall thickness in athletes and sedentary controls suggests that the increase in LV mass in healthy myocardium is mediated by cellular hypertrophy whereas in HCM it is mediated by cellular disarray and extracellular matrix deposition. CMR using T1 mapping thus has a potential role in the exclusion of HCM in athletes presenting with left ventricular hypertrophy. These findings need further study in more varied populations of athletes and patients with HCM who partake in competitive sport.



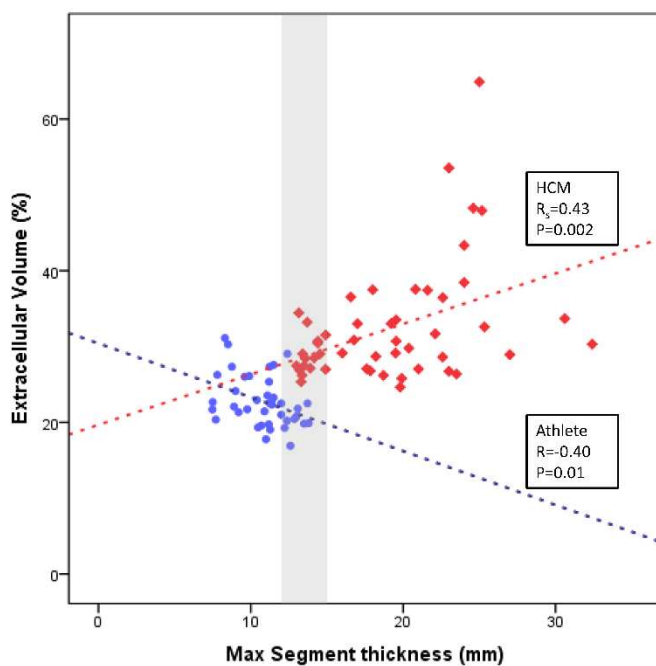

1. Gersh BJ, Maron BJ, Bonow RO et al. 2011 ACCF/AHA Guideline for the Diagnosis and Treatment of Hypertrophic Cardiomyopathy. *J Am Coll Cardiol* 2011;58:e212-60.
2. Flett AS, Hayward MP, Ashworth MT et al. Equilibrium contrast cardiovascular magnetic resonance for the measurement of diffuse myocardial fibrosis: preliminary validation in humans. *Circulation* 2010;122:138-44.

Scatter plot showing maximal segmental thickness and ECV of the same segment for HCM (red) and athletes (blue). The gray area highlights the indeterminate zone of 12-15mm.