

This is a repository copy of *Digital dissection of the masticatory muscles of the naked mole-rat, Heterocephalus glaber (Mammalia, Rodentia).*.

White Rose Research Online URL for this paper:

<https://eprints.whiterose.ac.uk/id/eprint/80938/>

Version: Published Version

Article:

Cox, Philip Graham orcid.org/0000-0001-9782-2358 and Faulkes, Chris (2014) Digital dissection of the masticatory muscles of the naked mole-rat, *Heterocephalus glaber* (Mammalia, Rodentia). *PeerJ*. e448. ISSN: 2167-8359

<https://doi.org/10.7717/peerj.448>

Reuse

This article is distributed under the terms of the Creative Commons Attribution (CC BY) licence. This licence allows you to distribute, remix, tweak, and build upon the work, even commercially, as long as you credit the authors for the original work. More information and the full terms of the licence here:

<https://creativecommons.org/licenses/>

Takedown

If you consider content in White Rose Research Online to be in breach of UK law, please notify us by emailing eprints@whiterose.ac.uk including the URL of the record and the reason for the withdrawal request.

Digital dissection of the masticatory muscles of the naked mole-rat, *Heterocephalus glaber* (Mammalia, Rodentia)

Philip G. Cox¹ and Chris G. Faulkes²

¹ Hull York Medical School, University of Hull, Hull, UK

² School of Biological and Chemical Sciences, Queen Mary University of London, UK

ABSTRACT

The naked mole-rat, *Heterocephalus glaber*, of the family Bathyergidae is a subterranean rodent that feeds on underground roots and tubers and digs extensive tunnel systems with its incisors. It is a highly unusual mammal with regard to its social structure, longevity, pain insensitivity and cancer resistance, all of which have made it the subject of a great deal of research in recent years. Yet, much of the basic anatomy of this species remains undocumented. In this paper, we describe the morphology of the jaw-closing musculature of the naked mole-rat, as revealed by contrast-enhanced micro-computed tomography. This technique uses an iodine stain to enable the imaging of soft tissues with microCT. The iodine-enhanced scans were used to create 3D reconstructions of the naked mole-rat masticatory muscles from which muscle masses were calculated. The jaw-closing musculature of *Heterocephalus glaber* is relatively very large compared to other rodents and is dominated by the superficial masseter, the deep masseter and the temporalis. The temporalis in particular is large for a rodent, covering the entirety of the braincase and much of the rear part of the orbit. The morphology of the masseter complex described here differs from two other published descriptions of bathyergid masticatory muscles, but is more similar to the arrangement seen in other rodent families. The zygomaticomandibularis (ZM) muscle does not protrude through the infraorbital foramen on to the rostrum and thus the naked mole-rat should be considered protrogomorphous rather than hystricomorphous, and the morphology is consistent with secondarily lost hystricomorphy as has been previously suggested for Bathyergidae. Overall, the morphology of the masticatory musculature indicates a species with a high bite force and a wide gape—both important adaptations for a life dominated by digging with the incisors.

Submitted 15 April 2014

Accepted 3 June 2014

Published 17 June 2014

Corresponding author

Philip G. Cox,
philip.cox@hums.ac.uk

Academic editor

Brian Kraatz

Additional Information and
Declarations can be found on
page 15

DOI 10.7717/peerj.448

© Copyright

2014 Cox and Faulkes

Distributed under

Creative Commons CC-BY 4.0

OPEN ACCESS

Subjects Evolutionary Studies, Zoology, Anatomy and Physiology

Keywords Naked mole-rat, Masticatory muscles, MicroCT, Virtual reconstruction, Bathyergidae, Rodents

INTRODUCTION

The naked mole-rat, *Heterocephalus glaber* (Rüppell, 1842), is found in the hot, dry regions of the Horn of Africa (Honeycutt et al., 1991), and is probably the most well-known member of the Bathyergidae — a highly specialised group of subterranean rodents known

as the African mole-rats or blesmols. Like all bathyergids except *Bathyergus* (which mainly uses its foreclaws), the naked mole-rat digs with its incisors and is able to close its lip folds behind the incisors to prevent soil from entering the mouth during tunnelling (Tucker, 1981). Naked mole-rats feed exclusively on underground roots and tubers, and their 'chisel-toothed' digging through hard, compact soil in the search for widely dispersed food resources is likely to have influenced the musculature of the jaw. The naked mole-rat is the only species within the genus *Heterocephalus*, and phylogenetic analyses indicate that it is the most basal extant species of the family (Allard & Honeycutt, 1992), with an estimated divergence from the other bathyergid genera between 40 and 48 million years ago (Faulkes et al., 2004), or 33–35 million years ago, depending on the fossil calibration of the molecular clock (Faulkes et al., 2011; Ingram, Burda & Honeycutt, 2004). On this basis, some authors place the naked mole-rat in its own subfamily, the Heterocephalinae, distinct from the remaining genera in the Bathyerginae (e.g., Wilson & Reeder, 2005). The naked mole-rat first came to prominence scientifically when it was shown that its complex social structure is in fact a rare example of eusociality in vertebrates (Jarvis, 1981; Jarvis, 1991). That is, naked mole-rats have a caste system analogous to that of ants and termites, with a breeding female, or queen, at the top of the hierarchy, and smaller, non-breeding workers at the bottom. Since then, naked mole-rats have been discovered to possess many other unusual qualities that have placed them in the forefront of research in a number of fields. For example, naked mole-rats appear to be insensitive to acid-induced pain (Smith et al., 2011), extraordinarily resistant to cancer (Seluanov et al., 2009), and extremely long-lived for a small mammal (Buffenstein, 2005).

According to recent estimates (Faulkes & Bennett, 2013), the Bathyergidae comprises thirty or more species, in six genera, and is inferred to have originated in the Eocene of Africa (Huchon & Douzery, 2001) although the earliest known fossils are Miocene in age (Faulkes et al., 2004; Mein & Pickford, 2008). On the basis of lower jaw and inner ear morphology, the bathyergids were considered members of the Hystricognathi by Tullberg (1899). Subsequent works tended to preserve this relationship, with the Bathyergidae frequently being closely allied to two other families of Old World hystricognaths, the Thryonomyidae and Petromuridae (Landry, 1957; Wood, 1974). However, a degree of doubt remained over the placement of bathyergids owing to the unusual morphology of their masticatory muscles. Almost all living rodents can be classified as sciurormorph (squirrel-like), myomorph (mouse-like) or hystricomorph (porcupine-like) based on the morphology of the masseter muscle (Brandt, 1855; Wood, 1965). Most members of the Hystricognathi are defined as being hystricomorph, owing to the possession of an enlarged infraorbital foramen, through which a substantial portion of the zygomaticomandibularis (ZM) muscle (or medial masseter) extends to take an origin on the rostrum. However, in most Bathyergidae, the infraorbital foramen is small, simply transmitting the infraorbital artery and the infraorbital branch of the maxillary nerve (Maier & Schrenk, 1987). Thus, no part of the masticatory musculature attaches to the rostrum. This morphology is termed protrogomorphous, and is thought to be the ancestral condition for rodents also seen in many Eocene fossil taxa (Wood, 1965) and the extant mountain beaver, *Aplodontia*

rufa (Druzinsky, 2010), although claims of hystricomorphy in *Aplodontia* have also been made (Eastman, 1982). It should be noted, however, that a moderate enlargement of the infraorbital foramen is seen in two recently-split extant genera of blesmols, *Cryptomys* (Boller, 1970; Morlok, 1983) and *Fukomys* (Van Daele, Herrel & Adriaens, 2009), as well as in fossil genera from the Miocene of East Africa, (Lavocat, 1973; Lavocat, 1974). In *Cryptomys* and *Fukomys* this enlargement is accompanied by a very limited extension of the ZM through the foramen on to the rostrum (Boller, 1970; Van Daele, Herrel & Adriaens, 2009).

Given the variable morphology of the ZM and infraorbital foramen seen amongst extant and fossil genera, bathyergid protrogomorphy was the subject of some debate for a number of years, particularly with regard to its evolutionary history: Does the bathyergid condition represent retention of the primitive condition or is the morphology secondarily derived? Tullberg (1899), Wood (1965) and Wood (1985) believed that bathyergids show the ancestral condition, and that *Cryptomys* demonstrates nascent hystricomorphy. On the other hand, Landry (1957), Lavocat (1974) and Luckett & Hartenberger (1985) were of the opinion that bathyergids evolved from a hystricomorph ancestor, and that their current morphology represents a reversal to the primitive condition. Maier & Schrenk (1987) added support to the latter view by showing that small bundles of fibres of the ZM muscle protrude through the infraorbital foramen early in development in two genera of blesmols, *Bathyergus* and *Georychus*, but subsequently retreat from the rostrum, and are absent at birth. More recently, molecular analyses have supported a close evolutionary association of the Bathyergidae, Thryonomyidae (cane-rats) and Petromuridae (dassie rat), within the Hystricognathi (Blanga-Kanfi et al., 2009; Fabre et al., 2012). Given the clear hystricomorphy of *Thryonomys* and *Petromus* (Woods, 1972), under this phylogenetic arrangement it would be more parsimonious to assume that blesmols evolved from a hystricomorph ancestor, than that they retained the protrogomorph condition, and hence that hystricomorphy evolved at least three times independently within the hystricognath radiation (in Hystricidae; in the ancestor of Thryonomyidae + Petromuridae; and in the Caviomorpha), as well as once in the Ctenodactyloidea, the sister-clade to Hystricognathi.

Despite the controversy surrounding mole-rat muscular morphology, there are very few detailed descriptions of the masticatory musculature of bathyergids. In his monumental study of rodent anatomy, Tullberg (1899) included three bathyergid species: *Georychus capensis*, *Georychus coecutiens* (now synonymised with *Cryptomys hottentotus* according to Wilson & Reeder (2005)) and *Bathyergus maritimus* (now *B. suillus*). As mentioned above, the jaw-closing muscles of *Cryptomys hottentotus* were also described by Boller (1970). Morlok (1983) examined all five genera of bathyergids recognised at the time (*Bathyergus*, *Cryptomys*, *Georychus*, *Heliophobius* and *Heterocephalus*), but only provided detailed descriptions of the musculature of *Cryptomys*. More recently, the jaw-closing muscles of the genus *Fukomys* (formerly part of *Cryptomys* Kock et al., 2006) were briefly described by Van Daele, Herrel & Adriaens (2009). The Bathyergidae were excluded from the comparative study of New and Old World hystricomorphs of Woods (1972) owing to their perceived protrogomorphy. This study aims to fill at least part of this gap in the

comparative literature by examining the masticatory musculature of one particularly notable absentee, the naked mole-rat.

One reason underlying the lack of published literature on the masticatory musculature of the naked mole-rat may be the small size of this species, which renders traditional dissection more difficult than for larger species. However, its small size also makes the naked mole-rat an ideal candidate for digital dissection via contrast-enhanced micro-computed tomography (microCT) and virtual reconstruction. This technique is based on the work of [Metscher \(2009\)](#) and [Jeffery et al. \(2011\)](#) and involves the staining of biological specimens with iodine potassium iodide (I₂KI) to enable the visualisation of soft tissues with microCT. The musculature of several rodent species has already been successfully imaged using this technique ([Cox & Jeffery, 2011](#); [Hautier, Lebrun & Cox, 2012](#); [Baverstock, Jeffery & Cobb, 2013](#)) as well as that of other vertebrates ([Tsai & Holliday, 2011](#); [Düring et al., 2013](#); [George & Holliday, 2013](#); [Gignac & Kley, 2014](#); [Lautenschlager, Bright & Rayfield, 2014](#)). The aim of this study is to provide a description of the jaw-closing musculature of *H. glaber*. Given the demands made on the masticatory system by the chisel-tooth digging by which it excavates tunnels, knowledge of the masticatory muscles is of prime importance for understanding the biology of the naked mole-rat. The descriptions provided here will enable comparisons to be made between the naked mole-rat and the other genera of bathyergids already described in the literature, as well as with other members of the Hystricognathi, both fossorial and non-fossorial.

MATERIALS AND METHODS

Sample and scanning

Three naked mole-rat individuals were obtained from collections held at Queen Mary University of London. The specimens were all non-breeding workers and had been preserved in 95% ethanol for several years. In order to visualise the bony morphology, the specimens were imaged using microCT at the Department of Engineering, University of Hull. The scans were performed at 100 kV and 37 µA, with a copper filter averaging two frames per projection. Isometric voxel sizes ranged between 0.015 and 0.02 mm. Following the initial scanning, the specimens were immersed in a 5% solution of I₂KI dissolved in phosphate-buffered formal saline for a period of two weeks. The stained specimens were then microCT scanned, again at the Department of Engineering, University of Hull. The scan was performed at 80 kV and 60 µA without a filter, with 4000 projections averaging 2 frames per projection, and using a beryllium target. Voxels were isometric and ranged between 0.022 and 0.024 mm in size.

Digital reconstruction

Only one of the contrast-enhanced microCT scans (corresponding to specimen ‘Hetero3’) was sufficiently well-resolved to enable virtual reconstruction of the masticatory muscles. This scan was imported as a stacked TIFF into Avizo 8.0 (FEI Visualization Sciences Group, Burlington, MA, USA), and the masticatory muscles of the right side of the head were reconstructed. Although the muscles were clearly visible as individual components, the

contrast difference between muscle and bone was not sufficiently different to enable automatic thresholding of the muscles. Thus manual segmentation was employed to produce the 3D muscle reconstructions. The cranium and mandible were also reconstructed to facilitate the visualisation of attachment areas. However, the bony components were reconstructed from the initial unstained scans to allow automatic thresholding. Bone and muscle reconstructions were then brought together and aligned in Avizo 8.0 to produce high resolution figures and movies. Downsampled surface files of the skull, mandible and muscles were combined using Adobe 3D Reviewer (Adobe Systems Inc., San Jose, CA, USA) to produce a 3D interactive PDF ([File S1](#)) following the method outlined by [Lautenschlager \(2014\)](#). The reconstructed surface file, along with the microCT scan, was deposited in Hydra, the University of Hull data repository, under the accession number 8475 (<https://hydra.hull.ac.uk/resources/hull:8475>). The remaining two scans, whilst not of sufficient quality for digital reconstruction, were at least detailed enough to provide comparisons to Hetero3, and were of help in determining muscle morphology.

Analysis

Muscle volumes were calculated by Avizo 8.0 and converted to masses assuming muscle density of 1.0564 g/cm^3 ([Murphy & Beardsley, 1974](#)). It was clear from the microCT images that the specimen had suffered extensive soft tissue shrinkage. This is likely to be a result of the iodine staining ([Vickerton, Jarvis & Jeffery, 2013](#)) as well as the lengthy preservation time. Therefore the absolute mass of each masticatory muscle should be approached with some caution. [Vickerton, Jarvis & Jeffery \(2013\)](#) provided estimates of percentage shrinkage for various concentrations of I_2KI and staining durations, but calculation of degree of muscle shrinkage is not possible in this study as it is unknown exactly how long the specimens had been in ethanol before staining. However, the muscle attachment sites, their relative positions and their relationship to other anatomical structures were not affected by shrinkage. Moreover, the preservation and staining techniques affect all muscles equally, so the topology and relative proportions of the muscles can be analysed with confidence. Condylbasal cranial length (the midline distance along the cranial base from the anterior extremity of the premaxillae to the margin of the foramen magnum) of the specimen was measured to be 18.9 mm.

The arrangement of jaw-closing muscles in the naked mole-rat revealed by contrast-enhanced microCT was compared to previously published descriptions of masticatory muscles in other bathyergids: [Tullberg \(1899\)](#), [Boller \(1970\)](#), [Morlok \(1983\)](#) and [Van Daele, Herrel & Adriaens \(2009\)](#). In addition, to understand how naked mole-rat masticatory muscles are similar to or differ from rodents more generally, the results here were compared to published descriptions of other rodents including sciuriforms, myomorphs and hystricomorphs, as well as the only living protrogomorph, *Aplodontia rufa*. The literature consulted was as follows: [Müller, 1933](#) (*Hydrochoerus*); [Greene, 1935](#) (*Rattus*); [Schumacher & Rehmer, 1962](#) (*Cavia*, *Rattus*); [Wood, 1965](#) (*Marmota*, *Myocastor*, *Ondatra*); [Turnbull, 1970](#) (*Sciurus*, *Rattus*, *Hystrix*); [Woods, 1972](#) (*Proechimys*, *Echimyus*, *Isotrichix*, *Mesomys*, *Myocastor*, *Octodon*, *Ctenomys*, *Erethizon*, *Cavia*, *Chinchilla*, *Dasyprocta*, *Thryonomys*,

Table 1 Masses and relative proportions of masticatory muscles of *Heterocephalus glaber*.

Muscle	Mass (g)	Percentage
Superficial masseter	0.057	23.4
Deep masseter	0.062	25.5
Anterior ZM	0.007	2.9
Posterior ZM	0.006	2.6
Infraorbital ZM	0.005	5.4
Temporalis	0.078	32.2
Medial pterygoid	0.015	6.1
Lateral pterygoid	0.013	2.0
Total	0.242	100.0

Petromus); [Weijs, 1973](#) (*Rattus*); [Woods & Howland, 1979](#) (*Capromys*, *Geocapromys*, *Plagiodontia*, *Myocastor*); [Woods & Hermanson, 1985](#) (*Capromys*, *Geocapromys*, *Plagiodontia*, *Myocastor*, *Echimys*, *Octodon*, *Erethizon*, *Coendou*, *Dasyprocta*, *Atherurus*, *Thryonomys*, *Petromus*); [Offermans & De Vree, 1989](#) (*Pedetes*); [Ball & Roth, 1995](#) (*Sciurus*, *Microsciurus*, *Sciurillus*, *Tamiasciurus*, *Tamias*, *Glaucomys*); [Thorington & Darrow, 1996](#) (*Aplodontia*, *Paraxerus*, *Funisciurus*, *Myosciurus*, *Heliosciurus*, *Protoxerus*, *Funambulus*, *Calliosciurus*, *Tamiops*, *Xerus*, *Atlantoxerus*, *Ratufa*); [Olivares, Verzi & Vassallo, 2004](#) (*Aconaemys*, *Octomys*, *Tympanoctomys*, *Spalacopus*, *Octodon*, *Octodontomys*); [Satoh & Iwaku, 2004](#) (*Cricetulus*, *Mesocricetus*, *Phodopus*, *Tscherkia*); [Satoh & Iwaku, 2006](#) (*Onychomys*); [Satoh & Iwaku, 2009](#) (*Neotoma*, *Peromyscus*); [Druzinsky, 2010](#) (*Aplodontia*, *Cynomys*, *Tamias*, *Marmota*, *Ratufa*, *Sciurus*, *Thomomys*); [Hautier & Saksiri, 2009](#) (*Laonastes*); [Hautier, 2010](#) (*Ctenodactylus*); [Cox & Jeffery, 2011](#) (*Cavia*, *Rattus*, *Sciurus*); [Baverstock, Jeffery & Cobb, 2013](#) (*Mus*); [Becerra et al., 2014](#) (*Chinchilla*, *Ctenomys*, *Octodon*).

RESULTS

The absolute masses and relative proportions of the jaw-closing muscles are given in [Table 1](#). The muscles of mastication are described below and shown in [Figs. 1–5](#). A 3D interactive reconstruction is provided in the supplementary PDF ([File S1](#)) and a rotating reconstruction is given in the supplementary movie ([File S2](#)).

Superficial masseter

The superficial masseter is a moderately large muscle in the naked mole-rat, forming just under a quarter of the masticatory muscle mass ([Table 1](#)). It takes a small tendinous origin from the ventral surface of the anterior zygomatic arch where it meets the skull. From its origin, the superficial masseter runs postero-ventrally along the anterior border of the deep masseter, and inserts along the ventral margin of the mandible. It also wraps around the mandibular margin and extends over the medial mandibular surface. This section of the superficial masseter, known as the *pars reflexa* ([Turnbull, 1970](#)), pushes backwards, around the insertion of the medial pterygoid, almost reaching the posteriormost tip of the medial surface of the angle ([Figs. 2 and 3](#)).

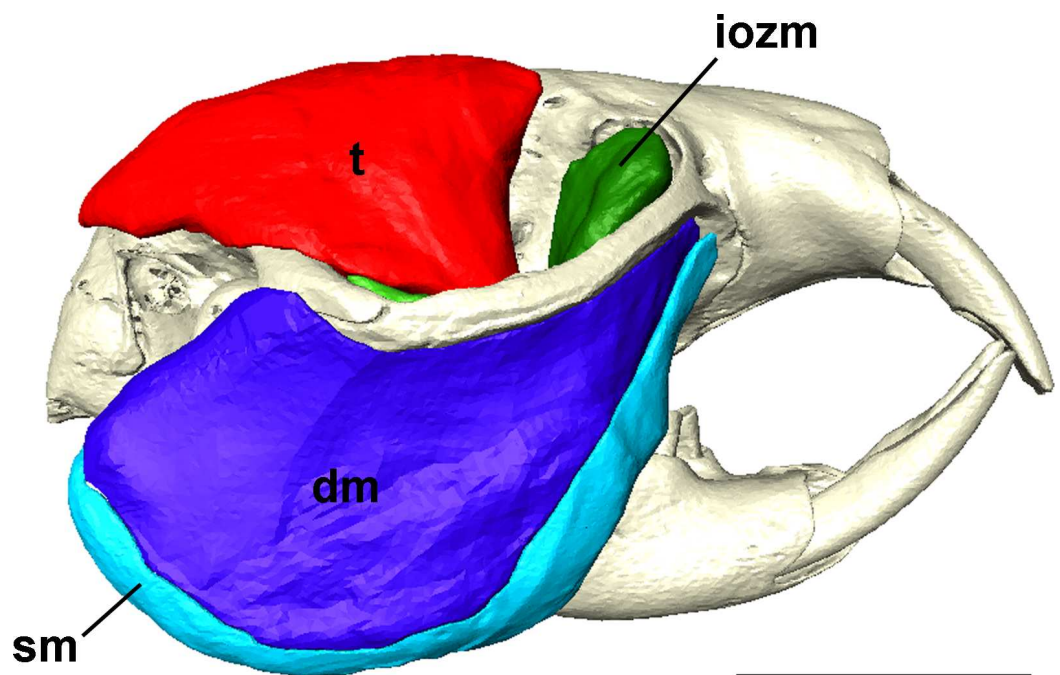

Figure 1 Masticatory muscles of *Heterocephalus glaber*. Right lateral view of a 3D reconstruction of the cranium, mandible and masticatory muscles of *Heterocephalus glaber*. Abbreviations: iozm, infraorbital zygomaticomandibularis; dm, deep masseter; sm, superficial masseter; t, temporalis. Scale bar = 5 mm.

The microCT images of the naked mole-rat do not indicate that the superficial masseter is separated into smaller divisions. In most other descriptions of hystricomorph rodents, the superficial masseter is either divided into a *pars horizontalis* and a *pars reflexa* (e.g., [Turnbull, 1970](#)), or into a main section and a small *pars anterior* that originates from the mesial edge of the tendon (e.g., [Woods, 1972](#); [Woods & Hermanson, 1985](#); [Hautier & Saksiri, 2009](#); [Hautier, 2010](#)). No *pars anterior* was identified in the naked mole-rat, but an extensive *pars reflexa* was clearly visible. Two previous descriptions of bathyergid musculature have reported a superficial masseter morphology not found in any other rodent species. [Boller \(1970\)](#) described a large superficial masseter in *Cryptomys* that completely covered the deep masseter in lateral view. He divided this muscle into three parts, termed M2, M1a and M1b, the latter being essentially synonymous with the superficial masseter described here. This configuration was also reported for *Fukomys* by [Van Daele, Herrel & Adriaens \(2009\)](#), although the authors note that the separation between the superficial masseter and deep masseter is very difficult. In this study, no part M1a or M2 could be identified, with all musculature dorsal to the superficial masseter being assigned to the deep masseter — a view shared by [Morlok \(1983\)](#).

Deep masseter

The deep masseter is very similar in size to the superficial, forming 25% of the total muscle mass ([Table 1](#)). It lies immediately dorsal to the superficial masseter, originating along the length of the ventral border of the zygomatic arch and inserting on the masseteric

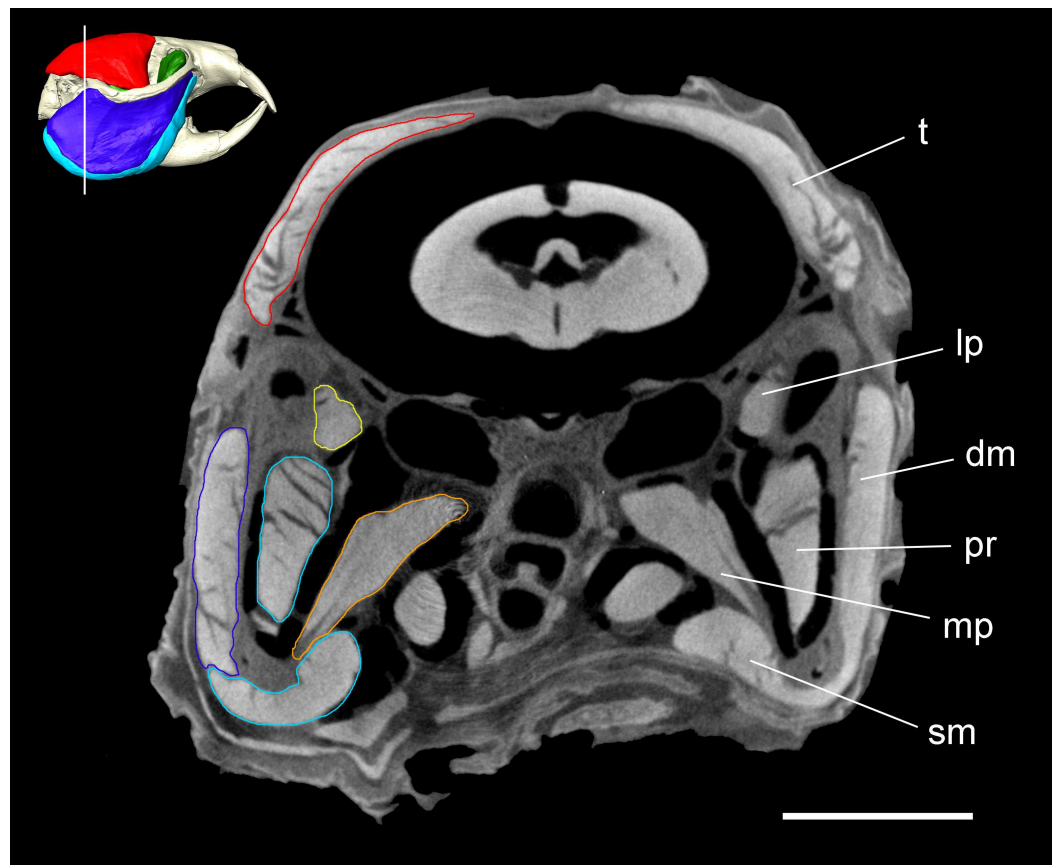

Figure 2 Coronal microCT slice of *Heterocephalus glaber*. Coronal microCT slice through the head of *Heterocephalus glaber* stained with iodine potassium iodide. Abbreviations: dm, deep masseter (dark blue); lp, lateral pterygoid (yellow); mp, medial pterygoid (orange); pr, pars reflexa of the superficial masseter (light blue); sm, superficial masseter (light blue); t, temporalis (red). White line on 3D reconstruction shows position of slice. Scale bar = 5 mm.

ridge on the ventral part of the mandibular ramus (Fig. 4). As mentioned above, the deep masseter is not covered by part M2 of the superficial masseter as described by Boller (1970) and Van Daele, Herrel & Adriaens (2009), but is clearly visible in lateral view (as noted by Morlok, 1983). Thus, the naked mole-rat has a morphology similar to that seen in many hystricomorph taxa, such as *Proechimys* (Woods, 1972), *Myocastor* (Woods & Howland, 1979) and *Plagiodontia* (Woods & Hermanson, 1985). In some rodents, particularly sciurormorphs and myomorphs, the deep masseter has often been split into anterior and posterior portions (e.g., Greene, 1935; Weijs, 1973; Ball & Roth, 1995; Thorington & Darrow, 1996; Cox & Jeffery, 2011), but, in common with many descriptions of hystricomorphous rodents (e.g., Müller, 1933; Offermans & De Vree, 1993; Woods, 1972; Woods & Hermanson, 1985), no division of the deep masseter was found in *Heterocephalus glaber*.

A further division of the deep masseter, known simply as the ‘posterior masseter’ has been described in many hystricognaths (Woods, 1972; Woods & Howland, 1979; Woods & Hermanson, 1985; Hautier, Lebrun & Cox, 2012) and *Pedetes capensis*

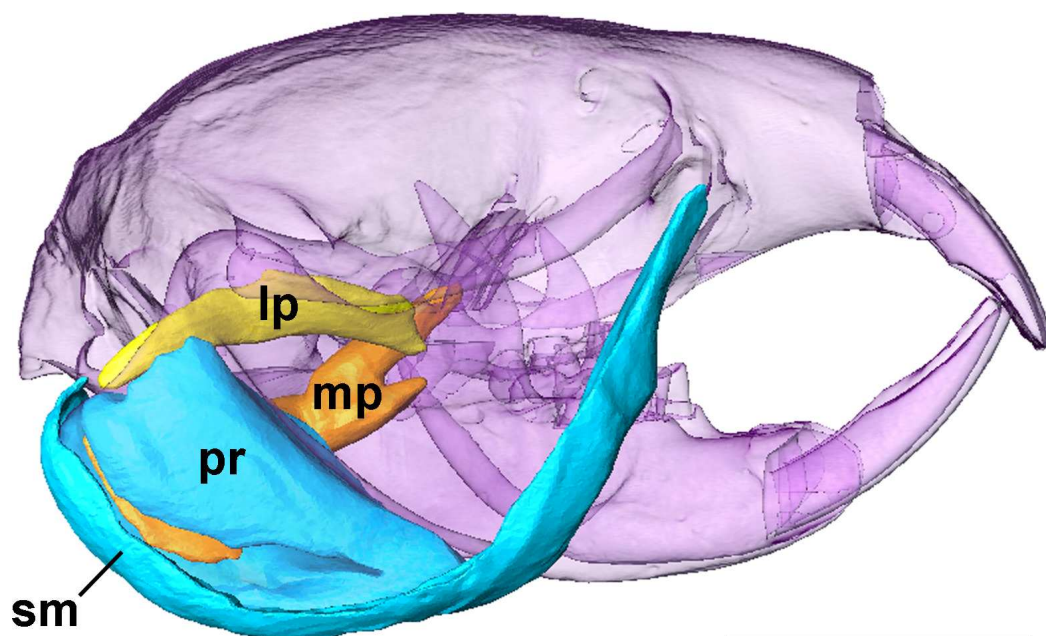

Figure 3 Superficial masseter and pterygoid muscles of *Heterocephalus glaber*. Right lateral view of a 3D reconstruction of the cranium, mandible, superficial masseter and pterygoid muscles of *Heterocephalus glaber*. Cranium and mandible transparent for visualisation of muscles attaching to medial mandibular surface. Abbreviations: lp, lateral pterygoid; mp, medial pterygoid; pr, *pars reflexa* of the superficial masseter; sm, superficial masseter. Scale bar = 5 mm.

(Offermans & De Vree, 1989). The muscle originates in the jugal fossa on the ventrolateral surface of the zygomatic arch and runs horizontally and posteriorly to the condylar process of the mandible. Despite careful analysis of the microCT scans, no such muscle could be discerned in *Heterocephalus*, or has it been described in other bathyergids (Tullberg, 1899; Boller, 1970; Morlok, 1983; Van Daele, Herrel & Adriaens, 2009).

Zygomaticomandibularis

The ZM is the deepest of the three muscle layers running from the zygomatic arch to the mandible. In the naked mole-rat, as in *Fukomys* (Van Daele, Herrel & Adriaens, 2009), it is clearly separable from the deep masseter that lies immediately lateral to it. The iodine-enhanced microCT images in this study show three distinct portions of the ZM (Fig. 5): (1) a posterior ZM originating from the glenoid fossa and running antero-ventrally to insert on the middle of the lateral mandibular ramus; (2) an anterior ZM with an origin spanning the jugo-squamosal suture on the medial surface of the zygomatic arch with an insertion on the ventral part of the coronoid process; and (3) an infraorbital ZM that originates from the anteriormost part of the orbit where the zygomatic arch meets the skull and the small infraorbital foramen pierces the maxilla and inserts at the base of the coronoid process lateral to the distal molar. No part of the infraorbital ZM was seen to pass through the infraorbital foramen, but this muscle was so named as it appears to be homologous with the infraorbital ZM in other rodents

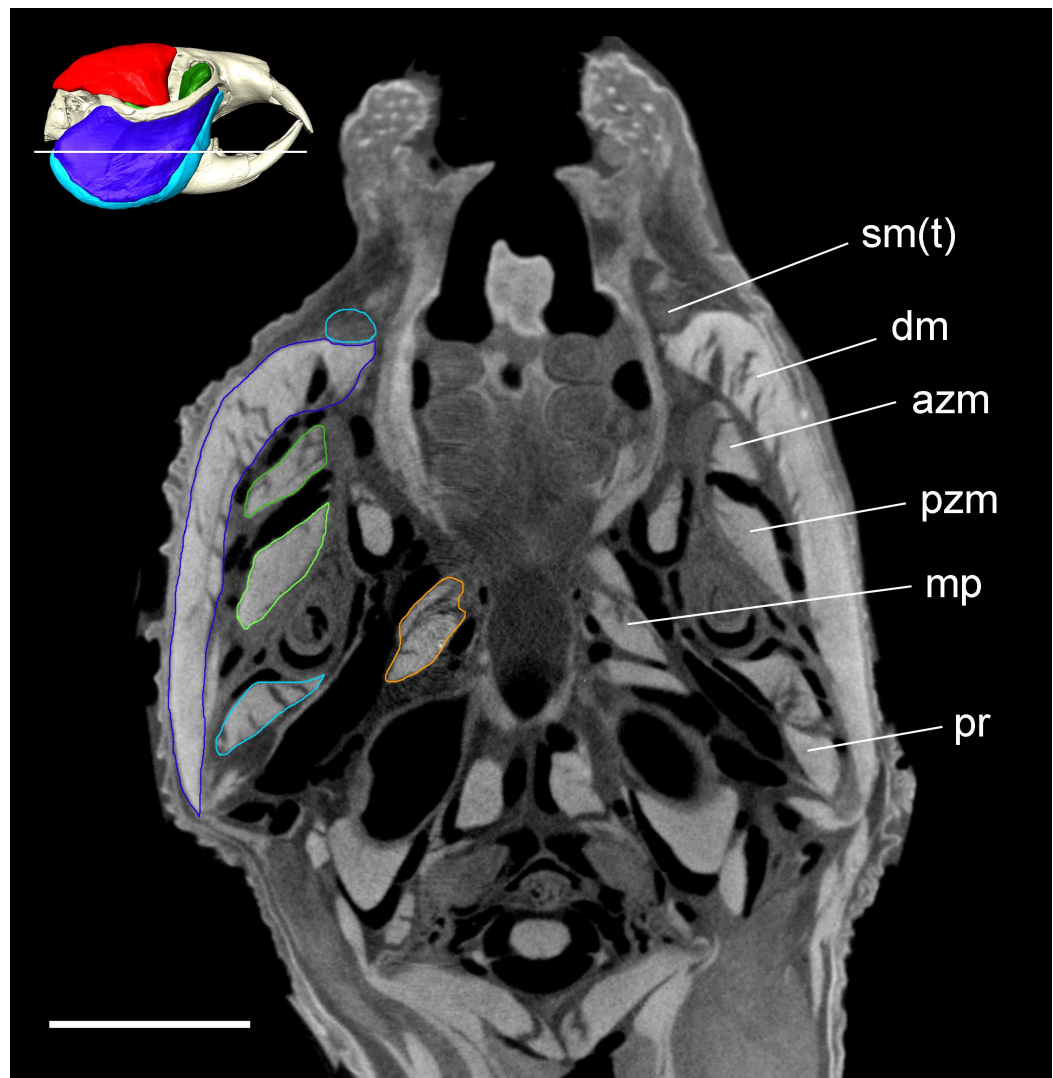

Figure 4 Transverse microCT slice of *Heterocephalus glaber*. Transverse microCT slice through the head of *Heterocephalus glaber* stained with iodine potassium iodide. Abbreviations: azm, anterior zygomaticomandibularis (dark green); dm, deep masseter (dark blue); mp, medial pterygoid (orange); pr, *pars reflexa* of the superficial masseter (light blue); pzm, posterior zygomaticomandibularis (light green); sm(t), tendon of superficial masseter (light blue). White line on 3D reconstruction shows position of slice. Scale bar = 5 mm.

(e.g., [Weijs, 1973](#); [Olivares, Verzi & Vassallo, 2004](#); [Satoh & Iwaku, 2006](#); [Satoh & Iwaku, 2009](#); [Cox & Jeffery, 2011](#)).

Our description of the ZM largely matches that of [Tullberg \(1899\)](#) and [Morlok \(1983\)](#), differing only in nomenclature. [Tullberg \(1899\)](#) clearly identifies three portions of the medial masseter (equivalent to the ZM here), but assigns the rostral two portions to the '*Portio anterior masseteris medialis*' rather than splitting them into infraorbital and anterior sections. [Morlok \(1983\)](#) identifies the three parts as (caudal to rostral): (1) posterior ZM, (2) anterior ZM, and (3) '*maxillo-mandibularis*'. There are, however, substantial differences in the muscle arrangement described by [Boller \(1970\)](#) in *Cryptomys*.

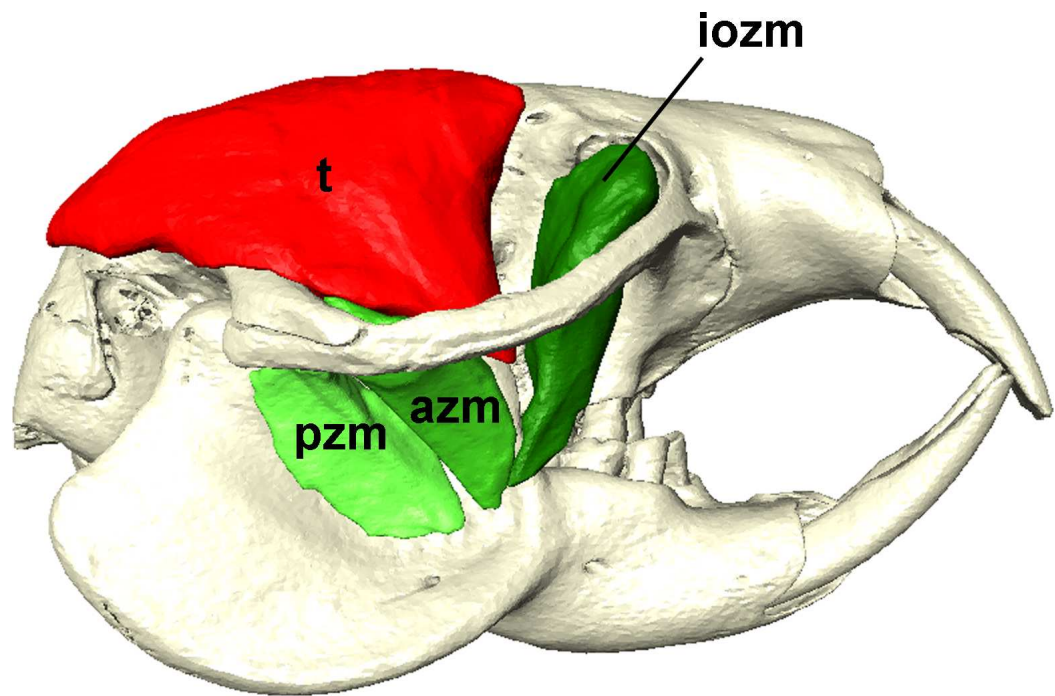

Figure 5 Temporalis and zygomaticomandibularis muscles of *Heterocephalus glaber*. Right lateral view of a 3D reconstruction of the cranium, mandible, temporalis and zygomaticomandibularis muscles of *Heterocephalus glaber*. Abbreviations: azm, anterior zygomaticomandibularis; iozm, infraorbital zygomaticomandibularis; pzm, posterior zygomaticomandibularis; t, temporalis. Scale bar = 5 mm.

The middle part, here identified as the anterior ZM, was determined by [Boller \(1970\)](#) to be a ventral extension of the temporalis muscle (*pars zygomatica*) on to the lateral surface of the mandible. This was not thought to be the case in the naked mole-rat specimen scanned for this study as, in common with [Morlok \(1983\)](#) no clear connection between this muscle and the temporalis could be seen.

Temporalis

The temporalis is the largest jaw-closing muscle in *Heterocephalus glaber*, forming around 32% of the masticatory muscle mass ([Table 1](#)). Its origin covers the entire parietal bone and much of the frontal and squamosal as well, extending from the dorsal midline down to the zygomatic process of the squamosal, and from the occipital bone across the braincase well into the orbit ([Fig. 5](#)). The insertion is on the tip and widely across the medial surface of the coronoid process.

Medial pterygoid

The medial pterygoid is fairly small component of the masticatory complex in the naked mole-rat, comprising just 6% of the total jaw-closing muscle mass ([Table 1](#)). It is split into two branches at its origin — a small branch that attaches to the lateral surface of the pterygoid plate, and a much larger branch that originates deep within the pterygoid fossa. The fossa opens into the braincase in *Heterocephalus glaber* as it does in all bathyergids

and all hystricognaths except *Hydrochoerus* (Woods, 1972). The two branches of the medial pterygoid unite and run caudally, ventrally and laterally to take a long, narrow insertion on the medial surface of the angle of the mandible (Fig. 3). The insertion of the medial pterygoid is almost completely surrounded by the *pars reflexa* of the superficial masseter (Figs. 2 and 3).

Lateral pterygoid

The lateral pterygoid originates from the lateral pterygoid plate and part of the alisphenoid bone, dorsal to the smaller branch of the medial pterygoid. From its origin it extends postero-laterally, in an almost horizontal plane, to the medial surface of the mandibular condyle (Fig. 3). The insertion is immediately dorsal to the *pars reflexa* of the superficial masseter. The muscle is very small, forming around 2% of the masticatory musculature (Table 1).

DISCUSSION

The technique of iodine-enhanced microCT scanning (Metscher, 2009; Jeffery et al., 2011) was used to visualise the jaw-closing musculature of the naked mole-rat. Although the specimen studied had been preserved for several years in ethanol and undergone a substantial amount of muscle shrinkage, the iodine potassium iodide staining was very successful in revealing the different layers and sections of the masticatory muscles.

The results show that the masticatory muscles of the naked mole-rat are very large. Although the absolute muscle masses are of limited use, given the extensive muscle shrinkage that has taken place, it should be noted that the total muscle masticatory mass (0.242 g) is 75% of that reported for the rat (Cox & Jeffery, 2011), despite the naked mole-rat skull being under half the length of the rat skull, and the average body mass of non-breeding adult naked mole-rats in captivity (30–50 g; Jarvis & Sherman, 2002) being between 14 and 23% of the body mass estimated for the rat specimen used by Cox & Jeffery (2011). Thus, even before muscle shrinkage has been accounted for, the naked mole-rat clearly has very large jaw-closing muscles compared to other rodents. In fact, Jarvis & Sherman (2002) report that the jaw muscles constitute around a quarter of the entire muscle mass of the naked mole-rat.

The masticatory complex is dominated by three muscles: the superficial masseter, the deep masseter and the temporalis. The superficial and deep masseters together form almost 50% of the masticatory musculature. Gorniak (1977) and Byrd (1981) suggested that these muscles have an important role in the closing and power strokes of biting at both the incisors and molars. Thus, the large masseter in the naked mole-rat is likely to deliver a high bite force. In addition, the strong horizontal component of pull in the superficial masseter is likely to make this muscle the main protractor of the lower jaw, as proposed by Hiiemae (1971). The microCT images revealed a large portion of the superficial masseter that wraps around the ventral margin of the mandible and inserts on the medial surface of the ramus, known as the *pars reflexa*. Various functions have been suggested for this part of the muscle, including fine control of jaw opening (Weijs & Dantuma, 1975) and increase in the resting length of the muscle to facilitate wider gapes

([Satoh & Iwaku, 2004](#)). The lack of posterior masseter in the naked mole-rat is somewhat unusual, given its presence in most other hystricognaths ([Woods, 1972](#); [Woods & Howland, 1979](#); [Woods & Hermanson, 1985](#)). However, it is perhaps not surprising as its presence seems to be correlated with hystricomorphy (a posterior master is found in *Pedetes* as well; [Offermans & De Vree, 1989](#)) and it has not been reported in other bathyergids ([Tullberg, 1899](#); [Boller, 1970](#); [Morlok, 1983](#); [Van Daele, Herrel & Adriaens, 2009](#)). [Offermans & De Vree \(1993\)](#) found that the function of the posterior masseter was largely propalinal movement of the mandible, so it may be that such motion of the jaws is not important for mole-rats. Indeed, observations indicate that jaw movements are in fact mainly oblique in bathyergids (H Gomes Rodrigues, pers. comm., 2014).

The temporalis muscle in the naked mole-rat extends across the entire temporal region of the cranium and also pushes into the orbit. As a proportion of total jaw adductor muscle mass (32%), it is very large compared to other species in the Hystricognathi e.g., *Cavia* (11%: [Cox & Jeffery, 2011](#)), *Hydrochoerus* (5%: [Müller, 1933](#)) and *Hystrix* (17%: [Turnbull, 1970](#)). However, it should be noted that temporalis muscles of similar relative size have been recorded in *Aplodontia rufa* (34%) and many sciurormorphs (25%–30%) by [Druzinsky \(2010\)](#), and may in fact be the primitive condition for rodents. The highly reduced size of the eye in the naked mole-rat may have partly facilitated the increase in size of the temporalis, enabling its anterior expansion into the relatively unoccupied orbit ([Lavocat, 1973](#)). It has also been suggested that a large temporalis may result from the widening and flattening of the skull seen in fossorial species ([Druzinsky, 2010](#)). Such a large temporalis is likely to be acting as a powerful elevator of the jaw ([Hiimae, 1971](#)), producing substantial forces at the teeth. The most ventral fibres of temporalis that run along the zygomatic process of the squamosal have a largely horizontal direction of pull, and thus are likely to act as a strong retractor of the jaw. Overall, it appears that the two largest masticatory muscles of the naked mole-rat may provide it with the potential to generate high bite forces and to produce a wide gape. Both these are highly useful characteristics in a subterranean species that digs extensive tunnels in search of widely dispersed food resources with its incisors, as the naked mole-rat does ([Stein, 2000](#)). [Brett \(1991\)](#) radio tracked individuals in a colony of 87 naked mole-rats and found that 3.6–4.5 tonnes of soil were excavated in a single year — the equivalent of 2.3–2.9 km of new tunnels. Such endeavours impose high costs with respect to tooth wear, yet incisor growth is not dissimilar to that of other rodents ([Berkovitz & Faulkes, 2001](#)), and perhaps offset as a limiting factor by the social behaviour of the naked mole-rat, where digging activity is distributed among a large workforce with strong jaws. It is most likely that digging through hard soil is the main constraint on jaw anatomy and musculature, as the underground roots and tubers on which naked mole-rats feed are not woody or particularly tough to chew. For example, one of the most common geophytes eaten by naked mole-rats in Kenya (*Pyrenacantha*) has a succulent flesh with just a thin epidermis (<1 mm thick), and this is typical of the other food plant species they consume ([Brett, 1991](#)).

The iodine-enhanced microCT scans show very clearly that the zygomaticomandibularis muscle does not pass through the infraorbital foramen and on to the rostrum

in *Heterocephalus glaber*. Thus, the naked mole-rat displays the protrogomorphous morphology (Wood, 1965), as do most other genera in the Bathyergidae (Tullberg, 1899), although there is a very small extension of the ZM through the infraorbital foramen in *Cryptomys* (Boller, 1970; Morlok, 1983) and *Fukomys* (Van Daele, Herrel & Adriaens, 2009). In contrast, all other families in the Hystricognathi are hystricomorph (i.e., they possess a large infraorbital portion of the ZM that passes through an enlarged infraorbital foramen and takes a wide origin on the rostrum). However, the 3D reconstructions demonstrate that, although the naked mole-rat is technically protrogomorphous, it is very different in morphology to the other extant protrogomorph, *Aplodontia rufa*. In the mountain beaver, the origin of the ZM is restricted to the medial surface of the zygomatic arch and the internal surface of the maxillary root of the zygoma (Druzinsky, 2010). It does not have the wide attachment in the anterior orbit seen in *Heterocephalus glaber*. The morphology of the ZM in the naked mole-rat very much resembles the hystricomorphous condition without the extension on to the rostrum. This morphology concurs with the assumption of secondarily lost hystricomorphy, based on the position of the Bathyergidae within the rodent phylogeny (Fabre et al., 2012), and the presence of hystricomorphy in fossil genera (Lavocat, 1973) and ontogeny (Maier & Schrenk, 1987). It appears that most of the blesmols, *Heterocephalus* included, have undergone a shortening of the rostrum (Landry, 1957), which may account for the retreat of the ZM from the snout. Such a rostral shortening is also seen in other fossorial hystricognaths e.g., *Ctenomys* (Vassallo & Verzi, 2001) which also has a relatively reduced infraorbital part of the ZM compared to the semi-fossorial *Octodon* and the terrestrial *Chinchilla* (Becerra et al., 2014). It should be noted that shortening of the rostrum would shorten the out-lever of the masticatory system, thus contributing to high bite forces. The loss of the infraorbital ZM may also have been an adaptation (alongside the enlarged *pars reflexa* of the superficial masseter, mentioned above) to increasing gape for incisor digging. Overall, the condition of the muscles in *Heterocephalus* is also a reminder that rodent masticatory muscles are in fact a suite of continuous characters, and that imposing discrete descriptive terms (protrogomorph, hystricomorph) on them may result in erroneous interpretations of evolutionary history and relationships.

In conclusion, the naked mole-rat has evolved an enlarged set of masticatory muscles, particularly the superficial masseter and temporalis. These large muscles may contribute, alongside rostral shortening, to a presumably high bite force and wide gape necessary for digging with the incisor teeth. The overall morphology is protrogomorphous, but is consistent with evolution from a hystricomorphous ancestor, with the infraorbital portion of the zygomaticomandibularis having been lost possibly through rostral shortening. The contrast-enhanced microCT technique has been shown to be a highly effective tool for the visualisation of soft tissues, especially muscle. Although a great deal of tissue shrinkage is evident in the scans presented here, this is mostly an artifact of the lengthy fixation time; such extreme shrinkage is highly unlikely in fresher specimens. It is hoped that iodine-enhanced microCT will become part of the standard toolkit of anatomical investigation in the future.

ACKNOWLEDGEMENTS

Many thanks are due to Professor Michael Fagan and Mrs. Sue Taft (Department of Engineering, University of Hull) for microCT scanning. The authors also very grateful to Dr. Stephan Lautenschlager (Department of Earth Sciences, University of Bristol) for creating the interactive PDF. We also thank Helder Gomes Rodrigues, Robert Druzinsky, Samantha Hopkins and an anonymous reviewer, who all provided extremely helpful comments on the manuscript.

ADDITIONAL INFORMATION AND DECLARATIONS

Funding

There was no external funding for this work.

Competing Interests

The authors declare there are no competing interests.

Author Contributions

- Philip G. Cox conceived and designed the experiments, performed the experiments, analyzed the data, contributed reagents/materials/analysis tools, wrote the paper, prepared figures and/or tables, reviewed drafts of the paper.
- Chris G. Faulkes contributed reagents/materials/analysis tools, wrote the paper, reviewed drafts of the paper.

Data Deposition

The following information was supplied regarding the deposition of related data:

The data is deposited in Hydra, the University of Hull data repository under a creative commons BY-NC-SA licence. The accession number is 8475.

Link: <https://hydra.hull.ac.uk/resources/hull:8475>

Supplemental Information

Supplemental information for this article can be found online at <http://dx.doi.org/10.7717/peerj.448>.

REFERENCES

- Allard MW, Honeycutt RL. 1992. Nucleotide sequence variation in the mitochondrial 12S rRNA gene and the phylogeny of African mole-rats (Rodentia: Bathyergidae). *Molecular Biology and Evolution* 9:27–40.
- Ball SS, Roth VL. 1995. Jaw muscles of new-world squirrels. *Journal of Morphology* 224:265–291 DOI 10.1002/jmor.1052240303.
- Baverstock H, Jeffery NS, Cobb SN. 2013. The morphology of the mouse masticatory musculature. *Journal of Anatomy* 223:46–60 DOI 10.1111/joa.12059.
- Becerra F, Echeverria AI, Casinos A, Vassallo AI. 2014. Another one bites the dust: bite force and ecology in three caviomorph rodents (Rodentia, Hystricognathi). *Journal of Experimental Zoology Part A: Ecological Genetics and Physiology* 321A:220–232 DOI 10.1002/jez.1853.

- Berkovitz B, Faulkes CG. 2001.** Eruption rates of the mandibular incisors of naked mole-rats (*Heterocephalus glaber*). *Journal of Zoology* 255:461–466 DOI 10.1017/S0952836901001546.
- Blanga-Kanfi S, Miranda H, Penn O, Pupko T, DeBry RW, Huchon D. 2009.** Rodent phylogeny revised: analysis of six nuclear genes from all major rodent clades. *BMC Evolutionary Biology* 9:71 DOI 10.1186/1471-2148-9-71.
- Boller N. 1970.** Untersuchungen an Schädel, Kaumuskulatur und äußerer Hirnform von *Cryptomys hottentotus* (Rodentia, Bathyergidae). *Zeitschrift für wissenschaftliche Zoologie* 181:7–65.
- Brandt JF. 1855.** Beiträge zur nähern Kenntniss der Säugethiere Russlands. *Mémoires de l'Académie Imperiale des Sciences de St Pétersbourg, Sixième Série* 9:1–375.
- Brett RA. 1991.** The ecology of naked mole-rat colonies: burrowing, food and limiting factors. In: Sherman PW, Jarvis JUM, Alexander RD, eds. *The biology of the naked mole-rat*. New York: Princeton University Press, 137–184.
- Buffenstein R. 2005.** The naked mole-rat: a new long-living model for human aging research. *Journal of Gerontology* 60A:1369–1377.
- Byrd KE. 1981.** Mandibular movement and muscle activity during mastication in the guinea pig (*Cavia porcellus*). *Journal of Morphology* 170:147–169 DOI 10.1002/jmor.1051700203.
- Cox PG, Jeffery N. 2011.** Reviewing the jaw-closing musculature in squirrels, rats and guinea pigs with contrast-enhanced microCT. *Anatomical Record* 294:915–928 DOI 10.1002/ar.21381.
- Druzinsky RE. 2010.** Functional anatomy of incisal biting in *Aplodontia rufa* and sciuriform rodents — Part 1: masticatory muscles, skull shape and digging. *Cells Tissues Organs* 191:510–522 DOI 10.1159/000284931.
- Düring DN, Ziegler A, Thompson CK, Ziegler A, Faber C, Müller J, Scharff C, Elemans CPH. 2013.** The songbird syrinx morphome: a three-dimensional high-resolution, interactive morphological map of the zebra finch vocal organ. *BMC Biology* 11:1 DOI 10.1186/1741-7007-11-1.
- Eastman CB. 1982.** Hystricomorphy as the primitive condition of the rodent masticatory apparatus. *Evolutionary Theory* 6:163–165.
- Fabre P-H, Hautier L, Dimitrov D, Douzery EJP. 2012.** A glimpse on the pattern of rodent diversification: a phylogenetic approach. *BMC Evolutionary Biology* 12:88 DOI 10.1186/1471-2148-12-88.
- Faulkes CG, Bennett NC. 2013.** Plasticity and constraints on social evolution in African mole-rats: ultimate and proximate factors. *Philosophical Transactions of the Royal Society B* 368:20120347 DOI 10.1098/rstb.2012.0347.
- Faulkes CG, Bennett NC, Cotterill FPD, Stanley W, Mgone GF, Verheyen E. 2011.** Phylogeography and cryptic diversity of the solitary-dwelling silvery mole-rat, genus *Heliophobius* (family: Bathyergidae). *Journal of Zoology* 285:324–338 DOI 10.1111/j.1469-7998.2011.00863.x.
- Faulkes CG, Verheyen E, Verheyen W, Jarvis JUM, Bennett NC. 2004.** Phylogeographical patterns of genetic divergence and speciation in African mole-rats (Family: Bathyergidae). *Molecular Ecology* 13:613–629 DOI 10.1046/j.1365-294X.2004.02099.x.
- George ID, Holliday CM. 2013.** Trigeminal nerve morphology in *Alligator mississippiensis* and its significance for crocodyliform facial sensation and evolution. *Anatomical Record* 296:670–680 DOI 10.1002/ar.22666.
- Gignac PM, Kley NJ. 2014.** Iodine-enhanced microCT imaging: methodological refinements for the study of soft-tissue anatomy of post-embryonic vertebrates. *Journal of Experimental Zoology Part B: Molecular and Developmental Evolution* 322B:166–176 DOI 10.1002/jez.b.22561.

- Gorniak GC. 1977. Feeding in golden hamsters, *Mesocricetus auratus*. *Journal of Morphology* 154:427–458 DOI 10.1002/jmor.1051540305.
- Greene EC. 1935. Anatomy of the rat. *Transactions of the American Philosophical Society* 27:1–370 DOI 10.2307/1005513.
- Hautier L. 2010. Masticatory muscle architecture in the gundi, *Ctenodactylus vali* (Mammalia: Rodentia). *Mammalia* 74:153–162 DOI 10.1515/mamm.2010.025.
- Hautier L, Lebrun R, Cox PG. 2012. Patterns of covariation in the masticatory apparatus of hystricognathous rodents: implications for evolution and diversification. *Journal of Morphology* 273:1319–1337 DOI 10.1002/jmor.20061.
- Hautier L, Saksiri S. 2009. Masticatory muscle architecture in the Laotian rock rat *Laonastes aenigmamus* (Mammalia: Rodentia): new insights into the evolution of hystricognathy. *Journal of Anatomy* 215:401–410 DOI 10.1111/j.1469-7580.2009.01130.x.
- Hiimae K. 1971. The structure and function of the jaw muscles in the rat (*Rattus norvegicus* L.) III. The mechanics of the muscles. *Zoological Journal of the Linnean Society* 50:111–132 DOI 10.1111/j.1096-3642.1971.tb00754.x.
- Honeycutt RL, Allard MW, Edwards SV, Schlitter DA. 1991. Systematics and evolution of the family Bathyergidae. In: Sherman PW, Jarvis JUM, Alexander RD, eds. *The biology of the naked mole-rat*. Princeton: Princeton University Press, 45–65.
- Huchon D, Douzery EJP. 2001. From the Old World to the New World: a molecular chronicle of the phylogeny and biogeography of Hystricognath rodents. *Molecular Phylogenetics and Evolution* 20:238–251 DOI 10.1006/mpev.2001.0961.
- Ingram CM, Burda H, Honeycutt RL. 2004. Molecular phylogenetics and taxonomy of the African mole-rats, genus *Cryptomys* and the new genus *Coetomys* Gray, 1864. *Molecular Phylogenetics and Evolution* 31:997–1014 DOI 10.1016/j.ympev.2003.11.004.
- Jarvis JUM. 1981. Eusociality in a mammal: cooperative breeding in naked mole-rat colonies. *Science* 212:571–573 DOI 10.1126/science.7209555.
- Jarvis JUM. 1991. Reproduction of naked mole-rats. In: Sherman PW, Jarvis JUM, Alexander RD, eds. *The biology of the naked mole-rat*. Princeton: Princeton University Press, 384–425.
- Jarvis JUM, Sherman PW. 2002. *Heterocephalus glaber*. *Mammalian Species* 706:1–9 DOI 10.1644/1545-1410(2002)706<0001:HG>2.0.CO;2.
- Jeffery NS, Stephenson R, Gallagher JA, Jarvis JC, Cox PG. 2011. Micro-computed tomography with iodine staining reveals the arrangement of muscle fibres. *Journal of Biomechanics* 44:189–192 DOI 10.1016/j.jbiomech.2010.08.027.
- Kock D, Ingram CM, Frabotta LJ, Honeycutt RL, Burda H. 2006. On the nomenclature of Bathyergidae and *Fukomys* n. gen. (Mammalia: Rodentia). *Zootaxa* 1142:51–55.
- Landry SO. 1957. The interrelationships of the New and Old World Rodents. *University of California Publications in Zoology* 56:1–118.
- Lautenschlager S. 2014. Palaeontology in the third dimension: a comprehensive guide for the integration of three-dimensional content in publications. *Paläontologische Zeitschrift* 88:111–121 DOI 10.1007/s12542-013-0184-2.
- Lautenschlager S, Bright JA, Rayfield EJ. 2014. Digital dissection — using contrast-enhanced computed tomography scanning to elucidate hard- and soft-tissue anatomy in the Common Buzzard *Buteo buteo*. *Journal of Anatomy* 224:412–431 DOI 10.1111/joa.12153.
- Lavocat R. 1973. Les rongeurs du Miocène de l’Afrique Orientale. I. Miocène Inférieur. *Mémoires et Travaux de l’Institut de l’Ecole Pratique des Hautes Etudes, Montpellier* 1:1–284.

- Lavocat R. 1974.** What is an hystricomorph? In: Rowlands IW, Weir BJ, eds. *The biology of hystricomorph rodents*. London: Academic Press, 7–20.
- Luckett WP, Hartenberger J-L. 1985.** Evolutionary relationships among rodents: comments and conclusions. In: Luckett WP, Hartenberger JL, eds. *Evolutionary relationships among rodents: a multidisciplinary analysis*. New York: Plenum Press, 685–712.
- Maier W, Schrenk F. 1987.** The hystricomorphy of the Bathyergidae, as determined from ontogenetic evidence. *Zeitschrift für Säugetierkunde* **52**:156–164.
- Mein P, Pickford M. 2008.** Early miocene rodentia from the northern Sperrgebiet, Namibia. *Memoir of the Geological Survey of Namibia* **20**:235–290.
- Metscher BD. 2009.** MicroCT for comparative morphology: simple staining methods allow high-contrast 3D imaging of diverse non-mineralized animal tissues. *BMC Physiology* **9**:11 DOI [10.1186/1472-6793-9-11](https://doi.org/10.1186/1472-6793-9-11).
- Morlok WF. 1983.** Vergleichend- und funktionell-anatomische Untersuchungen an Kopf, Hals und Vorderextremität subterranean Nagetiere (Mammalia, Rodentia). *Courier Forschungsinstitut Senckenberg* **64**:1–237.
- Müller A. 1933.** Die Kaumusculatur des *Hydrochoerus capybara* und ihre Bedeutung für die Formgestaltung des Schädels. *Morphologisches Jahrbuch* **72**:1–59.
- Murphy RA, Beardsley AC. 1974.** Mechanical properties of the cat soleus muscle *in situ*. *American Journal of Physiology* **227**:1008–1013.
- Offermans M, De Vree F. 1989.** Morphology of the masticatory apparatus in the springhare, *Pedetes capensis*. *Journal of Mammalogy* **70**:701–711 DOI [10.2307/1381705](https://doi.org/10.2307/1381705).
- Offermans M, De Vree F. 1993.** Electromyography and mechanics of mastication in the springhare, *Pedetes capensis* (Rodentia, Pedetidae). *Belgian Journal of Zoology* **123**:231–261.
- Olivares AI, Verzi DH, Vassallo AI. 2004.** Masticatory morphological diversity and chewing modes in South American caviomorph rodents (family Octodontidae). *Journal of Zoology* **263**:167–177 DOI [10.1017/S095283690400500X](https://doi.org/10.1017/S095283690400500X).
- Rüppell E. 1842.** *Heterocephalus* nov. gen. Über Säugethiere aus der Ordnung der Nager (1834). *Museum Senckenbergianum Abhandlungen* **3**:91–116.
- Satoh K, Iwaku F. 2004.** Internal architecture, origin-insertion site, and mass of jaw muscles in Old World hamsters. *Journal of Morphology* **267**:987–999 DOI [10.1002/jmor.10443](https://doi.org/10.1002/jmor.10443).
- Satoh K, Iwaku F. 2006.** Jaw muscle functional anatomy in Northern grasshopper mouse, *Onychomys leucogaster*, a carnivorous murid. *Journal of Morphology* **267**:987–999 DOI [10.1002/jmor.10443](https://doi.org/10.1002/jmor.10443).
- Satoh K, Iwaku F. 2009.** Structure and direction of jaw adductor muscles as herbivorous adaptations in *Neotoma mexicana* (Muridae, Rodentia). *Zoomorphology* **128**:339–348 DOI [10.1007/s00435-009-0094-8](https://doi.org/10.1007/s00435-009-0094-8).
- Schumacher GH, Rehmer H. 1962.** Über einige Unterschiede am Kauapparat bei Lagomorphen und Rodentia. *Anatomischer Anzeiger* **111**:103–122.
- Seluanov A, Hine C, Azpurua J, Feigenson M, Bozzella M, Mao Z, Catania KC, Gorbunova V. 2009.** Hypersensitivity to contact inhibition provides a clue to cancer resistance of naked mole-rat. *Proceedings of the National Academy of Sciences of the United States of America* **106**:19352–19357 DOI [10.1073/pnas.0905252106](https://doi.org/10.1073/pnas.0905252106).
- Smith ES, Omerbašić D, Lechner SG, Anirudhan G, Lapatsina L, Lewin GR. 2011.** The molecular basis of acid insensitivity in the African naked mole-rat. *Science* **334**:1557–1560 DOI [10.1126/science.1213760](https://doi.org/10.1126/science.1213760).

- Stein BR. 2000. Morphology of subterranean rodents. In: Lacey EA, Patton JL, Cameron GN, eds. *Life underground: the biology of subterranean rodents*. Chicago: University of Chicago Press, 19–61.
- Thorington RW, Darrow K. 1996. Jaw muscles of Old World squirrels. *Journal of Morphology* 230:145–165 DOI 10.1002/(SICI)1097-4687(199611)230:2<145::AID-JMOR3>3.0.CO;2-G.
- Tsai HP, Holliday CM. 2011. Ontogeny of the *Alligator* cartilage traniliens and its significance for sauropsid jaw muscle evolution. *PLoS ONE* 6:e24935 DOI 10.1371/journal.pone.0024935.
- Tucker R. 1981. Digging behaviour and skin differentiations in *Heterocephalus glaber*. *Journal of Morphology* 168:51–71 DOI 10.1002/jmor.1051680107.
- Tullberg T. 1899. Über das System der Nagethiere: eine phylogenetische Studie. *Nova Acta Regiae Societatis Scientiarum Upsaliensis Series 3* 18:1–514.
- Turnbull WD. 1970. Mammalian masticatory apparatus. *Fieldiana (Geology)* 18:147–356.
- Van Daele PAAG, Herrel A, Adriaens D. 2009. Biting performance in teeth-digging African mole-rats (*Fukomys*, Bathyergidae, Rodentia). *Physiological and Biochemical Zoology* 82:40–50 DOI 10.1086/594379.
- Vassallo AI, Verzi DH. 2001. Patrones craneanos y modalidades de masticación en roedores caviomorfos (Rodentia, Caviomorpha). *Boletín de la Sociedad de Biología de Concepción Chile* 72:145–151.
- Vickerton P, Jarvis J, Jeffery N. 2013. Concentration-dependent specimen shrinkage in iodine-enhanced microCT. *Journal of Anatomy* 223:185–193 DOI 10.1111/joa.12068.
- Weijjs WA. 1973. Morphology of muscles of mastication in the Albino Rat, *Rattus norvegicus* (Berkenhout, 1769). *Acta Morphologica Neerlandico-Scandinavica* 11:321–340.
- Weijjs WA, Dantuma R. 1975. Electromyography and mechanics of mastication in the albino rat. *Journal of Morphology* 146:1–34 DOI 10.1002/jmor.1051460102.
- Wilson DE, Reeder DM. 2005. *Mammal species of the world*. Baltimore: Johns Hopkins Press.
- Wood AE. 1974. The evolution of the Old World and New World hystricomorphs. In: Rowlands IW, Weir BJ, eds. *The biology of hystricomorph rodents*. London: Academic Press, 21–60.
- Wood AE. 1965. Grades and clades among rodents. *Evolution* 19:115–130 DOI 10.2307/2406300.
- Wood AE. 1985. The relationships, origin and dispersal of the hystricognathous rodents. In: Luckett WP, Hartenberger JL, eds. *Evolutionary relationships among rodents: a multidisciplinary analysis*. New York: Plenum Press, 475–513.
- Woods CA. 1972. Comparative myology of jaw, hyoid, and pectoral appendicular regions of New and Old World hystricomorph rodents. *Bulletin of the American Museum of Natural History* 147:115–198.
- Woods CA, Hermanson JW. 1985. Myology of hystricognath rodents: an analysis of form, function and phylogeny. In: Luckett WP, Hartenberger JL, eds. *Evolutionary relationships among rodents: a multidisciplinary analysis*. New York: Plenum Press, 685–712.
- Woods CA, Howland EB. 1979. Adaptive radiation of capromyid rodents: anatomy of the masticatory apparatus. *Journal of Mammalogy* 60:95–116 DOI 10.2307/1379762.