



This is a repository copy of *Assessment of perfusion deficit with early phases of [18F]PI-2620 tau-PET versus [18F]flutemetamol-amyloid-PET recordings.*

White Rose Research Online URL for this paper:

<https://eprints.whiterose.ac.uk/197735/>

Version: Published Version

Article:

Völter, F., Beyer, L., Eckenweber, F. et al. (17 more authors) (2023) Assessment of perfusion deficit with early phases of [18F]PI-2620 tau-PET versus [18F]flutemetamol-amyloid-PET recordings. *European Journal of Nuclear Medicine and Molecular Imaging*, 50 (5). pp. 1384-1394. ISSN 1619-7070

<https://doi.org/10.1007/s00259-022-06087-y>

Reuse

This article is distributed under the terms of the Creative Commons Attribution (CC BY) licence. This licence allows you to distribute, remix, tweak, and build upon the work, even commercially, as long as you credit the authors for the original work. More information and the full terms of the licence here:

<https://creativecommons.org/licenses/>

Takedown

If you consider content in White Rose Research Online to be in breach of UK law, please notify us by emailing eprints@whiterose.ac.uk including the URL of the record and the reason for the withdrawal request.



eprints@whiterose.ac.uk
<https://eprints.whiterose.ac.uk/>



Assessment of perfusion deficit with early phases of [¹⁸F]PI-2620 tau-PET versus [¹⁸F]flutemetamol-amyloid-PET recordings

Friederike Völter¹ · Leonie Beyer¹ · Florian Eckenweber¹ · Maximilian Scheifele¹ · Ngoc Bui¹ · Marianne Patt² · Henryk Barthel² · Sabrina Katzdobler^{3,4} · Carla Palleis^{3,4} · Nicolai Franzmeier⁵ · Johannes Levin^{3,4,6} · Robert Pernecky^{4,6,7,8,9} · Boris-Stephan Rauchmann¹⁰ · Osama Sabri² · Jimin Hong¹⁰ · Paul Cumming^{11,12} · Axel Rominger¹¹ · Kuangyu Shi¹¹ · Peter Bartenstein^{1,6} · Matthias Brendel^{1,4,6}

Received: 24 August 2022 / Accepted: 11 December 2022 / Published online: 27 December 2022
© The Author(s) 2022

Abstract

Purpose Characteristic features of amyloid-PET (A), tau-PET (T), and FDG-PET (N) can serve for the A/T/N classification of neurodegenerative diseases. Recent studies showed that the early, perfusion-weighted phases of amyloid- or tau-PET recordings serve to detect cerebrometabolic deficits equally to FDG-PET, therefore providing a surrogate of neuronal injury. As such, two channels of diagnostic information can be obtained in the setting of a single PET scan. However, there has hitherto been no comparison of early-phase amyloid- and tau-PET as surrogates for deficits in perfusion/metabolism. Therefore, we undertook to compare [¹⁸F]flutemetamol-amyloid-PET and [¹⁸F]PI-2620 tau-PET as “one-stop shop” dual purpose tracers for the detection of neurodegenerative disease.

Methods We obtained early-phase PET recordings with [¹⁸F]PI-2620 (0.5–2.5 min p.i.) and [¹⁸F]flutemetamol (0–10 min p.i.) in 64 patients with suspected neurodegenerative disease. We contrasted global mean normalized images (SUVr) in the patients with a normal cohort of 15 volunteers without evidence of increased pathology to β-amyloid- and tau-PET examinations. Regional group differences of tracer uptake (z-scores) of 246 Brainnetome volumes of interest were calculated for both tracers, and the correlations of the z-scores were evaluated using Pearson’s correlation coefficient. Lobar compartments, regions with significant neuronal injury (z-scores < −3), and patients with different neurodegenerative disease entities (e.g., Alzheimer’s disease or 4R-tauopathies) served for subgroup analysis. Additionally, we used partial regression to correlate regional perfusion alterations with clinical scores in cognition tests.

Results The z-scores of perfusion-weighted images of both tracers showed high correlations across the brain, especially in the frontal and parietal lobes, which were the brain regions with pronounced perfusion deficit in the patient group ($R=0.83 \pm 0.08$; range, 0.61–0.95). Z-scores of individual patients correlated well by region ($R=0.57 \pm 0.15$; range, 0.16–0.90), notably when significant perfusion deficits were present ($R=0.66 \pm 0.15$; range, 0.28–0.90).

Conclusion The early perfusion phases of [¹⁸F]PI-2620 tau- and [¹⁸F]flutemetamol-amyloid-PET are roughly equivalent indices of perfusion defect indicative of regional and lobar neuronal injury in patients with various neurodegenerative diseases. As such, either tracer may serve for two diagnostic channels by assessment of amyloid/tau status and neuronal activity.

Keywords Neuroimaging · Perfusion phase · [¹⁸F]PI-2620 · [¹⁸F]Flutemetamol

Introduction

As our society is demographically aging, the incidence of neurodegenerative diseases is on the rise; the Dementia Forecasting Collaborators predict a 166% increase of the global prevalence of dementia in the coming three decades [1]. Treatments under development for neurodegenerative diseases such as Alzheimer’s disease (AD) include anti-β-amyloid-antibodies such as aducanumab

This article is part of the Topical Collection on Neurology – Dementia.

✉ Matthias Brendel
matthias.brendel@med.uni-muenchen.de

Extended author information available on the last page of the article

and donanemab [2, 3]. A timely and precise diagnosis and therapy monitoring of objective endpoints is crucial for the development of successful therapies. Multiple studies have used FDG-PET/CT for the localization and quantification of cerebrometabolic defects indicative of neuronal injury during AD treatment trials [4–6]. Furthermore, aggregation of misfolded proteins leading to neuronal damage can be detected years before symptom onset with PET tracers for β -amyloid ($A\beta$) and tau. Assessments of neuronal injury, β -amyloid, and tau were recently embedded in the A/T/N scheme in the framework of AD research [7, 8]. This detailed assessment of patients by ATN indices may enable the development of more effective interventions against neurodegeneration [9–11]. While arterial spin-labeling MR or [^{15}O]-water PET are the standard methods for quantifying cerebral perfusion, the early uptake phase for many molecular imaging tracers contains information about the perfusion rate and may thus contribute to the A/T/N schema. Thus, PET imaging with amyloid- β or tau tracers can serve a dual purpose for molecular imaging while also providing a surrogate marker of neurodegeneration. However, no study to date has investigated the comparability of early-phase imaging of tau-PET versus $A\beta$ -PET as surrogates for impaired perfusion and metabolism. We therefore set out to compare the properties of early-phase β -amyloid-PET with [^{18}F]flutemetamol versus corresponding findings for tau-PET with the second-generation tracer [^{18}F]PI-2620. We tested the hypothesis that the two tracers would be similarly fit for detecting perfusion defects in the early-phase recordings of patients with suspected neurodegenerative disease.

Methods

Patient enrolment

All patients who underwent dynamic PET recordings with [^{18}F]flutemetamol and [^{18}F]PI-2620 for differential diagnosis of AD and other neurodegenerative diseases at the Department of Nuclear Medicine, LMU Munich, seen between October 2018 and August 2021 were included in this study. An orienting sample size estimation (explained σ /residual $\sigma = 1$; $\alpha = 0.05$; G*Power V3.1.9.2) indicated a necessary sample size of $n = 16$ to detect associations between the early-phase of [^{18}F]flutemetamol and early-phase of [^{18}F]PI-2620 with a statistical power of 0.95. PET imaging was either performed during the clinical workup or part of the screening/imaging of a prospective observational cohort study [12, 13]. Informed written consent was obtained according to the Declaration of Helsinki. The retrospective study was approved by the institutional human experimental ethics committee (application number 17–569).

Patient collective

Sixty-four patients underwent two-phase [^{18}F]flutemetamol-PET and dynamic [^{18}F]PI-2620-PET investigations, with an average time gap of 3.2 months (range, 37–545 days) (Table 1). All patients had been referred for PET imaging by local specialists due to suspicion of neurodegenerative disease. The mean age was 69 years (± 8.5 ; range, 46–87). Twenty-five patients were clinically diagnosed with corticobasal syndrome (CBS) [14], 21 with AD [8], ten with progressive supranuclear palsy (PSP) [15], one with primary progressive aphasia, two with frontotemporal dementia [16,

Table 1 Characteristics of the investigated cohort

	AD	4RT	Others	Controls
<i>n</i>	21	35	8	15
Subgroups	<i>n</i> = 5 SCD <i>n</i> = 10 MCI <i>n</i> = 6 ADD	10 PSP 25 CBS	2 SCD 1 MCI 2 FTD 1 vascular dementia 1 PPA 1 Parkinson's disease	n. a
Age (y)	67.7 \pm 7.4	69.7 \pm 9.5	70.5 \pm 6.0	67.4 \pm 9.5
Sex	9 female/12 male	21 female/14 male	3 female/5 male	8 female/7 male
PSP rating scale	18.5 \pm 2.5 (<i>n</i> = 2)	27.5 \pm 14.5 (<i>n</i> = 31)	25.0 \pm 5.0 (<i>n</i> = 2)	n. a
MMSE	26.2 \pm 4.0 (<i>n</i> = 18)	23.0 \pm 6.3 (<i>n</i> = 23)	28.5 \pm 1.5 (<i>n</i> = 2)	29.2 \pm 0.8 (<i>n</i> = 12)
MoCA	22.3 \pm 6.4 (<i>n</i> = 4)	22.4 \pm 6.8 (<i>n</i> = 24)	21.0 (<i>n</i> = 1)	n. a

AD, Alzheimer's disease; ADD, AD dementia; 4RT, 4-repeat tauopathies; SCD, subjective cognitive decline; MCI, mild cognitive impairment; PSP, progressive supranuclear palsy; CBS, corticobasal syndrome; FTD, frontotemporal dementia; PPA, primary progressive aphasia; MMSE, mini-mental state examination; MoCA, Montreal Cognitive Assessment

17], one with Parkinson's disease, one with vascular dementia, two with subjective memory complaints, and one with mild cognitive impairment without underlying AD pathology. For AD patients, the positive A β status was either obtained by PET (15/21 positive) or cerebrospinal fluid (positive for the six remaining patients). For AD patients with no available mini-mental state examination (MMSE) score but recorded Montreal Cognitive Assessment (MoCA) score, MoCA scores were converted into an equivalent MMSE score [18]. Patients with 4R-tauopathies (PSP and CBS) were assessed by the PSP rating scale. Tau-PET analysis and separate analysis of early-phase imaging of both tracers were reported in previous investigations [9, 13, 23–25]. The control cohort ($n=15$) was selected from previous studies [13, 23]. All controls had negative amyloid- and tau-PET scans (visual read) and a Fazekas score ≤ 1 . The mean age of the control cohort was 67.4 ± 9.5 years and none of the controls had memory impairment (MMSE, 29.2 ± 0.8) or motor symptoms.

Radiosynthesis and image acquisition

Radiosynthesis of [^{18}F]flutemetamol was performed as described previously [26]. [^{18}F]PI-2620 was synthesized using a BOC-protected nitro-precursor automated synthesis module (IBA, Synthera). After semipreparative high-performance liquid chromatography, radiochemical purity was $>97\%$. Yields were about 30% with a molar activity of 3×10^6 GBq/mmol.

PET data were acquired with a Biograph 64 or a Siemens mCT PET/CT scanner (Siemens Healthineers, Erlangen, Germany) at the Department of Nuclear Medicine, LMU Munich. The [^{18}F]flutemetamol acquisition was conducted in two phases, with a perfusion-weighted scan during 0–10 min post-injection, followed by a second dynamic recording during 90–110 min post-injection [27]. The [^{18}F]PI-2620-PET acquisition consisted of a dynamic recording during 0–60 min post-injection. The mean injected activity was 191 MBq (range, 151–223 MBq) for [^{18}F]PI-2620-PET and 185 MBq (range, 124–219 MBq) for [^{18}F]flutemetamol.

Image processing

Perfusion phase images were constructed during 0–10 min p.i. for [^{18}F]flutemetamol-PET and 0.5–2.5 min p.i. for [^{18}F]PI-2620-PET and summarized to a single frame, following precedent for the selection of the perfusion-weighted evaluations [9, 27]. Here, robust correlations between FDG-PET and different early time windows of amyloid-PET were observed, whereas the correlation between FDG-PET and early phase [^{18}F]PI-2620-PET was optimal for very early frames but decreased distinctly for acquisition times >5 min

p.i. For spatial normalization, perfusion-weighted images were registered to the template of a healthy control cohort using the PMOD Fusion tool (version 3.5, PMOD Technologies, Zurich, Switzerland). For each scan, we obtained segmentation of the SUV maps for each of the 246 brain regions defined by the Brainnetome Atlas [28], which were extracted using the PMOD View tool. For visualization of the local perfusion deficit, three-dimensional stereotactic surface projections (3D-SSP) [29] were created using the software Neurostat (Department of Radiology, University of Washington, Seattle, WA, USA). 3D-SSP visualizations were not analyzed but used for illustration purposes.

Statistical analysis

SUV ratios (SUVr) were computed relative to the respective global mean uptake and cerebellar uptake using a MATLAB (version R2016a, The MathWorks, Portola Valley, CA, USA) script [9, 27, 30]. Regional group differences in tracer uptake (z-scores) were computed for both tracers by contrasting the mean SUVrs by region in the patient versus control groups using MATLAB as well. Pearson's correlation coefficients between respective z-scores of early-phase [^{18}F]flutemetamol- and [^{18}F]PI-2620-PET recordings were evaluated by region and lobes with GraphPad Prism (version 8.4.3 (686)) after confirming normal distribution by a Kolmogorov–Smirnov test. We also evaluated the mean lobular z-scores in bilateral frontal ($n=34$ Brainnetome regions each side), temporal ($n=28$ regions each side), parietal ($n=19$ regions for each side), and occipital regions ($n=11$ regions each side). Patients with significant neuronal injury (>5 regions with z-scores <-3) and patients with different entities of neurodegenerative diseases (AD vs. 4R-tauopathies) served for subgroup analysis. For evaluation of the dependence of the correlation between early phases of tau-PET and amyloid-PET of the regional neuronal injury burden and the volumes of the region, Fisher's transformation was used. Partial regression corrected for age and gender was executed to evaluate the relation between symptom severity and perfusion deficit using MATLAB. A X^2 test was applied to test for similarity of [^{18}F]PI-2620 and [^{18}F]flutemetamol regions with a significant perfusion surrogate correlation with clinical severity.

Results

Regional comparison of early-phase [^{18}F]flutemetamol and early-phase [^{18}F]PI-2620 in different brain regions

All cortical brain regions and the evaluated subcortical regions (basal ganglia) showed high correlations of

early-phase [^{18}F]PI-2620 and [^{18}F]flutemetamol SUVr values, with the highest correlations in the left parietal lobe ($r=0.930$; $p<0.0001$) and the lowest in the left temporal lobe ($r=0.775$; $p<0.0001$). Correlation plots per lobe are shown in Fig. 1. There was no significant difference between single region r coefficients for global mean ($r=0.819\pm 0.316$) and cerebellar scaling ($r=0.820\pm 0.262$, $p=0.532$). The correlations for all single regions using global mean scaling as well as cerebellar scaling (as a cross-validation) are shown in Supplementary Tables 1 and 2.

Correlation between early phases of tau-PET and amyloid-PET in dependence of the regional neuronal injury burden

The agreement between early-phase tau-PET and amyloid-PET results was significantly lower in regions with less severe perfusion defects as indicated by lower z-score deviation: there was a moderate correlation of the mean z-score of the individual Brainnetome regions ($n=246$) assessed in [^{18}F]flutemetamol-PET and [^{18}F]PI-2620-PET and the correlation of both early-phase indices in the specific Brainnetome regions ($r=0.479$; $p<0.0001$). Figure 2A shows the mean regional z-scores against the regional correlations for both early-phase PET recordings.

Correlation between early phases of tau-PET and amyloid-PET in dependence of the region volume

The predefined Brainnetome regions had volumes between 0.67 and 12.41 cm³. Correlations between early phase uptakes of the two tracers were higher in the larger brain regions (Fig. 2B), giving a moderate positive correlation between the correlation between early-phase [^{18}F]flutemetamol-PET and [^{18}F]PI-2620-PET z-scores as a function of the size of region when evaluating global mean scaled data ($r=0.364$; $p<0.0001$).

Correlation of early phases of tau-PET and amyloid-PET in specific subgroups of patients with Alzheimer's disease and 4-repeat tauopathies

The correlation of perfusion surrogates using early-phase [^{18}F]flutemetamol-PET [^{18}F]PI-2620-PET did not significantly differ ($p=0.627$) between patients with AD ($r=0.843$ – 0.963) and patients with 4-repeat tauopathies ($r=0.740$ – 0.932) (Fig. 3). In particular, patients with AD showed the highest correlations in the parietal lobe, the frontal lobe (excluding the motor strip), the anterior cingulate gyrus, the putamen, and the caudate nucleus, as well as the superior and middle temporal gyrus, equally for both tracers. Patients with 4-repeat tauopathies

showed the highest correlation in the parietal lobe, the frontal lobe, the anterior and the posterior cingulate gyrus, and the caudate nucleus and the putamen, as well as the insula and the mesial occipital lobe, irrespective of the used tracer. Evaluation of the remaining eight patients without a clinical diagnosis of AD or 4-repeat tauopathy also showed a high correlation in all evaluated subregions ($r=0.778$ – 0.979).

Correlation between cognitive screening performance and neuronal injury assessment by early-phase tau- and amyloid-PET in patients with Alzheimer's disease

For 20 patients diagnosed with AD, MMSE or converted MoCA scores were available at the time of imaging (Table 1). Partial regression corrected for age and gender showed that cognitive assessment was a significant predictor ($p<0.05$) for the early-phase [^{18}F]flutemetamol z-score results in a total of 67/246 Brainnetome regions, especially in the parietal cortex, the precuneus, and the posterior cingulate gyrus (21/38 regions) (Fig. 4). The single region partial correlation coefficient rho ranged from 0.473 to 0.851 (median = 0.581). The partial regression evaluated for the perfusion phase of [^{18}F]PI-2620 PET showed a significant correlation of cognitive assessment and the z-scores in the same lobes in a total of 66/246 Brainnetome regions), e.g., in the parietal cortex, the precuneus, and the posterior cingulate gyrus (25/38 regions). The absolute magnitude of rho ranged from 0.470 to 0.814 (median = 0.579). The regions where z-scores correlated significantly with cognitive assessment were highly similar for early phase tau- and β -amyloid-PET ($X^2=0.01$).

Correlation between symptom severity and neuronal injury assessment by early-phase tau- and amyloid-PET in patients with 4-repeat tauopathies

Thirty-one patients with 4-repeat tauopathies had been assessed according to the PSP rating scale (PSPRS) at the time of imaging (Fig. 5). PSPRS scores were a significant predictor ($p<0.05$) of the apparent perfusion deficit of 21/246 regions in [^{18}F]flutemetamol- and 19/246 regions in [^{18}F]PI-2620-PET. The affected regions in these patients consisted mainly of subcortical regions, including the caudate nucleus and the thalamus (4/28 in [^{18}F]flutemetamol-PET and 7/28 in [^{18}F]PI-2620-PET), as well as the anterior cingulate gyrus (3/8 in [^{18}F]flutemetamol-PET and 5/8 in [^{18}F]PI-2620-PET). Additionally, a few regions of the (inferior) frontal lobe showed a significant correlation (10/68 in [^{18}F]flutemetamol-PET and 5/68 in [^{18}F]PI-2620-PET). The rho of single regions ranged between 0.39 and -0.65

Fig. 1 Correlation of early-phase [^{18}F]flutemetamol and [^{18}F]PI-2620 uptake in different brain regions of patients with neurodegenerative diseases after normalization to global mean SUV and z-score computation against a group of healthy controls. Left column, left brain; right column, right brain; the rows show the frontal, temporal, parietal, and occipital brain region as well as the basal ganglia from the top down

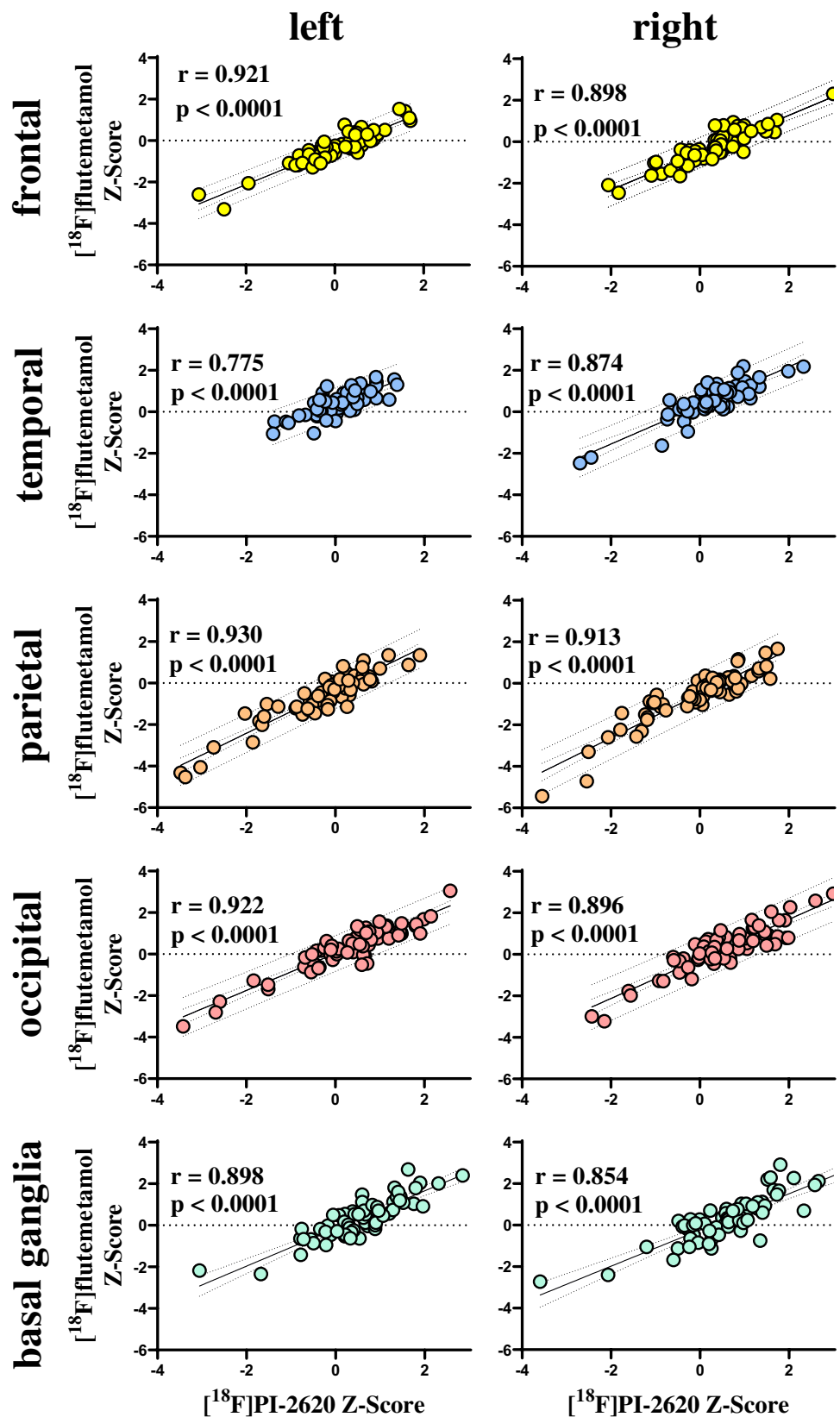

Fig. 2 **A** Regions with a less severe perfusion deficit as indicated by a higher z-score show lower correlation between the early-phase [¹⁸F]flutemetamol and [¹⁸F]PI-2620-PET readouts than in regions with more severe perfusion deficit. **B** Larger regions show a higher correlation of early-phase [¹⁸F]flutemetamol and [¹⁸F]PI-2620-PET readouts as compared to smaller regions

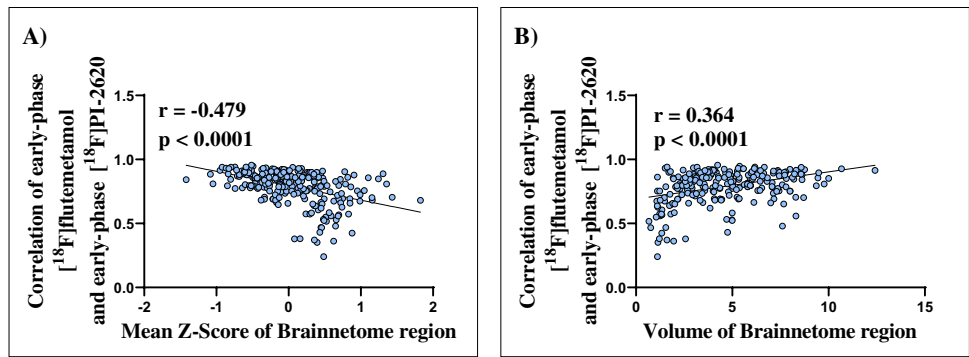

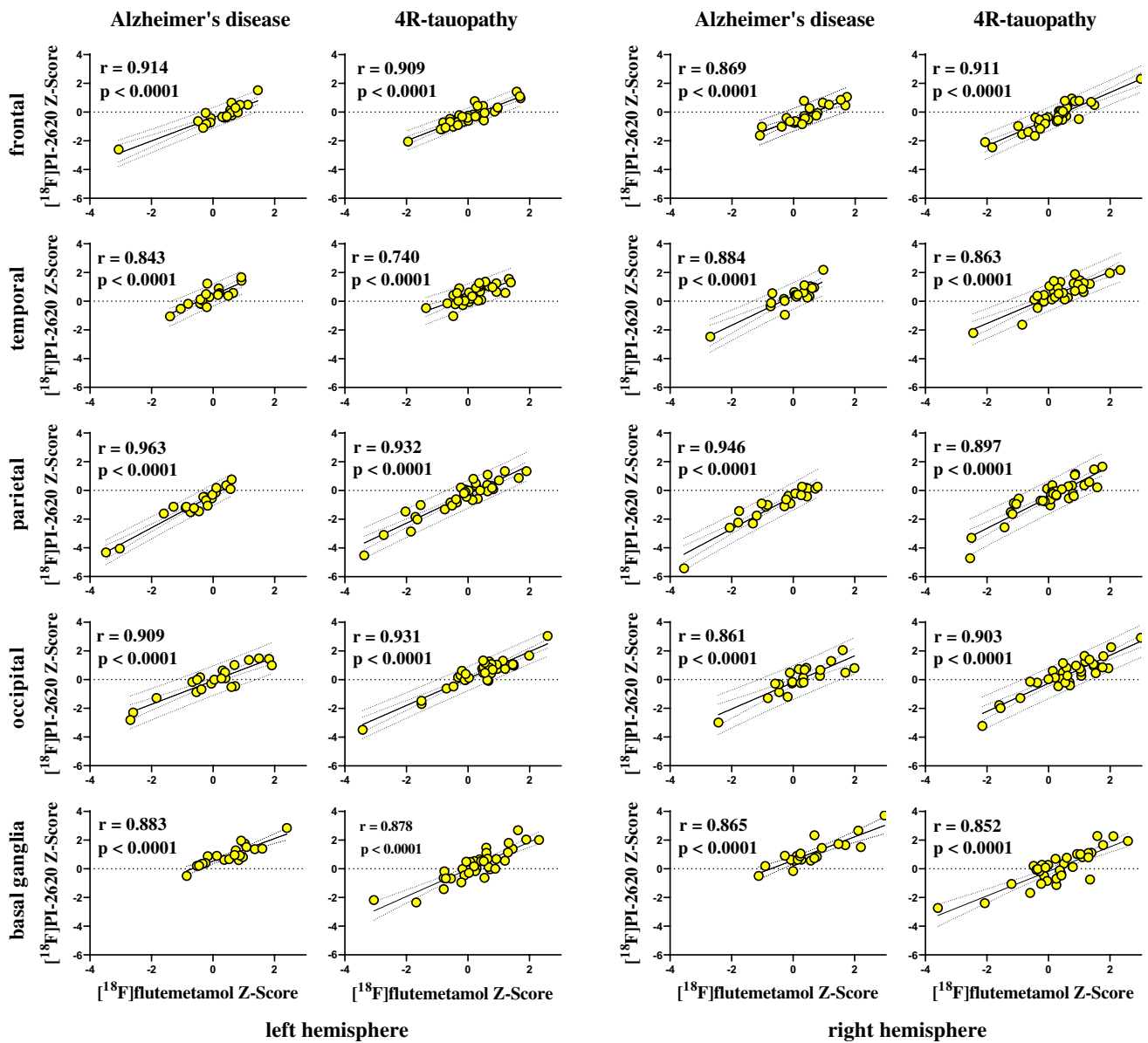

Fig. 3 Correlation of early-phase [¹⁸F]flutemetamol and [¹⁸F]PI-2620 z-scores in different brain regions for subgroups of patients with Alzheimer's disease and patients with 4R-tauopathies. Left two columns, left cerebral hemisphere; right two columns, right cerebral hemisphere;

first and third column, patients with Alzheimer's disease; second and fourth column, patients with 4R-tauopathies; the rows show the frontal, temporal, parietal, and occipital brain region as well as the basal ganglia, proceeding from the top down

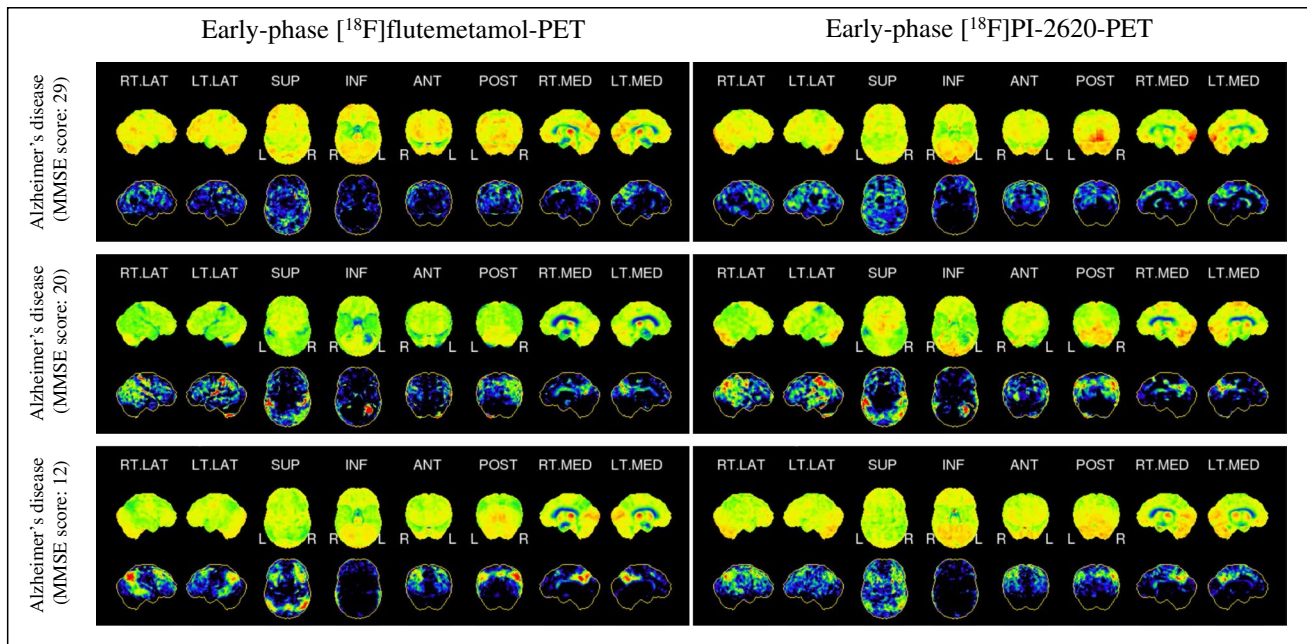

Fig. 4 Visual comparison of early-phase [^{18}F]flutemetamol (left side) and early-phase [^{18}F]PI-2620 (right side) PET images (three-dimensional stereotactic surface projections) in patients with Alzheimer's

disease. Upper row, patient with minor symptoms (MMSE score, 29). Middle row, patient with moderate symptoms (MMSE score, 20); lower row, patient with severe symptoms (MMSE score, 12)

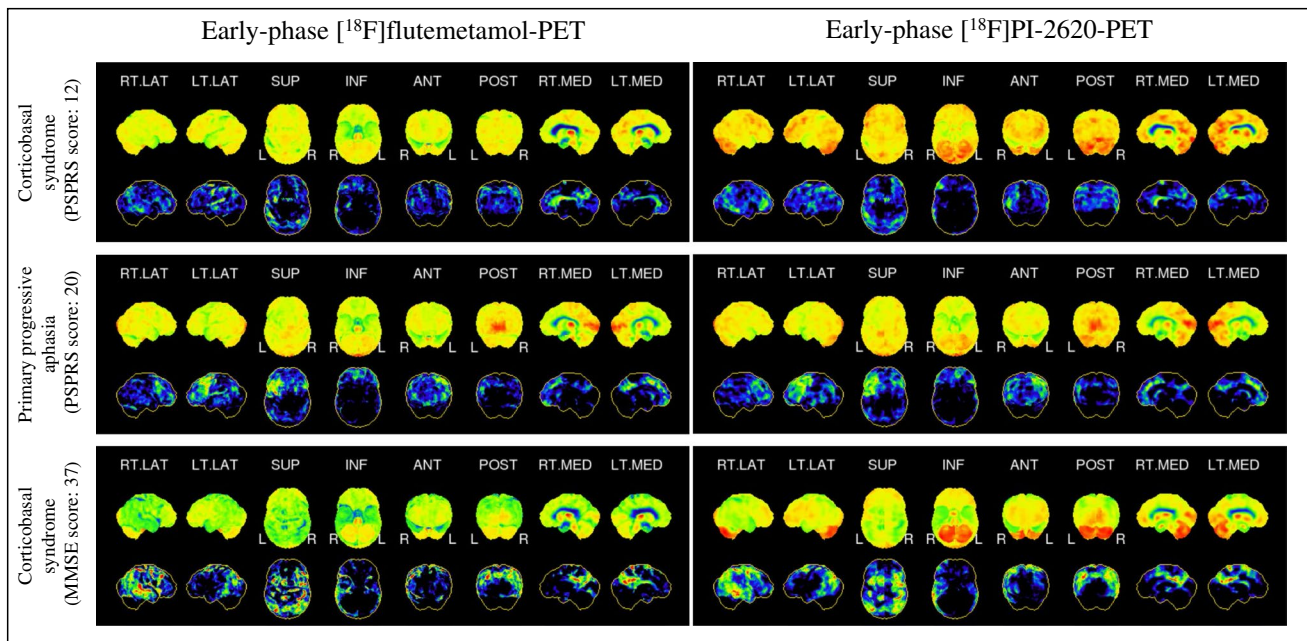

Fig. 5 Visual comparison of early-phase [^{18}F]flutemetamol (left side) and early-phase [^{18}F]PI-2620 (right side) PET images (three-dimensional stereotactic surface projections) in patients with 4R-tauopathies. Upper row, patient with corticobasal syndrome with minor symptoms and low PSPRS score (12). Middle row, patient with pri-

mary progressive aphasia with moderately severe symptoms (PSPRS score, 20); lower row, patient with corticobasal syndrome with severe symptoms (PSPRS score, 37). All patients indicated 4R-like tau positivity in the late-phase [^{18}F]PI-2620 tau-PET

(median, -0.43). The regions where z-scores correlated significantly with PSPRS scores were similar for early-phase tau- and amyloid-PET ($\chi^2=0.11$).

Discussion

Previous studies have shown a high correlation between the perfusion phase uptake of β -amyloid and tau-PET tracers with the extent of regional neuronal injury to FDG-PET [9–11, 24, 31–33]. These relationships are relevant in the context of flow–metabolism coupling and the cerebro-metabolic deficits occurring in AD and other neurodegenerative conditions. Indeed, cerebral perfusion-PET still has a role in the diagnosis of AD [34], although the regional relationship between perfusion and metabolic rate is imperfect [35]. A comprehensive imaging biomarker-based diagnostic workup in patients with neurodegenerative diseases may include FDG-PET, as well as β -amyloid-PET and tau-PET, for a classification within the A/T/N scheme, namely, amyloid-PET or CSF β -amyloid (A), CSF p-tau (T), and MRI-based medial temporal lobe atrophy (N) [7]. The opportunity for “one-stop-shop” PET examinations providing information about specific pathology and general decline in cerebral perfusion/metabolism within the setting of a single PET examination would offer many advantages both for the patient and for healthcare systems: first, a time-consuming and costly examination can be spared. Second, the radiation exposure to patients is reduced. Finally, there is no requirement for fasting prior to β -amyloid or tau-PET, which could be problematic for patients with poor glucose control. The current results additionally suggest the possibility of using early-phase β -amyloid-PET or early-phase tau-PET as surrogates for perfusion imaging. Comparable assessment of regional neuronal injury by early phase of [^{18}F]PI-2620-tau- and [^{18}F]flutemetamol-amyloid-PET potentially enable tracking longitudinal changes by serial PET examination with different tracers at different time points. This has clinical relevance since β -amyloid-PET can serve as early diagnostic biomarker of AD pathology [36]. On the other hand, tau-PET is more likely to be employed in patients with more advanced cognitive decline, since tau-PET signals have a more robust correlation with cognitive impairment [37].

For evaluation of the comparability of early-phase [^{18}F]flutemetamol-PET and [^{18}F]PI-2620-PET as markers of perfusion deficit, we investigated the correlation of the two markers across single brain regions. For subgroup analysis, we divided the patients into groups with AD or 4-repeat tauopathies. Furthermore, we evaluated the impact on these relationships of volume of evaluated regions, severity of perfusion deficit, and clinical symptoms using established clinical scores. We found strong to excellent correlations

between early phases of [^{18}F]PI-2620-tau-PET and [^{18}F]flutemetamol-amyloid-PET in the neocortical regions and in most of subcortical regions. In general, the correlation was the strongest in lobes, regions, and patients with a significant perfusion deficit. First, there was a moderate negative correlation of the z-score in single Brainnetome regions and the correlations between early-phase β -amyloid-PET and tau-PET, thus showing that a more severe perfusion deficit was associated with a higher correlation between early-phase [^{18}F]PI-2620-PET and [^{18}F]flutemetamol-PET. Second, among the four great lobes, the correlations between early-phase β -amyloid-PET and tau-PET were the highest in the frontal and parietal lobes. This is in line with more severe neuronal damage in the frontal lobe, manifesting in a lower average z-score (frontal, -0.315; parietal, -0.615; temporal, +0.485; occipital, +0.310). Third, sub-analysis of single Brainnetome regions showed the best correlation in known predilection sites of neuronal damage in patients with Alzheimer’s disease, e.g., the precuneus [38]. One reason for the improved comparability of the perfusion deficit assessment of both tracers in regions with a more severe perfusion deficit might result from an increased perfusion deficit-to-noise ratio. Higher perfusion deficit-to-noise ratios counteract the variance of PET imaging results, which is driven by confounding physical effects like attenuation, scattering, or random-coincidence events [39, 40]. We note that the perfusion phase of [^{18}F]flutemetamol-PET is less subject to noise when compared to the perfusion phase of [^{18}F]PI-2620-PET, due to the longer time frame of assessment. Thus, early-phase [^{18}F]flutemetamol-PET may have advantage to detect smaller perfusion deficits when compared to early-phase [^{18}F]PI-2620-PET.

In another sub-analysis, the perfusion surrogates from the two tracers correlated equally well in patients with different entities of neurodegenerative diseases, e.g., AD and 4-repeat tauopathies, which shows the robustness of our approach irrespective of the particular diagnosis. This result is consistent with recent findings showing that FDG-PET and the perfusion phases of β -amyloid or tau-PET were comparable for identifying patients with different neurodegenerative diseases [9, 11, 27].

Additionally, we investigated the correlation between perfusion surrogates as a function of the volume of the brain region. The two perfusion surrogates were more similar in larger regions than in small regions. That relationship is explainable by the greater quantitative robustness and lesser vulnerability to partial volume effects of larger structures.

Furthermore, we investigated the partial regression of clinical severity scores for AD and PSP with the z-scores in the Brainnetome regions, corrected for age and gender. We found that in the AD group, the MMSE scores were a significant predictor for z-scores in AD predilection sites. Patients with 4-repeat tauopathies similarly showed a significant relationship between their PSPRS scores and the

corresponding z-scores in PSP signature regions like the basal ganglia and the limbic lobe. This is in accord with recent results from our group indicating a high correlation between perfusion deficit and the PSP rating scale scores in patients with 4R-tauopathies [25]. Thus, perfusion-weighted imaging with [^{18}F]flutemetamol or [^{18}F]PI-2620 can serve for monitoring disease severity, irrespective of their properties as molecular imaging agents with specific for amyloid- β or tau. The slightly ameliorated correlation of clinical performance and [^{18}F]flutemetamol-amyloid-PET compared to [^{18}F]PI-2620-tau-PET might be explainable with a shorter interval between the clinical assessment and acquisition of [^{18}F]flutemetamol-amyloid-PET (90 ± 98 days vs. 181 ± 187 days).

The potential limitations of this study arise from the variable time interval between acquisitions of the early-phase β -amyloid and tau-PET imaging. A gap of as much as 18 months might well have been accompanied by disease progression, to the detriment of correlations between early phase PET results. Another limiting factor in this study is the lack of histopathological data, which might have established a certain diagnosis. Furthermore, we only considered cognitive screening at the time of imaging which resulted in some missing MMSE scores in the AD cohort. However, given the known strong association between neuronal injury and cognitive performance in AD [41, 42], this sample size was sufficient to assess the comparability of regional early-phase tau-PET and early-phase amyloid-PET correlations with MMSE.

Our use of early tracer uptake as a surrogate for cerebral perfusion calls for some consideration. The initial brain uptake of any PET tracer is a function of the tracer's permeability surface area product and the extraction fraction, which is the ratio of the unidirectional blood brain clearance (K1) to the perfusion rate, F. As such, recordings of initial tracer uptake are an imperfect surrogate of the rate of cerebral blood flow, which is best depicted by tracers with a high extraction fraction. For example, we have shown that initial brain uptake of the dopamine receptor ligand [^{18}F]fallypride correlated with a more direct index of perfusion rate, thus presenting a useful surrogate for age-dependent reductions in perfusion [43]. Additionally, there was a good correlation between the early perfusion phase uptake of the monoamine oxidase B ligand [^{11}C]deprenyl- d_1 with that of the β -amyloid tracer [^{11}C]PiB in the same individuals PET [19, 20]. Thus, the high initial uptake of [^{18}F]flutemetamol in rodent brain, peaking at $\text{SUV} = 5.8$ at 2 min post-injection [21], and similarly high uptake for [^{18}F]PI-2620 in non-human primate brain [22] are indicative of high extraction fraction, which is a necessary precondition for using early-phase uptake as a surrogate of perfusion rate. Furthermore, we note that reduced perfusion can also represent remote effects without local neuronal injuries, which needs to be

considered in the interpretation of perfusion surrogates as "N" biomarkers.

Conclusions

The early phases of [^{18}F]PI-2620-tau-PET and [^{18}F]flutemetamol-amyloid-PET brain uptake are comparable surrogates of cerebral perfusion deficit, as a biomarker for neuronal injury in neurodegenerative disorders. Uptake in regions of a highly parcellated brain atlas indicated robust agreement between early phases of tau-PET and amyloid-PET, especially in signature regions of significant neuronal damage in AD and PSP.

Supplementary Information The online version contains supplementary material available at <https://doi.org/10.1007/s00259-022-06087-y>.

Acknowledgements We thank the team of nuclear medicine at LMU Klinikum Munich as well as the patients and their families for participating in the study.

Funding Open Access funding enabled and organized by Projekt DEAL. J.L., S.K., and C.P. received research funding from Lüneburg heritage. S.K., J.L., R.P., C.P., M.B., and P.B. were funded by the Deutsche Forschungsgemeinschaft (DFG) under Germany's Excellence Strategy within the framework of the Munich Cluster for Systems Neurology (EXC 2145 SyNergy, ID 390857198).

Data availability The raw data supporting the conclusions of this article will be made available by the authors upon request to the corresponding author.

Declarations

Ethics approval All procedures performed in studies involving human participants were in accordance with the ethical standards of the institutional and/or national research committee (LMU Munich, application number 17–569) and with the 1964 Helsinki Declaration and its later amendments or comparable ethical standards.

Consent to participate Informed consent was obtained from all patients.

Conflict of interest MB received speaker honoraria from GE healthcare, Roche, and LMI and is an advisor of LMI. OS received research support from LMI. HB received reader honoraria from LMI. JL reports speaker fees from Bayer Vital, Biogen, and Roche, consulting fees from Axon Neuroscience and Biogen, author fees from Thieme medical publishers and W. Kohlhammer GmbH medical publishers, non-financial support from Abbvie, and compensation for duty as part-time CMO from MODAG, all outside the submitted work. The remaining authors declare that the research was conducted in the absence of any commercial or financial relationships that could be construed as a potential conflict of interest.

Open Access This article is licensed under a Creative Commons Attribution 4.0 International License, which permits use, sharing, adaptation, distribution and reproduction in any medium or format, as long as you give appropriate credit to the original author(s) and the source, provide a link to the Creative Commons licence, and indicate if changes were made. The images or other third party material in this article are included in the article's Creative Commons licence, unless indicated otherwise in a credit line to the material. If material is not included in

the article's Creative Commons licence and your intended use is not permitted by statutory regulation or exceeds the permitted use, you will need to obtain permission directly from the copyright holder. To view a copy of this licence, visit <http://creativecommons.org/licenses/by/4.0/>.


References

- Collaborators GDF. Estimation of the global prevalence of dementia in 2019 and forecasted prevalence in 2050: an analysis for the Global Burden of Disease Study 2019. *Lancet Public Health*. 2022;7(2):e105–25.
- Fillit H, Green A. Aducanumab and the FDA — where are we now? *Nat Rev Neurol*. 2021;17(3):129–30.
- Lowe SL, et al. Donanemab (LY3002813) Phase 1b study in Alzheimer's disease: rapid and sustained reduction of brain amyloid measured by florbetapir F18 imaging. *The Journal of Prevention of Alzheimer's Disease*. 2021;8(4):414–24.
- Dodel R, et al. Intravenous immunoglobulin for treatment of mild-to-moderate Alzheimer's disease: a phase 2, randomised, double-blind, placebo-controlled, dose-finding trial. *Lancet Neurol*. 2013;12(3):233–43.
- Tzimopoulou S, et al. A multi-center randomized proof-of-concept clinical trial applying [¹⁸F]FDG-PET for evaluation of metabolic therapy with rosiglitazone XR in mild to moderate Alzheimer's disease. *J Alzheimers Dis*. 2010;22(4):1241–56.
- Plehn JA-O. and R. Townley, Alzheimer's disease clinical trial update 2019–2021. (1432–1459 (Electronic)).
- Jack CR Jr. et al. A/T/N: an unbiased descriptive classification scheme for Alzheimer disease biomarkers. (1526–632X (Electronic)).
- Jack CR Jr, et al. NIA-AA research framework: toward a biological definition of Alzheimer's disease. *Alzheimers Dement*. 2018;14(4):535–62.
- Beyer L, et al. Early-phase [¹⁸F]PI-2620 tau-PET imaging as a surrogate marker of neuronal injury. *Eur J Nucl Med Mol Imaging*. 2020;47(12):2911–22.
- Meyer PT, et al. Dual-biomarker imaging of regional cerebral amyloid load and neuronal activity in dementia with PET and ¹¹C-labeled Pittsburgh compound B. *J Nucl Med*. 2011;52(3):393–400.
- Daerr S, et al. Evaluation of early-phase [(18)F]-florbetaben PET acquisition in clinical routine cases. *Neuroimage Clin*. 2017;14:77–86.
- Rauchmann BS, et al. Microglial activation and connectivity in Alzheimer disease and aging. *Ann Neurol*. 2022;92(5):768–81.
- Palleis C, et al. Cortical [(18)F]PI-2620 binding differentiates corticobasal syndrome subtypes. *Mov Disord*. 2021;36(9):2104–15.
- Armstrong MJ, et al. Criteria for the diagnosis of corticobasal degeneration. *Neurology*. 2013;80(5):496–503.
- Hoglinger GU, et al. Clinical diagnosis of progressive supranuclear palsy: The movement disorder society criteria. *Mov Disord*. 2017;32(6):853–64.
- Rabinovici GD, Miller BL. Frontotemporal lobar degeneration: epidemiology, pathophysiology, diagnosis and management. *CNS Drugs*. 2010;24(5):375–98.
- Gorno-Tempini ML, et al. Classification of primary progressive aphasia and its variants. *Neurology*. 2011;76(11):1006–14.
- Lawton M, et al. Validation of conversion between mini-mental state examination and Montreal cognitive assessment. *Mov Disord*. 2016;31(4):593–6.
- Rodriguez-Vieitez E, et al. Comparison of early-phase ¹¹C-deuterium-1-deprenyl and ¹¹C-Pittsburgh compound B PET for assessing brain perfusion in Alzheimer disease. *J Nucl Med*. 2016;57(7):1071–7.
- Peng S, et al. Dynamic ¹⁸F-FPCIT PET: quantification of Parkinson disease metabolic networks and nigrostriatal dopaminergic dysfunction in a single imaging session. *J Nucl Med*. 2021;62(12):1775.
- Snellman A, et al. Pharmacokinetics of [¹⁸F]flutemetamol in wild-type rodents and its binding to beta amyloid deposits in a mouse model of Alzheimer's disease. *Eur J Nucl Med Mol Imaging*. 2012;39(11):1784–95.
- Kroth H, et al. Discovery and preclinical characterization of [(18)F]PI-2620, a next-generation tau PET tracer for the assessment of tau pathology in Alzheimer's disease and other tauopathies. *Eur J Nucl Med Mol Imaging*. 2019;46(10):2178–89.
- Brendel M, et al. Assessment of ¹⁸F-PI-2620 as a biomarker in progressive supranuclear palsy. *JAMA Neurol*. 2020;77(11):1408–19.
- Florek L, et al. Dual time-point [¹⁸F]florbetaben PET delivers dual biomarker information in mild cognitive impairment and Alzheimer's disease. *J Alzheimers Dis*. 2018;66(3):1105–16.
- Katzdobl S et al. Additive value of [¹⁸F]PI-2620 perfusion imaging in four-repeat tauopathies. *European Journal of Nuclear Medicine and Molecular Imaging*, 2022.
- Senda M, et al. The clinical safety, biodistribution and internal radiation dosimetry of flutemetamol ((1)(8)F) injection in healthy Japanese adult volunteers. *Ann Nucl Med*. 2015;29(7):627–35.
- Schmitt J, et al. Dual-phase beta-amyloid PET captures neuronal injury and amyloidosis in corticobasal syndrome. *Front Aging Neurosci*. 2021;13: 661284.
- Fan L, et al. The human Brainnetome Atlas: a new brain atlas based on connective architecture. *Cereb Cortex*. 2016;26(8):3508–26.
- Minoshima S, et al. A diagnostic approach in Alzheimer's disease using three-dimensional stereotactic surface projections of fluorine-18-FDG PET. *J Nucl Med*. 1995;36(7):1238–48.
- Minoshima S et al. SNMMI procedure standard/EANM practice guideline for amyloid PET imaging of the brain 1.0. *J Nucl Med*, 2016. 57(8): p. 1316–22.
- Garibotto V, Morelli S, Pagani M. Dual-phase amyloid PET: hitting two birds with one stone. *Eur J Nucl Med Mol Imaging*. 2016;43(7):1300–3.
- Tiepol S, et al. Early [¹⁸F]florbetaben and [¹¹C]PiB PET images are a surrogate biomarker of neuronal injury in Alzheimer's disease. *Eur J Nucl Med Mol Imaging*. 2016;43(9):1700–9.
- Tiepol S, et al. Early after administration [¹¹C]PiB PET images correlate with cognitive dysfunction measured by the CERAD test battery. *J Alzheimers Dis*. 2019;68(1):65–76.
- Toyohara J, et al. Synthesis and evaluation of N-isopropyl-p-[(11)C]methylamphetamine as a novel cerebral blood flow tracer for positron emission tomography. *EJNMMI Res*. 2020;10(1):115.
- Henriksen OM, et al. Interindividual and regional relationship between cerebral blood flow and glucose metabolism in the resting brain. *J Appl Physiol*. 2018;125(4):1080–9.
- Jack CR Jr, et al. Tracking pathophysiological processes in Alzheimer's disease: an updated hypothetical model of dynamic biomarkers. *Lancet Neurol*. 2013;12(2):207–16.
- Ossenkoppele R, et al. Tau PET patterns mirror clinical and neuroanatomical variability in Alzheimer's disease. *Brain*. 2016;139(Pt 5):1551–67.
- Karas G, et al. Precuneus atrophy in early-onset Alzheimer's disease: a morphometric structural MRI study. *Neuroradiology*. 2007;49(12):967–76.
- Vaquero JJ, Kinahan P. Positron emission tomography: current challenges and opportunities for technological advances in clinical and preclinical imaging systems. *Annu Rev Biomed Eng*. 2015;17:385–414.

40. Teuho J et al. Magnetic resonance-based attenuation correction and scatter correction in neurological positron emission tomography/magnetic resonance imaging—current status with emerging applications. *Frontiers in Physics*, 2020. 7.
41. Newberg AB, et al. Initial clinical comparison of ^{18}F -florbetapir and ^{18}F -FDG PET in patients with Alzheimer disease and controls. *J Nucl Med*. 2012;53(6):902–7.
42. Shokouhi S, et al. Longitudinal progression of cognitive decline correlates with changes in the spatial pattern of brain ^{18}F -FDG PET. *J Nucl Med*. 2013;54(9):1564–9.
43. Cumming P, et al. Surrogate markers for cerebral blood flow correlate with [^{18}F]-fallypride binding potential at dopamine D(2/3) receptors in human striatum. *Synapse*. 2013;67(4):199–203.

Publisher's note Springer Nature remains neutral with regard to jurisdictional claims in published maps and institutional affiliations.

Authors and Affiliations

Friederike Völter¹ · Leonie Beyer¹ · Florian Eckenweber¹ · Maximilian Scheifele¹ · Ngoc Bui¹ · Marianne Patt² · Henryk Barthel² · Sabrina Katzdobler^{3,4} · Carla Palleis^{3,4} · Nicolai Franzmeier⁵ · Johannes Levin^{3,4,6} · Robert Pernecky^{4,6,7,8,9} · Boris-Stephan Rauchmann¹⁰ · Osama Sabri² · Jimin Hong¹⁰ · Paul Cumming^{11,12} · Axel Rominger¹¹ · Kuangyu Shi¹¹ · Peter Bartenstein^{1,6} · Matthias Brendel^{1,4,6} 

¹ Department of Nuclear Medicine, University Hospital of Munich, LMU Munich, Munich, Germany

² Department of Nuclear Medicine, University of Leipzig, Leipzig, Germany

³ Department of Neurology, University Hospital of Munich, LMU Munich, Munich, Germany

⁴ German Center for Neurodegenerative Diseases (DZNE), Munich, Germany

⁵ Institute for Stroke and Dementia Research (ISD), Munich, Germany

⁶ Munich Cluster for Systems Neurology (SyNergy), Munich, Germany

⁷ Department of Psychiatry and Psychotherapy, University Hospital, LMU Munich, Munich, Germany

⁸ Ageing Epidemiology (AGE) Research Unit, School of Public Health, Imperial College London, London, UK

⁹ Sheffield Institute for Translational Neuroscience (SITraN), University of Sheffield, Sheffield, UK

¹⁰ Department of Radiology, University Hospital, LMU Munich, Munich, Germany

¹¹ Department of Nuclear Medicine, Bern University Hospital, Bern, Switzerland

¹² School of Psychology and Counselling, Queensland University of Technology, Brisbane, Australia