

This is a repository copy of Functional imaging in asthma and COPD: design of the NOVELTY ADPro substudy.

White Rose Research Online URL for this paper: <u>https://eprints.whiterose.ac.uk/195782/</u>

Version: Supplemental Material

Article:

Marshall, H. orcid.org/0000-0002-7425-1449, Wild, J.M., Smith, L.J. orcid.org/0000-0002-5769-423X et al. (4 more authors) (2023) Functional imaging in asthma and COPD: design of the NOVELTY ADPro substudy. ERJ Open Research, 9 (1). 00344. ISSN 2312-0541

https://doi.org/10.1183/23120541.00344-2022

Reuse

Items deposited in White Rose Research Online are protected by copyright, with all rights reserved unless indicated otherwise. They may be downloaded and/or printed for private study, or other acts as permitted by national copyright laws. The publisher or other rights holders may allow further reproduction and re-use of the full text version. This is indicated by the licence information on the White Rose Research Online record for the item.

Takedown

If you consider content in White Rose Research Online to be in breach of UK law, please notify us by emailing eprints@whiterose.ac.uk including the URL of the record and the reason for the withdrawal request.



eprints@whiterose.ac.uk https://eprints.whiterose.ac.uk/

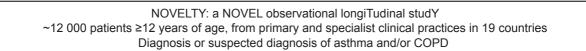

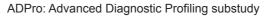

~180 patients already enrolled in NOVELTY to be recruited from two primary care sites in York, UK

Representative spread of physician-assigned diagnosis and severity

Imaging and physiological tests will be performed at the POLARIS lung imaging centre at the University of Sheffield, UK Patients will travel ~1 h by car from York to the imaging centre for visit 1 and visit 2



Visit 2 (12±2 months)

Visit 1 (Day 0)

Visits 1 and 2			
Physiological data	HeightWeight	Calculated BMI Waist circumference	Heart ratePregnancy status
Risk factor assessments	 Smoking statu Occupational 	is and history exposure to pollutants	Allergens
Study questionnaire	 Asthma/COPD treatments (duration and posology) in last 12 months Concomitant inhaled corticosteroid and bronchodilator medications in previous 24 h Smoking activity in previous 24 h Prior exacerbations in previous 6 weeks 		

Visit 1 All imaging and physiological testing performed post-BD	Visit 2 Imaging and physiological tests performed pre- and post-BD	
Imaging (¹²⁹ Xe MRI and ¹ H MRI)	AOS (R5–R20)	
MBW	FeNO	
AOS (R5–R20)	TL _{co}	
TL _{co}	Body plethysmography	
Body plethysmography	Spirometry	
Spirometry	Imaging (129Xe MRI and 1H MRI)	
	Administration of 400 µcg of salbutamol	
	After ≥20 min, all imaging and physiological tests (except FeNO) will be repeated post-BD	
	$\overline{\mathbf{Q}}$	

Primary substudy objectives

Determine the distributions of whole lung functional and morphological measurements assessed with MRI (ventilation, gas transfer, airway microstructural indices)