

This is a repository copy of *Tricuspid valve infective endocarditis in a non-IVDU patient with atopic dermatitis*.

White Rose Research Online URL for this paper: http://eprints.whiterose.ac.uk/169172/

Version: Published Version

Article:

Woodun, H., Bouayyad, S., Sahib, S. et al. (3 more authors) (2020) Tricuspid valve infective endocarditis in a non-IVDU patient with atopic dermatitis. Oxford Medical Case Reports, 2020 (7). omaa045. ISSN 2053-8855

https://doi.org/10.1093/omcr/omaa045

Reuse

This article is distributed under the terms of the Creative Commons Attribution-NonCommercial (CC BY-NC) licence. This licence allows you to remix, tweak, and build upon this work non-commercially, and any new works must also acknowledge the authors and be non-commercial. You don't have to license any derivative works on the same terms. More information and the full terms of the licence here: https://creativecommons.org/licenses/

Takedown

If you consider content in White Rose Research Online to be in breach of UK law, please notify us by emailing eprints@whiterose.ac.uk including the URL of the record and the reason for the withdrawal request.



eprints@whiterose.ac.uk https://eprints.whiterose.ac.uk/



Oxford Medical Case Reports, 2020;7,207-210

doi: 10.1093/omcr/omaa045 Case Report

CASE REPORT

Tricuspid valve infective endocarditis in a non-IVDU patient with atopic dermatitis

Heerani Woodun^{1,*,†}, Sarah Bouayyad², Sura Sahib³, Nadir Elamin¹, Steven Hunter⁴ and Abdallah Al-Mohammad¹

¹Cardiology Department, Sheffield Teaching Hospitals, Sheffield S5 7AU, UK, ²ENT Department, Tameside General Hospital, Ashton-Under-Lyne OL6 9RW, UK, ³Dermatology Department, Doncaster Royal Infirmary, Doncaster DN2 5LT, UK, ⁴Cardiothoracic Department, Sheffield Teaching Hospitals, Sheffield S5 7AU, UK

*Correspondence address. Tel: +447958911373; E-mail: heerani.woodun@doctors.org.uk; ORCID Identifier: https://orcid.org/0000-0003-2051-3906

Abstract

A 29-year-old male, with chronic atopic dermatitis (AD), presented with a 2-week history of fatigue, pyrexia and weight loss. Examination showed eczematous patches with lichenified papules, erosions on the right shin and a new murmur. Blood cultures isolated methicillin-sensitive *Staphylococcus aureus*. Transthoracic echocardiography showed vegetation on the tricuspid valve (TV) that was adherent to the septal leaflet. He was treated for infective endocarditis, attributed to poorly controlled AD, with intravenous Flucloxacillin. Due to ongoing sepsis and pulmonary septic emboli, Clindamycin was added. He underwent TV repair; the septal leaflet was excised, and the remnant two leaflets were brought together with a ring. His patent foramen ovale was closed. His skin was treated with topical steroids and emollients. Right-sided endocarditis of an intact TV is uncommon in a non-intravenous drug user. Therefore, this novel case portrays the importance of aggressively managing AD as it is a risk factor for significant systemic infections.

INTRODUCTION

Atopic dermatitis (AD) affects 1–3% of the population and is seen in all age groups. Antimicrobial, antifungal and antiviral peptides, induced by inflammation, are deficient in patients with atopic dermatitis, and there is skin colonisation by *Staphy*lococcus aureus in more than 90% of patients. This increases the risk of invasion of bacteria through the interrupted skin barrier, subsequently promoting bacteraemia and extracutaneous infections including endocarditis, meningitis, encephalitis, bone and joint infections and sepsis [1–5]. We discuss a case of infective endocarditis in a 29-year-old male with AD and no history of recreational drug use.

CASE REPORT

A 29-year-old male presented with a 2-week history of fatigue, headache, fever and weight loss. He had AD since childhood with recurrent exacerbations that were managed topically by his general practitioner. He was not on regular medications and had no known drug allergies, but he had a history of hay fever and family history of atopy. He never smoked, did not drink alcohol and had never used recreational drugs. Prior to admission, he developed an acute AD flare-up that was poorly controlled.

On presentation, he was pyrexial at 38.9°C with a blood pressure of 128/84 mmHg, respiratory rate of 20 breaths per minute and heart rate of 100 beats per minute. His AD affected his upper

[†]Heerani Woodun, http://orcid.org/0000-0003-2051-3906

Received: February 15, 2020; Revised: March 21, 2020; Accepted: April 28, 2020

[©] The Author(s) 2020. Published by Oxford University Press. All rights reserved. For Permissions, please email: journals.permissions@oup.com.

This is an Open Access article distributed under the terms of the Creative Commons Attribution Non-Commercial License (http://creativecommons.org/ licenses/by-nc/4.0/), which permits non-commercial re-use, distribution, and reproduction in any medium, provided the original work is properly cited. For commercial re-use, please contact journals.permissions@oup.com

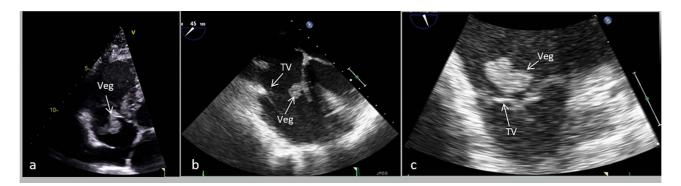

Figure 1: Pre-operative echocardiographic images showing tricuspid valve vegetation (a,b,c).

Modified Duke Criteria for diagnosing infective endocarditis.

Major criteria

- 1. Blood culture positive for infective endocarditis (IE)
- a. Typical microorganisms consistent with IE from two separate blood cultures:
 i. Viridans streptococci, Streptococcus bovis, HACEK group, Staphylococcus aureus; or
- ii. Community-acquired enterococci, in the absence of a primary focus; or b. Microorganisms consistent with IE from persistently positive blood cultures, defined as
- follows:
- i. At least two positive cultures of blood samples drawn \ge 12 hours apart; or
- ii. All of three or a majority of four separate cultures of blood (with first and last sample drawn at least 1 hour apart) c. Single positive blood culture for Coxiella burnetil or antiphase I IgG antibody titer >1:800
- 2. Evidence of endocardial involvement
- Echocardiogram positive for IE defined as follows:

 Oscillating intracardiac mass on valve or supporting structures, in the path of regurgitant jets, or on implanted material in the absence of an alternative anatomic explanation; or b. Abscess; or
- c. New partial dehiscence of prosthetic valve
- 4. New valvular regurgitation (worsening or changing of pre-existing murmur not sufficient)

Minor criteria

- 1. Predisposition: predisposing heart condition, or injection drug use
- 2. Fever: temperature >38°C
- Vascular phenomena: major arterial emboli, septic pulmonary infarcts, mycotic aneurysm, intracranial hemorrhage, conjunctival hemorrhages, and Janeway lesions
- Immunologic phenomena: glomerulonephritis, Osler's nodes, Roth's spots, and rheumatoid factor
- Microbiological evidence: positive blood culture but does not meet a major criterion as noted above or serological evidence of active infection with organism consistent with IE
 Echocardiographic minor criteria eliminated

Interpretation

- Definite infective endocarditis
- Pathologic criteria:
- Microorganisms demonstrated by culture or histologic examination of a vegetation, a vegetation that has embolized, or an intracardiac abscess specimen; or
 Pathologic lesions; vegetation, or intracardiac abscess confirmed by histologic examina-
- tion showing active endocarditis
- Clinical criteria:
 Two major criteria; or
- One major criterion and three minor criteria; or
- Five minor criteria
- Possible infective endocarditis
- Clinical criteria
- One major criterion and one minor criterion; or
- Three minor criteria
- Diagnosis of infective endocarditis is rejected
- Firm alternate diagnosis explaining evidence of infective endocarditis; or
- Resolution of infective endocarditis syndrome with antibiotic therapy for ≤4 days: or
- No pathologic evidence of infective endocarditis at surgery or autopsy, with antibiotic therapy for \leq 4 days; or
- · Does not meet criteria for possible infective endocarditis, as above

Figure 2: Modified Duke criteria for diagnosing infective endocarditis [6].

and lower limbs as hyperpigmented eczematous areas with lichenification, excoriation and xerosis with crusted erosion on the right shin. He had no peripheral stigmata of infective endocarditis, but he had a systolic murmur over the tricuspid area. His electrocardiogram showed sinus tachycardia with a normal PR interval. C-reactive protein level and white cell counts were raised at 248 mg/L and 14.9×10^{9} cells/L, respectively, and blood cultures isolated methicillin-sensitive *Staphylococcus aureus* (MSSA). An urgent transthoracic echocardiogram (TTE) showed a large mobile structure (Fig. 1) that appeared to be attached to the tricuspid valve's septal leaflet. This mass prolapsed between the right atrium and right ventricle. There was mild TV regurgitation, a small patent foramen ovale (PFO) and good left and right ventricular systolic functions.

He was diagnosed with definitive infective endocarditis (Fig. 2: meeting all major criteria and minor criteria 2,3) and MSSA bacteraemia, clinically felt to be attributed to his dermatitis (Fig. 3). He was urgently referred to the dermatology team who advised treatment with potent steroid cream, emollients and antimicrobial washes.

He was started on intravenous 2 g Flucloxacillin four times daily (QDS). He suddenly developed dyspnoea, chest pain and haemoptysis. Chest computed tomography (CT) confirmed acute pulmonary emboli, in keeping with septic emboli and infarcts (Fig. 4). Anticoagulation was not advised initially due to the risk of haemorrhagic transformation. Nine days later, Clindamycin 600 mg QDS was added because of ongoing pyrexia. Due to a positive sputum culture, Flucloxacillin was escalated to Meropenem.

Surgery was initially delayed because of chest sepsis; however, because of ongoing pleuritic chest pain and haemoptysis, it was undertaken on day 17. He underwent tricuspid valve repair and annuloplasty with a 28-mm Carpentier Edwards physic annuloplasty ring. The defect in the septal leaflet was closed directly, and the resultant gap was closed by moving the posterior leaflet onto the septum. This left the new valve functionally bicuspid (Fig. 5). The vegetation included part of the papillary muscle that had ruptured. There was a right to left shunt via the small PFO, which spontaneously closed.

Meropenem was de-escalated to Flucloxacillin 3 days postoperatively. Repeat echocardiogram showed good valve function, reasonable left ventricular systolic function, but impaired right systolic function and mild tricuspid regurgitation. Since postoperative CRP levels remained static, CT chest was repeated. A significant increase in embolic burden and infarction was noted, and a clinical decision was made to start anticoagulation.

Repeat blood cultures were negative and he remained apyrexial. An echocardiogram, 1 month later, showed improving right ventricular function. His inpatient stay was complicated by a subsequent hospital acquired pneumonia and Influenza A. Upon completion of 6 weeks of Flucloxacillin and Clindamycin, his CRP level was 17 mg/L. He was discharged on Apixaban for 3 months and emollients with local dermatology follow-up.

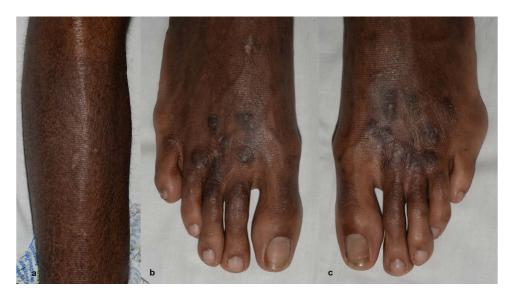

Figure 3: Atopic dermatitis, excoriation and erosion in right shin secondary to xerosis and chronic itching (a) and symmetrical lichenification on both feet (b and c).

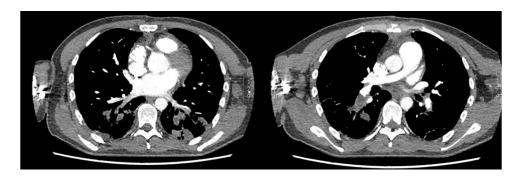

Figure 4: CT scan showing pulmonary emboli in left and right pulmonary arteries (a,b).

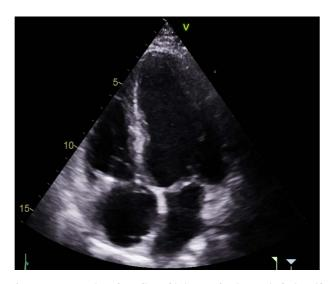

Figure 5: Post-operative echocardiographic images showing repaired tricuspid valve.

DISCUSSION

Infective endocarditis (IE) is associated with high morbidity; its in-hospital mortality rate varies from 15 to 30%. The literature relating atopic dermatitis to IE keeps expanding and yet, patients are not receiving optimal dermatological treatment and appropriate referral [7]. Indeed, Aoyagi et al. [5] identify 24 cases of infective endocarditis in patients with atopic dermatitis; median age was 27.5 years old (similar to our patient), younger compared to the median age of IE in the general population. Micallef et al. [3] report a similar case to ours with the mitral valve being affected, and Tsuboi et al. [8] report a patient with AD having Staphylococcus aureus bacteraemia complicated by psoas abscess and IE.

About 5–10% of IE cases are right sided and are most commonly seen in intravenous drug users and immunosuppressed patients. Immunosuppression, the presence of cardiac effects or previous valvuloplasty are recognised risk factors. Our patient was healthy beyond the atopic dermatitis, with no history of recreational drug use. This supports the evidence that AD is an independent risk factor for IE.

Complications of IE include embolic events, which can occur in 20–50% of patients. Aoyagi et al. [5] report that 62.5% of their 24 cases developed embolic events, 50% of which were cerebral. Our patient developed pulmonary emboli with recurrent haemoptysis. The decision to anticoagulate was challenging, but he was started on therapeutic Dalteparin and then Apixaban.

Recognising infective endocarditis and its source is essential for appropriate management. When patients with AD present with prolonged pyrexia, IE should be ruled out including metastatic spread, as per Tsuboi et al. [8]

Therefore, we strongly recommend the early involvement of dermatologists in patients with uncontrolled atopic dermatitis to achieve optimum control and prevent complications. Topical steroids and oral immunosuppressants are established treatments. Dupilumab is a safe and effective biologic treatment for AD used for refractory cases [9]. Nakanishi et al. [10] support treatment of AD with Dupilumab 2 months before elective cardiac surgery for a case of IE. It is also important to educate patients to seek medical attention when their skin condition flares up. Early use of antibiotics for active infections or prophylactic antimicrobial washes could potentially be considered.

SUPPLEMENTARY MATERIAL

Supplementary material is available at the Oxford Journal of Medical Case Reports online.

ACKNOWLEDGEMENTS

We would like to thank the patient and his family. We extend our thanks to the echocardiography, radiology and medical photography departments of the Sheffield Teaching Hospitals for facilitating the acquisition of relevant materials.

FUNDING

We declare no funding support.

ETHICAL APPROVAL

Ethical approval was not required.

CONSENT

Consent was obtained from the patient using the Oxford University Press Consent Form and the identity has been protected.

GUARANTOR

Dr Heerani Woodun. This manuscript has not been published and is not under consideration for publication elsewhere. All the authors have read the manuscript and have approved this submission.

CONFLICT OF INTEREST STATEMENT

We declare no conflict of interest.

REFERENCES

- 1. Ring J, Alomar A, Bieber T, Deleuran M, Fink-Wagner A, Gelmetti C *et al*. Guidelines for treatment of atopic eczema (atopic dermatitis) Part I. JEADV 2012;**26**:1045–60.
- Hauser C, Wuethrich B, Matter L, Wilhelm JA, Sonnabend W, Schopfer K. Staphylococcus aureus skin colonization in atopic dermatitis patients. *Dermatologica* 1985;170: 35–9.
- 3. Micallef MJ, Ramphul A. Infective endocarditis in a patient with atopic dermatitis. JC Cases 2016;13:153–4.
- Serrano L, Patel KR, Silverberg JI. Association between atopic dermatitis and extracutaneous bacterial and mycobacterial infections: a systematic review and meta-analysis. J Am Acad Dermatol 2019;80:904–12.
- Aoyagi S, Oda T, Wada K, Nakamura E, Kosuga T, Yasunaga H. Infective endocarditis associated with atopic dermatitis: report of a case and review of reported cases. Int Heart J 2018;59:420–3.
- Li JS, Sexton DJ, Mick N, Nettles R, Fowler VG Jr, Ryan T et al. Proposed modifications to the Duke criteria for the diagnosis of infective endocarditis. Clin Infect Dis 2000;30:633–8.
- Schmidt SAJ, Olsen M, Schmidt M, Vestergaard C, Langan SM, Deleuran MS et al. Atopic dermatitis and risk of atrial fibrillation or flutter: A 35-year follow-up study. J Am Acad Dermatol 2019;S0190-9622:32614–3. doi: 10.1016/j.jaad.2019.08.039.
- Tsuboi I, Yumoto T, Toyokawa T, Matsueda K, Horii J, Naito H et al. Staphylococcus aureus Bacteremia complicated by psoas abscess and infective endocarditis in a patient with atopic dermatitis. Case Reports in Infectious Diseases 2017;1–4. doi: 10.1155/2017/4920182.
- Blauvelt A, de Bruin-Weller M, Gooderham M et al. Longterm management of moderate-to-severe atopic dermatitis with dupilumab and concomitant topical corticosteroids (LIBERTY AD CHRONOS): a 1-year, randomised, doubleblinded, placebo-controlled, phase 3 trial. The Lancet 2017 Jun;389:2287–303. doi: 10.1016/s0140-6736(17)31191-1.
- Nakanishi M, Oota E, Tomita Y, Kato T, Imanishi T. A case of infective endocarditis associated with atopic dermatitis perioperatively treated with dupilumab. J Dermatolog Treat 2019;30:674–6. doi: 10.1080/09546634.2019.1568379.