

This is a repository copy of Assessment of mitral valve regurgitation by cardiovascular magnetic resonance imaging.

White Rose Research Online URL for this paper: https://eprints.whiterose.ac.uk/155223/

Version: Published Version

## Article:

Garg, P. orcid.org/0000-0002-5483-169X, Swift, A.J., Zhong, L. et al. (7 more authors) (2020) Assessment of mitral valve regurgitation by cardiovascular magnetic resonance imaging. Nature Reviews Cardiology, 17. pp. 298-312. ISSN 1759-5002

https://doi.org/10.1038/s41569-019-0305-z

## Reuse

This article is distributed under the terms of the Creative Commons Attribution (CC BY) licence. This licence allows you to distribute, remix, tweak, and build upon the work, even commercially, as long as you credit the authors for the original work. More information and the full terms of the licence here: https://creativecommons.org/licenses/

## Takedown

If you consider content in White Rose Research Online to be in breach of UK law, please notify us by emailing eprints@whiterose.ac.uk including the URL of the record and the reason for the withdrawal request.



# Assessment of mitral valve regurgitation by cardiovascular magnetic resonance imaging

Pankaj Garg<sup>1\*</sup>, Andrew J. Swift<sup>1</sup>, Liang Zhong<sup>2</sup>, Carl-Johan Carlhäll<sup>3</sup>, Tino Ebbers<sup>3</sup>, Jos Westenberg<sup>4</sup>, Michael D. Hope<sup>5</sup>, Chiara Bucciarelli-Ducci<sup>6</sup>, Jeroen J. Bax<sup>7</sup> and Saul G. Myerson<sup>8</sup>

Abstract | Mitral regurgitation (MR) is a common valvular heart disease and is the second most frequent indication for heart valve surgery in Western countries. Echocardiography is the recommended first-line test for the assessment of valvular heart disease, but cardiovascular magnetic resonance imaging (CMR) provides complementary information, especially for assessing MR severity and to plan the timing of intervention. As new CMR techniques for the assessment of MR have arisen, standardizing CMR protocols for research and clinical studies has become important in order to optimize diagnostic utility and support the wider use of CMR for the clinical assessment of MR. In this Consensus Statement, we provide a detailed description of the current evidence on the use of CMR for MR assessment, highlight its current clinical utility, and recommend a standardized CMR protocol and report for MR assessment.

Mitral regurgitation (MR) is a common valvular heart disease and is the second most frequent indication for heart valve surgery in Western countries<sup>1</sup>. Almost 9% of the general population aged >75 years in the USA have MR<sup>2</sup>. Cardiac imaging is crucial for diagnosis, identifying the cause of the disease, monitoring disease progression and planning definitive treatment for MR<sup>3</sup>. Echocardiography remains the first-line and most widely available imaging test for the assessment of MR. Cardiovascular magnetic resonance imaging (CMR) has also emerged in the past 20 years as a robust, noninvasive imaging modality for the assessment of patients with MR<sup>4</sup>. CMR offers a comprehensive evaluation of MR and its effects on the heart by providing precise volumetric assessment (using cine images) and myocardial scar or fibrosis assessment (using the late gadolinium enhancement (LGE) technique). Therefore, CMR is often complementary to echocardiography in informing the clinical management of MR4.

As more evidence is gathered for the use of CMR in the assessment of MR, clinicians and researchers need a standard CMR protocol to follow in order to improve the consistency of mitral valve assessment. A consistent approach will further improve the clinical translation and adoption of CMR for the assessment of the mitral valve and MR. Although evidence-based data from randomized clinical trials are limited for MR assessment, in this Consensus Statement we highlight the role of CMR in the assessment of MR and provide recommendations for a standardized protocol and reporting method.

## Methods

A panel of individuals with vast expertise in MR assessment by standard and emerging methods of CMR gathered in a closed group meeting titled 'Mitral Valve Regurgitation Assessment by Cardiac Magnetic Resonance' held at the joint EuroCMR-Society for Cardiovascular Magnetic Resonance (SCMR) meeting in Barcelona, Spain, in January 2018. The organizers of the meeting (P.G. and J.W.) appointed a scientific committee (A.J.S., L.Z., C.-J.C. and T.E.) to discuss the appropriateness of the meeting, clinical needs, topics to be discussed and, more importantly, to identify experts in the field to cover all aspects relevant to the goal of the meeting. The appointment of international experts was decided by general agreement among the members of the scientific committee. A follow-up meeting was arranged at the Joint Annual Meeting ISMRM-ESMRMB in Paris, France, in June 2018. A final teleconference was arranged in February 2019, after completion of an electronic database search and collection of evidence.

The evidence-based literature was synthesized by the following authors: P.G., A.J.S., L.Z. and C.-J.C. They searched electronic databases including MEDLINE

\*e-mail: p.garg@ sheffield.ac.uk https://doi.org/10.1038/ s41569-019-0305-z

(PubMed), Embase, the Cochrane library and OpenGray up to 8 January 2019, with no restriction on language. The search terms included "mitral regurgitation", "cardiovascular magnetic resonance" and "echocardiography". All retrospective and prospective studies that reported both CMR and echocardiography of MR were considered eligible. In addition, A.J.S. checked the reference lists of selected articles for further relevant articles. Review articles, case reports, comments and author replies were excluded. The final decision on inclusion was reached through a consensus of the four screening authors.

The main objectives at the meetings were to appraise previous and new lines of evidence on CMR-based assessment of the mitral valve, to review available data on the diagnostic and prognostic value of CMR in the MR setting, and to provide recommendations for the standardization of imaging protocols for use in clinical trials and experimental scenarios. For the consensus recommendations, open discussions took place between all experts, and verbal agreements were made. A majority of experts had to agree with a statement or recommendation for it to be included in this Consensus Statement. This Consensus Statement summarizes the final conclusions and recommendations agreed by the expert panel in the meetings.

### **Current clinical guidelines**

The ESC and AHA/ACC guidelines for the management of valvular heart disease emphasize the severity of the MR in deciding whether patients are eligible for mitral valve surgery<sup>3,5</sup>, while also emphasizing the importance of assessing the haemodynamic effects of the MR on the left ventricle and left atrium. The AHA/ACC guidelines highlight that CMR is an appropriate test in chronic primary MR to assess ventricular volumes and function or even MR severity, especially when these issues are not satisfactorily addressed by transthoracic echocardiography (TTE)<sup>5</sup>. In addition, for chronic secondary MR, CMR is indicated to establish and/or to assess myocardial viability, which in turn might influence the management of functional MR5. Similarly, the ESC guidelines on valvular heart disease recommend CMR assessment in patients with inadequate TTE imaging for ventricular volume and function assessment<sup>3</sup>. These guidelines do not detail several additional areas in which CMR can provide information on the aetiology of MR (primary or secondary),

#### Author addresses

<sup>1</sup>Department of Infection, Immunity and Cardiovascular Disease, University of Sheffield, Sheffield, UK.

- <sup>2</sup>National Heart Centre Singapore, Duke–NUS Medical School, National University of Singapore, Singapore, Singapore.
- <sup>3</sup>Department of Medical and Health Sciences, Linköping University, Linköping, Sweden. <sup>4</sup>Department of Radiology, Leiden University Medical Center, Leiden, Netherlands. <sup>5</sup>Department of Radiology, University of California-San Francisco, San Francisco, CA, USA.
- <sup>6</sup>Bristol Heart Institute, Bristol National Institute of Health Research (NIHR) Biomedical Research Centre, University Hospitals Bristol NHS Trust and University of Bristol, Bristol, UK.

<sup>7</sup>Department of Cardiology, Leiden University Medical Center, Leiden, Netherlands. <sup>8</sup>Departments of Cardiology and Cardiovascular Medicine, University of Oxford Centre for Clinical Magnetic Resonance Research, John Radcliffe Hospital, Oxford, UK. including the assessment of mitral valve leaflet or scallop function<sup>6</sup>. Moreover, the guidelines have limited recommendations on how to perform comprehensive assessment of MR by CMR in a standardized way.

## **Evidence for CMR to assess MR**

CMR is an emerging, noninvasive tool that can provide comprehensive assessment of the mitral valve and MR. As previously stated, CMR provides excellent accuracy and reproducibility in the assessment of ventricular and atrial size and function<sup>7</sup>, allowing for comprehensive longitudinal and postoperative assessment of reverse left ventricular (LV) remodelling. Studies evaluating the role of CMR for the assessment of MR are listed in TABLE 1. A thorough evaluation with the use of cine CMR allows a systematic inspection of the anatomy of the mitral valve and characterizes the MR, both of which contribute to determining the aetiology of the MR<sup>8</sup>. The severity of the MR can be evaluated using several CMR-based quantitative techniques that are detailed below. Furthermore, CMR can provide information about the mechanism of MR by identifying morphological abnormalities of the mitral valve apparatus<sup>9,10</sup>. The presence of billowing or flail segments can be identified by dedicated cine imaging focusing on the different scallops of the mitral valve leaflets8. In secondary MR, CMR can provide an accurate assessment of LV dilatation and (dys)function, in addition to the identification of myocardial and papillary muscle scar formation<sup>11</sup>.

### **Clinical outcome studies**

Primary MR. In a prospective, multicentre study by Myerson and colleagues, 109 asymptomatic patients with moderate or severe primary MR defined by echocardiography had CMR scans at baseline and were followed up for up to 8 years (mean 2.5 ± 1.9 years)<sup>12</sup>. CMR quantification of MR accurately identified patients who progressed to having symptoms or other indications for surgery: 91% of participants with a regurgitant volume ≤55 ml survived to 5 years without surgery compared with only 21% of participants with a regurgitant volume >55 ml (P < 0.0001)<sup>12</sup>. Similar findings were observed in a further prospective, dual-centre study by Penicka and colleagues in which 258 asymptomatic patients with moderate or severe primary MR defined by echocardiography underwent CMR and were followed up for a median of 5 years<sup>13</sup>. In this study, the researchers demonstrated that CMR-derived MR volume was the best predictor of mortality (area under the curve = 0.72). In addition, when MR volume was combined with the development of an indication for mitral valve surgery as a clinical outcome, the predictive value increased (area under the curve = 0.83)<sup>13</sup>. The other major finding of this study was that the agreement between echocardiography and CMR for classifying primary MR was poor for patients with late systolic MR or multiple MR jets (both  $\kappa < 0.2$ )<sup>13</sup>. These findings suggest that, in patients who have complex primary MR jet physiology, standard CMR quantification of MR can offer complementary information to that obtained by echocardiography for consideration of valvular intervention.

Study (year)	n	Prospective study?	Correlation (r) <sup>a</sup>	Bias (ml) <sup>b</sup>
LVSV – AoPC method				
Penicka et al. (2018) <sup>13</sup>	258	Yes	0.61	17.1±28.9
Heo et al. (2017) <sup>44</sup>	37	Yes	PISA: 0.81	$-15.2 \pm 18.3$
			2D volumetric: 0.56	$-17.4 \pm 29.4$
			3D echo: 0.94	8.7±11.6
Harris et al. (2017) <sup>45</sup>	22	Yes	-	-
Sachdev et al. (2017) <sup>46</sup>	50	Yes	0.79	-0.6 (-43 to 44)
Myerson et al. (2016) <sup>12</sup>	109	Yes	-	-
Aplin et al. (2016) <sup>47</sup>	72	Yes	0.80	11±28
Lopez-Mattei et al. (2016) <sup>48</sup>	70	No	0.59	2±17
Uretsky et al. (2015) <sup>19</sup>	103	Yes	0.60	16 (–38 to 70)
Brugger et al. (2015) <sup>49</sup>	55	Yes	3D TOE PISA: 0.87	–5.9 (–26.5 to 14.7)
			3D TTE PISA: 0.74	–11.8 (–39.4 to 15.8)
Choi et al. (2014) <sup>50</sup>	52	Yes	2D TTE PISA: 0.84	-10.4 (-29.8 to 8.9)
			3D TTE PISA: 0.91	0.9 (–12.8 to 14.7)
Van De Heyning et al. (2013) <sup>51</sup>	38	Yes	2D TTE Doppler: –0.14	39 (limits not reported)
			TTE PISA: 0.45	30 (limits not reported)
Thavendiranathan et al.	35	Yes	3D integrated PISA: 0.92	1.4 (–17 to 19.8)
(2013) <sup>52</sup>			3D peak PISA: 0.87	15.3 (–10.2 to 40.8)
Son et al. (2013) <sup>53</sup>	32	Yes	2D PISA: 0.55	7.9 (–46.9 to 62.8)
			2D VM: 0.58	16.7 (–44.9 to 78.2)
			3D FVCD: 0.85	5.7 (–27.9 to 39.3)
Reddy et al. (2013) <sup>54</sup>	44	Yes	-	-
Cawley et al. (2013) <sup>55</sup>	10	Yes	PISA: 0.96	-4 (-29 to 22)
			Doppler: 0.85	21 (–28 to 72)
Hamada et al. (2012) <sup>56</sup>	46	Yes	EROA: 0.75	20 (–41 to 81)
			AROA:-	13 (–22 to 47)
Skaug et al. (2010) <sup>57</sup>	27	Yes	0.78	$-4.7 \pm 30.6$
Shanks et al. (2010) <sup>43</sup>	30	Yes	2D TTE: -	–12.4 (–45.6 to 20.8)
			3D TEE: -	-2.32 (-18.6 to 13.9)
Myerson et al. (2010) <sup>58</sup>	55	Yes	-	-
Hellgren et al. (2008) <sup>59</sup>	18	Yes	-	–27.5 (–65.4 to 10.3)
Gabriel et al. (2008) <sup>60</sup>	27	Yes	-	-
Gelfand et al. (2006) <sup>61</sup>	107	Yes	-	-
Kizilbash et al. (1998) <sup>62</sup>	22	Yes	0.92	3±13
Hundley et al. (1995) <sup>63</sup>	17	Yes	-	-
LVSV – RVSV method				
Sukpraphrute et al. (2012) <sup>31</sup>	43	No	PISA: 0.48	-6.4 (-49 to 36)
Kon et al. (2004) <sup>35</sup>	28	No	-	-
MVPC – AoPC method				
Polte et al. (2017) <sup>64</sup>	40	Yes	-	-
Buck et al. (2008) <sup>65</sup>	73	Yes	0.63	$-13.5 \pm 10.3$
Fujita et al. (1994) <sup>66</sup>	19	Yes	_	_

Table 1 | (cont.) Studies assessing the use of CMR in MR with or without echocardiography

Study (year)	n	Prospective study?	Correlation (r) <sup>a</sup>	Bias (ml)⁵
4D-flow methods				
Kamphuis et al. (2019) <sup>67</sup>	160	No	-	-
Feneis et al. (2018) <sup>30</sup>	21	No	Direct: 0.81	-
			Indirect: 0.97	-
Calkoen et al. (2015) <sup>37</sup>	32	Yes	0.50–0.60	-
Roes et al. (2009) <sup>28</sup>	51	No	-	-
Marsan et al. (2009) <sup>68</sup>	64	Yes	3D TTE: 0.94	–0.08 (–7.7 to 7.6)
			2D TTE: -	–2.9 (–18 to 12.5)
Westenberg et al. (2008) <sup>38</sup>	30	No	-	-
Other quantitative methods				
Gorodisky et al. (2018) <sup>69</sup>	27	Yes	CMR PISA versus echo PISA: 0.87	-
Uretsky et al. (2010) <sup>70</sup>	23	No	-	-
Nonquantitative methods				
Heitner et al. (2012) <sup>71</sup>	68	No	0.47	-
Ozdogan et al. (2009) <sup>72</sup>	21	No	-	-
Buchner et al. (2008) <sup>34</sup>	35	Yes	CMR EROA versus echo EROA: 0.81	-
Aurigemma et al. (1990) <sup>73</sup>	50	Yes	-	-
Pflugfelder et al. (1989) <sup>74</sup>	26	Yes	-	-

AoPC, aortic phase-contrast stroke volume; AROA, anatomical regurgitant orifice area; CMR, cardiac magnetic resonance imaging; echo, echocardiography; EROA, effective regurgitant orifice area; FVCD, full-volume colour Doppler echocardiography; LVSV, left ventricular stroke volume; MR, mitral regurgitation; MVPC, mitral valve phase-contrast stroke volume; PISA, proximal isovelocity surface area; RVSV, right ventricular stroke volume; TOE, transoesophageal echocardiography; TTE, transthoracic echocardiography; VM, volumetric quantification method. <sup>a</sup>Between echocardiography-determined and CMR-determined MR volume. <sup>b</sup>Regurgitant volume (echocardiography – CMR).

LGE has been reported on CMR images in patients with primary MR, especially in those with mitral valve prolapse<sup>8,14</sup>. In addition, in patients with primary MR, LGE of papillary muscles is associated with complex ventricular arrhythmias<sup>15</sup>. Subsequent evidence confirms that LV fibrosis indicated by LGE is more prevalent in MR with mitral valve prolapse than in patients without prolapse, whereas patients with mitral valve prolapse and concomitant LV fibrosis have the highest rate of arrhythmic events<sup>15</sup>. Persistent volume overload from MR results in impaired LV function and the presence of diffuse myocardial fibrosis<sup>16</sup>. Mitral annulus disjunction is an abnormal atrial displacement of the hinge point of the mitral valve away from the ventricular myocardium<sup>17</sup>. Mitral annulus disjunction has been associated with mitral valve prolapse and sudden cardiac death owing to ventricular arrhythmias<sup>9,18</sup>.

Secondary MR. A prospective, multicentre study in 103 patients with either primary or secondary MR showed substantial discordance in the severity of MR as assessed with either CMR or echocardiography on the basis of either the American Society of Echocardiography integrated method or the proximal isovelocity surface area (PISA)-based regurgitant volume<sup>19</sup>. In addition, in the subset of patients who had mitral valve surgery and underwent postoperative CMR, good correlation existed between LV remodelling and MR severity as assessed by CMR (r=0.85; P<0.0001), but not when assessed by echocardiography (r=0.32; P=0.1), either categorically or quantitatively, with the use of the PISA method.

Persistent volume overload from MR results in impaired LV function and subsequent myocardial fibrosis<sup>16</sup>. In patients with ischaemic cardiomyopathy and severe MR, the presence of severe scarring in the region of the posterior papillary muscle, as detected by preoperative CMR, can render these patients unsuitable for mitral annuloplasty<sup>20</sup>. Moreover, the extent of myocardial scarring is also informative about the progression of ischaemic MR<sup>21</sup>.

In summary, CMR has become an established noninvasive imaging modality to assess the severity of MR. CMR can be used to phenotype prognostically relevant clinical features that are complementary to those identified by echocardiography in patients with MR.

## CMR acquisition protocol to assess MR

A CMR study should aim to answer several clinical questions (BOX 1) that influence the management of patients with MR. A comprehensive MR protocol should assess the mitral valve anatomy and function to define the cause of the MR — primary (organic) versus secondary (functional), LV and right ventricular (RV) volumes and function, and quantify the MR (FIG. 1a). However, given that TTE, the first-line imaging test, can provide information on the aetiology of the MR in the majority of patients, we also include a CMR protocol focused on MR quantification (FIG. 1b). A decision on whether to use

the comprehensive or the focused CMR protocol should be made depending on the quality of the information gained from TTE.

## **Cine** images

Standard cine CMR should be performed according to the SCMR recommendations<sup>22</sup>:

- Standard, long-axis, steady state, free-precession cine images: four-chamber (horizontal long-axis), two-chamber (vertical long-axis) and three-chamber (LV outflow tract view).
- A stack of contiguous cines perpendicular to the mitral commissures, transecting the principal line of coaptation, approximately in a modified LV outflow tract plane. These should have a slice thickness of 5 mm and no gap, with a temporal resolution of ≥45 ms (REF.<sup>23</sup>) (FIG. 2). The main aim is to cover all the mitral scallops: A1–P1, A2–P2 and A3–P3. Additional commissural cines are acquired perpendicular to the lines of coaptation next to each of the commissures if the commissures are at an oblique angle to the central coaptation line (FIG. 2, lines 'a' and 'b').
- Standard, contiguous, short-axis, LV cine stack with extended coverage of the mitral valve.
- Specific short-axis cine perpendicular to the tips of the mitral valve in systole (if an optimal image is not obtained within the LV stack).

Tips. On cine acquisitions, flow turbulence (for example, because of MR jets) produces spin-spin dephasing, which can be visualized as hypointense areas within the blood pool inside the relevant cardiac chamber. This phenomenon allows the observer to make a gross qualitative assessment of the MR. If steady state, freeprecession cines do not show the flow void clearly, fast spoiled gradient-recalled echo cines with longer repetition and echo times can be performed to visualize the MR regurgitant flow void better. However, this qualitative MR assessment is very susceptible to changes in cine pulse sequences and therefore should be used cautiously. Visualization of the MR jet on cine images can, however, inform about the aetiology (in addition to cine imaging of leaflet anatomy and function) - eccentric jets associated with mitral valve leaflet prolapse versus a central jet associated with mitral annular dilatation or LV dilatation resulting in non-coaptation. Aetiologies of MR that are more challenging to diagnose, such as cleft mitral valve or perforated leaflets, can also be assessed well with a combination of cine and flow imaging. Owing to variations in breath holds, a stack of contiguous 5-mm slices can have spatial misalignment, which should be carefully judged during scanning. If the cusp views are missed during scanning, additional imaging can be required.

## Flow imaging

**2D** *phase-contrast flow.* Currently, the standard approach to flow imaging is 2D phase-contrast, velocity-encoded imaging. For this approach, one-direction (through-plane), motion-encoded, cine gradient-echo sequences are used. The preferred sequence parameters

### Box 1 | Clinical questions in CMR assessment of MR

A comprehensive cardiovascular magnetic resonance imaging (CMR) study should aim to answer the following clinical questions in the assessment of mitral regurgitation (MR) for consideration of mitral valvular intervention<sup>3</sup>.

### What is the aetiology of the MR?

- Primary or secondary
- Presence and location of myocardial infarction on late gadolinium enhancement imaging

#### How severe is the MR?

Are any signs present on imaging in asymptomatic patients that might indicate worse outcome if valve intervention is delayed?

- Dilated left ventricle
- Borderline reduced left ventricular ejection fraction
  Dilated left atrium
- Progressive dilatation of the left ventricle and worsening of left ventricular function

#### Has the MR worsened?

• On longitudinal CMR studies, has the MR volume or MR fraction worsened?

for 2D phase-contrast imaging are included in the SCMR recommendations<sup>22</sup>:

- Aortic forward flow: a through-plane image plane should be placed at the sino-tubular junction in end diastole to quantify forward flow for the calculation of MR volume (LV stroke volume minus aortic forward flow). This plane should be perpendicular to the vessel. In published studies, baseline velocity encoding for aortic flow is 2.0–2.5 m/s. If there is significant aliasing, consider increasing the velocity encoding or imaging slightly higher than the previously prescribed phase-contrast through-plane.
- MR visual assessment: a long-axis LV outflow track phase-contrast stack that is perpendicular to the commissures, aligned with the direction of inflow and transecting the principal line of coaptation, is recommended to visualize MR jets in multiple planes. This visualization will clarify the aetiology of the MR. Alternatively, an experienced operator can plan a single image to capture through-plane flow on the atrial side of the valve.

*Tips.* Signal averaging can be used within the limits of breath-holding capabilities. Free breathing, respiratory navigator-based signal-averaging techniques can be applied to improve the temporal or spatial resolution if necessary. The potential for background flow offset errors can be reduced by ensuring that phase-contrast sequences are acquired with the region of interest (the ascending aorta) located at the iso-centre of the magnet to minimize any inhomogeneities in the magnetic field<sup>24</sup>. Background phase offset errors can significantly hinder the accuracy of flow measurement<sup>25</sup>, and background flow correction processes should be used, such as the interpolated automatic sequence<sup>26</sup>, where available. In patients with clinically significant aortic sinus turbulent flow, the through-plane image plane can be positioned at

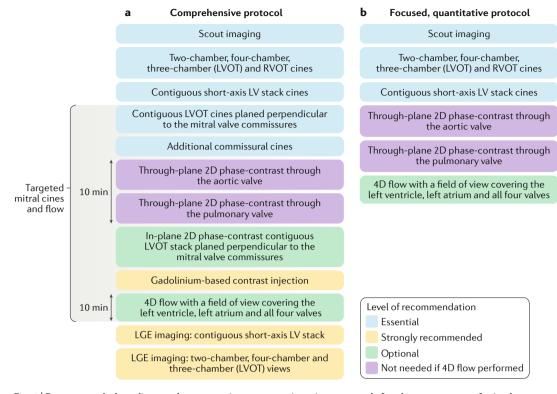

Fig. 1 | Recommended cardiovascular magnetic resonance imaging protocols for the assessment of mitral **regurgitation. a** | Comprehensive cardiovascular magnetic resonance imaging protocol for the assessment of mitral regurgitation. **b** | Focused, quantitative protocol. LGE, late gadolinium enhancement; LV, left ventricular; LVOT, left ventricular outflow tract; RVOT, right ventricular outflow tract.

the level of the main pulmonary artery in the ascending aorta to quantify aortic forward flow.

In patients with arrhythmias (mostly atrial fibrillation), consider performing multiple phase-contrast acquisitions and also using arrhythmia-rejection sequences. If arrhythmia rejection is used for phasecontrast acquisitions, it should be similarly applied to the functional cine images. This approach will at least provide consistency between the flow and the functional measurements. Performing 2D phase-contrast through the mitral valve for forward and backward flow quantification is not recommended, mainly because this technique remains highly susceptible to through-plane mitral annular motion. Furthermore, for dynamic regurgitant jets, the acquisition plane cannot be adapted to the changing direction of flow.

**4D** phase-contrast flow. The 2D phase-contrast can be swapped for 4D phase-contrast flow if local established expertise and technical knowledge exist to quantify transvalvular flow with this approach. 4D-flow CMR techniques offer further improvements in the assessment of MR and are entering clinical practice<sup>27</sup>. Advantages of MR quantification with the use of 4D-flow CMR include single-acquisition, single-sequence, retrospective analysis that allows valve tracking to account for motion throughout the cardiac cycle as well as direct measurement of MR<sup>28</sup>. Direct quantification of the regurgitant jet is particularly useful in pathologies involving multiple valves. A systematic review of 4D flow-derived methods for MR quantification identified seven studies that demonstrated that 4D flowderived MR volume is similar to that derived using standard CMR methods and even to that derived using 3D transoesophageal echocardiography (TOE) methods<sup>29</sup>. In one study, a standard CMR method for quantification of MR volume and 4D flow-derived methods yielded similar results<sup>30</sup>.

For 4D-flow CMR, a retrospectively electrocardiogramgated sequence covering the complete cardiac cycle, with a temporal resolution of  $\geq$ 45 ms and a spatial resolution of 3 mm × 3 mm × 3 mm or higher is recommended<sup>31</sup>. The field of view should preferably cover the whole left ventricle, left atrium and aortic outflow track, including the proximal ascending aorta. Before analysis, 4D velocity data should be carefully checked for errors and, where possible, these errors should be resolved.

### LGE imaging

LGE imaging should be performed in accordance with published guidelines<sup>22</sup>. Contiguous, short-axis, LV stack LGE imaging is recommended, in addition to LGE in the three standard long-axis planes.

## Analysis

### Mitral valve anatomy

*Leaflet morphology.* A visual assessment should be made of all four components of the mitral valve: the anterior and posterior leaflets, the annulus, the subvalvular apparatus (papillary muscles), and LV contractility (including

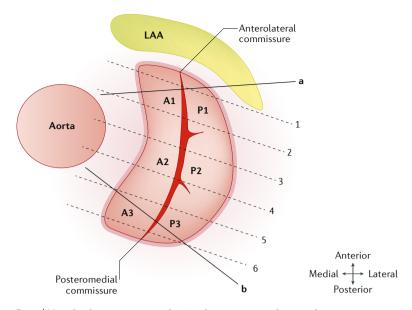

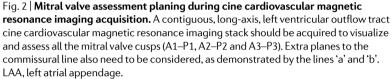

any regional wall-motion abnormalities). Abnormal leaflet morphology includes thickening, calcification, redundancy, perforation, vegetations, other masses and clefts. These abnormalities should be described in detail (diffuse versus focal, the size and the leaflet location). Abnormal subvalvular morphology can involve chordal rupture, thickening, fusion, very large vegetations and masses, which should similarly be described in detail by size and location. Abnormal annular morphology comprises dilatation and/or calcification (seen as signal loss). The long-axis stack is best for making the visual assessment of the mitral valve leaflets. Longitudinal mitral annulus disjunction distance is measured from the junction of the left atrial (LA) wall and the mitral valve leaflet to the top of the LV wall at end systole in long-axis cines and is defined as being clinically significant if the distance is  $\geq$  1.0 mm.

*Leaflet motion*. Leaflet motion can be described using Carpentier's classification: type I (normal leaflet motion); type II (excessive leaflet motion); and type III (restricted leaflet motion), subcategorized as type IIIa (restricted during both systole and diastole) and type IIIb (restricted only during systole). After a comprehensive review of leaflet morphology and motion, a possible aetiology for the MR should be described according to TABLE 2. Case studies are provided in FIG. 3. The aetiology should be consistent with the overarching diagnosis. Sometimes, a mixed picture of both primary and secondary MR can exist — for example, pre-existing secondary MR caused by dilated cardiomyopathy together with a newly torn chord or flail leaflet.

### Methods of MR quantification

Several qualitative and quantitative methods of MR assessment by CMR are available.

*Qualitative assessment.* The MR jet should be visualized using both cine and 2D phase-contrast CMR, as described in the MR assessment protocol. This approach is mainly performed by visual assessment of the MR jet on the basis of spin dephasing on cine images. MR jet characterization should include whether the jet is central or eccentric, and early, mid, late or pan systolic.

4D-flow CMR allows for visualization of 2D velocity vectors in any plane, facilitating a comprehensive assessment of the blood flow dynamics in the left atrium<sup>32,33</sup>. MR jets are dynamic and can change directions during systole depending on mitral leaflet adaptations. Velocity vector visualization of LA flow coupled with cine CMR can help to understand the cause of the MR (FIG. 4). Velocity vector visualization of the velocity jet is preferred over spin dephasing because it provides truly quantitative, directional velocity data. In addition, this method can offer a better assessment of the extent of MR than is provided by Doppler imaging (which is single velocity-encoded imaging), especially when the MR jet is swirling within the left atrium.

Table 2   Modified Carpentier's classification of mitral valve morphology and MR aetiology					
Type of leaflet motion	Normal mitral valve leaflet		Abnormal mitral valve leaflet		
	Leaflet lesion (morphology)	Aetiology: secondary MR	Leaflet lesion (morphology)	Aetiology: primary MR	
Type I: normal leaflet motion	Annular dilatation	Dilated cardiomyopathy <sup>a</sup> or left atrial dilatation	Leaflet perforation (tear)	Endocarditis	
Type II: excess leaflet motion (prolapse or flail)	-	-	Elongation (rupture of chordae or papillary muscle)	Degenerative valve disease, endocarditis, trauma or ischaemic cardiomyopathyª	
Type Illa: restricted leaflet motion (both in diastole and systole)	-	-	Leaflet thickening (retraction), leaflet calcification, chordal thickening (retraction), fusion or commissural fusion	Rheumatic heart disease, carcinoid heart disease or dilated cardiomyopathy	
Type IIIb: restricted leaflet motion (mainly in systole)	Left ventricular dilatation (aneurysm)	lschaemic cardiomyopathy <sup>a</sup> or dilated cardiomyopathy <sup>a</sup>	Papillary muscle displacement or chordae tethering	lschaemic cardiomyopathy <sup>a</sup> or dilated cardiomyopathy <sup>a</sup>	

MR, mitral regurgitation. <sup>a</sup>Mixed aetiology.

*Quantitative assessment.* CMR planimetry of the anatomical mitral regurgitant lesion in patients with MR is feasible and allows quantification of MR, which has been shown to have good agreement with quantification by other invasive and noninvasive methods<sup>34</sup>. Quantification of mitral regurgitant volume and fraction is the recommended technique because most clinical outcome data are available. The MR volume can be obtained by four different methods (FIG. 5).

1. The difference between the LV stroke volume (LVSV) calculated using planimetry of cine steady

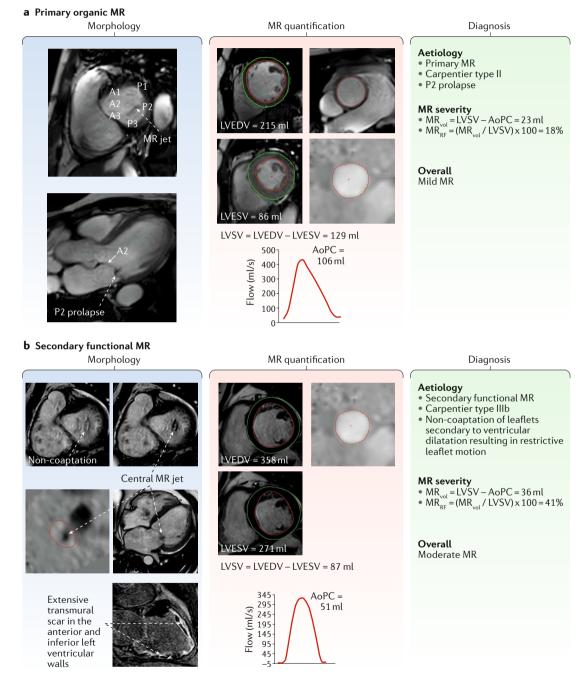

Fig. 3 | **Case studies of primary and secondary MR. a** | Mitral regurgitation (MR) assessment with cardiovascular magnetic resonance imaging in a patient with organic MR. Prolapse of the P2 can be seen on the three-chamber view during mid-systole (morphology panel, bottom image), and the resulting MR jet is visualized on the short-axis view (morphology panel, top image). The MR volume ( $MR_{vol}$ ) is quantified using the standard method: left ventricular stroke volume (LVSV) minus aortic phase-contrast forward volume (AoPC). **b** | MR assessment in a patient with ischaemic cardiomyopathy. Non-coaptation owing to ventricular dilatation is seen on the short-axis cines (morphology panel, top images). A through-plane phase-contrast acquisition shows the central MR jet (morphology panel, right-hand middle image). Late gadolinium enhancement imaging reveals extensive ischaemic myocardial scaring (Morphology panel, right-hand bottom image). LVEDV, left ventricular end-diastolic volume; LVESV, left ventricular end-systolic volume; MR<sub>RF</sub>, mitral regurgitation fraction.

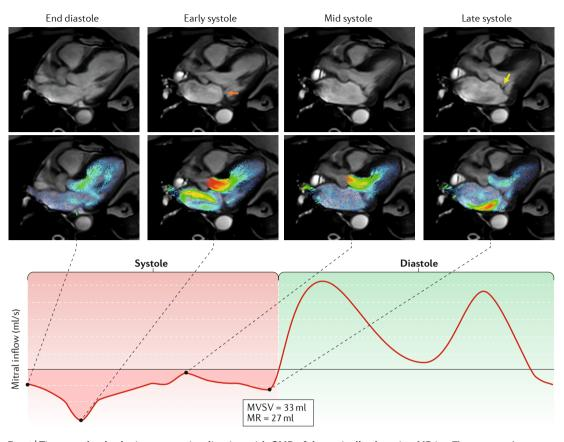

Fig. 4 | **Time-resolved velocity vector visualization with CMR of dynamically changing MR jet.** The top row shows cardiovascular magnetic resonance imaging (CMR) of three-chamber cines acquired during four phases of the cardiac cycle: end diastole, early systole, mid systole and late systole. The second row of images shows velocity vectors in the left atrium and the left ventricle superimposed on the three-chamber cines. These images allow the visualization of the A2–P2 scallops, demonstrating early systolic prolapse of the P2 scallop (orange arrow) resulting in a mitral regurgitation (MR) jet directed towards the medial interatrial septum, which settles in mid systole. A late-systolic, posteriorly directed MR jet (yellow arrow) can be appreciated as a result of A2 prolapse. The MR volume is quantified in the lower panel. This example highlights how cine CMR and augmented streamline visualization of the 4D-flow CMR can help to make a more dynamic pathophysiological diagnosis of the cause of MR. MVSV, mitral valve stroke volume.

state, free-precession images and the aortic (systolic) forward volume obtained by phase-contrast images (AoPC); the standard approach.

- 2. The difference between the LVSV and the RV stroke volume (RVSV) calculated using planimetry of cine steady state, free-precession images; this approach assumes no other valve regurgitation or haemodynamically significant shunt.
- 3. The difference between the mitral inflow stroke volume and the AoPC.
- 4. Direct quantification of MR flow by 4D-flow CMR, with retrospective mitral valve tracking.

Among these methods, the first is the most widely used and has the most prognostic data available<sup>12,13</sup>. This method allows the quantification of the regurgitant volume without considering regurgitant jet morphology. This approach is particularly helpful in patients with multiple or eccentric jets, or variable jets through systole. In addition, this approach is independent of the effects of aortic, tricuspid and pulmonary regurgitation. However, this method requires a combination of two acquisitions and is, therefore, subject to potential interscan variability.

If any issues exist with the acquired AoPC to quantify MR by the LVSV - AoPC method, an alternative approach is to use the pulmonary artery flow (PaPC), as long as no intracardiac shunts exist (LVSV - PaPC). Moreover, the PaPC approach might be advantageous in certain circumstances because the pulmonary valve is less often diseased and therefore less susceptible to creating errors from turbulent flow. In patients with a restrictive ventricular septal defect and a unidirectional left-to-right shunt, the LVSV - PaPC method can be used to quantify MR. In patients with a bidirectional flow ventricular septal defect, this method is not applicable, and direct measurement of the MR jet should be considered. In patients with an atrial septal defect, the standard method (LVSV - AoPC) is still appropriate for quantification of MR and also allows the shunt to be assessed using the ratio of the pulmonary and aortic flows (PaPC:AoPC).

The difference in LVSV and RVSV can also be used to quantify MR<sup>31</sup>. However, given the relatively lower precision with which RVSV is quantified compared with LVSV, substantial bias in MR volume can be introduced between two operators, resulting in reduced reliability<sup>35</sup>. In addition, this method is not valid for patients

Quantification method	Standard	Cine	2D phase-contrast
Quantification method Calculation and sample images	Standard LVSV – AoPC	Cine LVSV – RVSV	2D phase-contrast MVPC – AoPC
	$\frac{V + U}{V + U}$	LVEV LVESV LVEV – LVESV RVEV – RVESV	MVPC AoPC
Туре	Indirect	Indirect	Indirect
Outcome data	++	-	-
Strengths	<ul> <li>Simple</li> <li>No major postprocessing</li> <li>Can be used for MR with multiple jets or eccentric jets</li> </ul>	<ul> <li>Simple</li> <li>No need for two acquisitions</li> <li>Can be used for MR with multiple jets or eccentric jets</li> </ul>	<ul> <li>Single type of acquisition</li> <li>Quick postprocessing</li> </ul>
Limitations	<ul> <li>Prone to errors owing to two different types of acquisition</li> <li>Cause of inconsistency is mainly variation in the segmentation of the basal left ventricular cine slices</li> </ul>	<ul> <li>RVSV has high segmentation variability</li> <li>Poor precision</li> <li>Cannot be used in aortic, tricuspid or pulmonary incoherencies</li> </ul>	<ul> <li>Substantial through-plane motion of the mitral valve can overestimate mitral forward flow</li> </ul>
Pathologies in which MR can be quantified	<ul> <li>All except for ventricular septal defects</li> </ul>	• Solitary MR	<ul> <li>Atrial septal defect</li> <li>Aortic regurgitation (MVPC – AoPC<sub>FF+BF</sub>)</li> <li>Tricuspid regurgitation</li> </ul>

## Quantification method

Calculation and sample images

Туре

Outcome data

Strengths

Limitations

Pathologies in which

MR can be quantified

## 4D flow

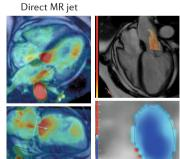

Retrospective valve (diastole) and MR jet tracking (systole) method

Direct quantification

valvular regurgitations

• Can be performed in multiple

Challenging to perform for MR with multiple jets

pathologies involving shunts and

Direct

• All

3D MR jet streamline visualization and quantification

## Alternative to standard

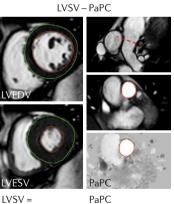

PaPC LVEDV - LVESV

Indirect

- Similar strengths to those of the standard method and less susceptible to errors from turbulent flow
- Similar limitations to those of the standard method and limited to patients with no major intracardiac shunt
- Restrictive ventricular septal defect and a unidirectional left-to-right shunt

## Fig. 5 | Main methods of MR quantification by cardiovascular magnetic resonance imaging.

Prognostic and diagnostic outcome data are most available for the standard method of quantifying mitral regurgitation (MR) volume (MR<sub>vol</sub>), which is left ventricular stroke volume (LVSV) minus aortic phase-contrast forward volume (AoPC). Other methods have particular advantages or disadvantages. In routine clinical practice, crosschecking between methods is recommended. FF+BF, forward flow plus backward flow; LVEDV, left ventricular end-diastolic volume; LVESV, left ventricular end-systolic volume; MVPC, mitral valve phase-contrast stroke volume; PaPC, pulmonary artery phase-contrast stroke volume; RVEDV, right ventricular end-diastolic volume; RVESV, right ventricular end-systolic volume; RVSV, right ventricular stroke volume.

with multiple valve lesions or shunt flow as a result of ventricular septal defects.

The third method is, in theory, valid for patients with multiple valve lesions or shunt flow but, in practice, this method often has substantial errors. 2D phase-contrast CMR requires static imaging planes that cannot adapt to through-plane valve motion or the changing location of the mitral valve and the changing direction of inflow or regurgitant jets<sup>36,37</sup>. This method is also susceptible to measuring entrained blood already in the left atrium as part of the regurgitant jet if the imaging slice is too far from the orifice or the region of interest is too large. Furthermore, this method requires two acquisitions, which can be subject to variability.

The 4D-flow CMR, retrospective valve-tracking method (FIG. 6) produces a direct quantification of MR by quantifying flow directly at the valve and is valid in the presence of multiple valve lesions or shunt flow<sup>38</sup>. This approach overcomes the limitations of the third method described above, but acquisition times and postprocessing can be challenging<sup>27</sup>. In retrospective valve tracking, a dynamic reformatted 2D phase-contrast plane is reconstructed by tracking the mitral annulus over the whole cardiac cycle<sup>28,32,38</sup>. MR jets are quantified by defining a systolic reformatted plane perpendicular to the single jet or individually for multiple jets. Alternatively, if the MR jet is too complex, a reconstructed aortic plane using the retrospective valve-tracking method can be used to

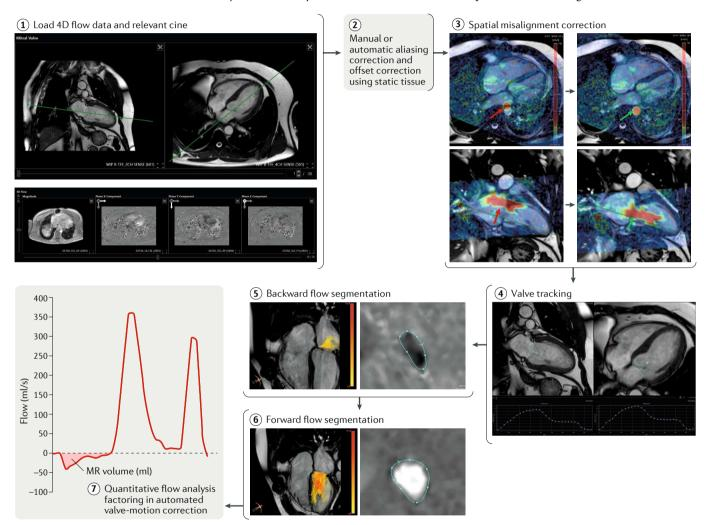

Fig. 6 | **4D-flow cardiovascular magnetic resonance imaging analysis.** Step 1: load the two-chamber and four-chamber cardiovascular magnetic resonance imaging cines (upper panel) and 4D phase-contrast flow and 3D phase-contrast data (lower panel). Step 2: depending on the software tool, perform manual or automated aliasing and velocity offset corrections with the use of the static background tissue. Step 3: an attempt to check for spatial misalignment between the cines and the 4D-flow data should be made because the presence of any major misalignment between them will introduce errors in the quantification of valvular flow. The red arrows indicate the spatial misalignment of both the descending aortic flow (in systole) and the mitral inflow (in diastole). The green arrows indicate how this misalignment has been corrected. Step 4: on both the two-chamber and the four-chamber cines, place two landmark points to mark the valve plane. This marking should be done for the complete cardiac cycle. Software solutions (for example, CAAS software, PIE Medical Imaging, Netherlands) can now automatically track the valve over the complete cardiac cycle. After ensuring the valve is properly tracked, generate a phase-contrast, valvular reformatted plane. Steps 5–6: on the valvular reformatted plane, segment the mitral regurgitant backward flow during left ventricular systole and the forward flow during diastole. The regurgitant plane should be perpendicular to the regurgitant jet. If multiple jets exist, one should make an attempt to evaluate each of them to quantify the total mitral regurgitation (MR). Step 7: quantify valvular forward and backward flow after accounting for the through-plane motion of the valve plane. Similar steps can be used to quantify aortic, tricuspid and pulmonary valvular flows with the use of the 4D-flow data set.

## Box 2 | CMR report for MR assessment

## Include information on the indication for cardiovascular magnetic resonance imaging (CMR)

### CMR protocol used for mitral regurgitation (MR) assessment:

- Noncontrast MR assessment
- Contrast MR assessment
- Heart rate and blood pressure

## Standard CMR report, including details on:

- Left ventricular and right ventricular regional and global function
- Presence of scarring or infarction on late gadolinium enhancement imaging, with
- description of myocardial viability and left atrial (LA) and right atrial size
- Any other pathology identified should be described

### Mitral valve qualitative assessment

- A detailed description of mitral valve characteristics, including:
- Leaflets: thickened (base, mid or tips), calcification, restricted motion, tethered, bowing, prolapse or flail
- Annulus: annular calcification, fibrosis on late gadolinium enhancement imaging, mitral annular disjunction >1 mm
- Chordae: thickened, short, restrictive, rupture or tear
- A description of MR jet characteristics:
- Central or eccentric MR jet
- Single or multiple MR jets
- Early, mid, late or pan systolic
- MR jet expansion in the left atrium

## Quantitative analysis of complete CMR study

• Dimensions, mass (corrected for body surface area) and function

- Left ventricle: end-diastolic volume, end-systolic volume, stroke volume, ejection fraction and mass
- Right ventricle: end-diastolic volume, end-systolic volume, stroke volume and ejection fraction
- MR (method used to quantify)
- MR volume (ml)
- Regurgitation fraction (%)
- LA size
- LA volume (ml)
- LA annulus diameter (cm)

## **Final report conclusions**

- Morphological diagnosis of the aetiology of MR (primary or secondary) and/or Carpentier's functional class of MR
- Degree of MR
- Degree of LA dilatation
- Left ventricular function and degree of dilatation
- Presence, location and degree of myocardial scar or replacement fibrosis

quantify AoPC. This measurement can then be used to quantify MR volume or fraction using the standard LVSV – AoPC method.

Finally, in routine practice, cross-checking MR quantification between methods is useful to reduce uncertainty. Particularly in isolated MR, LVSV – AoPC can easily be cross-checked with LVSV – RVSV or even LVSV – PaPC.

## Volumetric cine analysis

*LV and RV volume assessment.* LV and RV volume quantification is performed according to standard methods<sup>33</sup>. The use of analysis software that allows demarcation of the base of the ventricles on the long-axis images is recommended. LV end-diastolic volume and LVSV are used for the standard method of MR volume calculation (see below) as well as for determining the degree of LV dilatation in response to MR.

*LA assessment.* LA volumes should be assessed using the biplane area–length method<sup>39–41</sup>. On the basis of the cine long-axis four-chamber and two-chamber views, the contours of the endocardial borders are delineated at end systole (LA diastole). The LA appendage should be included in the atrial volume, but the pulmonary veins should be excluded. 3D volume methods on the basis of short-axis stacks can be performed and are more accurate than the 2D biplane method, but both the acquisition and postprocessing are much more time consuming.

## CMR reporting of MR assessment

A CMR report for MR assessment should include the standard reporting details described in the CMR standards (BOX 2). The report should include a detailed description of morphological and/or functional characteristics of the mitral leaflets, annulus and chordae tendineae. In addition, a description of MR jet characteristics (such as central or eccentric; single or multiple; early, mid, late or pan systolic) and expansion in the left atrium should be included. The CMR report should mention the method of MR quantification. If any nonstandard method is chosen, a clear reason why it was adopted should be detailed in the report. In the report conclusion, adding the morphological and functional correlates to the aetiology of the MR, including primary or secondary MR and Carpentier's functional class of MR, is helpful.

## Reference values to grade MR

Owing to the lack of a true gold standard, which method quantifies MR severity with the highest degree of accuracy and reliability is unknown. Nonetheless, prognostic studies that demonstrate the superiority of CMR quantification of MR can guide clinical decision-making. Echocardiographic quantification of MR generally shows a bias towards much higher regurgitant volumes than those measured by CMR, so the thresholds that define severity might need to differ according to the imaging technique used. TABLE 3 details the methods and CMR grading used in the three most relevant publications so far. If other methods are used to quantify MR volume or regurgitation fraction, such as 4D-flow CMR, similar thresholds could be used. However, future large studies are needed to compare different MR quantification methods directly with outcomes to clarify the applicability of the thresholds for different methods.

## CMR in clinical pathways

In routine clinical pathways, if MR is suspected on the basis of clinical signs and symptoms, TTE assessment of MR can determine its aetiology, assess its severity and measure the haemodynamic consequences on the left ventricle. In patients in whom the degree of MR is uncertain, especially between moderate and severe MR, further tests are considered. TOE has been the secondline imaging test not only for clarification of the aetiology but also for assessing the degree of MR. TOE has

CONSENSUS	STATEMENT
-----------	-----------

Table 3   Recommended grading of MR by CMR assessment				
Type of MR	Grading of severity			
	Mild	Moderate	Severe	Very severe
Primary	$MR_{RF}{<}20\%^{a}$	$MR_{RF} = 20 - 39\%^{a}$	MR <sub>RF</sub> 40–50%; MR <sub>vol</sub> >55–60 ml	$MR_{RF}$ >50%
Secondary	MR <sub>vol</sub> <30 ml	$MR_{vol} = 30-60  ml$	$MR_{vol} \ge 60 ml$	-

From REFS<sup>12,13,19</sup>. CMR, cardiovascular magnetic resonance imaging; MR, mitral regurgitation;  $MR_{\rm RF}$ , mitral regurgitation fraction;  $MR_{\rm volt}$  mitral regurgitation volume. \*Not study-based; mainly expert opinion.

higher spatial and temporal resolution than either TTE or CMR. However, TOE remains a semi-noninvasive test and relies on successful oesophageal intubation. Although TOE is widely available and is less expensive than CMR, risks are associated with a TOE examination<sup>42</sup>. Overall, with the advent of CMR methods for MR assessment, the real value of TOE will be in providing high-resolution 2D and 3D dynamic imaging of the mitral apparatus, mitral valve and scallops to inform and plan surgical intervention, in guiding mitral valve percutaneous interventional procedures and, finally, for intraoperative checks before and after mitral valve intervention. Importantly, MR volume quantified by 3D TOE has a high level of agreement with that obtained by standard CMR methods<sup>43</sup>.

In patients in whom further assessment of MR severity is needed, we recommend CMR as a second-line noninvasive test. CMR is also recommended in asymptomatic patients with severe MR for further clarification of LV and LA volumes. If a clinical decision is made to 'wait and watch', the focused CMR study proposed in this Consensus Statement can be used to perform longitudinal volumetric and flow assessment to investigate any progression of the MR and associated volume overload on the left ventricle. CMR is not currently recommended for further investigation of vegetation in patients with suspected infective endocarditis-associated MR. This lack of recommendation is mainly because the current spatial resolution of CMR is not high enough, and CMR generates averaged time-resolved images over several cardiac cycles rather than live images. During multidisciplinary meetings involving imaging cardiologist-radiologists, nonimaging cardiologists and surgeons, we recommend actively discussing all imaging options, including

CMR-derived MR metrics, to encourage wider familiarity with CMR methods. In summary, TTE, TOE and CMR are likely to provide complementary information to guide treatment and surveillance in patients with MR.

## **Future directions**

The evidence that CMR can be used to quantify MR accurately and to predict outcomes<sup>12,13</sup> makes CMR quantification of MR an attractive tool for future use in randomized controlled trials. The benefit of mitral valve intervention on the basis of the severity of MR (by any modality) has never been studied in a randomized controlled trial, even though mitral valve repair is considered acceptable for asymptomatic patients with a repairable mitral valve according to both European and US guidelines<sup>3,5</sup>.

Future clinical studies are also needed to address whether theoretically more accurate methods of directly quantifying MR, such as retrospective valve tracking using 4D-flow CMR data, are superior to the currently established methods. A need also exists for widespread adoption of robust background flow offset correction methods to provide MR practitioners with confidence in flow quantification. The inaccuracy of quantification in some patients and on some systems is a major barrier to the use of CMR both in MR and in valve disease more generally. Good CMR thresholds for defining the severity of MR are also required, ideally on the basis of outcome data. Existing quantitative thresholds borrowed from echocardiographic data are unsuitable, with wide variation between echocardiography and CMR<sup>12,13</sup>.

## Conclusions

The assessment of MR by CMR has great utility. CMR is a robust clinical imaging test for the comprehensive assessment of mitral valve morphology and the quantification of MR, with high levels of accuracy. Evidence suggests that CMR can be used to guide and inform clinical outcomes and prognosis in patients with MR. Emerging methods, including 4D-flow CMR, show great promise to improve the precision and accuracy of MR quantification. However, further studies to investigate the clinical benefit of 4D-flow CMR are warranted.

Published online: 09 December 2019

- lung, B. et al. A prospective survey of patients with valvular heart disease in Europe: the Euro Heart Survey on Valvular Heart Disease. *Eur. Heart J.* 24, 1231–1243 (2003).
- Nkomo, V. T. et al. Burden of valvular heart diseases: a population-based study. *Lancet* 368, 1005–1011 (2006).
- Baumgartner, H. et al. 2017 ESC/EACTS guidelines for the management of valvular heart disease. *Eur. Heart J.* 38, 2739–2791 (2017).
- Uretsky, S., Argulian, E., Narula, J. & Wolff, S. D. Use of cardiac magnetic resonance imaging in assessing mitral regurgitation. *J. Am. Coll. Cardiol.* 71, 547–563 (2018).
- Doherty, J. U. et al. ACC/AATS/AHA/ASE/ASNC/HRS/ SCAI/SCCT/SCMR/STS 2017 appropriate use criteria for multimodality imaging in valvular heart disease. *J. Nucl. Cardiol.* 24, 2043–2063 (2017).
- Stork, A. et al. Assessment of functional anatomy of the mitral valve in patients with mitral regurgitation with cine magnetic resonance imaging: comparison with transesophageal echocardiography and surgical results. *Eur. Radiol.* 17, 3189–3198 (2007).

- Suinesiaputra, A. et al. Quantification of LV function and mass by cardiovascular magnetic resonance: multi-center variability and consensus contours. J. Cardiovasc. Magn. Reson. 17, 63 (2015).
- Han, Y. et al. Cardiovascular magnetic resonance characterization of mitral valve prolapse. *JACC Cardiovasc. Imaging* 1, 294–303 (2008).
- Perazzolo Marra, M. et al. Morphofunctional abnormalities of mitral annulus and arrhythmic mitral valve prolapse. *Circ. Cardiovasc. Imaging* 9 e005030 (2016).
- Sturla, F. et al. Dynamic and quantitative evaluation of degenerative mitral valve disease: a dedicated framework based on cardiac magnetic resonance imaging. J. Thorac. Dis. 9, S225–S238 (2017).
- Ivanov, A. et al. Importance of papillary muscle infarction detected by cardiac magnetic resonance imaging in predicting cardiovascular events. *Int. J. Cardiol.* 220, 558–563 (2016).
- Myerson, S. G. et al. Determination of clinical outcome in mitral regurgitation with cardiovascular magnetic resonance quantification. *Circulation* 133, 2287–2296 (2016).

- Penicka, M. et al. Prognostic implications of magnetic resonance-derived quantification in asymptomatic patients with organic mitral regurgitation. *Circulation* 137, 1349–1360 (2018).
- Van De Heyning, C. M. et al. Late gadolinium enhancement CMR in primary mitral regurgitation. *Eur. J. Clin. Invest.* 44, 840–847 (2014).
- Kitkungvan, D. et al. Myocardial fibrosis in patients with primary mitral regurgitation with and without prolapse. J. Am. Coll. Cardiol. 72, 823–834 (2018).
- Edwards, N. C. et al. Quantification of left ventricular interstitial fibrosis in asymptomatic chronic primary degenerative mitral regurgitation. *Circ. Cardiovasc. Imaging* 7, 946–953 (2014).
- Bharati, S. et al. The conduction system in mitral valve prolapse syndrome with sudden death. *Am. Heart J.* 101, 667–670 (1981).
- Dejgaard, L. A. et al. The mitral annulus disjunction arrhythmic syndrome. J. Am. Coll. Cardiol. 72, 1600–1609 (2018).
- 19. Uretsky, S. et al. Discordance between echocardiography and MRI in the assessment of

mitral regurgitation severity. J. Am. Coll. Cardiol. 65, 1078–1088 (2015).

- Flynn, M. et al. Regional wall motion abnormalities and scarring in severe functional ischemic mitral regurgitation: a pilot cardiovascular magnetic resonance imaging study. J. Thorac. Cardiovasc. Surg. 137, 1063–1070.e2 (2009).
- Kwon, D. H. et al. Predictors and prognostic impact of progressive ischemic mitral regurgitation in patients with advanced ischemic cardiomyopathy: a multimodality study. *Circ. Cardiovasc. Imaging* 9, e004577 (2016).
- Kramer, C. M., Barkhausen, J., Flamm, S. D., Kim, R. J. & Nagel, E. Standardized cardiovascular magnetic resonance (CMR) protocols 2013 update. *J. Cardiovasc. Magn. Reson.* **15**, 91 (2013).
   Chan, K. M. J. et al. Towards comprehensive
- Chan, K. M. J. et al. Towards comprehensive assessment of mitral regurgitation using cardiovascular magnetic resonance. *J. Cardiovasc. Magn. Reson.* **10**, 61 (2008).
- Kilner, P. J., Gatehouse, P. D. & Firmin, D. N. Flow measurement by magnetic resonance: a unique asset worth optimising. *J. Cardiovasc. Magn. Reson.* 9, 723–728 (2007).
- Gatehouse, P. D. et al. Flow measurement by cardiovascular magnetic resonance: a multi-centre multi-vendor study of background phase offset errors that can compromise the accuracy of derived regurgitant or shunt flow measurements. J. Cardiovasc. Maan. Reson. 12. 5 (2010).
- J. Cardiovasc. Magn. Reson. 12, 5 (2010).
   Lankhaar, J.-W. et al. Correction of phase offset errors in main pulmonary artery flow quantification. J. Magn. Reson. Imaging 22, 73–79 (2005).
- Dyverfeldt, P. et al. 4D flow cardiovascular magnetic resonance consensus statement. J. Cardiovasc. Magn. Reson. 17, 72 (2015).
- Roes, S. D. et al. Flow assessment through four heart valves simultaneously using 3-dimensional 3-directional velocity-encoded magnetic resonance imaging with retrospective valve tracking in healthy volunteers and patients with valvular regurgitation. *Invest. Radiol.* 44, 669–675 (2009).
- Fidock, B. et al. A systematic review of 4D-flow MRI derived mitral regurgitation quantification methods. *Front. Cardiovasc. Med.* 6, 103 (2019).
- Feneis, J. F. et al. 4D flow MRI quantification of mitral and tricuspid regurgitation: reproducibility and consistency relative to conventional MRI. *J. Magn. Reson. Imaging* 48, 1147–1158 (2018).
- Sukpraphrute, B., Chirakarnjanakorn, S., Karaketklang, K., Yindeengam, A. & Krittayaphong, R. Quantitative measurement of mitral regurgitation: comparison between echocardiography and cardiac magnetic resonance imaging. *J. Med. Assoc. Thai.* 95, S133–S138 (2012).
- Garg, P. et al. Comparison of fast acquisition strategies in whole-heart four-dimensional flow cardiac MR: two-center, 1.5 Tesla, phantom and in vivo validation study. *J. Magn. Reson. Imaging* 47, 272–281 (2017).
- 33. Schulz-Menger, J. et al. Standardized image interpretation and post processing in cardiovascular magnetic resonance: Society for Cardiovascular Magnetic Resonance (SCMR) Board of Trustees Task Force on standardized post processing. J. Cardiovasc. Magn. Reson. 15, 35 (2013).
- Buchner, S. et al. Cardiovascular magnetic resonance for direct assessment of anatomic regurgitant orifice in mitral regurgitation. *Circ. Cardiovasc. Imaging* 1, 148–155 (2008).
- Kon, M. W. S., Myerson, S. G., Moat, N. E. & Pennell, D. J. Quantification of regurgitant fraction in mitral regurgitation by cardiovascular magnetic resonance: comparison of techniques. *J. Heart Valve Dis.* **13**, 600–607 (2004).
- Calkoen, E. E. et al. Characterization and improved quantification of left ventricular inflow using streamline visualization with 4DFlow MRI in healthy controls and patients after atrioventricular septal defect correction. J. Magn. Reson. Imaging 41, 1512–1520 (2015).
- Calkoen, E. E. et al. Characterization and quantification of dynamic eccentric regurgitation of the left atrioventricular valve after atrioventricular septal defect correction with 4D Flow cardiovascular magnetic resonance and retrospective valve tracking. *J. Cardiovasc. Magn. Reson.* **17**, 18 (2015).
- Westenberg, J. J. M. et al. Mitral value and tricuspid value blood flow: accurate quantification with 3D velocity-encoded MR imaging with retrospective value tracking. *Radiology* 249, 792–800 (2008).

- Hudsmith, L. E., Petersen, S. E., Francis, J. M., Robson, M. D. & Neubauer, S. Normal human left and right ventricular and left atrial dimensions using steady state free precession magnetic resonance imaging. *J. Cardiovasc. Magn. Reson.* 7, 775–782 (2005).
- Petersen, S. E. et al. Reference ranges for cardiac structure and function using cardiovascular magnetic resonance (CMR) in Caucasians from the UK Biobank population cohort. *J. Cardiovasc. Magn. Reson.* 19, 18 (2017).
- Pene, J. et al. Normal values of myocardial deformation assessed by cardiovascular magnetic resonance feature tracking in a healthy Chinese population: a multicenter study. Front. Physiol. 9, 1181 (2018).
- Mathur, S. K. & Singh, P. Transoesophageal echocardiography related complications. *Indian J. Anaesth.* 53, 567–574 (2009).
- Shanks, M. et al. Quantitative assessment of mitral regurgitation: comparison between three-dimensional transesophageal echocardiography and magnetic resonance imaging. *Circ. Cardiovasc. Imaging* 3, 694–700 (2010).
- Heo, R. et al. Clinical implications of threedimensional real-time color Doppler transthoracic echocardiography in quantifying mitral regurgitation: a comparison with conventional two-dimensional methods. J. Am. Soc. Echocardiogr. **30**, 393–403.e7 (2017).
- Harris, A. W. et al. Cardiac magnetic resonance imaging versus transthoracic echocardiography for prediction of outcomes in chronic aortic or mitral regurgitation. *Am. J. Cardiol.* **119**, 1074–1081 (2017).
- Sachdev, V. et al. Are echocardiography and CMR really discordant in mitral regurgitation? JACC Cardiovasc. Imaging 10, 823–824 (2017).
- Aplin, M. et al. Cardiac remodelling and function with primary mitral valve insufficiency studied by magnetic resonance imaging. *Eur. Heart J. Cardiovasc. Imaging* 17, 863–870 (2016).
- Lopez-Mattei, J. C. et al. Comparative assessment of mitral regurgitation severity by transthoracic echocardiography and cardiac magnetic resonance using an integrative and quantitative approach. *Am. J. Cardiol.* **117**, 264–270 (2016).
- Brugger, N. et al. Comparison of three-dimensional proximal isovelocity surface area to cardiac magnetic resonance imaging for quantifying mitral regurgitation. *Am. J. Cardiol.* **115**, 1130–1136 (2015).
- Choi, J. et al. Differential effect of 3-dimensional color Doppler echocardiography for the quantification of mitral regurgitation according to the severity and characteristics. *Circ. Cardiovasc. Imaging* 7, 535–544 (2014).
- Van De Heyning, C. M. et al. Assessment of left ventricular volumes and primary mitral regurgitation severity by 2D echocardiography and cardiovascular magnetic resonance. *Cardiovasc. Ultrasound* 11, 46 (2013).
- 52. Thavendiranathan, P. et al. Quantification of chronic functional mitral regurgitation by automated 3-dimensional peak and integrated proximal isovelocity surface area and stroke volume techniques using real-time 3-dimensional volume color Doppler echocardiography: in vitro and clinical validation. *Circ. Cardiovasc. Imaging* 6, 125–133 (2013).
- 53. Son, J.-W. et al. Automated quantification of mitral regurgitation by three dimensional real time full volume color Doppler transthoracic echocardiography: a validation with cardiac magnetic resonance imaging and comparison with two dimensional quantitative methods. *J. Cardiovasc. Ultrasound* 21, 81 (2013).
- Reddy, S. T. et al. Evaluation of cardiac valvular regurgitant lesions by cardiac MRI sequences: comparison of a four-valve semi-quantitative versus quantitative approach. J. Heart Valve Dis. 22, 491–499 (2013).
- Cawley, P. J. et al. Prospective comparison of valve regurgitation quantitation by cardiac magnetic resonance imaging and transthoracic echocardiography. *Circ. Cardiovasc. Imaging* 6, 48–57 (2013).
- Hamada, S. et al. Comparison of accuracy of mitral valve regurgitation volume determined by threedimensional transesophageal echocardiography versus cardiac magnetic resonance imaging. *Am. J. Cardiol.* **110**, 1015–1020 (2012).
- 57. Skaug, T. R. et al. Quantification of mitral regurgitation using high pulse repetition frequency three-

dimensional color Doppler. J. Am. Soc. Echocardiogr. 23, 1–8 (2010).

- Myerson, S. G., Francis, J. M. & Neubauer, S. Direct and indirect quantification of mitral regurgitation with cardiovascular magnetic resonance, and the effect of heart rate variability. *MAGMA* 23, 243–249 (2010).
- Hellgren, L. et al. Severe mitral regurgitation relations between magnetic resonance imaging, echocardiography and natriuretic peptides. *Scand. Cardioyasc. J.* 42, 48–55 (2008).
- Scand. Cardiovasc. J. 42, 48–55 (2008).
   Gabriel, R. S. et al. Mapping of mitral regurgitant defects by cardiovascular magnetic resonance in moderate or severe mitral regurgitation secondary to mitral valve prolapse. J. Cardiovasc. Magn. Reson. 10, 16 (2008).
- Gelfand, E. V. et al. Severity of mitral and aortic regurgitation as assessed by cardiovascular magnetic resonance: optimizing correlation with Doppler echocardiography. *J. Cardiovasc. Magn. Reson.* 8, 503–507 (2006).
   Kizilbash, A. M. et al. Comparison of guantitative
- Kizilbash, A. M. et al. Comparison of quantitative Doppler with magnetic resonance imaging for assessment of the severity of mitral regurgitation. *Am. J. Cardiol.* 81, 792–795 (1998).
- Hundley, W. G. et al. Magnetic resonance imaging assessment of the severity of mitral regurgitation. Comparison with invasive techniques. *Circulation* 92, 1151–1158 (1995).
- Polte, C. L., Gao, S. A., Johnsson, Å. A., Lagerstrand, K. M. & Bech-Hanssen, O. Characterization of chronic aortic and mitral regurgitation undergoing valve surgery using cardiovascular magnetic resonance. *Am. J. Cardiol.* **119**, 2061–2068 (2017).
- Buck, T. et al. Effect of dynamic flow rate and orifice area on mitral regurgitant stroke volume quantification using the proximal isovelocity surface area method. J. Am. Coll. Cardiol. 52, 767–778 (2008).
- Fujita, N. et al. Quantification of mitral regurgitation by velocity-encoded cine nuclear magnetic resonance imaging. *J. Am. Coll. Cardiol.* 23, 951–958 (1994).
- Kamphuis, V. P. et al. Automated cardiac valve tracking for flow quantification with four-dimensional flow MRI. *Radiology* **290**, 70–78 (2019).
- Marsan, N. A. et al. Quantification of functional mitral regurgitation by real-time 3D echocardiography: comparison with 3D velocity-encoded cardiac magnetic resonance. *JACC Cardiovasc. Imaging* 2, 1245–1252 (2009).
- Uretsky, S. et al. Quantification of left ventricular remodeling in response to isolated aortic or mitral regurgitation. *J. Cardiovasc. Magn. Reson.* 12, 32 (2010).
- Heitner, J. et al. Clinical application of cine-MRI in the visual assessment of mitral regurgitation compared to echocardiography and cardiac catheterization. *PLOS ONE* 7, e40491 (2012).
   Ozdogan, O. et al. Evaluation of the severity of mitral
- Ozdogan, O. et al. Evaluation of the severity of mitral regurgitation by the use of signal void in magnetic resonance imaging. *Echocardiography* 26, 1127–1135 (2009).
- Aurigemma, G., Reichek, N., Schiebler, M. & Axel, L. Evaluation of mitral regurgitation by cine magnetic resonance imaging. *Am. J. Cardiol.* 66, 621–625 (1990).
- Pflugfelder, P. W. et al. Noninvasive evaluation of mitral regurgitation by analysis of left atrial signal loss in cine magnetic resonance. *Am. Heart J.* **117**, 1113–1119 (1989).

### Acknowledgements

C.B.-D. is partly supported by the National Institute for Health Research (NIHR) Biomedical Research Centre at University Hospitals Bristol National Health Service (NHS) Foundation Trust and the University of Bristol. The views expressed in this publication are those of the authors and not necessarily those of the NHS, the NIHR or the Department of Health and Social Care.

#### Author contributions

P.G. and S.G.M. conceived the need for the article. P.G., A.J.S., L.Z., C.-J.C., T.E. and J.W. drafted the initial version. M.D.H.,

C.B.-D., J.J.B. and S.G.M. provided expert critical input to the content. All the authors read and approved the manuscript.

#### **Competing interests**

The authors declare no competing interests.

#### Peer review information

Nature Reviews Cardiology thanks F. Maisano, M. Motwani and the other, anonymous, reviewer(s) for their contribution to the peer review of this work.

### Publisher's note

Springer Nature remains neutral with regard to jurisdictional claims in published maps and institutional affiliations.



Open Access This article is licensed under a • Creative Commons Attribution 4.0 International License, which permits use, sharing, adaptation, distribution and reproduction in any medium or format, as long as you give appropriate credit to the original author(s) and the source, provide a link to the Creative Commons licence, and indicate if changes were made. The images or other third party material in this article are included in the article's Creative Commons licence, unless indicated otherwise in a credit line to the material. If material is not included in the article's Creative Commons licence and your intended use is not permitted by statutory regulation or exceeds the permitted use, you will need to obtain permission directly from the copyright holder. To view a copy of this licence, visit http://creativecommons.org/licenses/by/4.0/.

© The Author(s) 2019