RESEARCH

Open Access



White matter capillaries in vascular and neurodegenerative dementias

Yoshiki Hase, Ren Ding, Gina Harrison, Emily Hawthorne, Amilia King, Sean Gettings, Charlotte Platten, William Stevenson, Lucinda J. L. Craggs and Raj N. Kalaria

Abstract

Previous studies suggest white matter (WM) integrity is vulnerable to chronic hypoperfusion during brain ageing. We assessed ~ 0.7 million capillary profiles in the frontal lobe WM across several dementias comprising Alzheimer's disease, dementia with Lewy bodies, Parkinson's disease with dementia, vascular dementia, mixed dementias, poststroke dementia as well as post-stroke no dementia and similar age ageing and young controls without significant brain pathology. Standard histopathological methods were used to determine microvascular pathology and capillary width and densities in 153 subjects using markers of the basement membrane (collagen IV; COL4) and endothelium (glucose transporter-1; GLUT-1). Variable microvascular pathology including coiled, tortuous, collapsed and degenerated capillaries as well as occasional microaneurysms was present in all dementias. As expected, WM microvascular densities were 20-49% lower than in the overlying cortex. This differential in density between WM and cortex was clearly demonstrated by COL4, which was highly correlated with GLUT-1 densities (Spearman's rho = 0.79, P = 0.000). WM COL4 immunopositive microvascular densities were decreased by ~ 18% across the neurodegenerative dementias. However, we found WM COL4 densities were increased by ~57% in post-stroke dementia versus ageing and young controls and other dementias. Using three different methods to measure capillary diameters, we found WM capillaries to be significantly wider by 19-45% compared to those in overlying neocortex apparent with both COL4 and GLUT-1. Remarkably, WM capillary widths were increased by ~ 20% across all dementias compared to ageing and young controls (P < 0.01). We also noted mean WM pathology scores incorporating myelin loss, arteriolosclerosis and perivascular spacing were correlated with COL4 immunopositive capillary widths (Pearson's r = 0.71, P = 0.032). Our key finding indicates that WM capillaries are wider compared to those in the overlying neocortex in controls but they dilate further during dementia pathogenesis. We suggest capillaries undergo restructuring in the deep WM in different dementias. This reflects compensatory changes to retain WM perfusion and integrity during hypoperfusive states in ageing-related dementias.

Keywords: Alzheimer's disease, Dementia, Dementia with Lewy bodies, Microvascular pathology, Mixed dementia, Parkinson's disease with dementia, Post-stroke dementia, Small vessel disease, Vascular dementia

Introduction

The cerebral white matter (WM) has become an important focus for investigation of mechanisms in brain ageing and dementia. Age is the single most important risk factor for WM damage, which relates to increased white matter hyperintensities (WMH) on T2- weighted magnetic resonance imaging (MRI) and associated with vascular disease, disability, cognitive impairment and death

* Correspondence: raj.kalaria@ncl.ac.uk

Neurovascular Research Group, Institute of Neuroscience, Newcastle University, Campus for Ageing and Vitality, Newcastle upon Tyne NE4 5PL, UK



[9, 15, 18]. Cerebral hypoperfusion in older age is implicated as a key pathophysiological element, which contributes to diffuse WM changes. Both cerebral small vessel disease and carotid artery disease are risk factors for cerebral WM damage [4, 9]. WM vascular pathology in brain ageing is observed with a frequency of 71% in non-demented versus 84% in demented subjects [27]. WM vascular changes are most prominent in vascular dementia [10]. However, all neurodegenerative dementias bear some degree of vascular pathology ranging from 61% in frontotemporal dementias to 82% in AD [35]. A significant portion of such pathology is attributed

© The Author(s). 2019 **Open Access** This article is distributed under the terms of the Creative Commons Attribution 4.0 International License (http://creativecommons.org/licenses/by/4.0/), which permits unrestricted use, distribution, and reproduction in any medium, provided you give appropriate credit to the original author(s) and the source, provide a link to the Creative Commons license, and indicate if changes were made. The Creative Commons Public Domain Dedication waiver (http://creativecommons.org/publicdomain/zero/1.0/) applies to the data made available in this article, unless otherwise stated. to small vessel disease in the WM [10]. Previous imaging and pathological studies indicated that the medullary arteries and WM of the frontal lobe are especially susceptible to haemodynamic derangement, leading to more severe WM damage, than for example in the temporal lobe, during ageing and vascular disease [13, 17]. Obstruction of lumen at the proximal ends of penetrating arteries or becoming coiled or tortuous enroute would reduce blood pressure and impact on perfusion of the WM [6]. Furthermore, age-related arteriosclerotic changes and segmental loss of vascular smooth muscle cells along lengths of both the medullary and perforating arteries disrupting flow in the distal arteries and affecting perfusion of the deep WM with the creation of an hypoxic environment [12, 26].

The microvascular network within the WM though less dense than in the neocortex is equally vulnerable. In ageing rats, primates and man endothelial cells of cortical cerebral microvessels shrink with thickening of the basal lamina [21, 24]. The endothelium is activated as indicated by increased expression of the intercellular adhesion molecule in relation to basement membrane collagen IV (COL4) [12]. The activation is often accompanied by proliferation of microglia, which release proteases and free radicals to promote damage to components of the extracellular matrix that contain high amounts of collagen [32]. The microvascular network undergoes severe distortions including tortuosity, coiling and kinking [6], which increase with age and coincides with leukoaraiosis. Consistent with low tissue oxygen tension, within the deep WM there is induction of hypoxia-inducible factors 1alpha and 2alpha as well as key hypoxia-regulated proteins such as matrix metalloproteinase-7 and neuroglobin [12]. These observations are consistent with elevated concentrations of the vasoconstrictor endothelin 1, reflecting abnormal regulation of WM perfusion [5]. However, it is not clear at what threshold point diffuse WM damage implied by the microvascular changes tips over to affect cognitive function.

In this study, we focused on microvessels of the frontal WM as a key component of the gliovascular unit facilitating tissue perfusion [16]. We concentrated on the frontal lobe because of its contiguity with the centrum semiovale region and relative vulnerability in cerebrovascular disease [20, 21]. We specifically assessed capillary changes in relation to WM damage across various neurocognitive disorders including Alzheimer's disease (AD), dementia with Lewy bodies (DLB), Parkinson's disease with dementia (PDD), Vascular dementia (VaD) as well as post-stroke dementia (PSD).

Materials and methods

Study design and subjects

The study comprised 153 subjects derived from longitudinal prospective dementia series and ageing controls (Table 1). Dementia was clinically diagnosed and pathologically confirmed by post-mortem examination as either AD, DLB, PDD, mixed DLB, PDD, AD and VaD (who met two or more neuropathological diagnostic criteria for DLB, PDD, AD and VaD) (Mixed 1), mixed AD-VaD (Mixed 2), VaD or PSD. In addition, we compared post-stroke no dementia (PSND) subjects as well as young and ageing controls. The young control subjects aged 55-68 and ageing control subjects aged 72-99 years were either participants in the previous prospective studies [1] or were recruited based on unrelated brain donations to the Newcastle Brain Tissue Resource (NBTR). They were selected to be included as controls if they had not been diagnosed with cognitive impairment or any neurological or psychiatric illness or did not show any signs of neurological disorders. The VaD, PSD and PSND subjects were from the Newcastle Cognitive Function After Stroke study [1]. Local research ethics committees of the Newcastle upon Tyne NHS Foundation Hospitals Trust granted ethical approvals. Permission for use of brains for post-mortem research was also granted by consent from the individuals themselves when they had been still alive or next-of-kin or family member. All the brain tissues were retained and obtained from the NBTR.

Brain tissues and neuropathological analysis

Neuropathological assessment was carried out as described previously [1, 14]. Briefly, haematoxylin and eosin (H&E) staining was used for assessment of structural integrity and infarcts, Nissl and Luxol Fast blue staining for cellular patterns and myelin loss, Bielschowsky's silver impregnation and amyloid- β for Consortium to Establish a Registry for Alzheimer's Disease (CERAD) rating of neuritic plaques, Gallays stain for neuritic pathology, and tau immunohistochemistry for Braak staging of neurofibrillary tangles [21, 22]. The clinical diagnoses of DLB and PDD were confirmed according to established criteria [28]. The clinical diagnosis of AD was confirmed on evidence of significant Alzheimer's-type pathology, namely a Braak stage V-VI score, a moderate-severe CERAD score [26] and an absence of significant vascular pathology. The clinical diagnosis of vascular dementia (VaD) was made when there were multiple or cystic infarcts, lacunae, border-zone infarcts, microinfarcts and small vessel disease, and pathologically confirmed as Braak stage \leq IV [21, 22]. Mixed AD and VaD case was classified when there was sufficient degree of pathology to reach Braak V-VI and significant vascular pathology [3]. We also included cases with Mixed dementia, who met two or more neuropathological diagnostic criteria for DLB, PDD, AD and VaD (Mixed 1) and AD-VaD (Mixed 2) (Table 1).

Table 1 Demographic details, clinical and pathological features in cases used for microvascular quantification

Variable	Young Controls	Ageing Controls	PSND	AD	DLB	PDD	Mixed 1	Mixed 2	VaD	PSD
Number of subjects	9	16	18	18	16	13	17	14	13	19
Age, years, mean (range)	61.1↓ (55–68)*	86.9 (72–99)	84.7 (79–91)	87.8 (76–96)	79.6 (69–96)	72.8 (64–81)	83.0 (72–93)	84.7 (72–94)	88.1 (75–98)	87.5 (80–98)
Gender, number (F/M)	5/4	12/4	9/9	9/9	7/9	5/8	13 / 4	8/6	6 / 7	13 / 6
Total CAMCOG score (/100), mean (range)	N/A	N/A	88.0↑ (83–93)*	44.0 (20–73)	53.8 (24–80)	61.1 (39–74)	51.0 (23–68)	50.5 (41–61)	62.0 (25–80)	61.5 (24–80)
Memory sub-score (/27), mean ± SEM	N/A	N/A	21.4±1.4 ↑ *	10.0 ± 0.9	14.9 ± 1.1	16.2 ± 1.1	13.5 ± 1.6	N/A	14.4 ± 1.4	15.0 ± 2.2
Executive sub-score (/28), mean ± SEM	N/A	N/A	16.6±1.2↑*	12.3 ± 0.6	12.1 ± 1.5	9.6 ± 0.9	11.2 ± 0.8	N/A	10.8 ± 1.2	11.1 ± 1.9
MMSE score (/30), mean (range)	N/A	N/A	27.3↑ (26–30)*	8.5 (0–16)	13.8 (6–20)	14.2 (3–20)	11.9 (2–19)	14.0 (12–16)	17.3↑ (8–24)¶	16.5 (12–20)
Braak Stage, mean (range)	0.25 (0–1)	1.9 (0–4)	2.6 (1–4)	5.6↑ (5–6)**	2.3 (0–4)	2.1 (0–4)	4.9↑ (2–6)**	5.2↑ (5–6)**	2.0 (0–4)	2.6 (1-4)
CERAD, mean (range)	0.0 (0–0)	0.5 (0–2)	1.7 (1–2)	2.9↑ (2–3)**	1.3 (0–3)	0.3 (0–2)	2.7↑ (0–3)**	2.9↑ (2–3)**	1.0 (0–2)	1.3 (1–3)
Vascular pathology score, mean (range) [#]	N/A	6.7↓ (0−10) ‡	13.5 (13–14)¶	10.8 (3–16)	9.6 (7–13)	9.8 (7–14)	10.6 (3–13)	11.0 (6–14)	13.2↑ (10–16)¶	13.3↑ (9–17)¶
WML score, mean (range)	N/A	0.5↓ (0−2) [§]	2.5↑ (2–3) ^ψ	1.7 (0–3)	1.7 (1–3)	1.8 (1–3)	1.6 (0–3)	2.8↑ (2−3) ^ψ	2.9↑ (2–3) ^ψ	2.4↑ (2–3) ^ψ
White matter/Vascular lesions, moderate - severe (%)	N/A	17.6↓**	100	72	75	92	88	95	100	100
Lewy body pathology, number (limbic/neocortical)	0/0	0/0	0/0	0/1	3 / 11	3 / 7	3 / 5	0/0	4/0	0/0
Neuronal loss in substantia nigra, number (none/mild/moderate/severe)	N/A	N/A	18/0/0/0	7/8/2/0	0/3/6/6	0/1/2/9	3/4/7/2	14/0/0/0	7 / 4 / 2 / 0	19/0/0/0

Mixed dementia 1: 7 = AD+DLB, 6 = AD+VaD,

3 = AD+DLB + VaD and 1 = PDD + DLB + VaD; Mixed dementia 2: all with AD and VaD pathology

Age, *P < 0.01 vs Ageing Controls and all dementia groups; Total CAMCOG score, CAMCOG executive and memory sub-score and MMSE score, *P < 0.01 vs all dementia groups;

Braak Stage, **P < 0.01 vs Young Controls, Ageing Controls, DLB, PDD and VaD; **P < 0.05 vs PSD and PSND; CERAD, **P < 0.01 vs Young Controls. Ageing Controls, DLB, PDD, VaD, PSD and PSND

*Vascular Pathology Score [10], ${}^{+}P < 0.01$ vs all dementia groups; ${}^{9}P < 0.01$ vs DLB and PDD; ${}^{5}P < 0.05$ vs Mixed 1; WML score, ${}^{5}P < 0.01$ vs all dementia groups; ${}^{\psi}P < 0.01$ vs AD, DLB, PDD and Mixed 1; White matter/Vascular lesions, moderate-severe (%) **P < 0.01 vs all dementia groups; Lewy body pathology, only the number of limbic/ neocortical cases are shown. Fourteen Ageing Controls, 15 AD, 6 Mixed 1, all Mixed 2, 9 VaD, all PSD and PSND cases had no Lewy body pathology. Two Ageing Controls, 1 AD, 1 DLB and 2 Mixed 1 showed Lewy body pathology in brain stem. Data were not available for 1 case in DLB and PDD groups due to limited autopsy; Neuronal loss in the substantia nigra, data was not available for 1 case in each group other than VaD, PSD and PSND due to limited autopsy Abbreviations: AD Alzheimer's disease, *CMMCOG* Cambridge Control Examination, *CERAD* Consortium to Establish a Registry for Alzheimer's Disease, *DLB* Dementia

Abdreviations: AD Alzheimer's disease, CAWCOB Cambridge Cognition Examination, CEAD Consortum to Establish a Registry for Alzheimer's Disease, Dizb Dennetina with Lewy Bodies, F female, M male, Mixed 1, Mixed dementia 1 with AD, DLB, PDD and VaD; Mixed 2, Mixed dementia a VaD MASE Mini Mental State Examination, PDD Parkinson's disease with dementia, PSD post-stroke dementia, PSND post-stroke no dementia, VaD Vascular dementia, WML white matter lesion

Vascular pathology scores were derived from the presence of vascular lesions/pathologies in four brain areas, including the frontal lobe at the level of the olfactory bulbs, temporal lobe at level of the anterior hippocampus, basal ganglia at level of mammillary body and middle segment of the hippocampus [10]. Lesions including arteriolosclerosis, cerebral amyloid angiopathy, perivascular haemosiderin leakage, perivascular space dilatation in the deep and juxtacortical WM, myelin loss, and cortical micro (< 0.5 cm) and large (> 0.5 cm) infarcts were recorded with increasing severity resulting in greater scores [10]. The relative presence of string and coiled vessels was assessed in a semi-quantitative manner. WM lesion (WML) scores were determined on scale of 0 to 3 signifying none, mild, moderate and severe. Previously, we had shown there was 95% agreement in scoring between two assessors [10]. WM/vascular lesion severity was graded from low to severe in quartiles essentially as described previously [17]. All the vascular measures are compatible with the recently established vascular cognitive impairment neuropathology consortium criteria [34]. Tissues from ageing control subjects had occasional ageing-related pathology and were classified as 'no pathological diagnosis' (Table 1). Except for neuropathological examination (RNK), all subsequent morphological analyses were always undertaken under operator-blinded conditions. Samples were identified with coded sequential numbers. In addition, at least two of both positive and negative controls were included to monitor the quality of staining.

Immunohistochemistry methods

Whole coronal sections at levels 6–8 [21, 31] containing the frontal lobe (Brodmann area 9) were immunohistochemically stained and analysed. Immunohistochemistry for collagen IV (COL4), a marker of basement

membrane in the vessels and glucose transporter-1 (GLUT-1) or CD34, markers of endothelial cells were performed to assess various microvascular structures (Figs. 1 and 2). Tissue sections underwent antigen retrieval by using 12 min heating in a microwave oven with citrate buffer, pH 6.0 before being quenched with 3% hydrogen peroxide in Tris-buffered saline (TBS). Sections were then blocked with serum which was derived from the species in which the secondary antibody was generated, for 30 min. After the blocking processes, sections were treated with the primary antibodies against COL4 (1:1000, Sigma) and GLUT-1 (1:200, Thermo Scientific) or CD34 (1:1,000, Dako), 4 °C overnight followed by incubation with an appropriate secondary antibody (biotinylated anti-IgG; 1:200, Vector Laboratories, USA) for 30 min at room temperature. Visualisation for standard colour immunohistochemistry was performed using the Vectastain ABC System (Vector Laboratories) for 30 min at room temperature. After the final wash phase, the immunocomplexes were detected with diaminobenzidine (DAB). Again, at least two of both positive and negative controls were included to monitor the quality of staining.

Assessment of microvascular density

COL4 and GLUT-1 stained frontal lobe (Brodmann area 9) brain sections were analysed to assess microvascular,

predominantly capillary, density. A total of ~7000 images of stained sections were collected prior to analysis. For each section, at least ten images from the entire depth of the cerebral cortex and the deep WM (removed from ventricular surfaces) were randomly captured using a bright field microscope (Leitz DIALUX 20, Leica) with a 10x objective lens coupled to an Infinity Capture2 camera running on Infinity Capture (Lumenera Corporation[®]) imaging software. Using image Pro Plus software (V.6.3, Media Cybernetics, Silver Spring, MD, USA), each image was traced and measured (pixels) to calculate percentage of COL4-stained or GLUT-1-stained area ((pixels/pixels)*100, %) as a proxy for microvascular density. We previously showed that estimation of microvascular density by stained pixels was correlated with manual count of microvessel length density (L_v) profiles in serial sections [7]. Furthermore, vascular densities assessed by COL4 and GLUT-1 staining in the WM and cerebral cortex determined for each case were strongly correlated with each other (Fig. 3).

Assessment of capillary width

Sections from the frontal (Brodmann 9) lobe were immunostained with COL4 and GLUT-1 (Brodmann area 9) and analysed to assess capillary widths. Capillaries were carefully identified by their width, suggesting

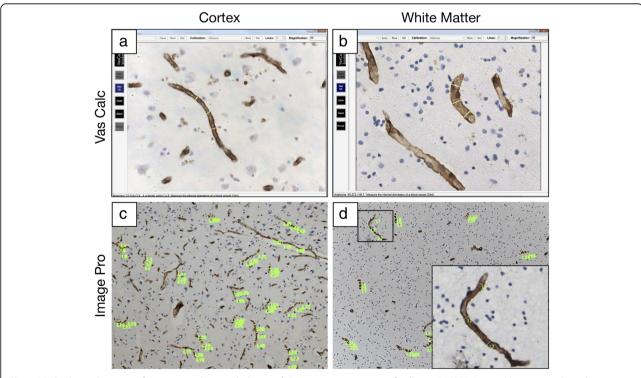

Fig. 1 Methods used to quantify microvascular morphology **a-d**, Representative images of collagen-IV (COL4) stained microvessels in the cortex (**a**, **c**) and WM (**b**, **d**). **a-b**, Screen shots of profiles of capillaries indicating how widths (diameters) were measured longitudinally using the VasCalc method using 40x objective lens. **c-d**, Images of capillaries with indications (in green markers) where widths along the vessel were measured using the Image-Pro Analyser method using 10x objective lens

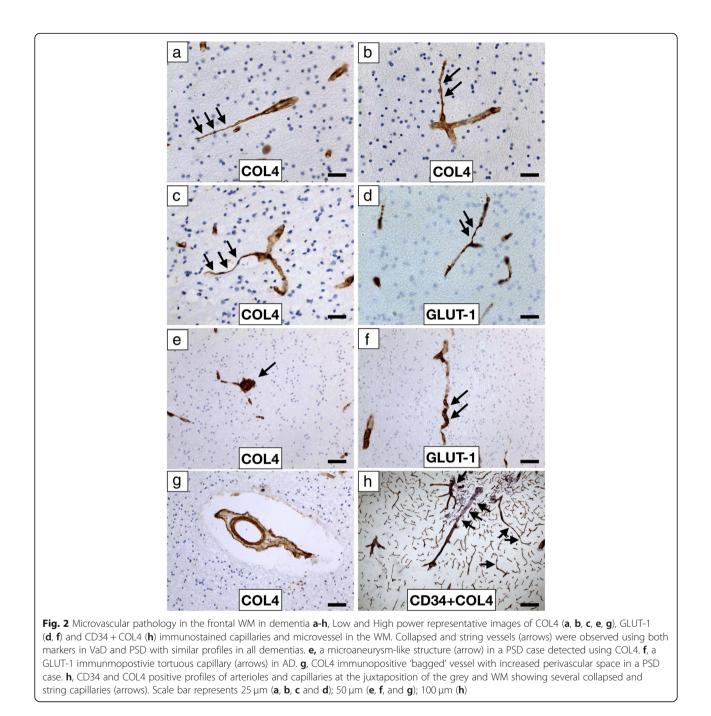

distinct absence of myocytes. We previously established 3-dimensional stereology and 2-dimensional (2D) methods were entirely consistent to quantify capillary widths [7]. Here, we used 2D imaging to quantify capillary widths from the immunostained sections containing the WM and overlying cortex. In total, we analysed over 684,000 capillary profiles in frontal lobe serial sections from 153 different dementia and control subjects. In most cases, we analysed 100–190 capillaries from each WM and cortical region. Longitudinally cut vessels were preferred for measurement (Fig. 1). A centre measurement with two other at the 1st and 4th quartiles were taken to create a representative measurement. Any unusually large (arteriole) or narrow vessel which appeared damaged was avoided, including string vessels and vessels in which a pericyte(s) was present. To make up to 100 profiles per case, occasionally transversely, cut vessels were measured in two dimensions and the mean diameter determined.

In preliminary experiments, we determined the best method to assess capillary width of diameter by

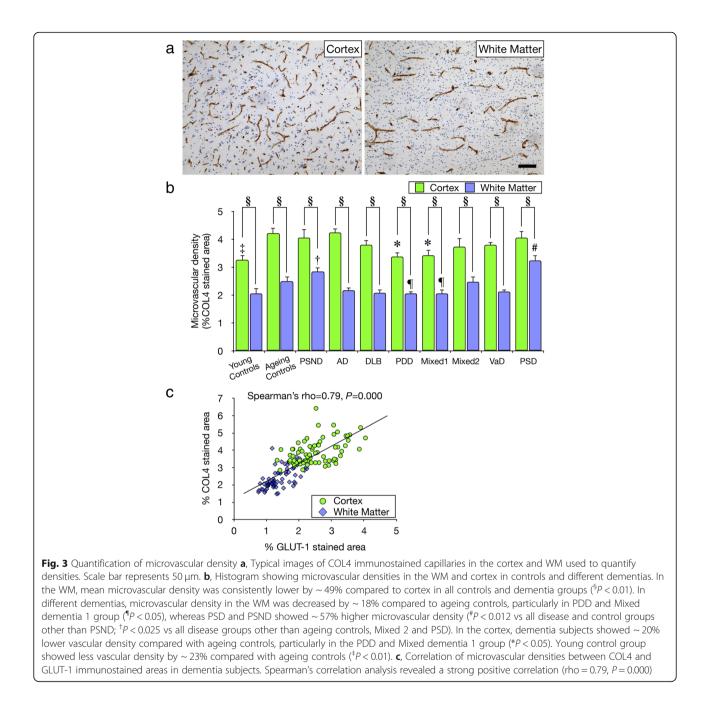

comparing three different methods vis a vis the 'VasCalc' method [37], Image-Pro Analyser method and manual method. In the VasCalc method, the VasCalc software, developed previously to measure sclerotic index as well as diameters [37], was used to determine capillary width or diameter of longitudinal microvessel profiles in three different axes (Fig. 1). All width measurements were taken from 40x magnification images. For the Image-Pro Analyser, images taken at 10x magnification were used to make three manual measurements per capillary profile. The measurements then averaged to calculate mean

capillary diameter by converted the pixel values to μ m (*0.74). For the manual method, widths of capillary profiles in optically focused images taken at 25x magnification were measured using a micro graticule. The measured values in mm for each vessel were then converted to μ m using the formula 2 mm = 1 μ m. Overall, the three methods gave similar results. For example, the mean capillary widths in WM or the cortex calculated using the VasCalc software and Image-Pro Analyser methods were not significantly different (*P* = 0.176, Shapiro-Wilk for similar variances). The VasCalc was used as the method of choice to represent the results. Unless otherwise stated, at least 18 images per case were captured using Zeiss AxioPlan 2 microscope with Plan-Neuofluar[®] objectives using the Infinity Capture2 camera running on Infinity Capture (Lumenera Corporation[®]) imaging software.

Statistical analysis

Statistical analysis was carried out using SPSS (IBM, version 23.0, IBM Corporation, Armonk, NY, USA) with the level of significance set at P < 0.05. First, distribution of values was tested using the Shapiro-Wilk test followed by one-way analysis of variance (one-way ANOVA) with post-hoc Tukey's tests for normally distributed values or Kruskall-Wallis Η tests for non-normally distributed values to compare data amongst dementia and control groups. Student's t-test or Mann-Whitney U test was used for normally or non-normally distributed data respectively to assess the differences between cortex and WM data. Pearson's correlation analysis was performed for assessing correlations between COL4 and GLUT-1 capillary width and the relationship between mean COL4 width of each of the disease groups and WM lesions derived from the vascular pathology scores [10], as the data was normally distributed. Spearman's rho correlation analysis was used to assess correlations between COL4 and GLUT-1 vascular density, as the data was not normally distributed.

Results

Clinical and pathological features of the cases

Demographic details of the dementia subjects and controls are shown in Table 1. The mean age of subjects was not different between ageing controls and dementia groups, whereas young controls obviously younger than ageing controls and all dementia groups (*P < 0.01). The total CAMCOG and MMSE scores indicated all subjects had evidence of dementia at least 6 months prior to death. There were no differences in CAMCOG scores including memory and executive sub-scores and MMSE scores amongst dementia groups. We further noted that 55% of the dementia subjects exhibited hypertension (range 41–69% in each dementia group) and often had more than one other vascular disease risk factor including diabetes mellitus, ischaemic heart disease or smoking.

Neuropathological examination ensured appropriate classification of the AD and Mixed cases with high Braak and neuritic plaque scores. Lewy body counts and degree of neuronal loss in the substantia nigra were used to classify DLB and PDD cases. Notably, all dementias revealed significantly high vascular pathology scores compared to ageing controls (Table 1). The PSND subjects as expected also showed high vascular pathology scores. The WML scores were also significantly greater in all the dementias and even higher in VaD, PSD and Mixed 2 cases compared to ageing controls. Compared to ageing controls, all dementia groups also exhibited moderate to severe WM rarefaction and variable myelin loss with mean WML scores of > 2 (prevalence of moderate to severe white matter/vascular lesions) (Table 1).

Microvascular pathology in the WM

Conventional staining and immunohistochemistry with COL4 and GLUT-1 antibodies revealed several abnormalities in microvessels of the deep WM across all dementias (Fig. 2). As implied by the vascular pathology scores (Table 1), we noted variable arteriolosclerosis, hyalinisation, myelin loss, microinfarcts and perivascular spacing with some vessels exhibiting fibroid necrosis and occasionally microaneurysms. We also found tortuous or coiled capillaries immunostained by both markers COL4 and GLUT-1. There were numerous collapsed or string microvessels with absence of GLUT-1 immunoreactivity; greater in some dementias than others (Fig. 2). Semi-quantitative grading indicated the severity of string capillaries or microvessels to be in the order: VaD = $PSD > AD > Mixed 2 > Mixed 1 \ge DLB \ge PDD >> Con$ trols. PSND had high number of string vessels but they were less than those in PSD cases.

Microvascular density in the WM across the dementias

Quantification of COL4 immunostained microvessels showed microvascular density in the deep WM was lower by 20-49% compare to the entire depth of the frontal cortex across all dementias, PSND and controls $(^{\$}P < 0.01)$ (Fig. 3a and b). The WM, except in PSD and PSND subjects, generally showed ~18% lower microvascular densities compared to ageing controls, particularly in PDD and Mixed 1 dementia subjects ($^{\parallel}P < 0.05$). The PDD and Mixed 1 subjects also showed ~20% lower cortical microvascular densities compared to ageing controls (*P < 0.05) (Fig. 3b). In PSD, WM but not cortical microvascular densities were higher by 14% compared to those in PSND subjects. Microvascular density was greater by $\sim 23\%$ in the cortex in ageing controls compared to young controls ($^{+}P < 0.01$). We further demonstrated that microvascular densities were similarly altered retaining the trends in changes when GLUT-1 was used as the endothelial cell marker. Lower GLUT-1 densities were evident in the WM compared to cortex whereas the % GLUT-1 immunostained area in both the WM and cortex showed a strong positive correlation in dementia and ageing controls (Spearman's rho = 0.79, P = 0.000) (Fig. 3c). In keeping with this calculation, the mean ratios of GLUT-1:COL4 in ageing controls in the WM was 0.8 whereas that in the cortex was 0.75 (P > 0.05). These ratios were not significantly changed in either VaD or AD subjects (data not shown).

Capillary width in the WM in dementia

We first quantified widths of frontal WM and cortical capillaries labelled by COL4 and GLUT-1 immunoreactivities in control subjects (Fig. 4). We found that mean capillary widths assessed by COL4 and GLUT-1 were positively correlated in the cortex and the WM (Pearson's r = 0.64, P = 0.001) (Fig. 4b). The dot plot indicated the capillary widths in the WM were greater compared to the cortex. In further quantitative analysis of COL4 immunostained capillaries across all dementias and controls, we confirmed that the WM capillaries exhibited wider widths by ~ 31% compared to the cortex in all subjects ([§]P < 0.01) (Fig. 4a and c). However, surprisingly

we found that the capillaries in the WM were marginally but significantly wider (**P < 0.01) in all dementias irrespective of type compared to ageing and young controls (Fig. 4c). In the cortex, the capillaries in dementia subjects were not significantly wider compared with the controls, but AD group showed significantly wider capillaries compared to controls ([†]P < 0.01) (Fig. 4c).

To test whether WM capillary changes were related to ensuing WM pathology, we plotted mean values of capillary widths from different dementia groups and ageing controls against WML scores (Fig. 5). We found a moderate correlation indicating greater capillary width was associated with greater WML scores (Pearson's r = 0.71, P = 0.032).

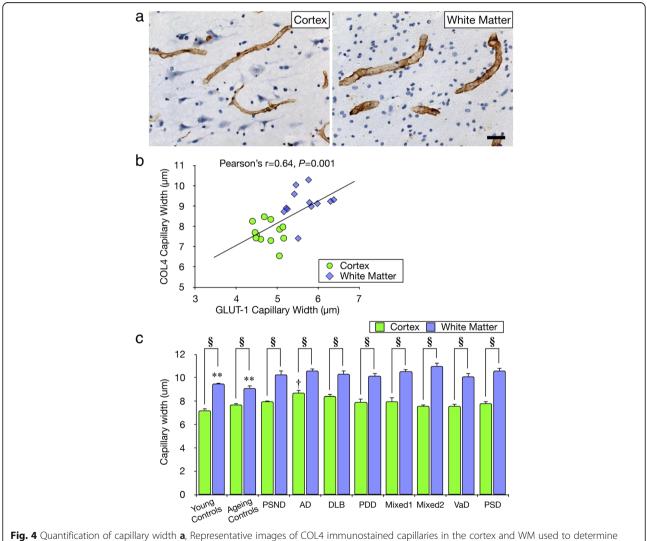

rg, **4** Quantification of capillary width **a**, Representative inhages of COL4 initiality and Capillary width. Scale bar represents 25 µm. **b**, Correlation of mean capillary widths assessed by COL4 and GLUT-1 immunostaining in ageing controls. Pearson's analysis revealed that mean capillary width in both the WM and the cortex was positively correlated (r = 0.64, P = 0.001). **c**, Histogram showing mean capillary width in the WM and cortex in controls and dementia groups. In the WM, mean capillary width was consistently larger by 19–45% compared to cortex in all control and dementia groups (${}^{\$}P < 0.01$). In all the dementias, capillary width in the WM was consistently greater by < 20% compared to ageing and young controls (${}^{**}P < 0.01$). In the cortex, mean capillary widths in dementia subjects were not significantly wider compared with ageing and young controls, but only AD subjects showed wider capillaries compared with ageing and young controls of the control of th

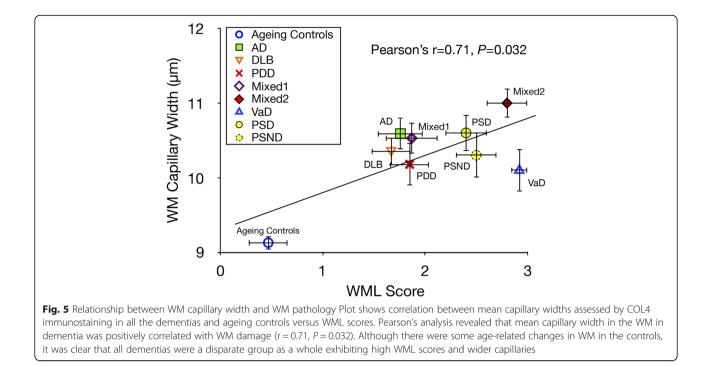

Discussion

Analyses of different dementias using repeated robust methods of quantification in a large series of samples indicate several novel observations related to microvessels, largely capillaries of the WM compared to those of the cortex in ageing brain. We first report high degree of SVD pathology and capillary abnormalities in the WM in clinically assessed subjects with different neurodegenerative dementia diagnoses including DLB, PDD, Mixed dementias and AD. This was corroborated by the vascular pathology as well as WML scores. Whereas the highest burden of SVD pathology [29] consisting of severe arteriolosclerosis, WM rarefaction, microinfarction and perivascular spacing was present in VaD and PSD, it was intriguing that subjects diagnosed with neurodegenerative dementias including PDD, DLB and AD exhibited similar SVD changes. Arteriolosclerosis and microinfarcts, which are strongly associated with cognitive impairment [2, 20, 36], were consistent features in different dementia types. Capillary abnormalities including tortuous or coiled capillaries as well as collapsed string vessels were evident particularly in VaD and PSD cases, suggesting cerebral hypoperfusion or ischaemic changes are likely the cause of microvascular abnormalities. While these microscopic lesions are not apparent on T2-weighted or FLAIR sequences from MRI [8, 9], they demonstrate they are present in tissue and may contribute to overall dementia diagnoses.

Quantification of microvascular pathology in the WM across the neurodegenerative dementias showed total

COL4 immunopositive microvascular densities tended to be decreased by $\sim 18\%$ although they were increased by 52% in PSD compared to VaD subjects. We suggest the SVD type of pathological changes, particularly in the vascular dementias, reflects restructuring of the microvascular network by increasing capillary bed to counter hypoperfusion in the WM. Our results also suggest that subjects with more chronic state disease e.g. VaD versus PSD exhibit lower degrees of microvascular plasticity. When capillaries lose their endothelium by chronic cerebral hypoperfusion or ischaemic insults, the basement membrane is not degraded and form functionally useless string vessels that can no longer transport cells or plasma [6]. Previous results show that 3 to 5 days after ischaemic insults, capillaries lose endothelial cells presenting accordion-like pleating of residual basement membrane and leading to thin acellular strands at 40 days post insult. Since some string vessels were found in ageing controls although to a much lesser extent than in all dementias with extracellular pathology [6, 23], it suggests nominal vascular remodeling or restructuring also occurs in normal ageing brain. String vessel remnants can provide the skeletal structure for newly forming capillaries by invading capillaries forming new basement membrane within the old, presenting a duplicated basement membrane [6]. The basement membrane provides the supporting structure of a microvessel composed of several thin layers of insoluble extracellular proteins including collagen (50%) and the framework for growth of endothelial cells [30] and restoring the gliovascular unit [16].

Page 10 of 12

Our results showed that both in controls (physiological) and pathological conditions, capillary width was consistently larger by $\sim 45\%$ whereas microvascular density was lower by ~ 49% in the WM compared to the cortex. In other words, capillaries in the WM were wider and sparse, whereas capillaries in the cortex were narrower and dense. These observations were verified by a correlation analysis of the two markers, COL4 as well as GLUT-1. The strong positive correlation between microvascular width assessed by COL4 and GLUT-1 confirmed that the size of entire capillary including the vascular lumen is larger in the WM compared to the cortex and this was increased by $\sim 20\%$ in dementia states. The robustness of these observations was strengthened by our previous studies [7] reporting strong correlation between COL4 and GLUT-1 immunostained microvascular length densities (L_v) in the hippocampus ($r^2 = 0.687$, P = 0.000). We similarly noted that capillary widths in the WM of the temporal lobe were larger by 17–20% than those in the overlying cortex (P <0.01) and in dementia subjects including VaD, Mixed and AD (P < 0.01) compared to controls (unpublished results). The WM versus cortical or gray matter differences in microvascular densities [25] and capillary sizes appear specific and likely reflect cellular contents of the regions. Protection of neurons in the cortex requires greater supply of oxygen and nutrients reflecting higher microvascular densities whereas blood flow per unit length of WM capillary is increased. While similar conclusions may be made for GLUT-1 results as those for COL4, these novel findings with respect to dementia suggest there are compensatory mechanisms in the WM to maintain reserves of blood flow within capillaries and ameliorate cerebral hypoperfusion [11, 16]. It is plausible that capillary dilation with the reflected structural modifications leads to a local increase in the number of erythrocytes of ~ $6 \,\mu m$ in diameter travelling in a single file [33] as an adaptive mechanism to increase oxygen supply in the chronically hypoxic deep WM [12]. That WM capillaries also tended to be increased in width in the PSND subjects suggested it was the presence of vascular pathology in the WM that likely instigates widening of the capillaries. However, we cannot refute that the wider vascular width in the cortex evident in AD or Mixed dementia subjects could be due to microangiopathy attributed to amyloid or other proteins, particularly adhering to capillaries [19].

We emphasise that one of the main limitations of our study is that brain regions other than the frontal lobe were not systematically investigated for SVD pathology. We also did not quantify the densities of string or coiled vessels across all dementias. This is an extremely cumbersome undertaking and we deemed it would not improve the outcomes over the semi-quantitative results presented. While we concentrated on the deep WM of the frontal lobe in accord with our prior hypothesis [16], we had previously demonstrated the spectrum of SVD pathology in different dementias including VaD, AD and DLB incorporating the temporal lobe and the basal ganglia [10]. Given that the same neurodegenerative pathologies occur in PDD and other mixed dementias, it is reasonable to suggest similar microvascular or capillary changes occur in the WM of these dementias. Quantification of capillary widths in more regions of the brain can also be quite cumbersome. Still we deem such an undertaking in the future would inform on the relative degrees of microvascular abnormalities in different dementias, as assessment of microvascular abnormalities potentially distinguish dementias with more severe vascular insults (such as VaD and PSD) from other neurodegenerative dementias.

Conclusions

In summary, we provide evidence for widespread microvascular pathology in the frontal WM relative to the cortex in neurodegenerative as well as dementias caused by vascular disease. We also showed that capillaries of the deep WM have greater diameters compared to the overlying neocortex and that capillary width sizes are increased in different dementias. Our results imply chronic hypoperfusion induces microvascular modification or restructuring in the deep WM that may affect the function of the gliovascular unit and WM perfusion.

Acknowledgements

We are grateful to the patients, families, and clinical house staff for their cooperation in the investigation of this study. We also appreciate the cooperation of the NBTR directors and staff in assisting us with this study. We are thankful to Janet Slade and Arthur Oakley for the expert technical assistance and for assisting us in managing and screening the cohort.

Funding

Our work is supported by grants from the Medical Research Council (MRC, G0500247), Newcastle Centre for Brain Ageing and Vitality (BBSRC, EPSRC, ESRC and MRC, LLHW), and Alzheimer's Research UK (ARUK, PG2013–022). Tissue for this study was collected by the Newcastle Brain Tissue Resource, which is funded in part by a grant from the UK MRC (G0400074), by the Newcastle NIHR Biomedical Research Centre in Ageing and Age Related Diseases award to the Newcastle upon Tyne Hospitals NHS Foundation Trust, and by a grant from the Alzheimer's Society and ART as part of the Brains for Dementia Research Project. YH was supported by SENSHIN Medical Research Foundation, Osaka Japan and the Great Britain Saskawa Foundation, London, UK.

Availability of data and materials

The corresponding and co-authors agree that the data can be available on request. We also approve provision of antibodies and brain tissues upon request. The tissues can be provided by the NBTR upon formal application and approval by the committee.

Authors' contributions

YH and RNK conceived the study and wrote the first drafts of the manuscript. YH, RD, GH, EH, AK, SG, CP, WS, LLC and RNK performed or contributed to different aspects of the quantitative analysis. RNK provided the pathological diagnosis. YH, RD, LLC, RNK contributed to critically revising the whole or parts of the manuscript for important intellectual content, and all approved the final version of the manuscript for submission.

Ethics approval and consent to participate

Ethical approvals were granted by local research ethics committees of the Newcastle upon Tyne Foundation Hospitals Trust. Permission for use of brains for post-mortem research was also granted by consent from next-of-kin or family. All the brain tissues were retained in and obtained from the Newcastle Brain Tissue Resource.

Consent for publication

All the authors have approved publication and see various versions of the manuscript.

Competing interests

The authors declare that they have no competing interests.

Publisher's Note

Springer Nature remains neutral with regard to jurisdictional claims in published maps and institutional affiliations.

Received: 6 December 2018 Accepted: 25 January 2019 Published online: 07 February 2019

References

- Allan LM, Rowan EN, Firbank MJ, Thomas AJ, Parry SW, Polvikoski TM, O'Brien JT, Kalaria RN (2011) Long term incidence of dementia, predictors of mortality and pathological diagnosis in older stroke survivors. Brain 134: 3716–3727. https://doi.org/10.1093/brain/awr273
- Arvanitakis Z, Leurgans SE, Barnes LL, Bennett DA, Schneider JA (2011) Microinfarct pathology, dementia, and cognitive systems. Stroke 42:722–727. https://doi.org/10.1161/STROKEAHA.110.595082
- Ballard C, McKeith I, O'Brien J, Kalaria R, Jaros E, Ince P, Perry R (2000) Neuropathological substrates of dementia and depression in vascular dementia, with a particular focus on cases with small infarct volumes. Dement Geriatr Cogn Disord 11:59–65 Doi 17215
- Baradaran H, Mtui EE, Richardson JE, Delgado D, Dunning A, Marshall RS, Sanelli PC, Gupta A (2016) White matter diffusion abnormalities in carotid artery disease: a systematic review and meta-analysis. J Neuroimaging 26: 481–488. https://doi.org/10.1111/jon.12347.
- Barker R, Ashby EL, Wellington D, Barrow VM, Palmer JC, Kehoe PG, Esiri MM, Love S (2014) Pathophysiology of white matter perfusion in Alzheimer's disease and vascular dementia. Brain 137:1524–1532. https://doi. org/10.1093/brain/awu040.
- Brown WR, Thore CR (2011) Review: cerebral microvascular pathology in ageing and neurodegeneration. Neuropathol Appl Neurobiol 37:56–74. https://doi.org/10.1111/j.1365-2990.2010.01139.x.
- Burke MJ, Nelson L, Slade JY, Oakley AE, Khundakar AA, Kalaria RN (2014) Morphometry of the hippocampal microvasculature in post-stroke and agerelated dementias. Neuropathol Appl Neurobiol 40:284–295. https://doi.org/ 10.1111/nan.12085
- Charidimou A, Pantoni L, Love S (2016) The concept of sporadic cerebral small vessel disease: a road map on key definitions and current concepts. Int J Stroke 11:6–18. https://doi.org/10.1177/1747493015607485.
- Debette S, Markus HS (2010) The clinical importance of white matter hyperintensities on brain magnetic resonance imaging: systematic review and meta-analysis. Bmj 341:c3666. https://doi.org/10.1136/bmj.c3666
- Deramecourt V, Slade JY, Oakley AE, Perry RH, Ince PG, Maurage CA, Kalaria RN (2012) Staging and natural history of cerebrovascular pathology in dementia. Neurology 78:1043–1050. https://doi.org/10.1212/WNL. 0b013e31824e8e7f
- Duncombe J, Kitamura A, Hase Y, Ihara M, Kalaria RN, Horsburgh K (2017) Chronic cerebral hypoperfusion: a key mechanism leading to vascular cognitive impairment and dementia. Closing the translational gap between rodent models and human vascular cognitive impairment and dementia. Clin Sci 131:2451–2468. https://doi.org/10.1042/CS20160727.
- Fernando MS, Simpson JE, Matthews F, Brayne C, Lewis CE, Barber R, Kalaria RN, Forster G, Esteves F, Wharton SB et al (2006) White matter lesions in an unselected cohort of the elderly: molecular pathology suggests origin from chronic hypoperfusion injury. Stroke 37:1391–1398. https://doi.org/10.1161/ 01.STR.0000221308.94473.14
- 13. Furuta A, Ishii N, Nishihara Y, Horie A (1991) Medullary arteries in aging and dementia. Stroke 22:442–446

- Gemmell E, Bosomworth H, Allan L, Hall R, Khundakar A, Oakley AE, Deramecourt V, Polvikoski TM, O'Brien JT, Kalaria RN (2012) Hippocampal neuronal atrophy and cognitive function in delayed poststroke and aging-related dementias. Stroke 43: 808–814. https://doi.org/10.1161/strokeaha.111.636498
- Gouw AA, van der Flier WM, Fazekas F, van Straaten EC, Pantoni L, Poggesi A, Inzitari D, Erkinjuntti T, Wahlund LO, Waldemar G et al (2008, 39) Progression of white matter hyperintensities and incidence of new lacunes over a 3-year period: the Leukoaraiosis and Disability study. Stroke:1414– 1420. https://doi.org/10.1161/STROKEAHA.107.498535
- Hase Y, Horsburgh K, Ihara M, Kalaria RN (2018) White matter degeneration in vascular and other ageing-related dementias. J Neurochem 144:617–633. https://doi.org/10.1111/jnc.14271
- Ihara M, Polvikoski TM, Hall R, Slade JY, Perry RH, Oakley AE, Englund E, O'Brien JT, Ince PG, Kalaria RN (2010) Quantification of myelin loss in frontal lobe white matter in vascular dementia, Alzheimer's disease, and dementia with Lewy bodies. Acta Neuropathol 119:579–589. https://doi.org/10.1007/s00401-009-0635-8
- Inzitari D, Pracucci G, Poggesi A, Carlucci G, Barkhof F, Chabriat H, Erkinjuntti T, Fazekas F, Ferro JM, Hennerici M et al (2009) Changes in white matter as determinant of global functional decline in older independent outpatients: three year follow-up of LADIS (leukoaraiosis and disability) study cohort. Bmj 339:b2477. https://doi.org/10.1136/bmj.b2477
- Kalaria RN (1992) The blood-brain barrier and cerebral microcirculation in Alzheimer disease. Cerebrovasc Brain Metab Rev 4:226–260
- Kalaria RN (2012) Cerebrovascular disease and mechanisms of cognitive impairment: evidence from clinicopathological studies in humans. Stroke 43: 2526–2534. https://doi.org/10.1161/STROKEAHA.112.655803
- Kalaria RN (2016) Neuropathological diagnosis of vascular cognitive impairment and vascular dementia with implications for Alzheimer's disease. Acta Neuropathol 131:659–685. https://doi.org/10.1007/s00401-016-1571-z
- Kalaria RN, Kenny RA, Ballard CG, Perry R, Ince P, Polvikoski T (2004) Towards defining the neuropathological substrates of vascular dementia. J Neurol Sci 226:75–80. https://doi.org/10.1016/j.jns.2004.09.019.
- Kalaria RN, Kroon SN (1992) Expression of leukocyte antigen CD34 by brain capillaries in Alzheimer's disease and neurologically normal subjects. Acta Neuropathol 84:606–612
- 24. Keuker JI, Luiten PG, Fuchs E (2000) Capillary changes in hippocampal CA1 and CA3 areas of the aging rhesus monkey. Acta Neuropathol 100:665–672
- Kubikova T, Kochova P, Tomasek P, Witter K, Tonar Z (2018) Numerical and length densities of microvessels in the human brain: correlation with preferential orientation of microvessels in the cerebral cortex, subcortical grey matter and white matter, pons and cerebellum. J Chem Neuroanat 88: 22–32. https://doi.org/10.1016/j.jchemneu.2017.11.005.
- 26. Lowe J, Kalaria RN (2015) Dementia. In: Love SPA, Ironside J, Budka H (eds) Greenfield's neuropathology 9th, Edition edn. CRC Press, City, pp 1001–1055
- Matthews FE, Brayne C, Lowe J, McKeith I, Wharton SB, Ince P (2009) Epidemiological pathology of dementia: attributable-risks at death in the Medical Research Council cognitive function and ageing study. PLoS Med 6: e1000180. https://doi.org/10.1371/journal.pmed.1000180.
- McKeith IG, Dickson DW, Lowe J, Emre M, O'Brien JT, Feldman H, Cummings J, Duda JE, Lippa C, Perry EK et al (2005, 1863) Diagnosis and management of dementia with Lewy bodies: third report of the DLB consortium. Neurology 65:–1872. https://doi.org/10.1212/01.wnl.0000187889.17253.b1
- Pantoni L (2010) Cerebral small vessel disease: from pathogenesis and clinical characteristics to therapeutic challenges. Lancet Neurol 9:689–701. https://doi.org/10.1016/S1474-4422(10)70104-6.
- Paulsson M (1992) Basement membrane proteins: structure, assembly, and cellular interactions. Crit Rev Biochem Mol Biol 27:93–127. https://doi.org/10. 3109/10409239209082560.
- Perry RH, Oakley AE (1993) 'Newcastle Brain Map'. Neuropsychiatric Disorders. Wolfe, City, London, pp 1–10
- Rosenberg GA (2017) Extracellular matrix inflammation in vascular cognitive impairment and dementia. Clin Sci 131:425–437. https://doi.org/10.1042/ CS20160604.
- Schmid F, Reichold J, Weber B, Jenny P (2015) The impact of capillary dilation on the distribution of red blood cells in artificial networks. Am J Phys Heart Circ Phys 308:H733–H742. https://doi.org/10.1152/ajpheart.00335.2014.
- Skrobot OA, Attems J, Esiri M, Hortobagyi T, Ironside JW, Kalaria RN, King A, Lammie GA, Mann D, Neal J et al (2016) Vascular cognitive impairment neuropathology guidelines (VCING): the contribution of cerebrovascular pathology to cognitive impairment. Brain 139:2957–2969. https://doi.org/10. 1093/brain/aww214

- Toledo JB, Arnold SE, Raible K, Brettschneider J, Xie SX, Grossman M, Monsell SE, Kukull WA, Trojanowski JQ (2013) Contribution of cerebrovascular disease in autopsy confirmed neurodegenerative disease cases in the National Alzheimer's coordinating Centre. Brain 136:2697–2706. https://doi.org/10.1093/brain/awt188.
- Westover MB, Bianchi MT, Yang C, Schneider JA, Greenberg SM (2013) Estimating cerebral microinfarct burden from autopsy samples. Neurology 80:1365–1369. https://doi.org/10.1212/WNL.0b013e31828c2f52.
- Yamamoto Y, Ihara M, Tham C, Low RW, Slade JY, Moss T, Oakley AE, Polvikoski T, Kalaria RN (2009) Neuropathological correlates of temporal pole white matter hyperintensities in CADASIL. Stroke 40:2004–2011. https://doi. org/10.1161/strokeaha.108.528299

Ready to submit your research? Choose BMC and benefit from:

- fast, convenient online submission
- thorough peer review by experienced researchers in your field
- rapid publication on acceptance
- support for research data, including large and complex data types
- gold Open Access which fosters wider collaboration and increased citations
- maximum visibility for your research: over 100M website views per year

At BMC, research is always in progress.

Learn more biomedcentral.com/submissions

