



Deposited via The University of Sheffield.

White Rose Research Online URL for this paper:

<https://eprints.whiterose.ac.uk/id/eprint/138850/>

Version: Published Version

Article:

Balakumar, R., Farr, M.R.B., Fernando, M. et al. (2019) Adult-Type Rhabdomyoma of the Larynx in Birt-Hogg-Dubé Syndrome: Evidence for a Real Association. *Head and Neck Pathology*, 13 (3). pp. 507-511. ISSN: 1936-055X

<https://doi.org/10.1007/s12105-018-0922-6>

Reuse

This article is distributed under the terms of the Creative Commons Attribution (CC BY) licence. This licence allows you to distribute, remix, tweak, and build upon the work, even commercially, as long as you credit the authors for the original work. More information and the full terms of the licence here:

<https://creativecommons.org/licenses/>

Takedown

If you consider content in White Rose Research Online to be in breach of UK law, please notify us by emailing eprints@whiterose.ac.uk including the URL of the record and the reason for the withdrawal request.



Adult-Type Rhabdomyoma of the Larynx in Birt–Hogg–Dubé Syndrome: Evidence for a Real Association

Ramkishan Balakumar¹ · Matthew R. B. Farr¹ · Malee Fernando² · Ala Jebreel¹ · Jaydip Ray¹ · Sara Sionis¹

Received: 5 January 2018 / Accepted: 19 April 2018
© The Author(s) 2018

Abstract

The autosomal dominant Birt–Hogg–Dubé syndrome is known to be associated with skin, lung and kidney lesions. It is caused by heterozygous germline mutations in the *folliculin* gene and has a high penetrance. We report the case of a 51 year old woman with Birt–Hogg–Dubé syndrome who presented with a laryngeal mass. Imaging confirmed a mass centered on the piriform sinus and following excision histological examination confirmed the lesion was composed of polygonal cells with abundant eosinophilic cytoplasm consistent with a rhabdomyoma. Laryngeal rhabdomyoma is rare condition and has not been previously described in association with Birt–Hogg–Dubé. In patients with Birt–Hogg–Dubé syndrome who develop upper aerodigestive tract symptoms secondary to mass lesion an adult-type rhabdomyoma might be considered as a differential, with endoscopic excision being the treatment of choice.

Keywords Birt–Hogg–Dube syndrome · Rhabdomyoma · *Folliculin* · Larynx

Introduction

Birt–Hogg–Dubé (BHD) syndrome (MIM #135150) is a rare autosomal dominant condition predisposing sufferers to develop characteristic skin lesions (fibrofolliculomas, trichodiscoma and acrochordons), multiple lung cysts, spontaneous pneumothoraces and renal neoplasms [1]. In the head and neck region further associations with multinodular goitre, parotid-gland oncocytoma, tonsillar carcinoma [1] and parathyroid adenoma [2] have been reported. This syndrome is caused by heterozygous germline mutations in the *folliculin* gene (*FLCN*) located on chromosome 17p11.2 [1]. The functions of this gene are largely unknown but there is evidence to support a role as a tumour suppressor [1, 3].

Hamartomas such as rhabdomyomas are benign, focal malformations comprising of excess normal tissue growing in a disorganised fashion. A single ‘rhabdomyoma’ has

been described among the cohort of 51 families with BHD syndrome, but its site was not indicated [4]. Since then, an adult rhabdomyoma in a presumed parathyroid adenoma and a cardiac rhabdomyoma in an infant carrying a *FLCN* mutation have been described [5]. We report an adult laryngeal rhabdomyoma in a patient with BHD syndrome.

Case Report

A 51 year old female with BHD syndrome was noted to have a soft fleshy mass in her supraglottic region during intubation for an open partial nephrectomy for a renal tumour. This operation was uneventful and pathology confirmed 11 chromophobe renal carcinomas (sizes ranging from 2 to 10 mm) and a 9 mm renal cell carcinoma with hybrid chromophobe—oncocytoma histology.

She was asymptomatic with regards to the mass in her larynx and had no cervical lymphadenopathy. BHD had been confirmed 3 years prior to her surgery by genetic testing which demonstrated a 4 bp deletion in one copy of her *FLCN* gene. She had no other significant past medical history. She had no first degree relatives with confirmed BHD however had a brother who had been recently diagnosed with a renal tumour and was awaiting a partial nephrectomy. Flexible nasendoscopy in ENT outpatient

✉ Matthew R. B. Farr
matthewrbfarr@googlemail.com

¹ Department of Ear, Nose and Throat, Royal Hallamshire Hospital, Sheffield Teaching Hospitals NHS Foundation Trust, Glossop Road, Sheffield S10 2JF, UK

² Department of Histopathology, Royal Hallamshire Hospital, Sheffield Teaching Hospitals NHS Foundation Trust, Sheffield, UK

clinic demonstrated a smooth mass around the right aryepiglottic fold and right arytenoid, obscuring the right piriform fossa. It was noted she had reduced movement of the right vocal cord.

An MRI neck with contrast delineated a 28 mm diameter mass centred on the right piriform fossa and extending into the right supraglottis without associated lymphadenopathy (Fig. 1). Clinical and radiological features were suggestive of a benign nature and, consequently, transoral laser microsurgery was planned.

The patient underwent a microlaryngoscopy under general anaesthetic. The mass appeared to be pedicled on the right aryepiglottic fold and the medial wall of the right piriform fossa. A 3 cm submucosal lobulated soft mass was excised using Co₂ laser (Sharplan) set on 4 W, continuous wave in super-pulse mode under microscopic vision with a focal length of 400 mm. (Fig. 2). The postoperative period was uneventful and the patient was discharged on the day of the operation with improved motility of the right vocal cord.

Histological examination confirmed the lesion was completely excised with good margins. It was composed of polygonal cells with abundant eosinophilic cytoplasm (Fig. 3a, b). Some of the cells demonstrated cross striations (Fig. 3b, c arrow), but no obvious crystalline cytoplasmic inclusions were seen. There were no myxoid areas, mature skeletal muscle fibres, atypia, necrosis or mitosis. Desmin expression was extensive and highlighted the cross striations, a feature not seen in the main differential diagnosis of a granular cell tumour (Fig. 3c). S100 highlighted a few scattered nuclei expressing this marker, as seen in adult rhabdomyoma (Fig. 3d). Myogenin showed patchy expression (Fig. 3e). Follow up has confirmed no evidence of recurrence on flexible nasendoscopy 18 months after initial resection.

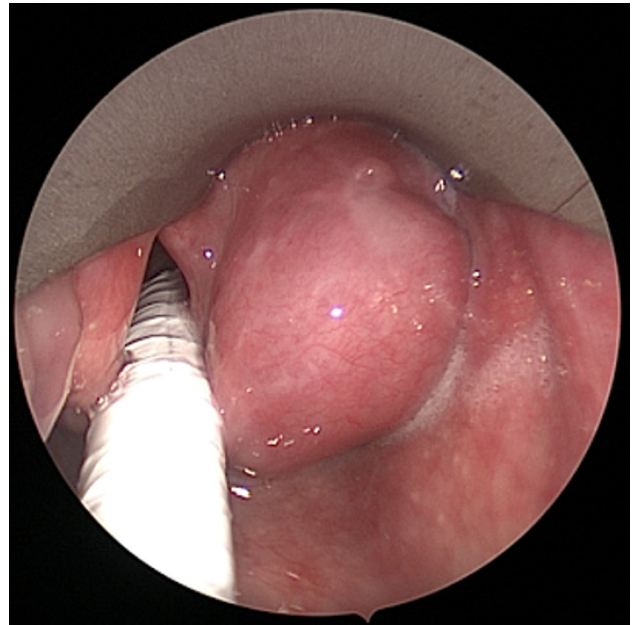

Fig. 2 Endoscopic photograph of laryngeal mass in the right piriform fossa taken at the time of surgery

Discussion

A rhabdomyoma is a form of hamartoma that may occur at cardiac and extracardiac sites. These may be further subclassified histologically into adult and fetal types depending on the level of differentiation [6, 7]. Adult rhabdomyoma show mature skeletal muscle differentiation. The majority of extra-cardiac rhabdomyomas occur in the head and neck region (around 70%), mainly affecting the upper aero-digestive mucosa (pharynx, oral cavity and larynx) and soft tissue of the neck [6–9]. It is thought that these

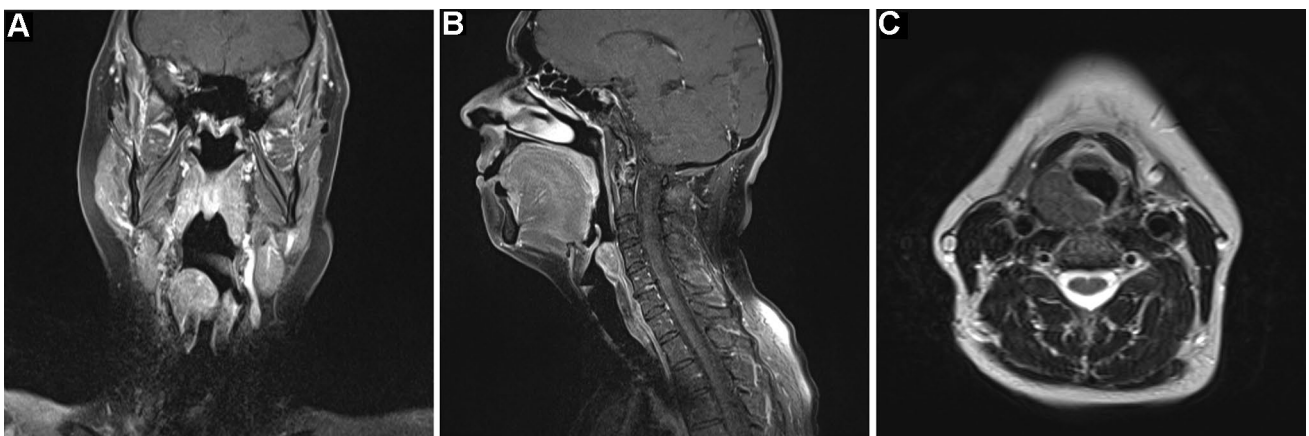

Fig. 1 MRI scans with contrast demonstrating an enhancing mass centered on the right piriform fossa **a** T1-weighted coronal, **b** T1-weighted sagittal, **c** T2-weighted axial

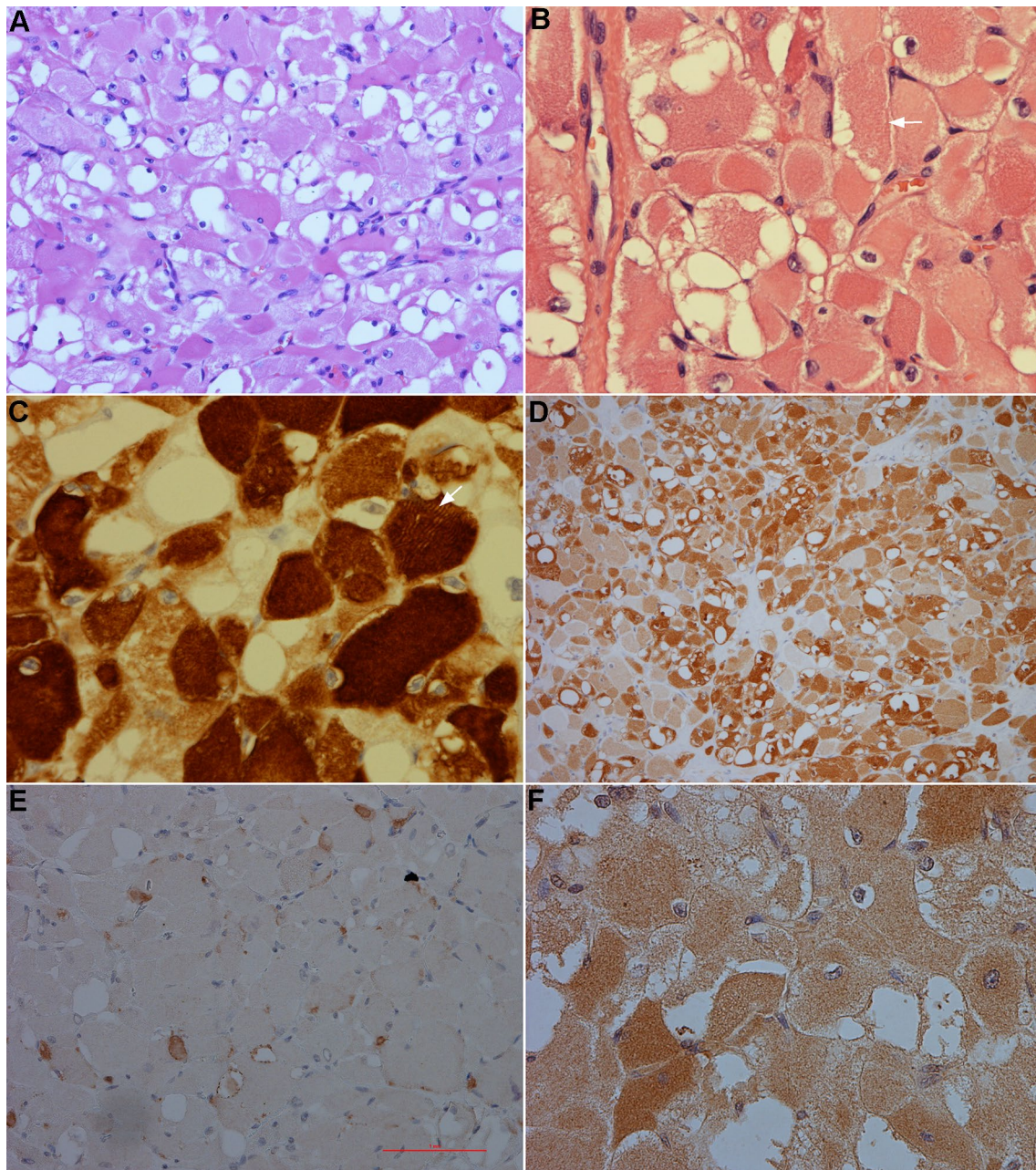

Fig. 3 **a** Rhabdomyoma composed of polygonal cells with abundant eosinophilic cytoplasm, bland nuclei and scanty nucleation. Haematoxylin and Eosin $\times 200$. **b** Rhabdomyoma with cells demonstrating cross striations (arrow). Haematoxylin and Eosin $\times 400$. **c** Rhabdomyoma, with immunohistochemistry confirming expression of desmin

with evidence of cross striations (arrow) $\times 400$. **d** Rhabdomyoma, with a few scattered nuclei expressing S100 $\times 100$. **e** Rhabdomyoma showing patchy expression of myogenin $\times 200$. **f** Rhabdomyoma stained for MyoD1 expression $\times 400$

originate from the third and fourth branchial musculature due to its close association with the neck [9]. Deregulation of the sonic hedgehog pathway has been suggested to be important in the pathogenesis of rhabdomyoblastic tumours [10]. The clinical presentation depends on the location with dysphagia, hoarseness or respiratory distress typical of aerodigestive tract involvement. Around 10% are

asymptomatic; the median age of presentation is 60 years (ranging from 33 to 80 years) with a male predilection (3:1 ratio) [6, 7]. Our patient was a 51 years old female and given the rarity of extra-cardiac rhabdomyomas, a comparison of prevalence to those without this syndrome would be of little clinical value.

Macroscopically adult rhabdomyomas are a deep tan to red-brown mass growing as a solitary (70%) or multinodular lesion (26%) with discrete nodules. Rarely, they may be multicentric (4%) [6, 7]. The histological differential diagnoses include granular cell tumours, hibernomas, oncocytomas and paragangliomas. Immunohistochemical staining is helpful in distinguishing between these diagnoses. Adult rhabdomyoma staining will characteristically confirm skeletal muscle differentiation, with tumours positive for myoglobin, desmin and muscle-specific actin [11, 12]. S-100 expression, when present, is weak and focal [13]. Complete surgical excision is recommended because local recurrence is related to incomplete clearance [6, 7, 9].

A ‘rhabdomyoma’ has been described among the cohort of 51 families with BHD syndrome assessed by Toro et al. [4], but its site was not indicated. Since then, there have been few reports of AR with BHD syndrome. One case of AR in a parathyroid adenoma has been described in a patient undergoing thyroidectomy and parathyroidectomy for toxic multinodular goitre and primary hyperparathyroidism [14]. Cardiac rhabdomyomas have been described in the Nihon rat model of BHD [15]. Though rhabdomyomas have been described in association with BHD, there has not been a report in the English literature of a laryngeal lesion associated with the condition.

Tuberous sclerosis (TSC) is a tumour suppressor gene syndrome and its clinical similarities to that of BHD suggest that the FLCN and TSC proteins may function in a common cellular pathway [16]. Cardiac rhabdomyomas in patients with TSC are linked to aberrant mTOR signaling [17] through the loss of regulation by the hamartin (TSC1) and tuberin (TSC2) complex. Though the function of tumour-suppressor protein folliculin (FLCN) is still being confirmed, the identification of the FLCN-interacting protein, FNIP1 has generated much interest and could explain the association with rhabdomyomas. FNIP1 interacts with 5'AMP-activated protein kinase (AMPK), a key molecule for energy sensing that negatively regulates mTOR activity, suggesting that FLCN may be regulated by mTOR and AMPK signaling [1, 17]. This has led Bondavalli et al. to raise the possibility that mutations in *FLCN* might be the cause of cardiac rhabdomyomas and argue for BHD to be included in the differential diagnosis of these hamartomas [5].

Expression of *FLCN* mRNA has been demonstrated widely, but not universally, in a variety of tissues with expression limited to certain cell types. This selective expression suggests the gene may be involved in particular cell processes [1, 3]. Warren et al. performed a study which looked at the level of *FLCN* expression in these tissues. Although the larynx was not mentioned in this study other tissues including tonsils, lymph nodes, bladder, myometrium, pancreas and parotid gland showed the mRNA expression [3]. The finding of an adult rhabdomyoma within

the piriform fossa also raises questions as to the role of folliculin in the hypopharynx.

Conclusion

It is possible that the presence of *FLCN* mutations in patients with hamartomas is more common than is widely known but the limited awareness of BHD is resulting in cases going unrecognised. The few reports describing an association between AR and BHD, whilst insufficient evidence for a causal link between the two conditions, point towards a predisposition to hamartoma formation associated with haploinsufficiency of *FLCN*. Amongst patients with BHD, an adult-type rhabdomyoma might be considered in the differential diagnosis when a mass lesion arises in an unexpected site such as the upper aerodigestive tract. Should treatment of an upper aerodigestive tract rhabdomyoma be required endoscopic excision should be the intervention of choice.

Compliance with Ethical Standards

Conflict of interest The authors declare that they have no conflict of interest.

Ethical Approval All procedures performed in studies involving human participants were in accordance with the ethical standards of the institutional and/or national research committee and with the 1964 Helsinki declaration and its later amendments or comparable ethical standards.

Open Access This article is distributed under the terms of the Creative Commons Attribution 4.0 International License (<http://creativecommons.org/licenses/by/4.0/>), which permits unrestricted use, distribution, and reproduction in any medium, provided you give appropriate credit to the original author(s) and the source, provide a link to the Creative Commons license, and indicate if changes were made.

References

1. Menko FH, van Steensel MAM, Giraud S, Friis-Hansen L, Richard S, Ungari S, et al. Birt-Hogg-Dubé syndrome: diagnosis and management. *Lancet Oncol*. 2009;10:1199–206.
2. Palmirotta R, Savonarola A, Ludovici G, Donati P, Cavaliere F, de Marchis ML, et al. Association between Birt Hogg Dubé syndrome and cancer predisposition. *Anticancer Res*. 2010;30:751–8.
3. Warren MB, Torres-Cabala CA, Turner ML, Merino MJ, Matrosova VY, Nickerson ML, et al. Expression of Birt–Hogg–Dubé gene mRNA in normal and neoplastic human tissues. *Mod Pathol*. 2004;17:998–1011.
4. Toro JR, Wei M-H, Glenn GM, Weinreich M, Toure O, Vocke C, et al. BHD mutations, clinical and molecular genetic investigations of Birt-Hogg-Dubé syndrome: a new series of 50 families and a review of published reports. *J Med Genet*. 2008;45:321–31.

5. Bondavalli D, White SM, Steer A, Pflaumer A, Winship I. Is cardiac rhabdomyoma a feature of Birt Hogg Dubé syndrome? *Am J Med Genet A*. 2015;167A:802–4.
6. Hansen T, Katenkamp D. Rhabdomyoma of the head and neck: morphology and differential diagnosis. *Virchows Arch*. 2005;447:849–54.
7. Coffin CM, Fletcher JA, Fletcher CD, Unni KK, Mertens F. World Health Organization classification of tumours pathology and genetics of tumours of soft tissue and bone. Lyon: IARC Press; 2002.
8. Di Sant'Agnese PA, Knowles DM 2nd. Extracardiac rhabdomyoma: a clinicopathologic study and review of the literature. *Cancer*. 1980;46:780–9.
9. Maglio R, Francesco S, Paolo M, Stefano V, Francesco DA, Giovanni R. Voluminous extracardiac adult rhabdomyoma of the neck: a case presentation. *Case Rep Surg*. 2012;2012:984789.
10. Tostar U, Malm CJ, Meis-Kindblom JM, Kindblom L-G, Toftgård R, Undén AB. Deregulation of the hedgehog signalling pathway: a possible role for the PTCH and SUFU genes in human rhabdomyoma and rhabdomyosarcoma development. *J Pathol*. 2006;208:17–25.
11. Kapadia SB, Meis JM, Frisman DM, Ellis GL, Heffner DK, Hyams VJ. Adult rhabdomyoma of the head and neck: a clinicopathologic and immunophenotypic study. *Hum Pathol*. 1993;24:608–17.
12. Fletcher CDM, Krishnan Unni K, Mertens F. Pathology and genetics of tumours of soft tissue and bone. Lyon: IARC; 2002.
13. Liess BD, Zitsch RP 3rd, Lane R, Bickel JT. Multifocal adult rhabdomyoma: a case report and literature review. *Am J Otolaryngol*. 2005;26:214–7.
14. Mikesell KV, Kulaylat AN, Donaldson KJ, Saunders BD, Crist HS. A rare soft tissue tumor masquerading as a parathyroid adenoma in a patient with birt-hogg-dubé syndrome and multiple cervical endocrinopathies. *Case Rep Pathol*. 2014. <https://doi.org/10.1155/2014/753694>.
15. Kouchi M, Okimoto K, Matsumoto I, Tanaka K, Yasuba M, Hino O. Natural history of the Nihon (Bhd gene mutant) rat, a novel model for human Birt–Hogg–Dubé syndrome. *Virchows Arch*. 2006;448:463–71.
16. Hartman TR, Nicolas E, Klein-Szanto A, Al-Saleem T, Cash TP, Simon MC, et al. The role of the Birt-Hogg-Dubé protein in mTOR activation and renal tumorigenesis. *Oncogene*. 2009;28:1594–604.
17. Kotulska K, Larysz-Brysz M, Grajkowska W, Józwiak J, Włodarski P, Sahin M, et al. Cardiac rhabdomyomas in tuberous sclerosis complex show apoptosis regulation and mTOR pathway abnormalities. *Pediatr Dev Pathol*. 2009;12:89–95.