

This is a repository copy of Severe symptomatic hypocalcemia from HIV related hypoparathyroidism.

White Rose Research Online URL for this paper: http://eprints.whiterose.ac.uk/136230/

Version: Published Version

Article:

Sandhu, S., Desai, A., Batra, M. et al. (5 more authors) (2018) Severe symptomatic hypocalcemia from HIV related hypoparathyroidism. Case Reports in Endocrinology, 2018. 8270936. ISSN 2090-6501

https://doi.org/10.1155/2018/8270936

Reuse

This article is distributed under the terms of the Creative Commons Attribution (CC BY) licence. This licence allows you to distribute, remix, tweak, and build upon the work, even commercially, as long as you credit the authors for the original work. More information and the full terms of the licence here: https://creativecommons.org/licenses/

Takedown

If you consider content in White Rose Research Online to be in breach of UK law, please notify us by emailing eprints@whiterose.ac.uk including the URL of the record and the reason for the withdrawal request.



eprints@whiterose.ac.uk https://eprints.whiterose.ac.uk/



Case Report Severe Symptomatic Hypocalcemia from HIV Related Hypoparathyroidism

Sartaj Sandhu (),¹ Akshata Desai,² Manav Batra (),² Robin Girdhar,² Kaushik Chatterjee,² E. Helen Kemp (),³ Antoine Makdissi,² and Ajay Chaudhuri²

¹Advocare DelGiorno Endocrinology, Sewell, New Jersey, USA

²Department of Endocrinology, Diabetes and Metabolism, State University of New York, Buffalo, New York, USA ³Department of Oncology and Metabolism, University of Sheffield, Sheffield, UK

Correspondence should be addressed to Sartaj Sandhu; sandhusartaj@yahoo.com

Received 17 June 2018; Revised 20 August 2018; Accepted 5 September 2018; Published 25 September 2018

Academic Editor: Wayne V. Moore

Copyright © 2018 Sartaj Sandhu et al. This is an open access article distributed under the Creative Commons Attribution License, which permits unrestricted use, distribution, and reproduction in any medium, provided the original work is properly cited.

We report the case of a 54-year-old Caucasian female who presented with a two-year history of persistent hypocalcemia requiring multiple hospitalizations. Her medical history was significant for HIV diagnosed four years ago. She denied any history of prior neck surgery or radiation. Her vital signs were stable with an unremarkable physical exam. Pertinent medications included calcium carbonate, vitamin D3, calcitriol, efavirenz, emtricitabine, tenofovir disoproxil, hydrochlorothiazide, and inhaled budesonide/formoterol. Laboratory testing showed total calcium of 5.7 mg/dL (normal range: 8.4-10.2 mg/dL), ionized calcium of 2.7 mg/dL (normal range: 4.5-5.5 mg/dL), serum phosphate of 6.3 mg/dL (normal range: 2.7-4.5 mg/dL), and intact PTH of 7.6 pg/mL (normal range: 15-65 pg/mL). She was diagnosed with primary hypoparathyroidism. Anti-calcium-sensing receptor antibodies and NALP5 antibodies were tested and found to be negative. During subsequent clinic visits, doses of calcium supplements and calcitriol were titrated. Last corrected serum calcium level was 9.18 mg/dL. She was subsequently lost to follow-up. This case gives insight into severe symptomatic hypocalcemia from primary hypoparathyroidism attributed to HIV infection. We suggest that calcium levels should be closely monitored in patients with HIV infection.

1. Introduction

Endocrine involvement is frequent in HIV infected patients, although it rarely involves the parathyroid glands [1]. Hypocalcemia is an infrequent phenomenon in HIV infection and it is mostly attributed to Vitamin D deficiency, hypoalbuminemia, or pharmacotherapy. We report a rare case of severe symptomatic hypocalcemia from primary hypoparathyroidism attributed to HIV infection.

2. Case Presentation

A 54-year-old Caucasian female presented to our clinic with a two-year history of persistent hypocalcemia requiring multiple hospitalizations. Her symptoms included muscle cramps, tingling and perioral paresthesias. Her medical history was significant for HIV diagnosed four years ago, gastric bypass surgery done 15 years ago, hypertension, and COPD. She denied any history of prior neck surgery or radiation. She denied any history of hearing loss. She had no family history of autoimmune disease.

Her vital signs were stable with an unremarkable physical exam. Chvostek's and Trousseau's signs were negative. Pertinent medications included calcium carbonate, vitamin D3, calcitriol, atripla (efavirenz/emtricitabine/tenofovir disoproxil), hydrochlorothiazide, and inhaled budesonide/formoterol.

Laboratory testing showed total calcium of 5.7 mg/dL (normal range: 8.4-10.2 mg/dL), serum albumin 3.9 mg/dL, ionized calcium 2.7 mg/dL (normal range: 4.5-5.5 mg/dL), serum magnesium 1.7 mg/dL (normal range: 1.7-2.7 mg/dL), serum phosphate 6.3 mg/dL (normal range: 2.7-4.5 mg/dL), and intact PTH 7.6 pg/mL (normal range: 15-65 pg/mL). She had normal 25-hydroxy vitamin D 32 ng/mL (normal range: 30-100 ng/mL), 1,25 dihydroxy vitamin D 23 pg/mL (normal range: 18-72 pg/mL), TSH 1.2 μ IU/L (normal range:

Date	Corrected total calcium (normal range, 8.4–10.2 mg/dL)	Ionized calcium (normal range, 4.5-5.5 mg/dL)	Serum phosphate (normal range, 2.7-4.5 mg/dL)	Medications
11/2012	6.9	3.0	5.9	Calcitriol 0.25 mcg daily Total elemental calcium 1440 mg daily (as calcium carbonate 3600 mg daily in divided doses) Vitamin D 50,000 units weekly
12/2012	7.0	3.5	5.9	Calcitriol 0.25 mcg twice daily Total elemental calcium 2400 mg daily (as calcium carbonate 6000 mg daily in divided doses) Vitamin D 50,000 units weekly
3/2013	7.2	3.5	5.7	Calcitriol 0.25 mcg three times daily Total elemental calcium 1800 mg daily (as calcium carbonate 4500 mg daily in divided doses) Vitamin D 50,000 units weekly
6/2013	7.0	3.2	5.4	Calcitriol 0.5 mcg twice daily Total elemental calcium 2000 mg daily (as calcium carbonate 5000 mg daily in divided doses) Vitamin D 50,000 units weekly
8/2013	7.9	-	-	Calcitriol 0.5 mcg three times daily Total elemental calcium 3600 mg daily (as calcium carbonate 7500 mg daily and calcium citrate 2850 mg daily in divided doses) Vitamin D 50,000 units weekly
11/2013	9.2	4.8	-	Calcitriol 0.5 mcg three times daily Total elemental calcium 3800 mg daily (as calcium carbonate 7500 mg daily and calcium citrate 3800 mg daily in divided doses) Vitamin D 50,000 units weekly

TABLE 1: Clinical course showing laboratory studies and treatment regimen.

0.40-4.5 μ IU/L), and creatinine 0.98 mg/dL (normal range: 0.5 -1.1 mg/dL). Absolute CD4 count was 629 cells/ μ L (normal range: 185-2273 cells/ μ L) with undetectable HIV-1 RNA viral load.

She was diagnosed with primary hypoparathyroidism. A serum sample was tested for anti-calcium sensing receptor (CaSR) antibodies [2] and NALP5 antibodies [2] to rule out autoimmune hypoparathyroidism and it was found to be negative; the CaSR antibody index was 1.09 (normal range: 0.57-1.38; upper limit of normal, 1.73) and the NALP5 antibody index was 1.12 (normal range: 0.62-1.93; upper limit of normal, 2.17). During subsequent clinic visits, doses of calcium supplements and calcitriol were titrated and she was started on magnesium oxide. She required calcium carbonate 2500 mg three times per day, calcium citrate 1900 mg twice per day, and calcitriol 0.5 mcg three times per day (Table 1). Her last corrected serum calcium level was 9.18 mg/dL. She was considered for treatment with recombinant human PTH but subsequently she was lost to follow-up.

3. Discussion

Hypocalcemia is defined as low albumin corrected total serum calcium or low ionized serum calcium levels. It is a relatively common condition. Broadly, the causes of hypocalcemia are divided into disorders associated with low or high PTH levels, drugs, and hypomagnesemia [3], as shown in Table 2.

Increased prevalence of hypocalcemia has been reported in HIV positive individuals, but it was mostly related to vitamin D deficiency [4]. A retrospective review reported greater frequency of parathyroid hyperplasia in autopsy specimens of HIV infected African American patients, which could be result of high prevalence of vitamin D deficiency in HIV infected patients [5].

Other causes of hypocalcemia in HIV infected patients are attributed to hypoalbuminemia [6], medications like foscarnet [7] and Fanconi's syndrome related to antiretroviral medications [8]. Tenofovir can rarely cause hypocalcemia as part of Fanconi's syndrome, along with hypophosphatemia and normal or slightly elevated PTH levels [9].

Our patient had hypocalcemia, hyperphosphatemia with low PTH levels, consistent with primary hypoparathyroidism. With the absence of neck surgery and an unlikely autoimmune etiology (negative antibody testing, late onset, absence of family history, hearing loss, and associated conditions), HIV infection was considered as the principal etiology causing hypoparathyroidism leading to hypocalcemia. This has been very rarely reported in literature [10].

The cause of hypoparathyroidism in HIV infected individuals is thought to be related to impaired parathyroid hormone release and altered parathyroid function [11, 12].

Hypocalcemia associated with	Disorders Abnormal PTH synthesis; Abnormal parathyroid gland development; Post-surgical hypoparathyroidism; Autoimmune polyglandular syndrome type 1; Activating mutations of the calcium-sensing receptor; Infiltration of parathyroid gland; Radiation-induced hypoparathyroidism; HIV infection; Hungry bone syndrome		
Low PTH			
High PTH	Vitamin D deficiency or resistance; PTH resistance (pseudohypoparathyroidism); Loss of calcium in circulation (tumor lysis syndrome acute pancreatitis, sepsis, osteoblastic metastases, hyperphosphatemia); Renal disease		
Drugs	Inhibitors of bone resorption (bisphosphonates, calcitonin, denosumab); Cinacalcet; Calcium chelators (EDTA, citrate, phosphate); Foscarnet; Phenytoin; Fluoride poisoning		
Disorders of magnesium metabolism	Hypomagnesemia causing functional hypoparathyroidism		

TABLE 2: Pathogenesis and differential diagnosis of hypocalcemia.

Mechanisms explaining hypoparathyroidism in HIV infected patients are not well described. There is suggestion of expression of a CD4 like molecule by the parathyroid cells making them a potential target of HIV, leading to impaired PTH secretion [13].

Further, our patient was unique and challenging to manage due to requirement of high doses of calcium, calcitriol, and Vitamin D. It may be in part due to previous history of gastric bypass surgery which may impair calcium and Vitamin D absorption.

4. Conclusion

Although rare, primary hypoparathyroidism should be considered in the differential diagnosis of hypocalcemia in HIV infected patients. We suggest that calcium levels, PTH levels, and 25(OH) vitamin D levels should be monitored regularly in those patients.

Disclosure

The case abstract and poster was presented at the 23rd Annual American Association of Clinical Endocrinologists (AACE) meeting held in 2014.

Conflicts of Interest

The authors declare that there are no conflicts of interest regarding the publication of this paper.

References

- S. K. Grinspoon and J. P. Bilezikian, "HIV disease and the endocrine system," *The New England Journal of Medicine*, vol. 327, no. 19, pp. 1360–1365, 1992.
- [2] E. H. Kemp, M. Habibullah, N. Kluger et al., "Prevalence and clinical associations of calcium-sensing receptor and NALP5 autoantibodies in finnish APECED patients," *The Journal of*

Clinical Endocrinology & Metabolism, vol. 99, no. 3, pp. 1064–1071, 2014.

- [3] R. V. Thakker, "Hypocalcemia: Pathogenesis, differential diagnosis, and management," in *Primer on the Metabolic Bone Diseases and Disorders of Mineral Metabolism*, American Society of Bone and Mineral Research, Washington, DC, USA, 6th edition, 2006.
- [4] E. W. Kuehn, H. J. Anders, J. R. Bogner, J. Obermaier, F. D. Goebel, and D. Schlöndorff, "Hypocalcaemia in HIV infection and AIDS," *Journal of Internal Medicine*, vol. 245, no. 1, pp. 69–73, 1999.
- [5] R. Cherqaoui, K. M. M. Shakir, B. Shokrani, S. Madduri, F. Farhat, and V. Mody, "Histopathological changes of the thyroid and parathyroid glands in HIV-infected patients," *Journal of Thyroid Research*, vol. 2014, 2014.
- [6] M. A. Perazella and E. Brown, "Electrolyte and acid-base disorders associated with AIDS - An etiologic review," *Journal* of General Internal Medicine, vol. 9, no. 4, pp. 232–236, 1994.
- [7] M. A. Jacobson, J. G. Gambertoglio, F. T. Aweeka, D. M. Causey, and A. A. Portale, "Foscarnet-induced hypocalcemia and effects of foscarnet on calcium metabolism," *The Journal of Clinical Endocrinology & Metabolism*, vol. 72, no. 5, pp. 1130–1135, 1991.
- [8] K. E. Earle, T. Seneviratne, J. Shaker, and D. Shoback, "Fanconi's syndrome in HIV+ adults: Report of three cases and literature review," *Journal of Bone and Mineral Research*, vol. 19, no. 5, pp. 714–721, 2004.
- [9] D. Quimby and M. O. Brito, "Fanconi syndrome associated with use of tenofovir in HIV-infected patients: A case report and review of the literature," *The AIDS Reader*, vol. 15, no. 7, pp. 357– 364, 2005.
- [10] R. Lehmann, B. Leuzinger, and F. Salomon, "Symptomatic hypoparathyroidism in acquired immunodeficiency syndrome," *Hormone Research in Paediatrics*, vol. 42, no. 6, pp. 295–299, 1994.
- [11] P. Hellman, J. Albert, M. Gidlund et al., "Impaired Parathyroid Hormone Release in Human Immunodeficiency Virus Infection," *AIDS Research and Human Retroviruses*, vol. 10, no. 4, pp. 391–394, 1994.
- [12] P. Jaeger, S. Otto, R. F. Speck et al., "Altered parathyroid gland function in severely immunocompromised patients infected

with human immunodeficiency virus," *The Journal of Clinical Endocrinology & Metabolism*, vol. 79, no. 6, pp. 1701–1705, 1994.

[13] P. Hellman, A. Karlsson-Parra, L. Klareskog et al., "Expression and function of a CD4-like molecule in parathyroid tissue," *Surgery*, vol. 120, no. 6, pp. 985–992, 1996.



The Scientific World Journal

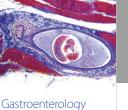

Research and Practice

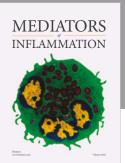



Disease Markers





Computational and Mathematical Methods in Medicine

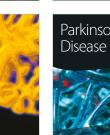

Behavioural Neurology







Research and Treatment





BioMed Research International

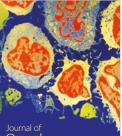

Journal of Oncology

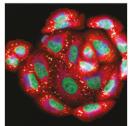

Oxidative Medicine and Cellular Longevity