

This is a repository copy of Extra-cellular expansion in the normal, non-infarcted myocardium is associated with worsening of regional myocardial function after acute myocardial infarction.

White Rose Research Online URL for this paper: http://eprints.whiterose.ac.uk/133652/

Version: Published Version

Article:

Garg, P orcid.org/0000-0002-5483-169X, Broadbent, D.A., Swoboda, P.P. et al. (14 more authors) (2017) Extra-cellular expansion in the normal, non-infarcted myocardium is associated with worsening of regional myocardial function after acute myocardial infarction. Journal of Cardiovascular Magnetic Resonance, 19 (1). 73.

https://doi.org/10.1186/s12968-017-0384-0

Reuse

This article is distributed under the terms of the Creative Commons Attribution (CC BY) licence. This licence allows you to distribute, remix, tweak, and build upon the work, even commercially, as long as you credit the authors for the original work. More information and the full terms of the licence here: https://creativecommons.org/licenses/

Takedown

If you consider content in White Rose Research Online to be in breach of UK law, please notify us by emailing eprints@whiterose.ac.uk including the URL of the record and the reason for the withdrawal request.



RESEARCH Open Access



Extra-cellular expansion in the normal, noninfarcted myocardium is associated with worsening of regional myocardial function after acute myocardial infarction

Pankaj Garg¹, David A. Broadbent^{1,2}, Peter P. Swoboda¹, James R.J. Foley¹, Graham J. Fent¹, Tarique A. Musa¹, David P. Ripley¹, Bara Erhayiem¹, Laura E. Dobson¹, Adam K. McDiarmid¹, Philip Haaf¹, Ananth Kidambi¹, Saul Crandon¹, Pei G. Chew¹, R. J. van der Geest³, John P. Greenwood¹ and Sven Plein^{1*}

Abstract

Background: Expansion of the myocardial extracellular volume (ECV) is a surrogate measure of focal/diffuse fibrosis and is an independent marker of prognosis in chronic heart disease. Changes in ECV may also occur after myocardial infarction, acutely because of oedema and in convalescence as part of ventricular remodelling. The objective of this study was to investigate changes in the pattern of distribution of regional (normal, infarcted and oedematous segments) and global left ventricular (LV) ECV using semi-automated methods early and late after reperfused ST-elevation myocardial infarction (STEMI).

Methods: Fifty patients underwent cardiovascular magnetic resonance (CMR) imaging acutely (24 h–72 h) and at convalescence (3 months). The CMR protocol included: cines, T2-weighted (T2 W) imaging, pre—/post-contrast T1-maps and LGE-imaging. Using T2 W and LGE imaging on acute scans, 16-segments of the LV were categorised as normal, oedema and infarct. 800 segments (16 per-patient) were analysed for changes in ECV and wall thickening (WT).

Results: From the acute studies, 325 (40.6%) segments were classified as normal, 246 (30.8%) segments as oedema and 229 (28.6%) segments as infarct. Segmental change in ECV between acute and follow-up studies (Δ ECV) was significantly different for normal, oedema and infarct segments (0.8 \pm 6.5%, -1.78 ± 9 %, -2.9 ± 10.9 %, respectively; P < 0.001). Normal segments which demonstrated deterioration in wall thickening at follow-up showed significantly increased Δ ECV compared with normal segments with preserved wall thickening at follow up (1.82 \pm 6.05% versus $-0.10 \pm$ 6.88%, P < 0.05).

Conclusion: Following reperfused STEMI, normal myocardium demonstrates subtle expansion of the extracellular volume at 3-month follow up. Segmental ECV expansion of normal myocardium is associated with worsening of contractile function.

Keywords: Acute myocardial infarction, CT and MRI, Cardiovascular imaging agents/techniques, Extracellular matrix

Dr. Stefan Neubaurer served as a Guest Editor for this manuscript.

¹Division of Biomedical Imaging, Leeds Institute of Cardiovascular and Metabolic Medicine (LICAMM) & Multidisciplinary Cardiovascular Research Centre, University of Leeds, Leeds LS2 9JT, UK

Full list of author information is available at the end of the article



^{*} Correspondence: S.Plein@leeds.ac.uk

Background

Following ST-elevation myocardial infarction (STEMI), even with immediate mechanical reperfusion therapy, 24–30% patients develop adverse left ventricular (LV) remodelling [1, 2]. LV remodelling is a predictor of heart failure, and hence is associated with morbidity and mortality. Post infarct, the acute loss of myocardial function results in an abrupt increase in LV loading conditions that induces a unique pattern of remodelling involving the normal (non-infarcted non-oedematous myocardium), oedematous (injured with oedematous myocardium) and infarcted myocardium [3].

The chronic phase of LV remodelling involves compensatory myocyte hypertrophy and alterations in ventricular geometry to distribute the increased wall stresses more evenly [4]. Early pre-clinical studies have speculated that the 'normal' non-infarcted myocardium also undergoes changes due to increased wall stress [5, 6]. There is limited evidence to support these concepts in humans. Additionally, it remains unknown if these changes in tissue composition of normal myocardium have any impact on regional contractility.

Cardiovascular magnetic resonance (CMR) offers comprehensive multi-parametric structural and functional assessment in patients with STEMI [7]. Using early gadolinium

enhancement (EGE) and late gadolinium enhancement (LGE) imaging, accurate assessment of infarct characteristics (infarct size, transmurality of scar, presence of microvascular obstruction and LV thrombus) can be made. T2-weighted (T2 W) imaging allows to diagnose and quantify the extent of myocardial oedema following acute ischaemic injury [8, 9]. Native T1-mapping can also detect acute ischaemia and combined with post contrast T1 mapping allows quantification of the extra-cellular volume (ECV) [10–13].

This study aimed to investigate whether ECV expansion of normal myocardium occurs after STEMI and whether it is associated with a reduction in contractile function between baseline and follow up assessment. We also sought to determine the baseline CMR parameters that are most strongly associated with segmental functional change at follow up.

Methods

Study population

Patients with acute STEMI were prospectively enrolled from a single UK tertiary centre. The study design is detailed in Fig. 1.

The inclusion criteria were as follows: patients with first time acute STEMI treated by primary percutaneous

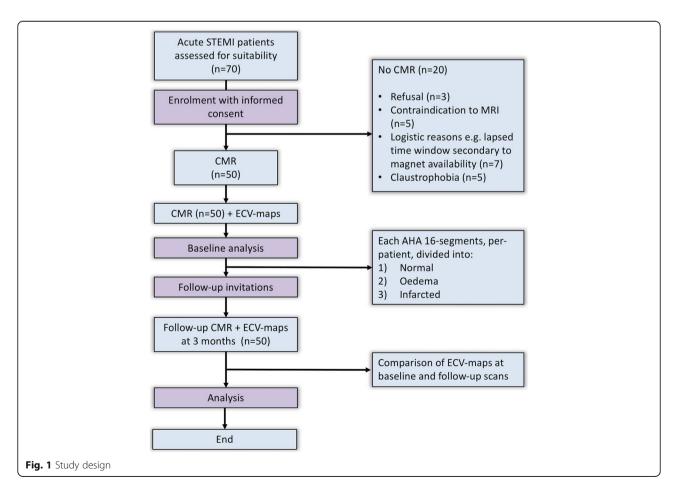

coronary intervention (PPCI) within 12-h of onset of chest pain. Acute STEMI was defined as per current international guidelines [14]. Exclusion criteria included: previous myocardial infaction, coronary artery bypass grafting, known cardiomyopathy, estimated glomerular filtration rate < 30 ml/min/1.73 m2, haemodynamic instability (requiring on-going intravenous therapy or respiratory support) and contraindication to CMR imaging. After revascularization, all patients received standard post-myocardial infarction secondary prevention therapy at the discretion of the treating physician, and were enrolled in a cardiac rehabilitation programme if they were deemed suitable [15].

Cardiac catheterization

Coronary angiography and revascularisation were performed in a standard fashion as per current best practice guidelines [15, 16]. TIMI flow grades were assessed visually as described previously following coronary angioplasty [17].

Cardiovascular magnetic resonance

All patients underwent CMR imaging at either 1.5 Tesla (Ingenia CV, Philips Healthcare, Best, The Netherlands) or 3.0 Tesla (Achieva TX, Philips Healthcare, Best, The Netherlands). The choice of field strength was arbitrary and was predominantly dictated by availability of the scanners. A dedicated cardiac phased array receiver coil was used (1.5 T: 24-channel equipped with d-stream; 3 T: 32-channel). Acute CMR imaging was scheduled within 72-h of the index presentation and patients were invited to attend for a further CMR study at 3-months follow-up. The same field strength scanners were used for respective patients as for the acute scans.

Image acquisition

Cine, T2 W-imaging, EGE and LGE imaging were performed in contiguous stacks of short-axis slices covering the entire LV for each acquisition. The same slice geometry, position and 10 mm slice thickness were used for all pulse sequences.

T1-maps acquisition

Native and post-contrast T1-maps were planned using the '3-of-5' approach [18]. Post-contrast T1-maps were timed at 15 min after contrast administration and LGE-imaging was performed at 16–20 min.

Image analysis

For each pulse sequence, images with artefact were repeated until any artefact was removed or minimized. The highest quality images were used for analysis. Cine, T2 W-images, EGE-images and LGE-images were evaluated offline using MASS research software (Version

2016EXP, Leiden University Medical Centre, Leiden, The Netherlands).

Basic CMR image analysis, T1-maps quality assurance checks, pulse sequence parameters and imaging protocol are described in the online Additional file 1.

Categorising of left ventricular segments

Sixteen segments of the LV excluding the apex, adapted from the 17 segments of the American Heart Association (AHA) model [19], were visually assessed on acute CMR scans and labelled as 1) normal segment (no oedema on T2 W-imaging and no infarct on LGE-imaging), 2) oedema segment (predominantly oedema on T2 W-imaging with no infarct on LGE-imaging 3) infarct segment (presence of any infarction on LGE-imaging with/without oedema on T2 W-imaging).

Myocardial wall thickening analysis

Segmental myocardial systolic wall thickening (WT) analysis was performed for each slice based on endo- and epicardial contours. For each segment, end-diastolic and end-systolic wall thickness (EDWT and ESWT, respectively [mm]) were recorded as per previously published literature [20]. This method has demonstrated high intra-inter-observer agreement [21]. Myocardial systolic segmental WT ([mm]) was calculated as absolute change in EDWT and ESWT. For each LV segment, delta change of WT was derived. Functional improvement of segments was defined as positive delta change of WT from baseline to follow-up and vice versa. Additionally, radial strain was computed using endo-/epi- cardial contours through-out the complete cardiac cycle as per previously described methods [22].

Extracellular volume map analysis

ECV maps were generated for the 3 slices (base, mid and apex) from pre-/post-contrast T1-maps and haematocrit as per the standard techniques [10]. The endocardial and epicardial contours were outlined to define myocardium in the 3 slices. Microvascular obstruction (MVO) contours were imported from EGE imaging. Mean ECV values were generated for each segment of the 16 segments excluding the MVO in the infarct zone. Left ventricular global ECV was calculated by multiplication of the averaged per-patient ECV values (for all the 16 segments) and indexed LV end-diastolic volume (LVEDV). Similarly, left ventricular myocyte cell volume was calculated by using the previously published formula: (1-global ECV)*(indexed LVEDV) [23]. For each patient, mean ECV values for different types of segments (normal, oedema and infarct) were generated on both acute and follow-up studies. For each patient, increase or decrease of ECV of all non-infarcted, healthy myocardium was defined as the change in the mean ECV of all

segments and this was investigated for its association with patient characteristics (Table 1).

Adverse LV remodelling was defined as an absolute increase of LV end-systolic volumes >15% at 3 months follow-up [24, 25].

Intra-/inter-observer segmental ECV assessment

For intra-/inter-observer assessments, 48 segments were selected from three randomly chosen scans. To test the inter-observer reliability of segmental ECV values, two blinded observers carried out independent segmentation of ECV-maps (PG and SC) in these segments. To test intra-observer reliability, one observer (PG) undertook a second blinded analysis after three months.

Statistical analysis

Statistical analysis was performed using SPSS® Statistics 21.0 (International Business Machines, Inc., Chicago, Illinois, USA). Normality of quantitative data was established using the Shapiro-Wilk test. Normally distributed continuous variables are expressed as mean ± SD and nonnormally distributed are expressed as median (25th-75th quartile ranges). Demographic comparisons between patients with rise and fall of ECV at follow-up, in the normal myocardial segments, were performed with an independent samples t-test for normally distributed variables and by Mann-Whitney independent t-test for not normally distributed. For paired comparison in Table 2, Wilcoxon test was used. A repeated-measures analysis of variance (ANOVA) was performed on demographic and global ECV (rise/fall) at follow-up. Linear regression was used to investigate which baseline study parameter was most strongly associated with number of segments with functional recovery at follow-up. Univariate analysis was performed for each variable separately. Step-wise multivariate linear regression was used for parameters with statistical significance from oneway analysis (p < 0.1). Intra-/inter-observer agreement was assessed by investigating the coefficient of variability (CV), concordance correlation coefficient (CCC), precision and accuracy. All statistical tests were 2-tailed; p values <0.05 were considered significant.

Sample size calculations

We used data of remote zone ECV from published literature using to inform the sample size calculations for this study. In a previous study, delta remote zone ECV in patients with/without adverse LV remodelling were: $0.9 \pm 2.2\%$ (with adverse LV remodelling, n=8) versus $0.9 \pm 0.9\%$ (without adverse LV remodelling, n=32) [26]. Using these data, as per the mean comparison method described by Machin et al., 295 normal segments were needed to investigate functional changes. [27]. Presuming 40% of myocardium is normal post STEMI, the study thus needed

to recruit at least 46 patients to give a power of 80% at an alpha of 0.05.

Results

Patient characteristics

Seventy patients were considered for inclusion, of which 50 had baseline and follow-up CMR (Fig. 1). Acute scans were performed at a median of 48 h after the index presentation. 32 patients had CMR at 1.5 Tesla and 18 patients had CMR at 3 Tesla. All 50 patients were included in the statistical analysis. Clinical and patient demographics are detailed in Table 1.

Per-patient analysis

Patients were categorised into two groups depending on the rise/fall of normal myocardial ECV between baseline and follow-up studies (Table 1). Twenty-eight patients (56%) demonstrated an increase in average normal myocardial ECV at follow-up when compared to acute ECV. No significant differences were seen in baseline demographics between the two groups of patients with a rise or fall of delta-ECV. Patients with triple vessel disease were more prevalent in the group that showed a rise in ECV in normal segments (1 patient versus 7 patients, P = 0.05). There were no differences relating to the field strength of the scanner that was use and the 3 T patients, 10 patients (55.6%) demonstrated ECV expansion in normal myocardial versus 18 (56.2%) on the 1.5 T (P = 0.96 for comparison of 3 T and 1.5 T). LV mass reduced significantly from baseline to follow-up, but global ECV and myocyte cell volume showed no significant change (Table 2).

Per-segment analysis

800 segments were analysed acutely and at follow-up. From the acute studies, 325 (40.6%) segments were classified as normal, 246 (30.8%) segments were classified as oedema and 229 (28.6%) segments were classified as infarct segments. Myocardial oedema was only seen in the peri-infarct zone of the culprit vessel.

Intra-/inter-observer checks for segmental ECV

For the 48 segments which were analysed, intra-observer CV was 6%, with excellent CCC (0.94, 95% CI 0.90–97), high precision (0.95) and accuracy (0.99). For the inter-observer analysis, CV was 7%, with good CCC (0.92, 95% CI 0.87–95) and high precision (0.93) and accuracy (0.99).

Pattern of ECV change

Oedema and infarct segments demonstrated significant reductions in ECV at follow-up (Table 2). Conversely, there was a smaller but statistically significant rise in the ECV of normal myocardium at follow-up (P = 0.03).

Segmental change in ECV between acute and followup studies was significantly different for normal, oedema

Table 1 Clinical and angiographic characteristics in patients with change of normal segment ECV per-patient between acute and follow-up scan

	Normal segment ECV \downarrow ($n = 22$)		Normal segment ECV \uparrow ($n = 28$)		
	Mean/Median/Count	SD/ 25%-75%/%	Mean/Median/Count	SD/25%-75%/%	<i>p</i> -value
Patient Demographics					
Age, yrs	60	11	58	11	0.39
Sex (Male) ^c	20	40	22	44	0.24
Smoker ^c	14	28	16	32	0.65
Hypertension ^c	5	10	3	6	0.25
Hyperlipidaemia ^c	9	18	8	16	0.37
Diabetes Mellitus ^c	4	8	2	4	0.24
Stroke ^c	1	2	0	0	0.26
Presenting Characteristics					
Systolic Blood Pressure, mmHg	137	24	134	36	0.88
Heart rate, beats/min	73	14	74	16	0.95
Time from onset of CP to reperfusion, min ^c	261	158–454	222	149–344	0.43
Heart Failure Killip Class ^a					
lc	20	40	26	52	0.80
ll ^c	1	2	2	4	0.70
III-IV ^c	1	2	0	0	0.26
Ventricular fibrillation at presentation ^c	0	0	3	6	0.11
Angiographic Characteristics					
Number of diseased arteries ^b					
Single vessel disease ^c	16	30	16	32	0.26
Two vessel disease ^c	5	10	5	10	0.67
Three vessel disease ^c	1	2	7	14	0.05
Culprit Vessel					
Left main stem ^c	0	0	1	2	0.37
Left anterior descending ^c	14	28	15	30	0.48
Left circumflex ^c	2	4	2	4	0.80
Right coronary ^c	6	12	11	22	0.38
QRS duration, msec ^c	90	86–110	94	82-100	0.86
TIMI coronary flow pre-PCI (<2) ^c	18	36	26	52	0.15
TIMI coronary flow post-PCI (<3) ^c	2	4	2	4	0.77
Laboratory results					
White blood cells ^c , ×10 ⁹ /l	11	10–15	11	10–13	0.86
Estimated Glomerular Filtration Rate $^{\rm c}$, ml/min/1.73m $^{\rm 2}$	88	77–90	90	78–90	0.47
Creatine kinase ^c , U/I	1493	786–2400	1584	867–2570	0.75
Troponin ^c ,	50,000	16,441-50,000	50,000	48,335-50,000	0.34
HBA1c ^c , mmol/mol	41	36–44	40	36–44	0.77

Table 1 Clinical and angiographic characteristics in patients with change of normal segment ECV per-patient between acute and follow-up scan (Continued)

Infarct characteristics					
Infarct size, volume in %	30	17	26	12	0.42
Area at risk, volume in %	49	19	46	17	0.46
Presence of Microvascular Obstruction (MVO)	13	59	16	57	0.89

^aKillip classification of heart failure after acute myocardial infarction: class I = no heart failure; class II = pulmonary rales or crepitations, a third heart sound, and elevated jugular venous pressure; class III = acute pulmonary edema; and class IV = cardiogenic shock

and infarct segments (0.8 \pm 6.5% versus $-1.78 \pm 9\%$ or $-2.9 \pm 10.9\%$; P < 0.001) (Fig. 2).

Temporal changes in normal segmental ECV did not demonstrate any significant association with number of >50% transmural scar segments (Fig. 3).

Segmental ECV and WT

Acute segmental ECV demonstrated significant correlation to both acute segmental WT (P < 0.0001) and to follow-up segmental WT (P < 0.0001) (Table 3). There was a significant increase in Δ ECV in normal segments which

Table 2 Baseline and follow-up CMR parameters

	Acute CMR	Acute CMR		Follow-up CMR	
	Median	25%–75% quartiles	Median	25%–75% quartiles	
Baseline CMR characteristics					
LVEDVi, ml/m2	79.1	71–87	80.45	70–89	0.41
LVESVi, ml/m2	42	36–50	38.7	31–47	0.02
LV MASSi, grams/m2	55.45	48–64	48.55	43–55	< 0.0001
EF, %	45.65	36–51	52.35	43–59	< 0.0001
IS, volume in %	23.9	17–38	13.75	9–27	< 0.0001
Segmental myocardial tissue composit	ion and function				
	Median	25% - 75% Quartiles	Median	25% - 75% Quartiles	
Normal ECV, % (<i>n</i> = 325)	27.5	24.8–3 0.5	27.7	25.2–32	0.03
Oedema ECV, % (n = 246)	34	29–39.3	32	28–37	0.0002
Infarct ECV, % (n = 229)	44	37.4–49	41	33.6–46	<0.0001
Normal WT (mm) $(n = 325)$	3.7	2.7–4.8	3.8	2.0–4.7	0.81
Oedema WT (mm) $(n = 246)$	2.9	1.8–4.3	3.3	2.4–4.3	0.02
Infarct WT (mm) $(n = 229)$	1.6	0.47-2.8	2.4	1.1–3.6	<0.0001
Normal EDT (mm)	7.3	6–8	6.7	6–7.5	< 0.0001
Oedema EDT (mm)	ema EDT (mm) 7.4		6.5	5–7.6	< 0.0001
Infarct EDT (mm)	7.9	7–9	6.4	56–7.6	< 0.0001
Global myocardial tissue composition					
Total LV myocyte volume, mL/m2	51.2	45.7–57.4	53.6	46.3–61	0.14
Total LV extracellular matrix, ml/m2	25.8	22.7–32.8	26.1	21.8-32.8	0.68

LV measurements are indexed to body surface area (BSA), infarct volumes are unindexed. LVEDVi = Left ventricular end-diastolic volume (indexed), LVESVi = Left ventricular end-systolic volume (indexed), LVMi = Left ventricular mass (indexed), RS = peak systolic radial strain (%)

aWilcoxon test (paired samples)

^bMulti-vessel coronary artery disease was defined according to the number of stenoses of at least 50% of the reference vessel diameter by visual assessment and whether or not there was left main stem involvement

Abbreviations: BMI = body mass index; CMR = cardiac magnetic resonance; CP = chest pain; ECV = extracellular volume; HBA1c = glycated haemoglobin; PCI = percutaneous coronary intervention; STEMI = ST-segment elevation myocardial infarction; TIMI = Thrombolysis In Myocardial Infarction

CNOn-normally distributed

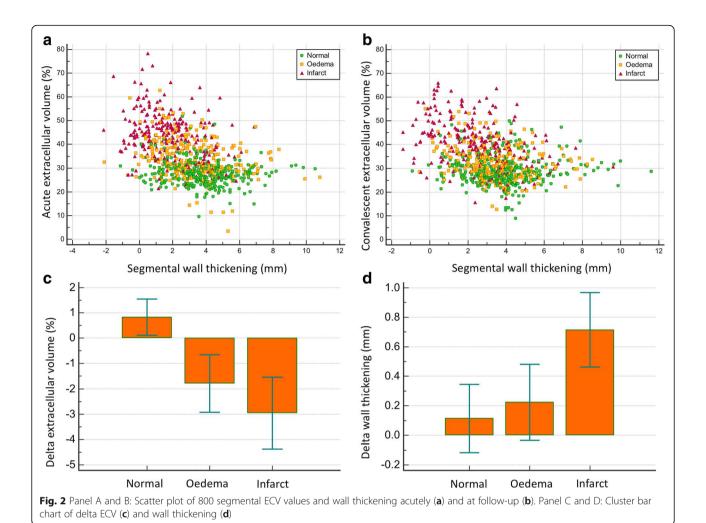

18 15 normal myocardial segments per-patient 10 Average delta ECV (%) in 5 0 -5 Kruskal-Wallis test = 0.78 Jonckheere-Terpstra trend test = 0.3 -15 2 0 3 5 8 4 6 Number of >50% transmural infarct segments per-patient

Fig. 3 Cluster bar chart of delta ECV change in 800 segments divided into two categories: segments with functional deterioration and functional improvement. Error bars represent standard deviation

Table 3 Segmental function and extracellular volume (ECV) results

Left Ventricular Se	egmental Function (8	00 segments)						
	Acute WT				Follow-up	WT		
	Spearman rank correlation coefficient			P-value	Spearman rank correlation coefficient			P-value
Acute ECV		-0.46		< 0.0001	-0.32		< 0.0001	
Follow-up ECV		-0.34 Function Deteriorated		< 0.0001	-0.35	-0.35		
					Function Improved			
		Mean	SD	n (%)	Mean	SD	n (%)	
Delta ECV ^a (%)	Normal	1.82	6.05	158 (19.8)	-0.10	6.88	167 (20.9)	P < 0.05
	Oedematous	0.12	8.72	107 (13.4)	-3.25	9.05	139 (17.4)	P < 0.05
	Infarct	-0.34	9.35	80 (10.0)	-4.36	11.42	149 (18.6)	P < 0.05

^aTests are adjusted for all pairwise comparisons within a row of each innermost sub-table using the Bonferroni correction

demonstrated deterioration in wall thickening (Table 3, Fig. 4). For the oedema and infarct segments, Δ ECV was significantly different (less or no improvement) in segments with a decrease in wall thickening versus segments that demonstrated improvement in wall thickening (P < 0.05, Table 3, Fig. 5). All segments with functional improvement showed a reduction in follow-up ECV. The percentage of "normal" myocardial segments that demonstrated functional improvement and greater than normal acute baseline ECV (>28%) was not significantly different to "normal" segments with no functional recovery (54% versus 53%, P = 0.33).

Peak systolic radial strain results are detailed in the online 'Supplementary material'. Acute ECV of the normal, oedema and infarct segments demonstrated

an inverse relation to final follow-up radial strain (Fig. 6).

By univariable analysis of all demographic and CMR parameters, acute oedema and infarct segment ECVs demonstrated association to number of segments (perpatient) that had improvement in function (Table 4). On multivariable linear regression analysis, infarct ECV was most strongly associated with number of segments with functional improvement (beta = 0.4, P = 0.037).

Adverse LV remodelling

Acute myocardial ECV of normal segments was significantly higher in patients who demonstrated adverse LV remodelling (P = 0.04) (Table 5). Infarct and oedema

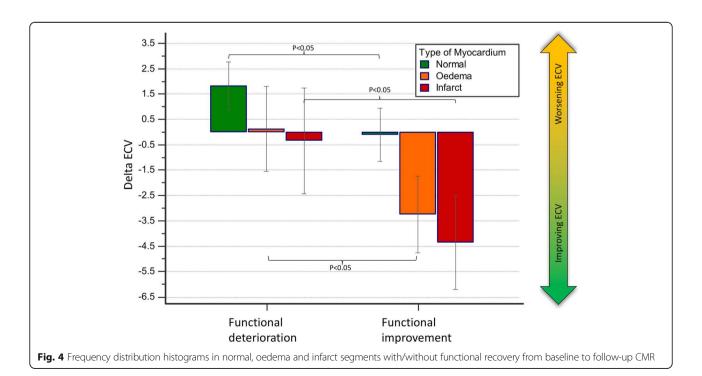

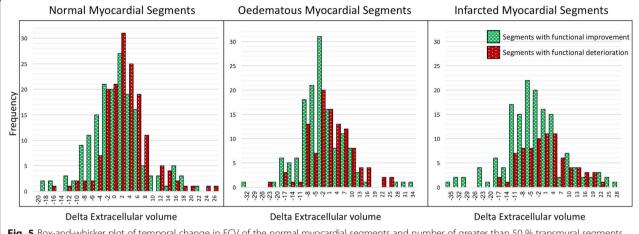

Fig. 5 Box-and-whisker plot of temporal change in ECV of the normal myocardial segments and number of greater than 50 % transmural segments per patient

acute ECV did not demonstrate a difference depending on the presence of adverse LV remodelling at follow-up.

Discussion

The present study demonstrates that 1) in reperfused STEMI, normal myocardial segments show a subtle expansion of the ECV between baseline and 3 month follow-up; 2) conversely, oedematous and infarcted segments show a significant reduction in ECV at follow up; 3) normal segments that demonstrate deterioration in

segmental function at follow-up show a substantial increase in delta-ECV from baseline to follow up; 4) acute infarct ECV demonstrates the best association with the number of segments with functional recovery (Fig. 3) and 5) high acute normal myocardial segmental ECV is associated with adverse LV remodelling at follow-up.

Previous studies have already shown that ECV is raised in 'remote' myocardium in acute STEMI [26, 28]. Remote myocardium is defined as the AHA segment 180degrees from the infarct territory with normal motion

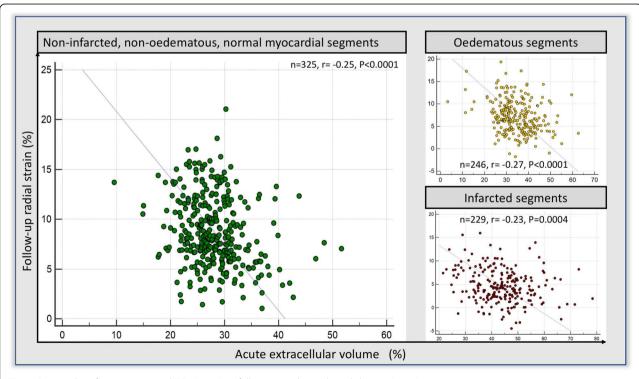

Fig. 6 Scatter-plot of acute segmental ECV (x-axis) to follow-up peak systolic radial strain (y-axis)

Table 4 Linear regression of baseline patient parameters to number of myocardial segments with improved function at follow-up study

	Univariate	Multivariate	Beta
	P-Value	P-Value	
Age	0.11		
Sex	0.99		
Diabetes Mellitus	0.57		
Hypertension	0.69		
Smoker	0.53		
Time from onset of CP to reperfusion	0.93		
Killip Class I	0.76		
Killip Class II	0.85		
Killip Class III-IV	0.79		
Left main stem disease	0.14		
1-vessel disease	0.48		
2-vessel disease	0.67		
3-vessel disease	0.87		
TIMI flow pre-intervention	0.47		
TIMI flow post intervention	0.47		
LVEDV	0.74		
LVESV	0.76		
LV Mass	0.39		
LV ejection fraction	0.51		
Stroke volume	0.43		
Infarct size	0.57		
Area at risk (AAR)	0.18		
Acute non-infarcted normal myocardial ECV	0.89		
Acute AAR ECV	0.05	0.32	
Acute Infarct ECV	0.04	0.037	0.29

and no LGE [26, 28]. In the present study, we chose to assess all segments that did not have evidence of oedema or infarction and in order to avoid misinterpretation with the standard definition of 'remote' myocardium, defined these as 'normal' segments. Carberry et al.

Table 5 Association of acute myocardial ECV to adverse LV remodelling

LV AVR -ve	LV AVR + ve	<i>P</i> -value
40	10	
27.9 ± 3	30.4 ± 3.6	0.04
43 ± 8	42 ± 6	0.61
35.1 ± 6	33.3 ± 4	0.41
	40 27.9 ± 3 43 ± 8	40 10 27.9 ± 3 30.4 ± 3.6 43 ± 8 42 ± 6

demonstrated that acute remote zone ECV post STEMI is associated with certain baseline patient characteristics (male gender, body mass index and history of diabetes) [28]. They also showed that the remote zone ECV was associated with the level of baseline N-terminal pro btype natriuretic peptide (NT-proBNP). In our study the number of patients with angiographic triple vessel disease was marginally higher in patients with increased normal myocardial ECV when compared to patients with 0-/1-/2-vessel disease (Table 1, P = 0.05). We speculate that in triple vessel disease, coronary steal may reduce flow in non-culprit vessels due to better flow down the revascularised culprit vessel, which may cause adverse tissue level remodelling [29-31]. Other possible mechanisms which influence non-infarcted myocardium include increased loading conditions secondary to infarct characteristics. For example, Litwin et al.'s pre-clinical work demonstrated that the extra-cellular matrix of the non-infarcted normal myocardium undergoes expansion mainly due to increased wall stresses [6].

Associations of segmental ECV and segmental and global function have been studied previously [26, 32, 33]. Collins et al. demonstrated that the segmental extent of fibrosis is associated with segmental function in non-ischaemic cardiomyopathy [33]. Additionally, they demonstrated that this linear association was still relevant in patients with preserved global function and in patients with no late gadolinium enhancement. Our study has now shown that mean ECV is also associated with segmental function in patients with acute STEMI. Bulluck et al. demonstrated that mean segmental ECV in the remote myocardium is raised acutely post STEMI (18). Their mean segmental remote myocardial ECV values are comparable to the present study's 'normal' myocardial segment ECV (27.9 \pm 2.1%).

Remote (defined as normal myocardium in this study) myocardial dysfunction after STEMI is considered the main reason why some patients demonstrate function loss that is disproportionate to infarct size [30, 34]. Bogaert et al. demonstrated that remote myocardial dysfunction contributes significantly to the loss in global ventricular function. The present study confirms that normal myocardium with no obvious oedema or infarction can also be affected by functional loss measured by either LV wall thickening or radial strain. Additionally, this study further shows that normal myocardial segments after acute MI which demonstrate dysfunction also have significant extracellular matrix expansion. This could be explained by increased reactive fibrosis during the proliferative and maturation phase of remodelling, in the extracellular matrix of the normal myocardial segments, mainly due to higher wall shear stresses [35].

A recent study from our group demonstrated that acute 'infarct zone' ECV is predictive of regional and global LV functional recovery, and adds prognostic value over LGE

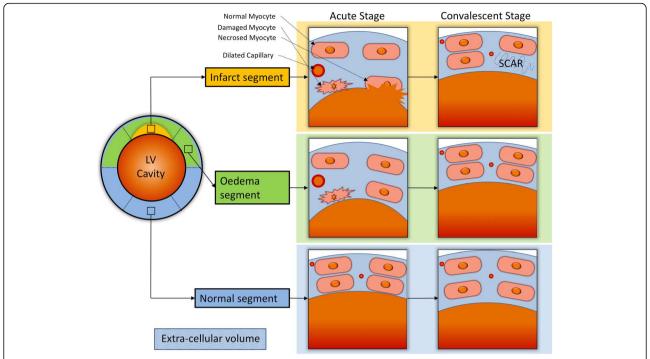

Fig. 7 Illustration to demonstrate changes in tissue composition post-acute reperfused myocardial infarction. The infarcted myocardial segments demonstrate reduction in overall ECV on follow-up as the damaged myocytes recover function even in the presence of scar. This leads to some function improvement in these infarcted segments. The oedema segments demonstrate significant reduction in ECV as the water content of extracellular matrix falls. Oedema segments also demonstrate significant improvement in function. The normal segments undergo physiological adaptation with involves increase in extracellular volume. This is likely to be the result of overall left ventricular remodelling

[36]. Particularly for infarcts with higher transmural extent, acute infarct ECV was an additional predictor of functional recovery that can complement transmural infarct extent by LGE. In addition to these previously reported findings, we have now shown that acute infarct mean segmental ECV correlates with segmental functional recovery at follow-up and that a reduction in ECV in infarct segments is associated with improvement in regional function at follow-up.

This is the first in-vivo study that reports longitudinal changes in segmental ECV in non-infarcted normal, oedema and infarcted LV segments. Our data suggest that non-oedematous, non-infarcted normal LV myocardium undergoes remodelling with a subtle expansion of the extracellular matrix (Fig. 7). In particular, normal myocardial segments which demonstrate myocardial functional loss at follow-up have an increase in ECV.

Limitations

Of 70 patients that underwent initial screening for recruitment only 50 patients underwent the entire protocol possibly introducing an element of selection bias. However, in a clinical study of acutely ill patients, exclusion or drop out of patients is common and our exclusion rate is within that reported in similar previous reports [9, 37]. There were other caveats to the present

study: firstly, segments specifically classified as infarct also conceivably had oedema, which may have altered the results for respective segments. An important limitation of T1-mapping for clinical application is possible partial volume contamination from blood. Nevertheless, MOLLI sequences used in the present study, have been shown to be precise and reproducible [38]. The results of this study may be influenced by the tethering and local interaction of "adjacent" (to peri-infarct zone) normal myocardium. Changes in the adjacent normal myocardium may demonstrate a different pattern of temporal changes when compared to remote myocardium.

Conclusion

This study suggests that following reperfused STEMI, the 'normal' LV myocardium undergoes remodelling with a subtle expansion of the extracellular matrix. In particular, normal segments which have functional loss demonstrate significant expansion of the extracellular space. Additionally, acute myocardial ECV of normal segments was significantly higher in patients who experienced adverse LV remodelling. Myocardial segments with oedema and infarction demonstrate significant reduction in ECV.

Additional file

Additional file 1: Detailed methods. Comprehensive additional information on the basic CMR image analysis, T1-maps quality assurance checks, pulse sequence parameters and imaging protocol. (PDF 76 kb)

Abbreviations

AHA: American Heart Association; ANOVA: a repeated-measures analysis of variance; CCC: concordance correlation coefficient; CMR: cardiovascular magnetic resonance; CV: coefficient of variability; ECV: extracellular volume; EDWT: end-diastolic wall thickness; EGE: early gadolinium enhancement; ESWT: end-systolic wall thickness; LGE: late gadolinium enhancement; LV: left ventricle/left ventricular; LVEDV: left ventricular end-distolic volume; MVO: microvascular obstruction; NT-proBNP: N-terminal pro b-type natriuretic peptide; PPCI: primary percutaneous coronary intervention; STEMI: ST-elevation myocardial infarction; T2 W: T2-weighted; TIMI: Thrombolysis In Myocardial Infarction; WT: wall thickening

Acknowledgements

S.P. was funded by a British Heart Foundation fellowship (FS/10/62/28409) and by a British Heart Foundation chair (CH/16/2/32089). We thank Gavin Bainbridge, Caroline Richmond, Margaret Saysell and Petra Bijsterveld for their assistance in recruiting and collecting data for this study.

Ethical approval and consent to participate

The study protocol was approved by the National Research Ethics Service (12/YH/0169) and complied with the Declaration of Helsinki. All patients recruited in the study gave written informed consent.

Funding

This work was supported by the British Heart Foundation [FS/10/62/28409 and CH/16/2/32089to S.P.].

Availability of data and materials

The datasets used and/or analysed during the current study are available from the corresponding author on reasonable request.

Authors' contributions

PG was involved in recruitment, CMR analysis, statistics and drafted the study manuscript. DAB developed CMR protocol for the study. PPS, JRJF, GJF, TAM, DPR, BE, LED, AKM, PH, PGC and AK were major contributors in writing the manuscript. SC did CMR and basic statistical analysis. RJvG contributed substantially in smooth running of the core lab at Leiden (LUMC) and automated analysis. JPG and SP provided senior review of the final drafted manuscript. All authors read and approved the final manuscript and agreed to be accountable for all aspects of the work.

Consent for publication

All patients gave written informed consent before randomization.

Competing interests

The authors declare that they have no competing interests.

Publisher's Note

Springer Nature remains neutral with regard to jurisdictional claims in published maps and institutional affiliations.

Author details

¹Division of Biomedical Imaging, Leeds Institute of Cardiovascular and Metabolic Medicine (LICAMM) & Multidisciplinary Cardiovascular Research Centre, University of Leeds, Leeds LS2 9JT, UK. ²Medical Physics and Engineering, Leeds Teaching Hospitals NHS Trust, Leeds, UK. ³Division of Image Processing, Leiden University Medical Centre, Leiden, The Netherlands.

Received: 17 May 2017 Accepted: 29 August 2017 Published online: 25 September 2017

References

- Galli A, Lombardi F. Postinfarct Left Ventricular Remodelling: A Prevailing Cause of Heart Failure. Cardiol. Res. Pract. [Internet]. Hindawi Publishing Corporation; 2016 [cited 2016 Nov 20];2016:1–12 Available from: http://www.hindawi.com/journals/crp/2016/2579832/
- Velagaleti RS, Pencina MJ, Murabito JM, Wang TJ, Parikh NI, D'Agostino RB, et al. Long-term trends in the incidence of heart failure after myocardial infarction. Circulation [Internet]. 2008 [cited 2016 Nov 20];118:2057–2062. Available from: http://www.ncbi.nlm.nih.gov/pubmed/18955667.
- Sutton MGSJ, Sharpe N. Left ventricular remodeling after myocardial infarction. Circulation. 2000;101
- Konstam MA, Kramer DG, Patel AR, Maron MS, Udelson JE. Left ventricular remodeling in heart failure: current concepts in clinical significance and assessment. JACC. Cardiovasc Imaging. [Internet]. 2011 [cited 2016 Nov 20]; 4:98–108. Available from: http://www.ncbi.nlm.nih.gov/pubmed/21232712.
- Pfeffer MA, Braunwald E. Ventricular remodeling after myocardial infarction. Experimental observations and clinical implications. Circulation [Internet]. 1990 [cited 2016 Sep 23];81:1161–1172. Available from: http://www.ncbi.nlm.nih.gov/pubmed/2138525.
- Litwin SE, Litwin CM, Raya TE, Warner AL, Goldman S. Contractility and stiffness of noninfarcted myocardium after coronary ligation in rats. Effects of chronic angiotensin converting enzyme inhibition. Circulation. 1991 [cited 2016 Nov 20];83:1028–1037. Available from: http://www.ncbi.nlm.nih. gov/pubmed/1999008.
- Garg P, Underwood SR, Senior R, Greenwood JP, Plein S. Noninvasive cardiac imaging in suspected acute coronary syndrome. Nat. Rev. Cardiol. [Internet]. 2016 [cited 2017 Feb 11];13:266–275. Available from: http://www.ncbi.nlm.nih.gov/pubmed/26911331.
- Garg P, Kidambi A, Swoboda PP, Foley JRJ, Musa TA, Ripley DP, et al. The role of left ventricular deformation in the assessment of microvascular obstruction and intramyocardial haemorrhage. Int. J. Cardiovasc Imaging. Springer Netherlands; 2016 [cited 2016 Nov 6];1–10 Available from: http:// link.springer.com/10.1007/s10554-016-1006-x
- Garg P, Kidambi A, Foley JRJ, Musa T Al, Ripley DP, Swoboda PP, et al. Ventricular longitudinal function is associated with microvascular obstruction and intramyocardial haemorrhage. Open Hear. British Cardiovascular Society; 2016 [cited 2016 may 18];3:e000337. Available from: http://www.ncbi.nlm.nih.gov/pubmed/27175286.
- Moon JC, Messroghli DR, Kellman P, Piechnik SK, Robson MD, Ugander M, et al. Myocardial T1 mapping and extracellular volume quantification: a Society for Cardiovascular Magnetic Resonance (SCMR) and CMR Working Group of the European Society of Cardiology consensus statement. J. Cardiovasc. Magn. Reson. [Internet]. BioMed Central; 2013 [cited 2016 Feb 27];15:92 Available from: http://www.pubmedcentral.nih.gov/articlerender.fcgi?artid= 3854458&tool=pmcentrez&rendertype=abstract
- Kellman P, Wilson JR, Xue H, Ugander M, Arai AE. Extracellular volume fraction mapping in the myocardium, part 1: evaluation of an automated method. J. Cardiovasc. Magn. Reson. [Internet]. 2012 [cited 2016 Nov 20];14: 63 Available from: http://jcmr-online.biomedcentral.com/articles/10.1186/ 1532-429X-14-63
- Kellman P, Wilson JR, Xue H, Bandettini WP, Shanbhag SM, Druey KM, et al. Extracellular volume fraction mapping in the myocardium, part 2: initial clinical experience. J. Cardiovasc. Magn. Reson. [Internet]. 2012 [cited 2014 Sep 27];14:64 Available from: http://www.jcmr-online.com/content/14/1/63
- Garg P, Broadbent DA, Swoboda PP, Foley JRJ, Fent GJ, Musa TA, et al. Acute Infarct Extracellular Volume Mapping to Quantify Myocardial Area at Risk and Chronic Infarct Size on Cardiovascular Magnetic Resonance ImagingCLINICAL PERSPECTIVE. Circ. Cardiovasc. Imaging [Internet]. 2017 [cited 2017 Jul 22];10: e006182. Available from: http://www.ncbi.nlm.nih.gov/pubmed/28674085.
- Thygesen K, Alpert JS, Jaffe AS, Simoons ML, Chaitman BR, White HD, et al. Third universal definition of myocardial infarction. J. Am. Coll. Cardiol. [Internet]. 2012 [cited 2014 Nov 10];60:1581–1598. Available from: http://www.ncbi.nlm.nih.gov/pubmed/22958960.
- Steg PG, James SK, Atar D, Badano LP, Blömstrom-Lundqvist C, Borger MA, et al. ESC Guidelines for the management of acute myocardial infarction in patients presenting with ST-segment elevation. Eur. Heart J. [Internet]. 2012 [cited 2014 Jul 9];33:2569–2619. Available from: http://www.ncbi.nlm.nih. gov/pubmed/22922416.

- 16. Levine GN, Bates ER, Bittl JA, Brindis RG, Fihn SD, Fleisher LA, et al. 2016 ACC/AHA Guideline Focused Update on Duration of Dual Antiplatelet Therapy in Patients With Coronary Artery Disease: A Report of the American College of Cardiology/American Heart Association Task Force on Clinical Practice Guidelines: An Update of the. Circulation [Internet]. 2016 [cited 2016 Apr 8];134:e123–e155 Available from: http://circahajournals.org/lookup/doi/10.1161/CIR.000000000000000404
- The Thrombolysis in Myocardial Infarction (TIMI) trial. Phase I findings. TIMI Study Group. N. Engl. J. Med. [Internet]. 1985 [cited 2015 Dec 25];312:932– 936. Available from: http://www.ncbi.nlm.nih.gov/pubmed/4038784.
- Messroghli DR, Bainbridge GJ, Alfakih K, Jones TR, Plein S, Ridgway JP, et al. Assessment of regional left ventricular function: accuracy and reproducibility of positioning standard short-axis sections in cardiac MR imaging. Radiology. 2005 [cited 2015 Aug 12];235:229–236. Available from: http:// www.ncbi.nlm.nih.gov/pubmed/15731374.
- Cerqueira MD, Weissman NJ, Dilsizian V, Jacobs AK, Kaul S, Laskey WK, et al. Standardized myocardial segmentation and nomenclature for tomographic imaging of the heart. A statement for healthcare professionals from the Cardiac Imaging Committee of the Council on Clinical Cardiology of the American Heart Association. Circulation. 2002 [cited 2014 Nov 15];105:539– 542. Available from: http://www.ncbi.nlm.nih.gov/pubmed/11815441.
- Nowosielski M, Schocke M, Mayr A, Pedarnig K, Klug G, Köhler A, et al. Comparison of wall thickening and ejection fraction by cardiovascular magnetic resonance and echocardiography in acute myocardial infarction. J. Cardiovasc. Magn. Reson. [Internet]. 2009 [cited 2016 Apr 10];11:22 Available from: http://www.pubmedcentral.nih.gov/articlerender.fcgi?artid= 2717065&tool=pmcentrez&rendertype=abstract
- Rodrigues JCL, Rohan S, Dastidar AG, Trickey A, Szantho G, Ratcliffe LEK, et al. The Relationship Between Left Ventricular Wall Thickness, Myocardial Shortening, and Ejection Fraction in Hypertensive Heart Disease: Insights From Cardiac Magnetic Resonance Imaging. J. Clin. Hypertens. [Internet]. 2016 [cited 2017 mar 4];18:1119–1127. Available from: http://www.ncbi.nlm. nih.gov/pubmed/27316563.
- Russo C, Jin Z, Homma S, Rundek T, Elkind MS V, Sacco RL, et al. Relationship of multidirectional myocardial strain with radial thickening and ejection fraction and impact of left ventricular hypertrophy: a study in a community-based cohort. Echocardiography [Internet]. NIH Public Access; 2013 [cited 2017 Jul 7];30:794–802. Available from: http://www.ncbi.nlm.nih. gov/pubmed/23360509.
- Fontana M, Banypersad SM, Treibel TA, Abdel-Gadir A, Maestrini V, Lane T, et al. Differential Myocyte Responses in Patients with Cardiac Transthyretin Amyloidosis and Light-Chain Amyloidosis: A Cardiac MR Imaging Study. Radiology Radiological Society of North America. 2015 [cited 2016 Dec 20];277: 388–397 Available from: http://pubs.rsna.org/doi/10.1148/radiol.2015141744
- Gerbaud E, Montaudon M, Chasseriaud W, Gilbert S, Cochet H, Pucheu Y, et al. Effect of ivabradine on left ventricular remodelling after reperfused myocardial infarction: A pilot study. Arch. Cardiovasc Dis.2014 [cited 2017 Jul 7];107:33–41. Available from: http://www.ncbi.nlm.nih.gov/pubmed/24440004.
- Huttin O, Coiro S, Selton-Suty C, Juillière Y, Donal E, Magne J, et al. Prediction of Left Ventricular Remodeling after a Myocardial Infarction: Role of Myocardial Deformation: A Systematic Review and Meta-Analysis. PLoS One [Internet]. Public Library of Science; 2016 [cited 2017 Jul 7];11: e0168349. Available from: http://www.ncbi.nlm.nih.gov/pubmed/28036335.
- Bulluck H, Rosmini S, Abdel-Gadir A, White SK, Bhuva AN, Treibel TA, et al. Automated Extracellular Volume Fraction Mapping Provides Insights Into the Pathophysiology of Left Ventricular Remodeling Post-Reperfused ST-Elevation Myocardial Infarction. J. Am. Heart Assoc. [Internet]. Lippincott Williams & Wilkins; 2016 [cited 2016 Oct 13];5:e003555. Available from: http://www.ncbi.nlm.nih.gov/pubmed/27402229.
- Machin D, Campbell M, Fayers P PA. Sample Size Tables for Clinical Studies. Second Ed. Blackwell Sci. IBSN. 1997;18–20.
- Carberry J, Carrick D, Haig C, Rauhalammi SM, Ahmed N, Mordi I, et al. Remote Zone Extracellular Volume and Left Ventricular Remodeling in Survivors of ST-Elevation Myocardial Infarction. Hypertens. (Dallas, Tex. 1979) [Internet]. 2016 [cited 2016 Oct 13];68:385–391. Available from: http://www.ncbi.nlm.nih.gov/pubmed/27354423.
- Epstein FH, Wijns W, Vatner SF, Camici PG. Hibernating Myocardium. N. Engl. J. Med. 1998 [cited 2017 Jul 7];339:173–181. Available from: http://www.ncbi.nlm.nih.gov/pubmed/9664095.
- 30. Hassell MECJ, Vlastra W, Robbers L, Hirsch A, Nijveldt R, Tijssen JGP, et al. Long-term left ventricular remodelling after revascularisation for ST-segment

- elevation myocardial infarction as assessed by cardiac magnetic resonance imaging. Open Hear. [Internet]. 2017;4. Available from: http://openheart.bmj.com/content/4/1/e000569.abstract
- Carluccio E, Biagioli P, Alunni G, Murrone A, Giombolini C, Ragni T, et al. Patients With Hibernating Myocardium Show Altered Left Ventricular Volumes and Shape, Which Revert After Revascularization. J. Am. Coll. Cardiol. [Internet]. 2006 [cited 2017 Jul 7];47 Available from: http://www.onlinejacc.org/content/47/5/969?ijkey= 13b01788051362944e2c90202bc381cfe1c3504e&keytype2=tf_ipsecsha
- 32. Levine JM, Collins JD, Murtagh G, Markl M, Carr JC, Choudhury L. Segmental late gadolinium enhancement and gadolinium extracellular volume in hypertrophic cardiomyopathy. J. Cardiovasc. Magn. Reson. [Internet]. BioMed Central; 2016 [cited 2016 Oct 12];18:P155 Available from: http://jcmr-online.biomedcentral.com/articles/10.1186/1532-429X-18-S1-P155
- Collins J, Sommerville C, Magrath P, Spottiswoode B, Freed BH, Benzuly KH, et al. Extracellular volume fraction is more closely associated with altered regional left ventricular velocities than left ventricular ejection fraction in nonischemic cardiomyopathy. Circ. Cardiovasc. Imaging [Internet]. 2015 [cited 2016 Oct 12];8. Available from: http://www.ncbi.nlm.nih.gov/pubmed/25552491.
- Bogaert J, Bosmans H, Maes A, Suetens P, Marchal G, Rademakers FE. Remote myocardial dysfunction after acute anterior myocardial infarction: impact of left ventricular shape on regional function: a magnetic resonance myocardial tagging study. J. Am. Coll. Cardiol. [Internet]. 2000 [cited 2017 Jul 7];35:1525– 1534. Available from: http://www.ncbi.nlm.nih.gov/pubmed/10807456.
- Talman V, Ruskoaho H. Cardiac fibrosis in myocardial infarction-from repair and remodeling to regeneration. Cell Tissue Res. [Internet]. Springer; 2016 [cited 2017 Jul 7];365:563–581. Available from: http://www.ncbi.nlm.nih.gov/pubmed/27324127.
- Kidambi A, Motwani M, Uddin A, Ripley DP, McDiarmid AK, Swoboda PP, et al. Myocardial extracellular volume estimation by CMR predicts functional recovery following acute MI. JACC Cardiovasc Imaging. 2016;2071
- Garg P, Kidambi A, Swoboda PP, Foley JRJ, Musa TA, Ripley DP, et al. The role of left ventricular deformation in the assessment of microvascular obstruction and intramyocardial haemorrhage. Int. J. Cardiovasc. Imaging. 2017 [cited 2016 Nov 22];33:361–370 Available from: http://link.springer. com/10.1007/s10554-016-1006-x
- Kellman P, Hansen MS, Moon J, Messroghli D, Kellman P, Piechnik S, et al. T1-mapping in the heart: accuracy and precision. J. Cardiovasc. Magn. Reson. [Internet]. BioMed Central; 2014 [cited 2016 Dec 8];16:2 Available from: http://jcmr-online.biomedcentral.com/articles/10.1186/1532-429X-16-2

Submit your next manuscript to BioMed Central and we will help you at every step:

- We accept pre-submission inquiries
- Our selector tool helps you to find the most relevant journal
- We provide round the clock customer support
- Convenient online submission
- Thorough peer review
- Inclusion in PubMed and all major indexing services
- Maximum visibility for your research

Submit your manuscript at www.biomedcentral.com/submit

