

This is a repository copy of *Immediate natural tooth bridges*.

White Rose Research Online URL for this paper: http://eprints.whiterose.ac.uk/132605/

Version: Accepted Version

#### Article:

Greer, A., Husain, J. and Martin, N. (2018) Immediate natural tooth bridges. Dental Update, 45 (11). pp. 1016-1023. ISSN 0305-5000

10.12968/denu.2018.45.11.1016

This document is the Accepted Manuscript version of a Published Work that appeared in final form in Dental Update, copyright © MA Healthcare, after peer review and technical editing by the publisher. To access the final edited and published work see https://doi.org/10.12968/denu.2018.45.11.1016

#### Reuse

Items deposited in White Rose Research Online are protected by copyright, with all rights reserved unless indicated otherwise. They may be downloaded and/or printed for private study, or other acts as permitted by national copyright laws. The publisher or other rights holders may allow further reproduction and re-use of the full text version. This is indicated by the licence information on the White Rose Research Online record for the item.

#### Takedown

If you consider content in White Rose Research Online to be in breach of UK law, please notify us by emailing eprints@whiterose.ac.uk including the URL of the record and the reason for the withdrawal request.



eprints@whiterose.ac.uk https://eprints.whiterose.ac.uk/

## **Fixed Prosthodontics**

### **Immediate Natural Tooth Bridges**

Mrs Anna C Greer BDS, MFDS RCS Edin.

Address: Department of Restorative Dentistry, Charles Clifford Dental Hospital, 76 Wellesley Road, Sheffield, S10 2SZ

Mrs Juzaily Husain DDS, DClinDent (Periodontics).

Address: Periodontics Unit, Kulliyyah of Dentistry, Kuantan, The International Islamic University Malaysia, 25200

Professor Nicolas Martin BDS, PhD, PgCert T&L, MFDS RCSI, FDS (Rest Dent) RCS Irel, FDS (Rest Dent) RCS Eng.

Address: Academic Unit of Restorative Dentistry, School of Clinical Dentistry, Claremont Crescent, The University of Sheffield, S10 2TA

# Immediate Natural Tooth Bridges

# Abstract

This article describes four cases in which immediate natural tooth bridges have been provided. Four different techniques are described for creating these. The four different retainer types discussed are silanated glass fibres impregnated with PMMA and bis-GMA, laboratory-made metal wings, metal mesh and meshtype titanium wire. With the support of photographs and diagrams, the techniques for each retainer type are described.

The final section of this article discusses the factors that affect the prognosis of immediate natural tooth bridges. Providing information on prognosis is an important part of the consent process; this includes patient factors and clinician factors.

## **Relevance Statement**

This article details four different techniques for creating immediate natural tooth bridges. It also discusses the important factors to consider for the prognosis of immediate natural tooth bridges.

## Objectives

The reader should understand how to provide immediate natural tooth bridges as well as some of the prognostic indicators for these restorations.

# Immediate Natural Tooth Bridges

With loss of an anterior tooth, psychosocial, aesthetic and functional issues can arise, and patients may not wish to leave anterior spaces unrestored for any length of time. The options for restoring anterior spaces immediately following an extraction are with a denture, bridge or dental implant. Many patients exhibit a preference for a fixed prostheses rather than a removable denture.<sup>1,2</sup> Immediate implants are not appropriate for all cases and immediate loading may also be unsuitable; this option is case specific.<sup>3,4</sup> In any case, it is normally best to allow time for healing with bone and soft-tissue remodelling prior to the provision of a definitive fixed prosthesis.

Immediate natural tooth bridges can provide a quick, fixed and aesthetic solution for loss of a single anterior tooth. These are also minimally invasive and can be fully reversible. There are case reports in the literature detailing different approaches to immediate natural tooth bridges. This includes cases describing traumatised teeth and periodontally involved teeth.<sup>5-9</sup>

This case series compares different retainer types for immediate natural tooth bridges. The factors affecting the prognosis of these restorations will also be explored.

## Cases

These illustrate the different types of retainer that can be used with immediate natural tooth bridges – silanated glass fibres that are impregnated with PMMA and bis-GMA, laboratory made metal wings, metal mesh and titanium wire.

### Case 1

A 28 year old male presented with localised severe recession and recurrent infection at LL2. He had no relevant medical history. On examination there was severe recession at the buccal aspect of LL2. This tooth was not mobile but there was a fixed retainer present from LR3 to LL3. He had generalised deep pocketing and recession. Radiographic examination showed severe bone loss at LL2 (Figure 1). The diagnosis for the LL2 was combined endodontic-periodontal lesion.<sup>10</sup> The treatment for LL2 was extraction and replacement with an immediate natural tooth bridge using silanated glass fibres that are impregnated with PMMA and bis-GMA (everStick<sup>®</sup>, StickTech, Turku, Finland) as a retainer.

A putty stent (Express 2<sup>®</sup>, 3M ESPE, Seefeld, Germany) was made so that the original tooth position could be maintained. The tooth was extracted under local anaesthesia and shaped to form a pontic, in the manner described in figure 2. The amount of pre-operative supragingival tooth tissue, the final aesthetic outcome and the desired pontic design determines how much of the root is resected.

Latex free dental dam (UnoDent<sup>®</sup>, Essex, England) was used for moisture control and isolation. The putty stent was used to help reposition the LL2 in the arch. The everStick fibres (everStick<sup>®</sup>, StickTech, Turku, Finland) were then used with an adhesive and flowable composite combination to create the lingual retainer. This technique is described in more detail later in the article. The immediate post operative appearance is shown in figure 3.

This technique is similar to that described in a number of case reports including one by Auplish and Darbar.<sup>6</sup> Kermanshah and Motevasselian reported a similar technique but prepared the abutment teeth to create space and for retention of the composite fibres.<sup>7</sup> The authors do not advocate any tooth preparation as this is considered unnecessary with an adhesive technique. The abutment teeth in this case were not prepared other than for scaling and polishing of the fitting surfaces. Bonding was undertaken in accordance with the directions for use recommended by the manufacturer of the adhesive system. Bonding to enamel with all-in-one and etch-and-rinse systems achieves high values, with the latter achieving the greatest microshear bond strength.<sup>11-14</sup>

The series of photographs in figure 4 illustrate this technique using plastic typodonts (Frasaco GmbH, Tettnang, Germany) in which figure 4a represents a pre-extraction stage. The first step was to create the putty stent (figure 4b). The tooth was then removed from the model, simulating the extraction. A line drawn on the tooth illustrates the resection level of the root (figure 4c). After the root was resected, the pontic tooth is contoured to optimise cleansibility. The pontic (figure 4d) is then prepared with a large diamond bur to remove the pulpal contents and create a cavity that is subsequently filled with a glass-ionomer material (figures 4e-4f). Rubber dam is applied, taking care that it is not taut across the pontic space, in order to allow the pontic to seat fully. The pontic is then held in situ using the putty stent (figure 4g and 4h). The initial stage of cementation requires the 'tacking down' of the tooth in the correct position by means of the stent and with the aid of a small amount of labially placed resinbased composite; in this case the authors used Esthet-X<sup>®</sup> (Denstply, Milford, USA). Note that the 'tacking down' composite is placed on the labial surface and interproximally without etching/bonding (figure 4i). Dental floss is useful to measure the length of fibres required (everStick<sup>®</sup>, StickTech, Turku, Finland). The everStick<sup>®</sup> fibres are then used to create the lingual retainer with an adhesive and flowable composite combination (figure 4j). Further flowable composite is then applied (figure 4k). The labial composite and rubber dam are subsequently removed. Finally, the composite retainer is contoured and polished (figures 4I-4m).

## Case 2

A 39 year old female presented with a history of trauma and repeated infections at LL1, a tooth which had previously been root-canal treated. On examination, there was no evidence of a draining sinus or mucosal swelling. Radiographic examination revealed a periapical radiolucency associated with the the root treated LL1 (Figure 5). An apicectomy without a retro-grade root filling had been performed in the past. A diagnosis of chronic periapical periodontitis was given. The prognosis for this tooth was deemed to be hopeless, based on the compromised status of the root, the persistent infection and the previous attempts of ortho- and retro-grade root canal treatment. The treatment plan for LL1 was extraction and replacement with an immediate natural tooth fixedcantelevered adhesive bridge using a laboratory made metal wing (TiLite<sup>®</sup>, Talladium, CA, USA) as a retainer from the adjacent LR1. The LL2 had previously been replaced with a resin bonded bridge from LL3.

A silicone impression was taken to fabricate a cast metal retainer wings; for the LR1 (abutment) LL1 (pontic) as shown in Figure 6.

The LL1 was extracted under local anaesthesia and shaped to form a pontic, in the manner described in Figure 2. The tooth had been obturated, so the existing gutta percha was removed and after cleaning, it was restored with glass ionomer (Fugi IX Extra<sup>®</sup>, GC, Tokyo, Japan). After etching the tooth surfaces, the metal retainer was cemented to the LR1 abutment tooth and the extracted pontic crown with a resin cement (Panavia 21<sup>®</sup>, Kuraray Medical Inc, Japan). This technique is similar to that described by Darbar, Hemmings and King.<sup>15</sup> It involves a laboratory stage and laboratory costs but was less technique sensitive and relatively straightforward to carry out in comparison with the technique described for case 1; with the added advantage of retaining the appearance of the natural dentition.

### Case 3

A 44 year old female presented with pain and swelling related to UR1. On examination, there was generalised deep pocketing and recession. The UR1 was supraoccluded. Radiographic examination showed severe bone loss around the root of the UR1. (Figure 8) The diagnosis UR1 was periodontal abscess with a hopeless prognosis. The treatment plan for UR1 was extraction and replacement with an immediate natural tooth bridge using a metal mesh as a retainer.

A putty stent was not used in this case as treatment involved altering the position of the tooth in order to achieve an aesthetic result. The UR1 was extracted under local anaesthesia and shaped, cleaned and filled to form a pontic (Figure 2). The metal mesh was measured and cut appropriately. Flowable composite (X-Flow<sup>®</sup>, Dentsply, Milford PA, USA) was used in combination with the metal mesh to create the retainer (Figure 9). The embrasures were cleared of excess cement and contoured using fine finishing diamond burs in a high-speed handpiece. The whole pontic area was checked for sharp edges from the metal mesh and polished accordingly.

The series of photographs in figure 10 illstrate this technique. A putty stent was used for demonstrating this technique; which is useful when trying to replicate

the exact position of the pontic. The adjusted putty stent rests on the palatal tissues and teeth achieving a firm seated position (Figure 10a). The UL2 tooth was removed from the model; replicating a clinical extraction. A line drawn on the tooth root illustrates the root planned resection angle (Figure 10b). Following resection, the pontic tooth is prepared and cleaned as previously described (Figure 2) with the completed restoration shown in figure 10c. Dental dam is applied in a loose manner, to allow positioning of the the putty stent and the pontic crown in situ. Composite is then placed labially (no etch and no bond) in order to temporarily retain the pontic in position (figure 10d and 10e). Metal mesh (figure 10f) is then trimmed and contoured to form a retainer (figure 10g). Small amounts of composite (combination of flowable +/- restorative) are placed incrementally to bond the mesh in situ (figure 10h and 10i). The temporary buccal composite retainer is then removed. The composite around the metal mesh is contoured and polished ensuring that no sharp edges remain. The interproximal areas are adjusted to ensure ease of cleaning. The bridge post cementation is shown in figure 10j and 10k.

## Case 4

A 69 year old female presented with mobility of the LR1 and a draining sinus. Clinical examination confirmed that the LR1 was grade II mobile with a lingual draining sinus between the LL1/LR1. Radiographic examination revealed severe bone loss affecting the lower incisors; with almost 100% bone loss on the mesial aspect of LL1 and LR1 (Figure 11). The diagnosis was chronic periapical abscess LL1/LR1 was reached with a hopeless prognosis. The treatment plan was extraction of LL1, LR1 and replacement with a natural tooth bridge using titanium wire as a retainer.

The LL1 and LR1 were extracted under local anaesthesia and shaped to form pontics by reducing the width and thus bring back into the line of the arch. The crowns were was cleaned and filled as described in figure 2. A mesh-type titanium wire (Titanium Trauma Splint<sup>®</sup> 100x0.2mm, Medartis AG, Basel, Switzerland) was then splinted across the two LL1, LR1 pontics to the abutment teeth LR23, LL23. Flowable composite (X-Flow<sup>®</sup>, Dentsply, Milford PA, USA) was used in combination with the titanium wire to create the retainer. This was polished and contoured to allow for interproximal cleaning. (Figure 12)

## Prognosis

Part of the consent procedure includes informing patients how long their restoration is likely to survive. Results of a review article have concluded that laboratory made resin bonded bridges have an 87.7% success rate at 5 years.<sup>16</sup> Factors influencing the success of immediate natural tooth bridges are different. These can be thought of in terms of the clinical factors and patient factors.

The clinician's experience and skill is important for the execution of these techniques. Moisture control is important with all composite adhesive

materials/techniques and therefore rubber dam isolation may be preferable. This is especially true immediately post extraction when maintaining a dry isolated field may be challenging. It may be that larger amounts of dam need to be left between each tooth so that the dam remains loose. (Figure 13)

Surface area is another significant factor, particularly in the lower incisor regions where teeth may be small; prognosis is improved by having 180 degree wraparound of the abutment tooth.<sup>17</sup> Enamel quantity and quality will also play a part in the success of the bond.

Another prognostic factor is the quality of the materials; good quality materials will improve prognosis. For example, for laboratory made retainers, good quality resin cements will give restorations a better prognosis compared with other cement types.<sup>17</sup>

A decision needs to be made whether the occlusal relationship that exists prior to the extraction is maintained or whether it should be changed. If it is maintained, pre extraction models are important and a putty index can be utilised. If there is fremitus prior to the extraction then it is likely that it would be advantageous to alter the occlusal relationship. In case three the occlusal relationship was altered. Bruxism is also cited in the literature as a negative prognostic indicator for these restorations.<sup>7,9</sup>

Design of the immediate bridge will also contribute to its success. Pontic design should allow for optimum aesthetics and allow for the maintenance of good oral hygiene. A modified ridge lap pontic design will fulfil these criteria in most clinical scenarios.<sup>18</sup> With regards to retainer design, if a fixed-fixed design is employed (as in the composite fibres case) there is a risk of secondary caries underneath the retainer not being noticed. Surface area of the retainer has previously been mentioned as an important design factor.

There is some debate in the literature with regards to tooth preparation for resin bonded bridges. A recent study by King et al showed that tooth preparation was a negative predictor for success of laboratory made resin bonded bridges.<sup>19</sup> The restorative status of the abutment(s) will also affect prognosis. Restorations can be a negative predictor of prognosis but sometimes the cavities can be used to aid with mechanical retention.<sup>17</sup>

The main difference between an immediate natural tooth bridge and a laboratory made one is that the pontic is a natural tooth and therefore a biological structure. This means that it is vulnerable to caries in a way that laboratorymade bridges are not. It is important that patients attend for regular professional maintenance and keep a high standard of oral hygiene if they want their natural tooth bridge to have a good prognosis.

Immediate natural tooth bridges can provide either an interim or a definitive restoration. This is case specific and depends on the factors outlined above as

well as the prognosis of the abutment teeth. For example, the abutment teeth in case 3 have severe bone loss but the immediate natural tooth bridge provides an interim solution whilst the patient's overall periodontal prognosis can be assessed. Using a patient's natural tooth can be a pragmatic solution when other options are not clinically or financially viable.

## Conclusion

These cases demonstrate successful aesthetic outcomes for the patients. Attempts made to control clinical factors and patient factors were discussed as part of each patient's treatment. Whilst the laboratory made metal wing is the most straight forward technique to execute, it incurs laboratory costs that the other two techniques do not. It may, however, be the most appropriate technique. An example of this would be if the patient had interproximal spacing such that a retainer would be visible labially with a fixed-fixed design.

If all clinical factors are accounted for and controlled as much as possible, prognosis relies heavily on patient driven care and maintenance. This is therefore an important part of the consent process.

## References

- Goodacre C, Goodacre B. Fixed vs removable complete arch implant prostheses: A literature review of prosthodontic outcomes. European Journal of Oral Implantology 2017; 10(S1): 13-34.
- Graham R, Mihaylov S, Jepson N, Allen PF, Bond S. Determining "need" for a Removable Partial Denture: a qualitative study of factors that influence dentist provision and patient use. Br Dent J 2006; 155-8, discussion 147
- 3. Chracanovic BR, Albrektsson T, Wennerberg A. Immediate nonfunctional versus immediate functional loading and dental implant failure rates: A systematic review and meta-analysis. J Dent 2014; 42(9): 1052-1059.
- Esposito M, Grusovin MG, Polyzos IP, Felice P, Worthington HV. Timing of implant placement after tooth extraction: immediate, immediate-delayed or delayed implants? A Cochrane systematic review. European Journal of Oral Implantology 2010; 3(3):189-205.
- 5. Ashley M, Holden V. An immediate adhesive bridge using the natural tooth. Br Dent J 1998; 184(1): 18-20.
- 6. Auplish G, Darbar UR. Immediate anterior tooth replacement using fibrereinforced composite. Dental Update 2000; 27: 267-270.
- Kermenshah H, Motevasselian, F. Immediate tooth replacement using fiber-reinforced composite and natural tooth pontic. Operative Dentistry 2010; 35-2, 238-245.
- Khetarpal A, Talwar S, Verma M. Creating a single-visit, fibre-reinforced, composite resin bridge by using a natural tooth Pontic: a viable alternative to a PFM bridge. Journal of Clinical and Diagnostic Research 2013; 7(4): 772-775.
- 9. Parolia A, Shenoy KM, Thomas MS, Mohan M. Use of a natural tooth crown as pontic following cervical root fracture: a case report. Australian Endodontic Journal 2010; 36: 35-38.
- 10.Abbott PV and Castro Salgado J. Strategies for the endodontic management of concurrent endodontic and periodontal diseases. Aust Dent J 2009; 54(S1): S70-S85.
- Beloica M, Goracci C, Carvalho CA, Radovic I, Margvelashvili M, Vulicevic ZR, Ferrari M. Microtensile vs microshear bond strength of all-in-one adhesives to unground enamel. The Journal of Adhesive Dentistry 2010; 12(6): 427-433.
- 12.Foong J, Lee K, Nguyen C, Tang G, Austin D, Ch'ng C, Burrow MF, Thomas DL. Comparison of microshear bond strengths of four selfetching bonding systems to enamel using two test methods. Aust Dent J 2006; 51(3): 252-257.
- 13.Hobson RS, McCabe JF, Hogg SD. Bond strength to surface enamel for different tooth types. Dental Materials 2001; 17(2): 184-189.
- 14.Swift EJ Jr, Perdigão J, Heymann HO. Bonding to enamel and dentin: a brief history and state of the art, 1995. Quintessence Int 1995; 26(2): 95-110.

- 15.Darbar UR, Hemmings KW, King PA. An immediate resin bonded bridge using the natural tooth. Dental Update 1995; 22(7): 288-290.
- 16.Pjetursson BE, Tan WC, Tan K, Brägger U, Zwahlen M, Lang NP. A systematic review of the survival and complication rates of resin-bonded bridges after an observation period of at least 5 years. Clinical Oral Implants Research 2008; 19: 131-141.
- 17.Durey KA, Nixon PJ, Robinson S, Chan MFW-Y. Resin bonded bridges: techniques for success. Br Dent J 2011; 211: 113-118.
- 18.Stein RS. Pontic-residual ridge relationship. A research report. J Prosthet Dent 1996; 16: 251-285.
- 19.King PA, Foster LV, Yates RJ, Newcombe RA, Garrett MJ. Survival characteristics of 771 resin-retained bridges provided at a UK dental teaching hospital. Br Dent J 2015; 218: 423-428.

# <u>Figures</u>

Figure 1. Pre extraction photograph and radiograph

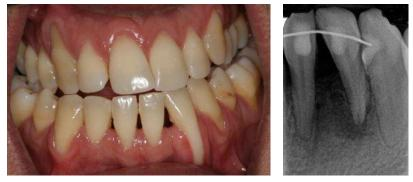

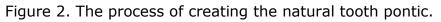

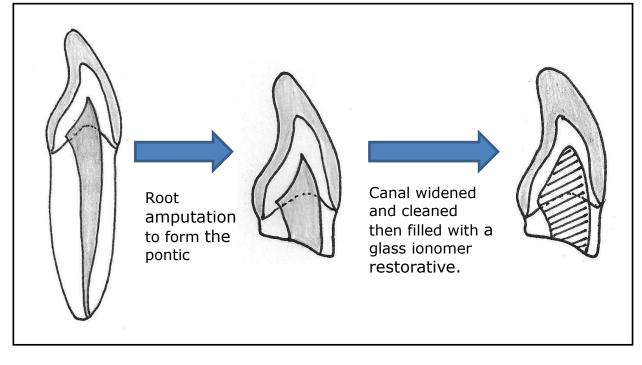

Figure 3. Immediately post-cementation of natural fixed-fixed tooth bridge.

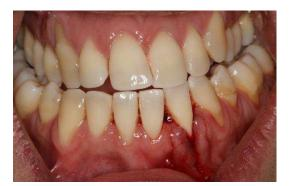

Figure 4. Steps to create a temporary natural tooth bridge with a composite fibre retainer shown on with typodont plastic teeth.

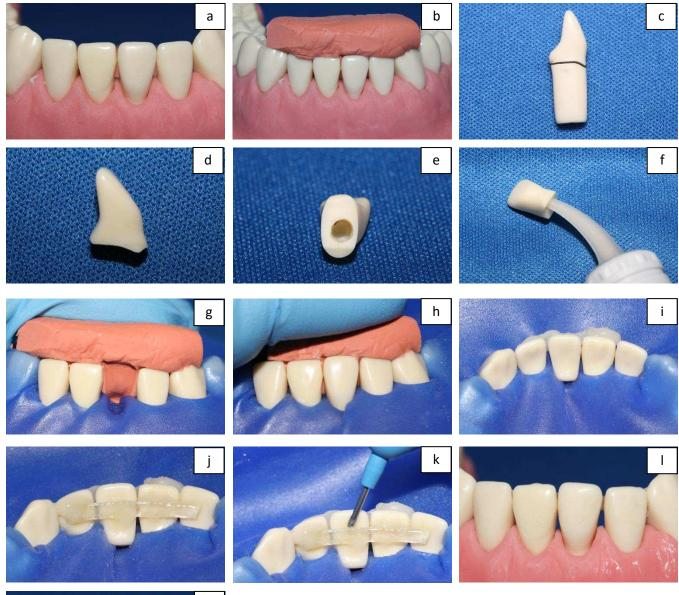

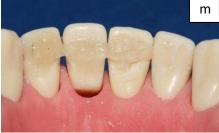

Figure 5. Pre extraction photograph and radiograph (LL1)

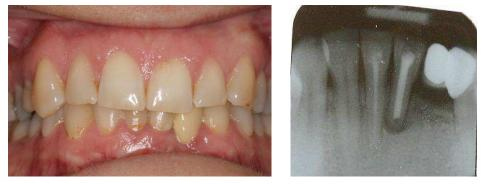

Figure 6. Cast metal retainer lingual wings for the LR1 (abutment) LL1 (pontic)

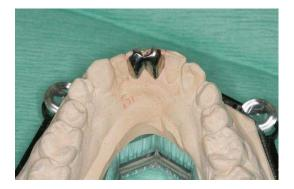

Figure 7. Three weeks post-cementation of the natural fixed-cantelevered tooth bridge retained with cast lingual wings (Shown in Figure 5).

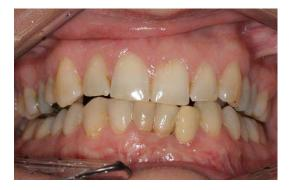

Figure 8. Pre-extraction photograph and radiograph

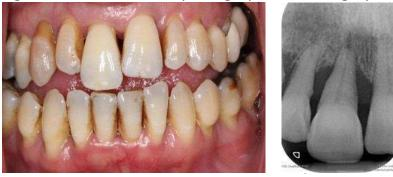

Figure 9. Sixteen weeks post-cementation of a natural fixed-fixed adhesive tooth bridge.

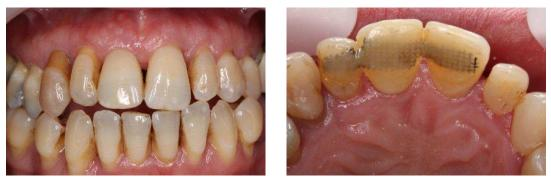

Figure 10a-k. Steps to create a temporary natural tooth bridge with a metal mesh retainer shown on a fresaco model.

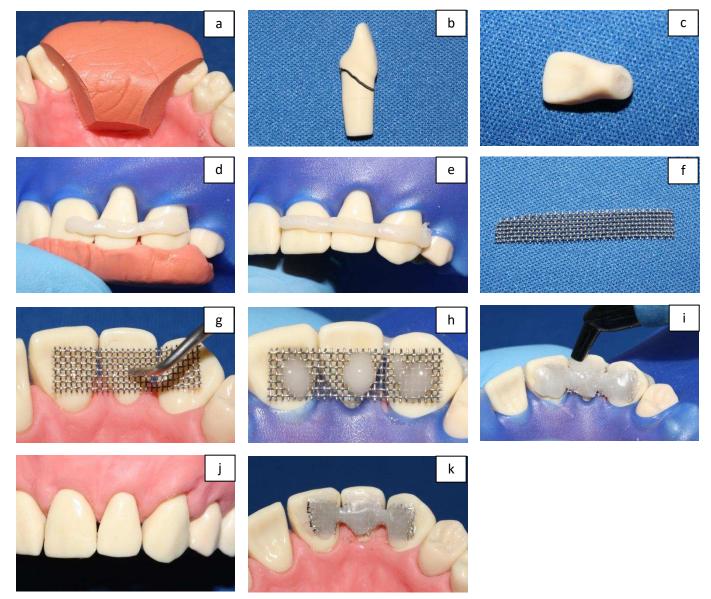

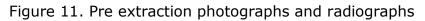

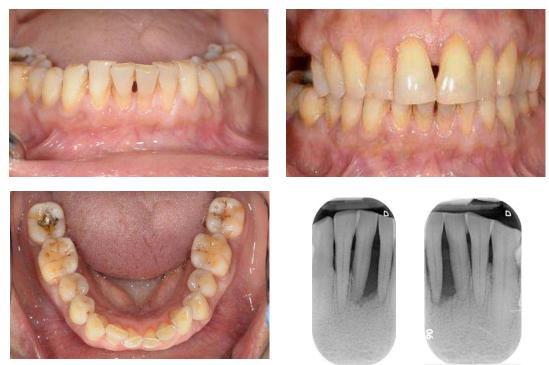

Figure 12. Immediately post-cementation of a double-pontic fixed-fixed adhesive bridge.

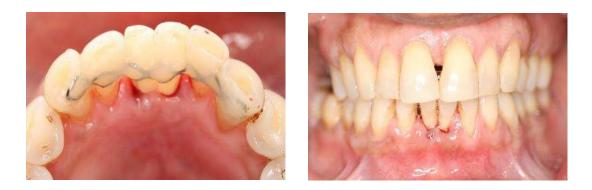

Figure 13. Larger amounts of dam between the teeth so that the dam remains loose.

