## promoting access to White Rose research papers



# Universities of Leeds, Sheffield and York http://eprints.whiterose.ac.uk/

This is a copy of the final published version of a paper published via gold open access in **Neuropathology Applied Neurobiogy**.

This open access article is distributed under the terms of the Creative Commons Attribution Licence (<a href="http://creativecommons.org/licenses/by/3.0">http://creativecommons.org/licenses/by/3.0</a>), which permits unrestricted use, distribution, and reproduction in any medium, provided the original work is properly cited.

White Rose Research Online URL for this paper: <a href="http://eprints.whiterose.ac.uk/78544">http://eprints.whiterose.ac.uk/78544</a>

### **Published paper**

Janaway, BM, Simpson, JE, Hoggard, N, Highley, JR, Forster, G, Drew, D, Gebril, OH, Matthews, FE, Brayne, C, Wharton, SB, Ince, PG and MRC Cognitive Function and Ageing Neuropathology Study, (2014) Brain haemosiderin in older people: pathological evidence for an ischaemic origin of magnetic resonance imaging (MRI) microbleeds. Neuropathol Appl Neurobiol, 40 (3). 258 - 269. Doi 10.1111/nan.12062

# Brain haemosiderin in older people: pathological evidence for an ischaemic origin of magnetic resonance imaging (MRI) microbleeds

B. M. Janaway\*<sup>1</sup>, J. E. Simpson\*<sup>1</sup>, N. Hoggard†, J. R. Highley\*, G. Forster\*, D. Drew\*, O. H. Gebril‡, F. E. Matthews§, C. Brayne¶, S. B. Wharton\* and P. G. Ince\* (on behalf of the MRC Cognitive Function and Ageing Neuropathology Study)

\*Sheffield Institute for Translational Neuroscience and †Academic Unit of Radiology, University of Sheffield, Sheffield, SMRC Biostatistics Unit and ¶Institue of Public Health, University of Cambridge, Cambridge, UK, and ‡Medical Research Division, National Research Centre, Cairo, Egypt

B. M. Janaway, J. E. Simpson, N. Hoggard, J. R. Highley, G. Forster, D. Drew, O. H. Gebril, F. E. Matthews, C. Brayne, S. B. Wharton and P. G. Ince (on behalf of the MRC Cognitive Function and Ageing Neuropathology Study) (2014) *Neuropathology and Applied Neurobiology* 40, 258–269

Brain haemosiderin in older people: pathological evidence for an ischaemic origin of magnetic resonance imaging (MRI) microbleeds

Introduction: Magnetic resonance imaging (MRI) cerebral microbleeds (CMB) arise from ferromagnetic haemosiderin iron assumed to derive from extravasation of erythrocytes. Light microscopy of ageing brain frequently reveals foci of haemosiderin from single crystalloids to larger, predominantly perivascular, aggregates. The pathological and radiological relationship between these findings is not resolved. Methods: Haemosiderin deposition and vascular pathology in the putamen were quantified in 200 brains donated to the population-representative Medical Research Council Cognitive Function and Ageing Study. Molecular markers of gliosis and tissue integrity were assessed by immunohistochemistry in brains with highest (n = 20) and lowest (n = 20) levels of putamen haemosiderin. The association between haemosiderin counts and degenerative and vascular brain pathology, clinical data, and the haemochromatosis (HFE) gene H63D genotype were analysed. The frequency of MRI CMB in 10 cases with highest and lowest burden of putamen haemosiderin, was compared using post mortem 3T MRI. Results: Greater putamen haemosiderin was significantly associated with putaminal indices of small vessel ischaemia (microinfarcts, P < 0.05; arteriolosclerosis, P < 0.05; perivascular attenuation, P < 0.001) and with lacunes in any brain region (P < 0.023) but not large vessel disease, or whole brain measures of neurodegenerative pathology. Higher levels of putamen haemosiderin correlated with more CMB (P < 0.003). Conclusions: The MRI-CMB concept should take account of brain iron homeostasis, and small vessel ischaemic change in later life, rather than only as a marker for minor episodes of cerebrovascular extravasation. These data are of clinical relevance, suggesting that basal ganglia MRI microbleeds may be a surrogate for ischaemic small vessel disease rather than exclusively a haemorrhagic diathesis.

Keywords: haemorrhage, haemosiderin, ischaemia, microbleeds, small vessel disease, stroke

Correspondence: Paul Ince, SITraN, 385A Glossop Road, Sheffield S10 2HG, UK. Tel: +44 114 2222261; Fax: +44 114 2222290; E-mail: p.g.ince@sheffield.ac.uk

<sup>&</sup>lt;sup>1</sup>These authors contributed equally to this work.

#### Introduction

Cerebral microbleeds (CMB) appear as small (generally <5-mm diameter), magnetic resonance imaging (MRI) signal voids best demonstrated in susceptibility-weighted and gradient echo density scanning sequences. They are often assumed to reflect microscopic accumulation of haemosiderin deposits [1,2]. MRI investigations have indicated that CMB are prevalent in approximately 5-6% of the normal population. The prevalence increases in normal ageing where the majority of CMB occur in deep brain structures, including the putamen [3,4], and in patients with hypertension, cerebral ischaemia, intracerebral haemorrhage and stroke [5]. An assumption appears to have arisen, on the basis that the CMB imaging artefact is caused by paramagnetic properties of haemosiderin iron, that they arise from processing of extravasated erythrocyte haemoglobin. Combined radiological and histological study in post mortem tissue has demonstrated a strong correlation between microhaemorrhages and MRI CMB in the context of cerebral amyloid angiopathy (CAA) [6]. The histopathology of CAA is frequently associated with evidence of microhaemorrhages and the clinical manifestations include lobar haemorrhages [7]. In circumstances other than CAA it has been suggested that age-related changes in the structure of the blood-brain barrier may result in opening of endothelial junctions thereby allowing egress of red blood cells, resulting in CMB [3.8.9]. However CMB are also well described in the context of CADASIL, a brain disorder in which characteristic vascular sclerosis is not associated with pathological evidence of acute microhaemorrhage and in which clinical intracerebral haemorrhage is very rare [10,11]. Taken with the association of CMB with cerebral infarction, such findings raise the possibility that haemosiderin deposition in the ageing brain may accumulate from sources other than extravasated erythrocytes. For the purposes of this report the term CMB will be exclusively used in the context of the MR paramagnetic artefact. In contrast the histological appearances are described as focal haemosiderin throughout.

Uptake of iron into the brain is unidirectional, complex, and facilitated by receptor-mediated endocytosis of iron bound to transferrin [12]. Iron accumulation with age in post mitotic tissues, especially the brain, is well documented and thought to arise from the absence of a functional export pathway [13,14]. Oligodendroglia are the major reservoir of brain iron storage within ferritin, and

iron content is highest in basal ganglia [13]. The term ferritin refers to fully assembled iron-containing shells. The apoprotein units that comprise the shell are composed of a mixture of ferritin light and ferritin heavy derived from two different genes. In the present study we have sought evidence to support an alternative hypothesis for the origin of haemosiderin foci (and by implication the source of MRI CMB) based on increasing saturation of iron storage in older brains as a consequence of unidirectional iron uptake. An important consideration is the nature and origin of haemosiderin. It does not represent a specific molecular intermediate of haemoglobin degradation. Rather it is formed within secondary lysosomes as a complex of ferritin, iron and proteins (including membrane proteins) produced in any circumstances of iron overload of macrophages and other cell types [15]. Haemosiderin formation is most marked in pathological disorders associated with iron overload rather than as a biomarker of previous episodes of bleeding [16]. When ischaemia due to small vessel disease (SVD) damages brain tissue, the release of stored iron from oligodendroglia and other cells, and of the iron incorporated into haemcontaining proteins, may exceed the ability of the surrounding tissue to process it into new ferritin/iron stores. A local excess of iron could therefore be processed by macrophages to haemosiderin and transported to a perivascular location to assist macrophage-mediated clearance. This hypothesis can be addressed in part through certain predictions:

- Focal haemosiderin deposition will be significantly associated with local indices of ischaemic SVD in comparison with large vessel disease and vascular pathology in other brain regions.
- Focal haemosiderin deposition will be more prominent in people whose brain is predisposed to increased iron uptake for example associated with pathogenic HFE gene mutations.
- People with a higher burden of focal haemosiderin deposits in one brain region will have more CMB in other brain areas based on the usual widespread impact of SVD.

The aim of the present study was to address these predictions histologically by quantifying putamen haemosiderin deposition in an unselected, population-based cohort of elderly individuals from the Medical Research Council Cognitive Function and Ageing Study (MRC CFAS) [17]. We assessed the relationship between haemosiderin deposition and a variety of measures,

including local vascular pathology, global brain pathology scores, dementia status, clinical risk factors for vascular disease, and the *HFE* H63D genotype. The relationship between histologically identified haemosiderin and CMB MRI voids was determined in a subgroup of cases. Such data can only address the specific hypothesis that brain haemosiderin deposits are related to the severity of local vascular pathology. They do not address the underlying hypothesis that the source of this haemosiderin is predominantly derived from oligodendrocyte ferritin and glioneuronal haem-containing proteins rather than from erythrocyte breakdown.

#### Materials and methods

#### Human central nervous system (CNS) material

Human CNS tissue from 200 brain donors was obtained from MRC CFAS autopsy cohort. CFAS is a longitudinal, prospective population-representative study in which brain donor recruitment was solely based on age (over 65 years) [18] and was unrelated to dementia or other clinical data. The donated brains were pathologically assessed by neuropathologists following the Consortium to Establish a Registry of Alzheimer's Disease (CERAD) protocol [19] and Braak staging [20] in addition to assessments of vascular pathology, including arteriosclerosis, atheroma, SVD, microinfarction, lacunes and parenchymal integrity. All cases were previously screened for the *HFE* H63D polymorphism [21]. Multi-Centre Research Ethical Committee approval was given for all procedures.

## Focal haemosiderin deposition, local vascular pathology, global vascular and degenerative pathology, clinical data

Formalin-fixed blocks, processed and embedded in paraffin wax, were sectioned at 6  $\mu$ m and stained with haematoxylin and eosin (H&E). Histological evaluation of focal haemosiderin deposits were assessed in the putamen at coronal levels corresponding to levels 11–14 of the Newcastle Brain Map (https://nbtr.ncl.ac.uk). In a subgroup of cases the presence of haemosiderin was confirmed using Perls' Prussian blue stain (Figure 1d). The total number of discrete perivascular and/or neuropil deposits of haemosiderin (as single profiles or clusters of profiles) in the putamen was counted blind to any clinical or pathological data (Figure 1a,b). The area of the

putamen in each section was measured using a point-counting approach: A clear acetate marked with points in a 2-mm grid pattern was placed over the microscope slide with random orientation and position. The number of points falling over the putamen was counted. This process was repeated five times and the mean of these counts calculated and multiplied by 0.04 to give the cross-sectional area in cm². The density of haemosiderin deposits was expressed for statistical analysis as number per unit area of tissue.

In the same H&E-stained sections the presence of vascular pathology and ischaemic parenchymal damage was assessed and recorded. These markers included the presence of: atheroma of larger perforating arteries; significant arterial and arteriolar sclerosis; microinfarcts; perivascular (Figure 1c) or more widespread attenuation and rarefaction of the parenchyma (often associated with neuronal loss and astrogliosis), arteriolar microaneurysm formation.

Other pathological data on the donors were obtained from the archives of the MRC CFAS (http://www.cfas. ac.uk). These included CERAD and Braak scores for Alzheimer plaques and tangles and evaluations of cerebrovascular disease, especially cerebral infarcts, lacunes and SVD. SVD in CFAS is defined as the presence of one or more of the following: moderate or severe arteriosclerosis and/or arteriolosclerosis, microinfarcts, severe white matter attenuation [18,22]. CFAS collects information from study respondents and informants including the presence of dementia, stroke, diabetes and heart disease [23].

#### Immunohistochemistry and quantification

Deparaffinized 6- $\mu$ m sections of the putamen were incubated with 3%  $H_2O_2$  in methanol for 20 min to block endogenous peroxidase activity. Sections were microwaved in trisodium citrate solution (pH 6.5) for antigen retrieval and blocked with 1.5% normal sera for 30 min before incubation with the primary antibody for 1h at room temperature [glial fibrillary acidic protein: GFAP (1:500, Dako, Ely, UK); CD68 (1:100, Dako); CD163 (1:100, Serotec, Kidlington, UK); fibrinogen (1:400, Alere Ltd, Stockport, UK); ferritin (1:1000, Sigma, Poole, UK)]. The avidin-biotin horseradish peroxidase (ABC-HRP) complex method was used (Vectastain Elite kit, Vector Laboratories, Peterborough, UK), with diaminobenzidine (DAB) as the substrate. Five random regions within the area of interest were selected (×20 magnification; Cell $\wedge$ R,

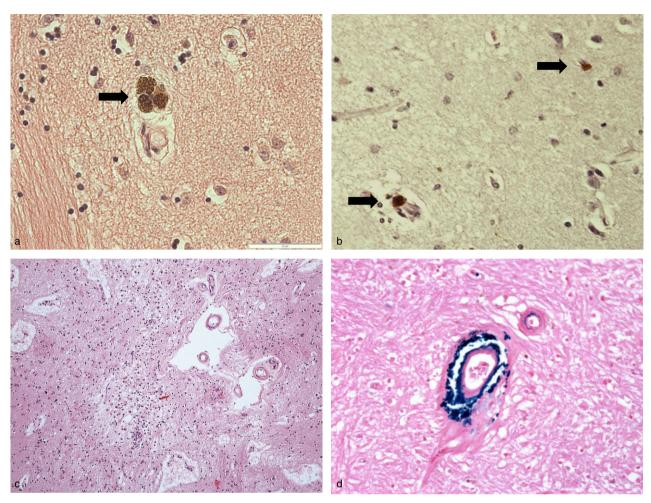

**Figure 1.** (a, b) Haemosiderin deposits. Grouped clusters of several profiles ( $\mathbf{a}$ ; arrow) were counted as a single focus. Foci of haemosiderin were identified in both periarterial (and arteriolar) and pericapillary locations ( $\mathbf{b}$ ; arrows). ( $\mathbf{c}$ ) Perivascular attenuation was interpreted as parenchymal 'loosening' and vacuolation around arterioles and small arteries, or within parenchyma, whether or not associated with gliosis. ( $\mathbf{d}$ ) Perivascular stainable-iron deposition was confirmed using Perl's staining. ( $\mathbf{a}$ , $\mathbf{b}$ , $\mathbf{c}$  haematoxylin and eosin;  $\mathbf{d}$  Perl's stain:  $\mathbf{a}$ , $\mathbf{c}$  ×40 obj;  $\mathbf{b}$  ×10 obj;  $\mathbf{d}$  ×20 obj.)

Olympus, Southend-on-Sea, UK), and the percentage area immunoreactivity of the image analysed using analysis^D software (Olympus Biosystems, Planegg, Germany) following delineation and exclusion of vascular profiles and voids in the sections.

#### MRI scanning of the frontal lobe

Magnetic resonance imaging analysis to detect CMB profiles were investigated in 12 cases. These included six cases with the highest frequencies of focal haemosiderin deposits, as assessed by histological examination, compared with six with the lowest burden of focal haemosiderin. For each case five formalin-fixed coronal slices of the frontal lobe

(5–8 mm thick) were submerged in fomblin oil (Solvay Solexis, Spinetta Marengo, Italy) in a custom built Perspex chamber (Figure 2a; Royal Hallamshire Hospital, Engineering Workshop). MRI (Philips, Eindhoven, the Netherlands) was performed at 3.0Tesla using a susceptibility-weighted protocol optimized for *post mortem* brain imaging. The parameters for the susceptibility weighted sequence were: repetition time 29 ms; echo time 15 ms; flip angle  $15^{\circ}$ ; voxel size  $0.45 \times 0.45 \times 1$  mm (slice thickness 1 mm); number of excitations 2; acceleration factor 1.2. For conventional gradient echo T2 weighted sequences the parameters were: repetition time of 500 ms; echo time 16 ms; flip angle  $16^{\circ}$ ; voxel size  $0.45 \times 0.44 \times 2.0$  mm (slice thickness 2 mm); number of excitations 3. The



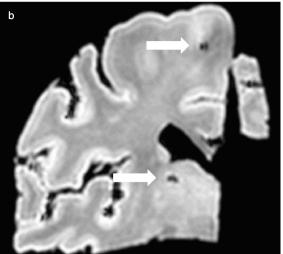

**Figure 2.** (a) Perspex chamber loaded with formalin fixed frontal lobe brain slices used to present tissue for magnetic resonance imaging (MRI). (b) Susceptibility weighted 3T MRI scan image of a representative slab of brain tissue showing two signal voids (arrows) with the characteristics of microbleeds.

number of CMB in the MRI images was scored by consensus blinded to any clinical or neuropathological information (B.M.J./N.H.). CMB were defined as foci of blooming artefact up to 5 mm in diameter that may represent microhaemorrhages taking care to count away from sulci to avoid air/fluid interface artefact. The number of CMB present in each brain scan was counted and adjusted for the size of the tissue slab. This was achieved by dividing the CMB count in each slice by the surface area expressed as the number of pixels in standardized MRI images. As all brain slices were scanned using the same apparatus and scanner the only variation in image size was due to brain size.

#### Statistical analysis

Inter-rater reliability for haemosiderin counting was assessed using Spearman Rank correlation, with additional analysis of inter-observer bias (paired *t*-test) and reproducibility (mean and 95% confidence interval of inter-observer difference). The strength of association of focal putaminal haemosiderin deposition and global pathology, local neuropathology, clinical information and molecular markers and the HFE H63D genotype was assessed using either the Wilcoxon Rank Sum Test or the K Sample Median Test. Analyses were performed using STATA version 12.0.

#### Results

# Haemosiderin deposition in the putamen in ageing brains

Putaminal haemosiderin deposition, evident as crystalloid profiles varying from dark brown to a lighter reddishbrown granular material, occurred in 99% of the ageing population aged 65 and older (198/200 cases), as assessed in H&E-stained sections (Figure 1a,b). There was significant association between haemosiderin deposition identified in H&E sections and by the Perls' Prussian blue method (Figure 1d; P < 0.001; Wilcoxon Rank Sum test). A significantly higher number of haemosiderin deposits were detected in periarterial/periarteriolar regions (mean  $7.68 \pm 0.952$ ) compared with parenchymal (pericapillary) locations  $(2.79 \pm 0.55)$  (P < 0.001)(Figure 2b). There was good agreement between the counts of the two observers (P.G.I., B.M.J.: Spearman: r = 0.89, P = < 0.001) and there was no evidence of interobserver bias (t = 1.83, P > 0.08; mean inter-observer difference = 20.4, 95% confidence interval -2.8 to 43.61). Figure 3 shows the distribution of focal haemosiderin counts within the cohort. While two-thirds of the cohort have a density below two deposits per cm<sup>2</sup> there is a large tail of cases with more frequent haemosiderin deposition.

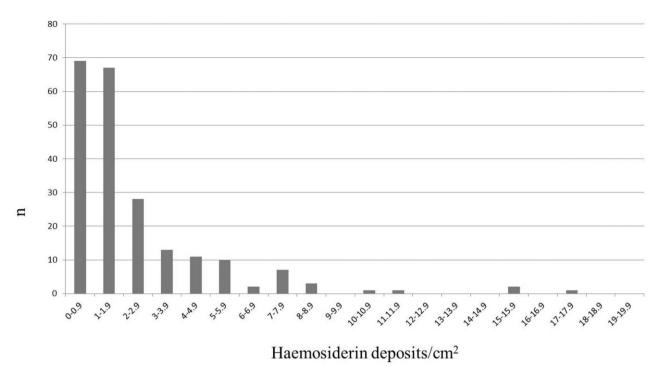

Figure 3. Bar chart showing distribution of haemosiderin density in the putamen across the cohort.

# Relationship of haemosiderin to global neuropathology and local vascular pathology

There was no evidence that haemosiderin deposition in the putamen was related to severity of whole brain measures of neuropathology, including Braak stage (P=0.88), CERAD senile plaque severity (P=0.53) or presence of synucleinopathy (P=0.83), amyloid angiopathy (P=0.36) and SVD (P=0.36). Comparison with whole brain assessment of presence of lacunes showed a positive association with severity of haemosiderin deposits (P=0.023).

There were significant associations with indices of local vascular pathology, including both pathology of small vessels and ischaemic parenchymal lesions, in the putamen. The intensity of haemosiderin deposition was higher in people with putaminal microinfarcts (P=0.015), arteriolosclerosis (P=0.022) and changes of perivascular attenuation (P<0.001), but no association was found with atheroma (P=0.13), arteriosclerosis (P=0.17) or microaneurysm (P=0.51), as shown in Table 1 and Figure 4.

## Relationship of focal haemosiderin to molecular markers of pathology, gliosis and tissue integrity in the putamen

CD68<sup>+</sup> microglia were predominantly of a highly branched morphology and were evenly distributed throughout the putamen and did not appear associated with haemosiderin deposition (P=0.69). A distinct subset of CD163<sup>+</sup> perivascular macrophages was detected in some cases and were significantly correlated with haemosiderin deposition (P=0.005). The density of GFAP immunoreactive astrocytes (P=0.261), myelin density (determined by immunostaining for MBP; P=0.35) and ferritin immunoreactive cells (P=0.79), predominantly oligodendrocytes and astrocytes, were not related to haemosiderin deposition.

# Relationship to clinical information and HFE genotype

Analysis of the extent of focal haemosiderin deposition was statistically analysed in relation to data related to

@ 2013 The Authors. Neuropathology and Applied Neurobiology published by John Wiley & Sons Ltd on behalf of British Neuropathological Society

NAN 2014; 40: 258-269

Table 1. Association between putaminal haemosiderin deposition, brain pathology scores, local vascular pathology measures and cerebrovascular risk factor clinical data

		Absent		Present		
		Median	IQR	Median	IQR	P
Global pathology	CAA	_	_	_	_	0.77
	Braak stage	_	_	_	_	0.88
	Senile plaque score	_	_	_	_	0.21
	Synucleinopathy	_	_	_	_	0.83
	Small vessel disease	1.6	0.8 - 2.6	1.7	0.9 - 3.0	0.36
	Lacunes	1.4	0.7 - 2.6	2.1	0.9 - 4.6	0.02
Local pathology	Arterial sclerosis	1.6	0.8 - 2.8	1.5	0.5-2.6	0.17
	Arteriolosclerosis	1.3	0.9 - 3.3	1.7	0.6 - 2.2	0.02
	Atheroma	0.5	0.9 - 4.6	1.8	0.6 - 2.7	0.13
	Microinfarcts	1.3	0.9 - 3.3	1.9	0.6 - 2.5	0.01
	FPVA	1.1	0.9 - 3.2	1.8	0.4 - 1.8	0.0003
Clinical risk factors	Age	_	_	_	_	0.01
	Gender	_	_	_	_	0.41
	Diabetes	_	_	_	_	0.90
	Stroke	_	_	_	_	0.45
	Heart disease	_	_	_	_	0.44
	Dementia	_	_	_	_	0.34

IQR, interquartile range; CAA, cerebral amyloid angiopathy; FPVA, focal perivascular attenuation.

brain weight, age and self-reported clinical parameters relevant to cardiovascular and cerebrovascular risk factors. Higher haemosiderin deposition was significantly associated with increasing age (Spearman's Rho = 0.22, P = 0.0016) and lower brain weight (P < 0.001), but was not associated with brain atrophy (P = 0.25), dementia (P = 0.34), diabetes (P = 0.90), gender (P = 0.68), myocardial infarction (P = 0.44), stroke (P = 0.45) and systemic hypertension (P = 0.49).

Previous HFE genotyping of the H63 locus in these individuals showed that 66.1% were homozygous for the wildtype allele (H/H), 30.4% were heterozygous (H/D) and 3.6% homozygous (D/D) [19]. Haemosiderin burden was not significantly higher in HFE H63D carriers compared with noncarriers (P < 0.053), although the relationship came close to conventional statistical significance. However this component of the study has rather limited power due to the small sample size for a genetic association analysis and needs to be repeated in a larger cohort.

## Correlation of pathological evidence of haemosiderin in the putamen with MRI evidence for microbleeds in other brain areas

Formalin fixed frontal lobe brain tissue coronal slices underwent MRI analysis at 3.0T in a custom built Perspex

chamber (Figure 2a), and showed profiles corresponding to typical microbleed signal voids (Figure 2b). The MRI method was optimized to ensure that the signal voids demonstrated most likely correspond to CMB as described in clinical imaging of living patients [2]. The use of an immersion oil was found to minimize artefacts associated with air and water interfaces and edge artefacts. Comparison of the frequency of CMB profiles in six cases selected with high frequency of putamen focal haemosiderin deposition and six cases selected with low deposition showed that more microbleeds (predominantly in a frontal white matter distribution) is shown in Table 2. The area of CMB in MRI images from cases with high putamen haemosiderin counts was significantly increased (P = 0.003).

#### **Discussion**

It is widely assumed that MRI CMB reflect extravasation of red blood cells from cerebral blood vessels, resulting in pericyte erythrophagocytosis, haemoglobin degradation and haemosiderin deposition [1-3,5]. In this populationbased neuropathology study we report the prevalence of putamen focal haemosiderin deposition assessed by light microscopy and show that it is significantly associated with indices of SVD, age and low brain weight. The HFE

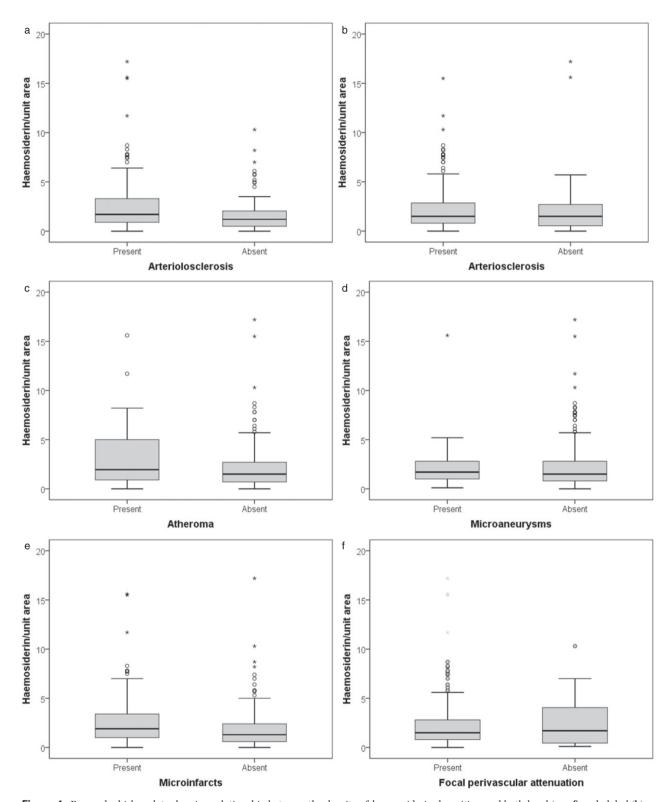

Figure 4. Box and whisker plots showing relationship between the density of haemosiderin deposition and both local (a,c-f) and global (b) measures of vascular pathology.

**Table 2.** Comparison of area of MRI CMB in frontal lobe tissue slices in brains characterized by high (6) and low (6) focal haemosiderin counts in the putamen

Area of MRI cerebral microbleeds (CMB pixels/total pixels)									
Category	Total CMB	IQR	25th centile	75th centile	P				
High putamen haemosiderin Low putamen haemosiderin	0.697 0.28	0.356 0.226	0.545 0.167	0.89 0.391	0.003				

H63D genotype was not significantly associated with severity of haemosiderin deposits in this cohort. We propose that accumulation of focal haemosiderin deposits in older peoples brains in part reflects the inability of the ageing brain to store ferritin iron released from ischemic damage to oligodendrocytes and other cells because of a reduced overall population of remaining healthy brain cells. Oligodendrocytes are recognized to be vulnerable to ischaemia during development but there is increasing evidence of similar vulnerability in adult white matter diseases [24]

Basal ganglia structures contain the highest concentration of iron in the brain [25]. Previous histological analysis of the putamen in the ageing population has suggested that haemosiderin deposition primarily occurs at the capillary level [3], in contrast we report a significantly higher number of haemosiderin deposits in periarterial/periarteriolar regions compared with pericapillary locations. This difference may reflect the large sample size, and population-based sampling, of the CFAS cohort investigated in this study, compared with the previous report (33 cases) [3].

Cerebral microbleeds are small MRI signal voids indicative of focal haemosiderin deposition. Several MRI studies have investigated the prevalence of microbleeds in the ageing population, and report CMB frequencies ranging from 3% to 38% [4,26-29]. In contrast to these MRI studies, we report histological detection of focal haemosiderin deposition in 99% of CFAS cases aged 65 years and over, suggesting that histology is currently a more sensitive technique for detecting haemosiderin in post mortem brain tissue than MRI analysis. MRI parameters for the detection of CMB vary between these studies and likely contribute to the wide range of prevalence reported. For example increasing the magnet strength from 1.5T to 3.0T has been shown to increase the number of detectable of CMB [30]. Emerging experience of imaging at higher field strengths suggest a predictable increase in rate of detection, and the apparent size of CMB detected [31]. However, in line with these imaging studies, we report a significant positive association between haemosiderin deposition and age [4,26–29]. Furthermore, consistent with MR CMB evidence from the Rotterdam Scan Study [4], but not the Age, Gene/Environment Susceptibility (AGES) Reykjavik Study [28] nor the Framingham Study [26], we report no significant association between gender and prevalence of focal haemosiderin deposits. Taken together these data support the hypothesis that haemosiderin deposits need to accumulate to a sufficient size, or ferromagnetic potential, in order to become detectable as MRI lesions. We suggest that there is no pathogenetic or qualitative difference between histological focal haemosiderin and MRI CMB, simply a matter of a 'size' threshold.

Increased focal haemosiderin deposition in brains from the CFAS population significantly correlates with indicators of SVD, including microinfarcts, arteriolosclerosis, lacunes and perivascular attenuation, concordant with data from population-based MRI analyses [27,29], but not measures of global neuropathology. In contrast to studies which suggest that the prevalence of CMB impacts cognitive function in stroke clinic patients [32,33] and a population-based ageing cohort [34], we report no significant correlation between focal haemosiderin deposition and dementia status. CMB are simultaneously located in a variety of brain regions, including subcortical white matter and the basal ganglia, in SVD patients [35,36]. In the current study, cases with the highest levels of haemosiderin deposition in the putamen also have MRIdetectable CMB in the frontal lobe, predominantly in the white matter, suggesting that CMB may reflect widespread SVD in the ageing brain. MRI-based correlations with dementia status derived from clinical case-control studies are not directly comparable to the present populationbased data as they likely select for cases with the high levels of haemosiderin that may be less frequent at a population level.

It is generally assumed that the CMB detected by MRI represent sites of microhaemorrhage which result in extravasation of erythrocytes and give rise to small foci of chronic blood products and haemosiderin deposition. This concept is curious as there is no established literature about similar minor spontaneous extravasations in peripheral tissues lying outside the blood-brain barrier. An evaluation of skin in the leg related to chronic venous stasis for example found perivascular haemosiderin to be infrequent and usually associated with local inflammation [37]. The microbleed literature often refers to an older study in which the presence of microaneurysms (of Ross Russell) was related to the presence of small haemorrhages [38]. However the 'small' haemorrhages described in that paper were detected macroscopically, not by microscopic examination, as lesions 'less than 30 mm in diameter' and they were present in patients with severe hypertension (defined as diastolic blood pressure > 110 mmHg accompanied by cardiomegaly). This study group from 1967 is likely to be very different from the present day elderly medicated population, and the type of lesion described is likely to be different from the small foci of haemosiderin detected by microscopy and as MRI CMB in the modern literature. In contrast to this idea of an origin from extravasation we propose that focal haemosiderin deposits may arise from local iron sources within the brain. Iron stored within ferritin, the iron storage protein, is predominantly associated with oligodendrocytes in the CNS [39]. Dysregulation of iron homeostasis can result in increased oxidative stress and ultimately neurodegeneration [40], therefore iron content in the CNS is strictly regulated by a number of proteins, including HFE [41]. The H63D polymorphism in the HFE gene is associated with increased iron uptake and ultimately iron overload [42-46]. In this study we were unable to demonstrate a significant association between the HFE H63D polymorphism and greater burden of haemosiderin deposition. Most of the H63D mutation detected was heterozygous, in which dysregulated iron uptake is less pronounced, and where increased iron uptake does not give rise to haemochromatosis. The cohort size is also rather small for a genetic association study. A more definitive test of our hypothesis, given the modest power to test it using these genetic data, would be to make direct measurements of brain iron content for comparison with data on CMB and microscopical focal haemosiderin deposits. There is also an urgent need for better histopathological studies to characterize the range and threshold of haemosiderin pathology that can give rise to an MRI microbleed artefact.

Haemosiderin deposition in this study was associated with elevated expression of CD163 immunoreactive perivascular cells, a haem scavenger receptor expressed by macrophages [47,48]. The lack of a characterized functional iron export pathway from the brain likely results in the perivascular accumulation of haemosiderin, some of which may be mobilizable via macrophage activity. While our data do not exclude the possibility that this is a response to extravasated erythrocytes we did not observe recent perivascular haemorrhage in any of our cases. The presence of perivascular haemosiderin in CADASIL cases, in which there is massive arteriolar fibrosis, no evidence of a clinical propensity for haemorrhage, and very severe ischaemic white matter degeneration, further supports the possibility that deposited iron can arise from damaged parenchyma rather than being vascular in origin. Of interest the chief neuropsychological correlates associated with CMB are precisely those now invoked as the core features of subcortical ischaemic encephalopathy related to small vessel ischaemia [33,49,50].

It is potentially important to distinguish CMB, and the pathological correlates of haemosiderin deposition, in different anatomical loci. CAA is associated with a high frequency of cortical MRI CMB [1]. Histopathology of CAA shows microaneurysm formation, inflammation, small perivascular bleeds and microinfarction [7]. Clinically CAA is undoubtedly a major risk factor for lobar haemorrhage. We therefore suggest that CMB in a cortical distribution likely do have a role as a biomarker for risk of clinical haemorrhage due to underlying CAA in older people at risk of that pathology. Our data, in contrast, are consistent with the hypothesis that white matter and basal ganglia focal haemosiderin/CMB deposits are frequently ischaemic in origin and have different biomarker implications. In terms of the predictions addressed in this study we have demonstrated that focal haemosiderin deposition is significantly associated with, predominantly local, indices of ischaemic SVD but not to neurodegeneration, large vessel disease and vascular pathology in other brain regions, and that people with a higher burden of focal haemosiderin deposits (and small vessel ischaemia) in the putamen have more CMB in other brain areas. Further clinical and pathological studies are needed to address this ischaemic hypothesis for the origin of CMB.

#### **Acknowledgements**

CFAS is funded by MRC UK.

#### Conflict of interest

None declared.

#### References

- 1 Fazekas F, Kleinert R, Roob G, Kleinert G, Kapeller P, Schmidt R, Hartung HP. Histopathologic analysis of foci of signal loss on gradient-echo T2\*-weighted MR images in patients with spontaneous intracerebral hemorrhage: evidence of microangiopathy-related microbleeds. *AJNR Am J Neuroradiol* 1999; 20: 637–42
- 2 Greenberg SM, Vernooij MW, Cordonnier C, Viswanathan A, Al-Shahi Salman R, Warach S, Launer LJ, Van Buchem MA, Breteler MM. Cerebral microbleeds: a guide to detection and interpretation. *Lancet Neurol* 2009; 8: 165–74
- 3 Fisher M, French S, Ji P, Kim RC. Cerebral microbleeds in the elderly: a pathological analysis. *Stroke* 2010; 41: 2782–5
- 4 Poels MM, Vernooij MW, Ikram MA, Hofman A, Krestin GP, van der Lugt A, Breteler MM. Prevalence and risk factors of cerebral microbleeds: an update of the Rotterdam scan study. *Stroke* 2010; 41: S103–6
- 5 Koennecke HC. Cerebral microbleeds on MRI: prevalence, associations, and potential clinical implications. *Neurology* 2006; 66: 165–71
- 6 Schrag M, McAuley G, Pomakian J, Jiffry A, Tung S, Mueller C, Vinters HV, Haacke EM, Holshouser B, Kido D, Kirsch WM. Correlation of hypointensities in susceptibility-weighted images to tissue histology in dementia patients with cerebral amyloid angiopathy: a postmortem MRI study. *Acta Neuropathol (Berl)* 2010; 119: 291–302
- 7 Maia L, Mackenzie I, Feldman H. Clinical phenotypes of cerebral amyloid angiopathy. J Neurol Sci 2007; 257: 23–30
- 8 Nachman RL, Rafii S. Platelets, petechiae, and preservation of the vascular wall. *N Engl J Med* 2008; **359**: 1261–70
- 9 Young VG, Halliday GM, Kril JJ. Neuropathologic correlates of white matter hyperintensities. *Neurology* 2008; 71: 804–11
- 10 Dichgans M, Holtmannspotter M, Herzog J, Peters N, Bergmann M, Yousry TA. Cerebral microbleeds in CADASIL: a gradient-echo magnetic resonance imaging and autopsy study. Stroke 2002; 33: 67–71
- 11 Dichgans M, Mayer M, Uttner I, Brüning R, Müller-Höcker J, Rungger G, Ebke M, Klockgether T, Gasser T. The phenotypic spectrum of CADASIL: clinical findings in 102 cases. *Ann Neurol* 1998; 44: 731–9

- 12 Leitner DF, Connor JR. Functional roles of transferrin in the brain. *Biochim Biophys Acta* 2012; **1820**: 393–402
- 13 Morris C, Candy J, Keith A, Oakley A, Taylor G, Pullen R, Bloxham C, Gocht A, Edwardson JA. Brain iron homeostasis. *J Inorg Biochem* 1992; 47: 257–65
- 14 Xu J, Jia Z, Knutson M, Leeuwenburgh C. Impaired iron status in aging research. *Int J Mol Sci* 2012; 13: 2368–86
- 15 Iancu T. Ultrastructural aspects of iron storage, transport and metabolism. *J Neural Transm* 2011; **118**: 329–35
- 16 Sebastiani G, Pantopoulos K. Disorders associated with systemic or local iron overload: from pathophysiology to clinical practice. *Metallomics* 2011; **3**: 971–86
- 17 Wharton S, Brayne C, Savva G, Matthews F, Forster G, Simpson J, Lace G, Ince P. Epidemiological neuropathology: The MRC Cognitive Function and Ageing Study experience. *J Alzheimers Dis* 2011; **25**: 359–72
- 18 Esiri M, Matthews F, Brayne C, Ince P. Pathological correlates of late-onset dementia in a multicentre, community-based population in England and Wales. *Lancet* 2001; **357**: 169–75
- 19 Mirra SS, Heyman A, McKeel D, Sumi SM, Crain BJ, Brownlee LM, Vogel FS, Hughes JP, van Belle G, Berg L. The Consortium to Establish a Registry for Alzheimer's Disease (CERAD). Part II. Standardization of the neuropathologic assessment of Alzheimer's disease. Neurology 1991; 41: 479–86
- 20 Braak H, Alafuzoff I, Arzberger T, Kretzschmar H, Del Tredici K. Staging of Alzheimer disease-associated neurofibrillary pathology using paraffin sections and immunocytochemistry. Acta Neuropathol (Berl) 2006; 112: 389–404
- 21 Gebril OH, Kirby J, Savva G, Brayne C, Ince PG. HFE H63D, C282Y and AGTR1 A1166C polymorphisms and brain white matter lesions in the aging brain. *J Neurogenet* 2011; **25**: 7–14
- 22 Matthews FE, Brayne C, Lowe J, McKeith I, Wharton SB, Ince P. Epidemiological pathology of dementia: attributable-risks at death in the Medical Research Council Cognitive Function and Ageing Study. *PLoS Med* 2009: 6: e1000180
- 23 Matthews F, Brayne C, Medical Research Council Cognitive Function and Ageing Study Investigators. The incidence of dementia in England and Wales: findings from the five identical sites of the MRC CFA Study. PLoS Med 2005; 2: e193
- 24 Lassmann H. Hypoxia-like tissue injury as a component of multiple sclerosis lesions. J Neurol Sci 2003; 206: 187–91
- 25 Bilgic B, Pfefferbaum A, Rohlfing T, Sullivan EV, Adalsteinsson E. MRI estimates of brain iron concentration in normal aging using quantitative susceptibility mapping. *Neuroimage* 2012; **59**: 2625–35
- 26 Jeerakathil T, Wolf PA, Beiser A, Hald JK, Au R, Kase CS, Massaro JM, DeCarli C. Cerebral microbleeds: prevalence and associations with cardiovascular risk factors in the Framingham Study. Stroke 2004; 35: 1831–5

- 27 Roob G, Schmidt R, Kapeller P, Lechner A, Hartung HP, Fazekas F. MRI evidence of past cerebral microbleeds in a healthy elderly population. *Neurology* 1999; 52: 991–4
- 28 Sveinbjornsdottir S, Sigurdsson S, Aspelund T, Kjartansson O, Eiriksdottir G, Valtysdottir B, Lopez OL, van Buchem MA, Jonsson PV, Gudnason V, Launer LJ. Cerebral microbleeds in the population based AGES-Reykjavik study: prevalence and location. *J Neurol Neurosurg Psychiatry* 2008; 79: 1002–6
- 29 Vernooij MW, van der Lugt A, Ikram MA, Wielopolski PA, Niessen WJ, Hofman A, Krestin GP, Breteler MM. Prevalence and risk factors of cerebral microbleeds: the Rotterdam Scan Study. Neurology 2008; 70: 1208–14
- 30 Nandigam RN, Viswanathan A, Delgado P, Skehan ME, Smith EE, Rosand J, Greenberg SM, Dickerson BC. MR imaging detection of cerebral microbleeds: effect of susceptibility-weighted imaging, section thickness, and field strength. *AJNR Am J Neuroradiol* 2009; 30: 338–43
- 31 Versluis MJ, Webb AG, van Buchem MA. Detection of cerebral microbleeds: physical principles, technical aspects and new developments. In *Cerebral Microbleeds*. Ed D Werring. Cambridge: Cambridge University Press, 2011; 13–21
- 32 Gregoire SM, Smith K, Jager HR, Benjamin M, Kallis C, Brown MM, Cipolotti L, Werring DJ. Cerebral microbleeds and long-term cognitive outcome: longitudinal cohort study of stroke clinic patients. *Cerebrovasc Dis* 2012; 33: 430–5
- 33 Werring DJ, Frazer DW, Coward LJ, Losseff NA, Watt H, Cipolotti L, Brown MM, Jager HR. Cognitive dysfunction in patients with cerebral microbleeds on T2\*-weighted gradient-echo MRI. *Brain* 2004; **127**: 2265–75
- 34 Poels MM, Ikram MA, van der Lugt A, Hofman A, Niessen WJ, Krestin GP, Breteler MM, Vernooij MW. Cerebral microbleeds are associated with worse cognitive function: the Rotterdam Scan Study. *Neurology* 2012; **78**: 326–33
- 35 Lee SH, Bae HJ, Ko SB, Kim H, Yoon BW, Roh JK. Comparative analysis of the spatial distribution and severity of cerebral microbleeds and old lacunes. *J Neurol Neurosurg Psychiatry* 2004; 75: 423–7
- 36 Roob G, Lechner A, Schmidt R, Flooh E, Hartung HP, Fazekas F. Frequency and location of microbleeds in patients with primary intracerebral hemorrhage. *Stroke* 2000; **31**: 2665–9
- 37 Caggiati A, Rosi C, Franceschini M, Innocenzi D. The nature of skin pigmentations in chronic venous insufficiency: a preliminary report. Eur J Vasc Endovasc Surg 2008; 35: 111–18
- 38 Cole F, Yates P. Intracerebral microaneurysms and small cerebrovascular lesions. *Brain* 1967; **90**: 759–68
- 39 Connor JR, Menzies SL, St Martin SM, Mufson EJ. Cellular distribution of transferrin, ferritin, and iron in normal

- and aged human brains. J Neurosci Res 1990; 27: 595–611
- 40 Salvador GA, Uranga RM, Giusto NM. Iron and mechanisms of neurotoxicity. *Int J Alzheimers Dis* 2010; 2011: 720658
- 41 Levenson CW, Tassabehji NM. Iron and ageing: an introduction to iron regulatory mechanisms. Ageing Res Rev 2004; 3: 251–63
- 42 Beutler E, Felitti V, Gelbart T, Ho N. Genetics of iron storage and hemochromatosis. *Drug Metab Dispos* 2001; **29**: 495–9
- 43 Connor JR, Lee SY. HFE mutations and Alzheimer's disease. *J Alzheimers Dis* 2006; **10**: 267–76
- 44 Feder JN, Gnirke A, Thomas W, Tsuchihashi Z, Ruddy DA, Basava A, Dormishian F, Domingo R Jr, Ellis MC, Fullan A, Hinton LM, Jones NL, Kimmel BE, Kronmal GS, Lauer P, Lee VK, Loeb DB, Mapa FA, McClelland E, Meyer NC, Mintier GA, Moeller N, Moore T, Morikang E, Prass CE, Quintana L, Starnes SM, Schatzman RC, Brunke KJ, Drayna DT, Risch NJ, Bacon BR, Wolff RK. A novel MHC class I-like gene is mutated in patients with hereditary haemochromatosis. Nat Genet 1996; 13: 399–408
- 45 Hanson EH, Imperatore G, Burke W. HFE gene and hereditary hemochromatosis: a HuGE review. Human Genome Epidemiology. *Am J Epidemiol* 2001; **154**: 193–206
- 46 Nandar W, Connor JR. HFE gene variants affect iron in the brain. *J Nutr* 2011; 141: 7298–398
- 47 Kristiansen M, Graversen JH, Jacobsen C, Sonne O, Hoffman HJ, Law SK, Moestrup SK. Identification of the haemoglobin scavenger receptor. *Nature* 2001; 409: 198–201
- 48 Van Gorp H, Van Breedam W, Van Doorsselaere J, Delputte PL, Nauwynck HJ. Identification of the CD163 protein domains involved in infection of the porcine reproductive and respiratory syndrome virus. *J Virol* 2010: **84**: 3101–5
- 49 Román G, Erkinjuntti T, Wallin A, Pantoni L, Chui H. Subcortical ischaemic vascular dementia. *Lancet Neurol* 2002; 1: 426–36
- 50 Hachinski V, Iadecola C, Petersen R, Breteler M, Nyenhuis D, Black S, Powers W, DeCarli C, Merino J, Kalaria R, Vinters H, Holtzman D, Rosenberg G, Wallin A, Dichgans M, Marler J, LeBlanc G. National Institute of Neurological Disorders and Canadian-Stroke Network Vascular Cognitive Impairment harmonisation standards. Stroke 2006; 37: 2220–41

Received 21 January 2013 Accepted after revision 10 May 2013 Published online Article Accepted on 16 May 2013