**GUIDELINE** 

# MRI of the lung (1/3): methods

J. M. Wild • H. Marshall • M. Bock • L. R. Schad • P. M. Jakob • M. Puderbach • F. Molinari • E. J. R. Van Beek • J. Biederer

Received: 16 December 2011 / Revised: 11 April 2012 / Accepted: 16 April 2012 / Published online: 13 June 2012 © The Author(s) 2012. This article is published with open access at Springerlink.com

Abstract Proton magnetic resonance imaging (MRI) has recently emerged as a clinical tool to image the lungs. This paper outlines the current technical aspects of MRI pulse sequences, radiofrequency (RF) coils and MRI system requirements needed for imaging the pulmonary parenchyma and vasculature. Lung MRI techniques are presented as a "technical toolkit", from which MR protocols will be composed in the subsequent papers for comprehensive imaging of lung disease and function (parts 2 and 3). This paper is pitched at MR scientists, technicians and radiologists who are interested in understanding and establishing lung MRI

J. M. Wild (⊠) • H. Marshall Academic Radiology, Royal Hallamshire Hospital Sheffield, University of Sheffield, Sheffield S10 2JF, UK e-mail: j.m.wild@sheffield.ac.uk

M. Bock Radiology—Medical Physics, University Hospital Freiburg, Breisacher Straße 60a, 79106 Freiburg, Germany

L. R. Schad Computer Assisted Clinical Medicine, Heidelberg University, Theodor-Kutzer-Ufer 1-3, 68167 Mannheim, Germany

P. M. Jakob
Department of Experimental Physics 5, University of Würzburg, Am Hubland,
97074 Würzburg, Germany

M. Puderbach Department of Radiology, German Cancer Research Center (DKFZ), Im Neuenheimer Feld 280, 69120 Heidelberg, Germany methods. Images from a 1.5 T scanner are used for illustration of the sequences and methods that are highlighted. *Main Messages* 

- Outline of the hardware and pulse sequence requirements for proton lung MRI
- Overview of pulse sequences for lung parenchyma, vascular and functional imaging with protons
- Demonstration of the pulse-sequence building blocks for clinical lung MRI protocols

Keywords MRI · Lung · Proton

M. Puderbach
Department of Diagnostic and Interventional Radiology,
Chest Clinics at University Hospital Heidelberg,
Amalienstraße 5,
69126 Heidelberg, Germany

F. Molinari Department of Radiology, C. H. R. U. Lille, Hôpital Calmette, Boulevard du Prof. J. Leclercq, 59037 Lille, France

E. J. R. Van Beek Clinical Research Imaging Centre, University of Edinburgh, 47 Little France Crescent, Edinburgh EH16 4TJ, UK

J. Biederer Department of Diagnostic Radiology, University Hospital Schleswig-Holstein, Campus Kiel, Arnold-Heller-Straße 3, Haus 23, 24105 Kiel, Germany

# Introduction

Proton magnetic resonance imaging (MRI) has recently emerged as a clinical tool to image the lungs. This paper outlines the current technical aspects of MRI pulse sequences, radiofrequency (RF) coils and MRI system requirements needed for imaging the pulmonary parenchyma and vasculature. Lung MRI techniques are presented as a "technical toolkit", from which MR protocols will be composed in the subsequent papers for comprehensive imaging of lung disease and function [1, 2].

This paper is pitched at MR scientists, technicians and radiologists who are interested in understanding and establishing lung MRI methods.

Images from 1.5 T and 3 T clinical scanners are used for illustration of the sequences and methods that are highlighted. This paper does not cover the methodology for hyperpolarised gas MRI of the lungs. Although highly attractive for the possibility of studying physiological processes such as lung ventilation, this technique requires sophisticated polarisation and multinuclear RF hardware, which is currently of limited access in routine clinical practice.

## Physical lung properties relevant to MRI

The physical properties of lung parenchyma are very different from those of tissue such as liver or brain. For MRI of the lung, two of these tissue properties are of highest importance: the low density and the susceptibility differences between tissue and air.

In healthy lungs the tissue density is  $0.1 \text{ g/cm}^3$ , which is about tenfold lower than in other tissues. As the MR signal is directly proportional to the tissue proton density, even under perfect imaging conditions (i.e. neglecting relaxation effects), the MR signal of the lung is ten-times weaker than that of adjacent tissues. The low signal-to-noise ratio (SNR) makes structural proton MRI of the lung microstructure challenging: to increase the SNR, signal averaging can be employed, but this increases the image acquisition times beyond 10 min per data set, which would make the protocols unsuitable for clinical routine. SNR can be increased with larger voxel sizes; however, smaller lesions such as peripheral lung metastases might not be visible due to partial volume effects.

Oxygen in air is paramagnetic and tissue is diamagnetic, which leads to a bulk magnetic susceptibility difference ( $\Delta \chi =$ 8 ppm) at lung-air interfaces. At each tissue interface the susceptibility difference forms a static local field gradient. The multiple microscopic surfaces presented by the airways and alveoli in the lungs thus create highly inhomogeneous local magnetic field gradients on a spatial scale smaller than the size of a typical imaging voxel (2-5 mm). These microscopic field gradients lead to a rapid dephasing in gradient echo imaging; this signal decay is typically described by an apparent transverse relaxation time T2\*, which can be as short as 2 ms or less at  $B_0 = 1.5$  T. Thus, gradient echo MRI of lung parenchyma becomes highly challenging and requires pulse sequences with short echo times (TE<1-2 ms).

As the magnetic field inhomogoneity increases with  $B_0$ , even shorter T2\* of about 0.5 ms are found at 3  $T^1$ . The expected SNR gain of 3 T over 1.5 T can often not be realised, because it requires that TE is shortened accordingly. With identical pulse sequences, a shorter TE can only be achieved if more powerful gradient systems are used, but current 3 T MR systems often utilise the same gradient units as high-end 1.5 T systems (Fig. 1).

Low-field MRI at  $B_0=0.5$  T or less has some potential advantages for lung MRI with respect to the magnetic inhomogeneity [3], and promising results have been demonstrated

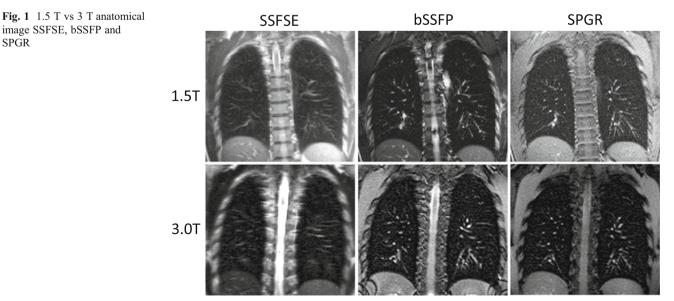

SPGR

with low-field MRI as a non-ionising alternative to chest Xray [4]. Low field strength does however require signal averaging to recover signal to noise, leading to longer imaging times, which is less attractive from a clinical perspective. The methods in this paper are focused on implementation at 1.5 T, as it represents a readily achievable optimal field strength for lung MRI.

Most of the methods outlined here involve imaging during a breath-hold of typically less than 20 s duration. Breath-hold is achieved either in end-expiration or in full inspiration. The state of lung inflation plays a role, in that the signal intensity from the lung parenchyma is higher at expiration. During expiration the relative density of protons in a voxel of parenchyma is increased, and the bulk volume magnetic susceptibility difference is reduced as air is expelled. If, on the other hand, high contrast to noise between the pulmonary vessels or nodules is sought, imaging at full inspiration can provide a darker background (Fig. 2).

## **Respiratory motion**

In order to reliably acquire images at defined stages during respiration (e.g. in full inspiration), respiratory or spirometric triggering and gating can be used. Synchronisation of the image acquisition to the respiratory cycle requires the acquisition of a signal that is proportional to the respiratory state of the lung; in MRI this is achieved using either external hardware or the MR signal of the lung itself. The MR manufacturers often provide pneumatic bellows for this purpose, however, MR compatible pneumotachographs have also been used [5].

Alternatively, so-called navigator echoes can be applied to measure the breathing motion directly via MRI. Here, either a dedicated 90-180° spin echo excitation or a pencil beam readout is used to measure the MR signal orthogonal to the base of the diaphragm. A sub-second self-navigator scan can also be integrated into the imaging sequence [7] to provide the motion information. Thus, the motion of the

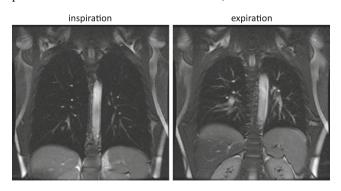

Fig. 2 Balanced steady state free precession (bSSFP) images at full inspiration and full expiration

diaphragm is detected and can be used for retrospective gating of scans during the free-breathing cycle [6]. A navigator signal can also be extracted from free-breathing non-gated twodimensional (2D) lung images as long as the acquisition time is fast compared with the motion of the diaphragm.

## **Pulse sequences**

Modern MR systems are equipped with gradient systems that offer a gradient strength of 40 mT/m or more with slew rates of more than 200 mT/m/ms; thus, for a typical spatial resolution of 1–3 mm, very short echo times of TE<1.5 ms can be realised with gradient echo sequences. At 1.5 T it is possible to acquire images that highlight regional fibrosis and parenchymal density. There are three basic sequences that have been found to be very effective for lung imaging. All share the common features of short TEs and short acquisition time needed when imaging the lungs and all can benefit from the judicious use of parallel imaging [8]. They can be used with or without respiratory gating, so that application during free-breathing or breath-hold is possible.

# Spoiled gradient echo (FLASH, SPGR, FFE)

The spoiled gradient echo sequence is conceptually the simplest imaging pulse sequence, and has been proven to be very robust in clinical practice. Essentially, the sequence acquires a gradient echo after RF excitation with a low flip angle RF pulse ( $\alpha < 90^\circ$ ), and destroys the remaining magnetisation after the data acquisition (spoiling). The sequence is inherently T2\*-weighted, and depending on TR and  $\alpha$ either an additional spin density weighting or a T1weighting can be achieved. As lung T2\* values are short, a TE of 1 ms or less needs to be used to detect signal from lung parenchyma; furthermore, very low flip angles of  $\alpha <$ 10° need to be applied to minimise T1 weighting due to the relatively long T1 of lung parenchyma (1,300 ms at 1.5 T). Use of an asymmetric echo (~30%) and partial Fourier reconstruction in the frequency encoding direction with a high bandwidth > 60 kHz ensure TEs  $\leq$  1 ms can be met.

The sequence has multiple applications in lung MRI; for anatomical imaging, it can be used for 2D and 3D acquisitions with or without fat suppression. Non-contrast-enhanced images are preferably acquired without fat suppression to facilitate the detection of lymph nodes surrounded by mediastinal fat. After injection of a T1-shortening contrast agent (e.g. Gd-DTPA) and with application of fat suppression, lymph nodes are emphasised within the suppressed background of the mediastinal fat [9].

Combination of the gradient echo sequence with parallel imaging methods and/or slice interpolation techniques (e.g.

VIBE), enable full lung volume coverage with slices of 5 mm within short acquisition times of a breath-hold. Dynamic repetitive acquisitions at low resolution provide a robust means of assessment of lung wall motion for investigation of dynamic lung volumes [10], tumour motion for radiotherapy planning [11] and paradoxical diaphragmatic motion.

A heavily T1-weighted 3D spoiled gradient echo sequence with short TR and high  $\alpha$  is the starting point for any contrast-enhanced structural imaging in the lung, with high flip angles an excellent suppression of non-enhancing anatomical regions can be achieved. Sequence parameters for pulmonary MR angiography and perfusion imaging will be dealt with in the section on contrast enhancement.

# **Balanced steady state free precession** (bSSFP—TrueFISP, FIESTA, BFE)

The bSSFP sequence is structurally very similar to the spoiled gradient echo sequence; however, as it does not spoil but instead re-focuses the transverse magnetisation at the end of each TR interval, it makes more efficient use of the available magnetisation. Within each TR all gradient dephasing is refocused (balanced), and by using RF pulses with alternating phases (i.e. the magnetisation is flipped back and forth), a highly coherent steady state can be achieved. Compared with the spoiled gradient echo sequence, the propagation of transverse coherence leads to a more complex contrast behaviour, and for short TR the contrast is proportional to the ratio T2/T1. Balanced SSFP sequences use higher flip angles (about 70°), which lead to a stronger signal, but also to higher specific absorption rate (SAR) values. Balanced SSFP sequences are susceptible to off-resonance and field inhomogeneities, which is manifested as so-called banding artefacts where one to several dark bands occur.

The fast bSSFP sequence has found many applications, in particular in cardiac MRI, but it can also be applied to anatomical lung imaging [12]. The similarity of the bSSFP sequence to the spoiled gradient echo sequence also means that short TE and TR can be realised so that it is well adapted for rapid imaging within the time window of a breath-hold. High readout bandwidths of 100 kHz are typically used to maximise magnetisation recycling and to minimise TR, which reduces the size of the off-resonance banding artefacts. The inherent T2/T1 contrast of the sequence [13] makes it highly effective for imaging blood and mucus with their long T2 when compared with tissue. Furthermore, a multi-slice or 3D bSSFP protocol can be used as a quick and contrast-free means of generating a pulmonary angiogram [14].

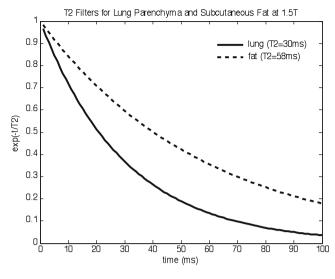

Fig. 3 T2 filter for SSFSE

#### Single-shot fast spin echo (RARE/HASTE, Turbo FSE)

The single-shot fast spin echo sequence (SSFSE) or RARE sequence [15] uses spin echoes (compared with FLASH and bSSFP, which utilise gradient echoes) and is thus conceptually different from the previous imaging sequences. To make the spin-echo acquisition suitable for rapid imaging, a train of spin echoes is created by repeated refocusing of the first spin echo. Thus, all lines in k-space are acquired in a single echo train.

The SSFSE sequence is advantageous for lung imaging as the train of 180° pulses refocuses any field inhomogeneity so that the images become T2-weighted. The degree of T2-weighting is determined by the echo time of the central k-space line (effective TE), which can be adjusted through the choice of different k-space sampling patterns (Fig. 3).

Echo times of the order of the T2 of lung parenchyma (about 40 ms at 1.5 T) are still suitable for lung imaging. Compared with the sub-millisecond echo times needed for the gradient echo sequences such a longer TE is easier to realise; however, with an inter-echo spacing of about 4 ms, a typical echo train for an image with 192 phase encoding

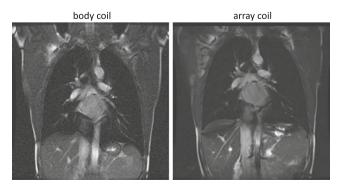

Fig. 4 Body coil vs array coil

**Fig. 5** SSFSE with and without parallel imaging

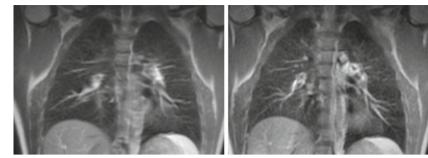

Echo train length 192

PPI, R=2, Echo train length 96

steps still amounts to  $192 \times 4$  ms=768 ms. In the later echoes of this echo train, the T2 decay will lead to significant signal reductions. The T2 decay in the PE direction also leads to a filter effect in k-space that manifests as blurring in the images. Thus, it is advantageous to reduce the number of measured k-space lines, which can effectively be achieved by combinations of half-Fourier encoding, rectangular FOV selection (e.g. in axial orientation, PE is chosen in anteriorposterior direction) and parallel imaging.

The large number of 180° pulses in the SSFSE echo train also leads to high amounts of energy deposition (high SAR levels), which make the use of SSFSE at 3 T difficult, as SAR increases with the square of the field strength.

Another option to reduce signal blurring in the PE direction is the segmentation of k-space. Therefore, not all kspace lines are acquired in one echo train, but only a fraction N is sampled, and the acquisition is repeated N times to cover the complete k-space. Segmentation significantly prolongs the acquisition time, but is often required when a spatial resolution of 1 mm or better is needed or respiratory-triggered acquisition is needed for uncooperative patients.

The SSFSE sequence can be combined with magnetisation preparation modules such as fat saturation, inversion recovery preparation or even diffusion weighting to impart additional contrast weighting to the images.

#### RF coils and parallel imaging

At a field strength of 1.5 T, the MR system's body coil provides a relatively homogeneous transmit field, delivering a uniform flip angle over the FOV of the lung. At 3 T, flip angles in the thorax are no longer homogeneous, which is a consequence of the shorter RF wavelength. In principle, the body coil can be used as a receive coil for lung imaging, but a significantly higher SNR is achieved with a local receive coil array that is optimised for MRI of the thorax (Fig. 4). Typically, thoracic MR coils consist of an anterior flexible part and a posterior part that is embedded in the patient table. Depending on the number of available receiver channels, the coil arrays consist of 2–16 coil elements each.

Elements are arranged in rows and columns to be able to accelerate the image acquisition in all directions using parallel imaging.

Parallel imaging methods [8, 16] exploit the spatial sensitivity patterns of an array of coils to accelerate the image acquisition by factor R. Essentially, every coil in the array has an intrinsic spatial encoding of the MR signal, if the sensitivities of the coil elements are spatially discrete. Parallel imaging is useful in lung MRI, where faster acquisition times can reduce breath-hold durations and increase temporal resolution in time-resolved contrast studies. Parallel imaging is particularly useful in SSFSE imaging, as it shortens the echo train length [17] and the associated k-space filter thus reducing blurring (Fig. 5). At 3 T, parallel imaging can help reduce SAR of a SSFSE sequence, which can also allow a shorter echo time [18].

Parallel imaging should however be used carefully, because the acceleration achieved with parallel imaging comes at the price of a reduced SNR: an *R*-fold faster acquisition lowers the SNR by  $\sqrt{R}$  and g-factor noise amplification further reduces SNR in a spatially varying manner. As lung parenchyma SNR is intrinsically low, high acceleration factors of *R*>4 as used in cardiac imaging are not achievable in lung imaging. As such, coils with a large number of elements are not essential for the parallel imaging of the lung (even though they can help to increase the local SNR without parallel imaging) and acceleration factors of  $R \le 2$  in either phase-encode or slice selection/encode directions are appropriate.

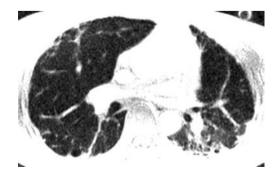

Fig. 6 UTE at 1.5 T in a patient with interstitial lung disease

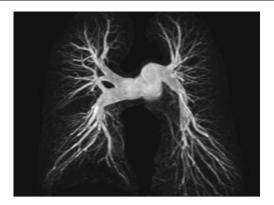

Fig. 7 Breath-hold CE pulmonary MRA

An important detail of parallel imaging is the method of coil sensitivity calibration, which is needed to determine the sensitivity profiles of the coils for image reconstruction. As the lungs are prone to movement, a method with integrated or auto-calibration is preferable (e.g. GRAPPA [16], auto-SENSE, FLEX). A sequence that requires a separate sensitivity scan is potentially prone to artefacts due to spatial misregistration of calibration information with imaging data.

### Ultra-short echo time (UTE) imaging

Originally proposed by Bergin et al. [19] for lung parenchyma imaging, ultra-short echo time sequences have recently become available that use radial k-space sampling to shorten the echo times well below 1 ms. At a TE of 100 µs and less, the short T2\* of lung parenchyma is less of a constraint, and MR images with parenchymal sensitivity can be acquired. Twodimensional UTE sequences [19] require twice the number of RF pulses in order to achieve slice selection, which doubles the acquisition time. Furthermore, the T2\* decay of the parenchymal signal introduces a k-space filter in the frequency encode direction (akin to that experienced in the phase encode direction in SSFSE imaging) which limits the achievable spatial resolution well below the nominal one. Nevertheless, UTE imaging shows promise for lung MRI, because a proton density contrast can be achieved that resembles that of CT. Furthermore, this pulse sequence enables visualisation of

parenchymal lung disease, which has so far been impossible with MRI (Fig. 6).

#### **Contrast enhancement**

High-quality pulmonary angiograms can be obtained at breath-hold with injection of T1-shortening contrast agents such as Gd-DTPA using heavily T1-weighted 3D GRE sequences [20]. The pulse sequence of choice for highresolution 3D pulmonary MRA is a spoiled gradient echo (FLASH, SPGR, FFE) with the shortest possible TR and TE and high readout bandwidth. Modest parallel imaging can improve the spatial resolution for a given breath-hold duration [21] (Fig. 7).

For an adult patient, the typical imaging parameters for a coronal 3D data set are: TR=2.5-3 ms, TE=1.0-1.5 ms,  $\alpha$ = 30-40°, matrix: 40×192×256, FOV: 460 mm, parallel imaging factor *R*=2. Centric elliptic phase encoding [22], with the scan acquisition starting at peak enhancement ensures maximum SNR and optimal separation of arterial and venous phases. Typical contrast doses used are for example 0.2 mmol/kg body weight Gd-BT-DO3A followed by a 20 ml saline flush injected at 5 ml/s.

The time from injection of the contrast agent to start of acquisition can be optimised with a time-resolved bolustraining scan following injection of a 1-ml bolus of contrast agent. Alternatively, a time-resolved 3D acquisition with view sharing such as a TRICKS sequence [23] can be used, which additionally delineates the arterial and venous regional haemodynamics, regional perfusion defects and cardiac shunts. With TRICKS, k-space data are shared between successive data sets, which leads to minor temporal interpolation artefacts—thus, TRICKS data should be used with care when a rapid signal change is observed (as, for example, during bolus arrival) (Fig. 8).

Quantitative T1-weighted perfusion images can be obtained by using a time-resolved low spatial resolution version of the sequences described above. Here, typical imaging parameters would be: TR=2.0-2.5 ms, TE=0.8-1.0 ms,  $\alpha$ =30-40°, matrix: 32×96×128, FOV: 460 mm.

With a temporal resolution of better than 1 s per 3D data set this technique allows the generation of contrast

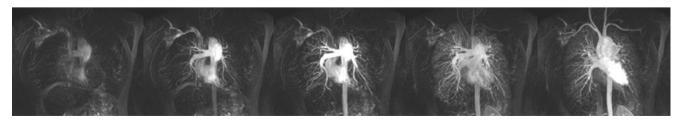

Fig. 8 Time-resolved bolus passage TRICKS data set

Fig. 9 Parametric maps of perfusion

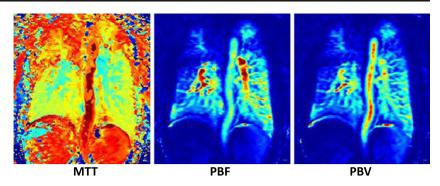

passage kinetics curves and parametric maps of regional blood flow, volume and transit times. Again, parallel imaging and view sharing can enhance the temporal resolution. The contrast agent dose should be less than is needed for the pulmonary angiogram; for example, 0.05 mmol/kg Gd-BT-DO3A + 20 ml saline flush at 5 ml/s provides robust results in patients with pulmonary vascular disease. If fully quantitative maps of pulmonary blood volume (PBV), blood flow (PBF) and transit time (MTT) are sought, a deconvolution with an arterial input function (AIF) measured in the larger arteries is required. For this, weaker doses still may be needed to ensure a linear signal response between contrast concentration and the signal of the AIF due to T1-weighting [24] (Fig. 9).

## Functional sensitivity of proton lung MRI

The basic pulse sequences outlined above can be further sensitised to physiological processes. Their signal can be modulated by respiration, blood flow, and inhalation of

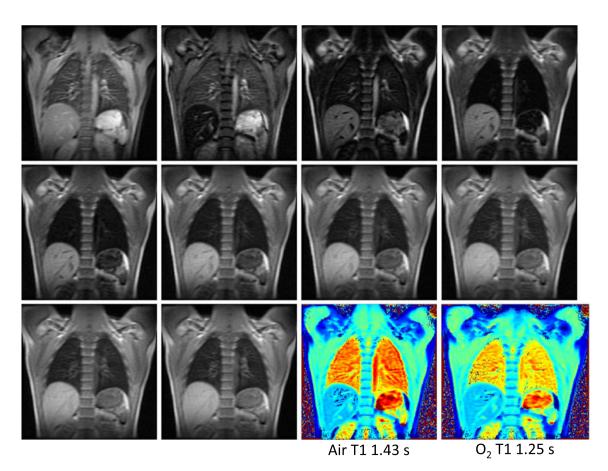

Fig. 10 A series of images acquired during inversion recovery at different inversion times with a Look-Locker sequence and the resulting T1 maps obtained breathing air and oxygen

oxygen to give functional information. Techniques for functional lung MRI are briefly outlined.

# Oxygen-enhanced <sup>1</sup>H MRI

When a subject breathes pure oxygen instead of room air, the paramagnetic oxygen shortens the T1 of the blood, plasma and tissue in the lungs. This T1-shortening leads to a signal enhancement, which can be quantified with parametric maps with an inherent ventilation and perfusion weighting. Two strategies for ventilation and perfusion imaging have been proposed:

The first technique is semi-quantitative and utilises an inversion-recovery HASTE sequence. The 2D HASTE readout uses a short echo time to visualise the lung parenchyma; however, prior to the data acquisition a non-selective inversion pulse is applied followed by an inversion delay TI to impart an additional T1 contrast on the HASTE image. A global inversion pulse should be used rather than a slice selective one to avoid inflow effects of blood with a different magnetisation history [25]. The TI is chosen so that the signal from the perfused pulmonary vascular bed is nulled when breathing room air (at the T1 of the lung parenchyma 1,100-1,300 ms at 1.5 T [26],  $TI=0.69 \times T1=700-900$  ms). Pure oxygen is then administered via a tight-fitting face mask, which reduces the mean T1 of the lung plasma and tissue, and a signal enhancement is seen in the IR-HASTE images [27]. The technique is implicitly ventilation- and perfusion-weighted and thus represents an indirect way of measuring both aspects of lung function. The method can be made more quantitative with T1 mapping which uses the inversion pulse as IR-HASTE, but a series of low flip angle FLASH images (Look-Locker sequence [28]). This allows quantitative inferal of lung tissue/plasma partial pressure of oxygen  $(p0_2)$  to be made [29, 30]. A series of Look-Locker images is shown in Fig. 10, together with the T1 maps of the lung for both room air and pure oxygen breathing.

An alternative method uses a bSSFP sequence to repeatedly acquire images from the same slice [31]. The time course of the signal is then analysed by Fourier decomposition giving images which are weighted by lung perfusion at a frequency of around 1 Hz (the pulse rate) and images which are weighted at a lower frequency ( $\sim 0.2$  Hz) by respiratory motion. Thus, ventilation and perfusionweighted images can be derived from that slice [32]. To implement the bSSFP method, high SNR is paramount, which can be achieved using centric encoding and acquisition during the transient steady state and a magnetisation flip back pulse after each acquisition. **Open Access** This article is distributed under the terms of the Creative Commons Attribution License which permits any use, distribution, and reproduction in any medium, provided the original author(s) and the source are credited.

## References

- Biederer J, Beer M, Hirsch W, Wild J, Fabel M, Puderbach M et al (2012) MRI of the lung (2/3). Why... when... how? Insights Imaging, epub Feb 13; doi:10.1007/s13244-011-0146-8
- Biederer J, Mirsadraee S, Beer M, Molinari F, Hintze C, Bauman G et al (2012) MRI of the lung (3/3)—current applications and future perspectives. Insights Imaging. doi:10.1007/s13244-011-0142-z
- Muller CJ, Loffler R, Deimling M, Peller M, Reiser M (2001) MR lung imaging at 0.2 T with T1-weighted true FISP: native and oxygen-enhanced. J Magn Reson Imaging 14(2):164–168
- Anjorin A, Schmidt H, Posselt HG, Smaczny C, Ackermann H, Deimling M et al (2008) Comparative evaluation of chest radiography, low-field MRI, the Shwachman-Kulczycki score and pulmonary function tests in patients with cystic fibrosis. Eur Radiol 18(6):1153– 1161
- Arnold JF, Morchel P, Glaser E, Pracht ED, Jakob PM (2007) Lung MRI using an MR-compatible active breathing control (MR-ABC). Magn Reson Med 58(6):1092–1098
- Oechsner M, Pracht ED, Staeb D, Arnold JF, Kostler H, Hahn D et al (2009) Lung imaging under free-breathing conditions. Magn Reson Med 61(3):723–727
- 7. Schulz J, Korn M, Deimling M, Semmler W, Bock M (2008) Flow-compensated self-gating. Magma 21(5):307–315
- Pruessmann KP, Weiger M, Scheidegger MB, Boesiger P (1999) SENSE: sensitivity encoding for fast MRI. Magn Reson Med 42 (5):952–962
- Puderbach M, Hintze C, Ley S, Eichinger M, Kauczor HU, Biederer J (2007) MR imaging of the chest: a practical approach at 1.5T. Eur J Radiol 64(3):345–355
- Swift AJ, Woodhouse N, Fichele S, Siedel J, Mills GH, van Beek EJ et al (2007) Rapid lung volumetry using ultrafast dynamic magnetic resonance imaging during forced vital capacity maneuver: correlation with spirometry. Invest Radiol 42(1):37–41
- Biederer J, Hintze C, Fabel M, Dinkel J (2010) Magnetic resonance imaging and computed tomography of respiratory mechanics. J Magn Reson Imaging 32(6):1388–1397
- Rajaram S, Swift AJ, Capener D, Telfer A, Davies C, Hill C et al (2012) Lung morphology assessment with balanced steady-state free precession MR imaging compared with CT. Radiology 6:6
- Huang TY, Huang IJ, Chen CY, Scheffler K, Chung HW, Cheng HC (2002) Are TrueFISP images T2/T1-weighted? Magn Reson Med 48(4):684–688
- Hui BK, Noga ML, Gan KD, Wilman AH (2005) Navigator-gated three-dimensional MR angiography of the pulmonary arteries using steady-state free precession. J Magn Reson Imaging 21(6):831– 835
- Hennig J, Nauerth A, Friedburg H (1986) RARE imaging: a fast imaging method for clinical MR. Magn Reson Med 3(6):823–833
- Griswold MA, Blaimer M, Breuer F, Heidemann RM, Mueller M, Jakob PM (2005) Parallel magnetic resonance imaging using the GRAPPA operator formalism. Magn Reson Med 54(6):1553–1556
- Heidemann RM, Griswold MA, Kiefer B, Nittka M, Wang J, Jellus V et al (2003) Resolution enhancement in lung 1H imaging using parallel imaging methods. Magn Reson Med 49(2):391– 394

- Henzler T, Dietrich O, Krissak R, Wichmann T, Lanz T, Reiser MF et al (2009) Half-Fourier-acquisition single-shot turbo spin-echo (HASTE) MRI of the lung at 3 Tesla using parallel imaging with 32-receiver channel technology. J Magn Reson Imaging 30 (3):541–546
- Bergin CJ, Pauly JM, Macovski A (1991) Lung parenchyma: projection reconstruction MR imaging. Radiology 179(3):777–781
- Leung DA, McKinnon GC, Davis CP, Pfammatter T, Krestin GP, Debatin JF (1996) Breath-hold, contrast-enhanced, three-dimensional MR angiography. Radiology 200(2):569–571
- 21. Fink C, Puderbach M, Bock M, Lodemann KP, Zuna I, Schmahl A et al (2004) Regional lung perfusion: assessment with partially parallel three-dimensional MR imaging. Radiology 231(1):175–184
- 22. Wilman AH, Riederer SJ (1997) Performance of an elliptical centric view order for signal enhancement and motion artifact suppression in breath-hold three-dimensional gradient echo imaging. Magn Reson Med 38(5):793–802
- Korosec FR, Frayne R, Grist TM, Mistretta CA (1996) Timeresolved contrast-enhanced 3D MR angiography. Magn Reson Med 36(3):345–351
- 24. Puderbach M, Risse F, Biederer J, Ley-Zaporozhan J, Ley S, Szabo G et al (2008) In vivo Gd-DTPA concentration for MR lung perfusion measurements: assessment with computed tomography in a porcine model. Eur Radiol 18(10):2102–2107
- Wang T, Schultz G, Hebestreit H, Hebestreit A, Hahn D, Jakob PM (2003) Quantitative perfusion mapping of the human lung using 1H spin labeling. J Magn Reson Imaging 18(2):260–265

- 26. Stadler A, Jakob PM, Griswold M, Barth M, Bankier AA (2005) T1 mapping of the entire lung parenchyma: influence of the respiratory phase in healthy individuals. J Magn Reson Imaging 21(6):759–764
- Edelman RR, Hatabu H, Tadamura E, Li W, Prasad PV (1996) Noninvasive assessment of regional ventilation in the human lung using oxygen-enhanced magnetic resonance imaging. Nat Med 2 (11):1236–1239
- Jakob PM, Hillenbrand CM, Wang T, Schultz G, Hahn D, Haase A (2001) Rapid quantitative lung (1)H T(1) mapping. J Magn Reson Imaging 14(6):795–799
- 29. Jakob PM, Wang T, Schultz G, Hebestreit H, Hebestreit A, Hahn D (2004) Assessment of human pulmonary function using oxygenenhanced T(1) imaging in patients with cystic fibrosis. Magn Reson Med 51(5):1009–1016
- Molinari F, Puderbach M, Eichinger M, Ley S, Fink C, Bonomo L et al (2008) Oxygen-enhanced magnetic resonance imaging: influence of different gas delivery methods on the T1-changes of the lungs. Invest Radiol 43(6):427–432
- 31. J. V. Deimling M, Geiger B, Chefd'Hotel C (2008) Time resolved lung ventilation imaging by fourier decomposition. In: Proceedings of the 16th Annual Meeting of ISMRM, Toronto, Ontario, Canada
- 32. Bauman G, Puderbach M, Deimling M, Jellus V, Chefd'hotel C, Dinkel J et al (2009) Non-contrast-enhanced perfusion and ventilation assessment of the human lung by means of fourier decomposition in proton MRI. Magn Reson Med 62(3):656–664